## M. ANCONEO



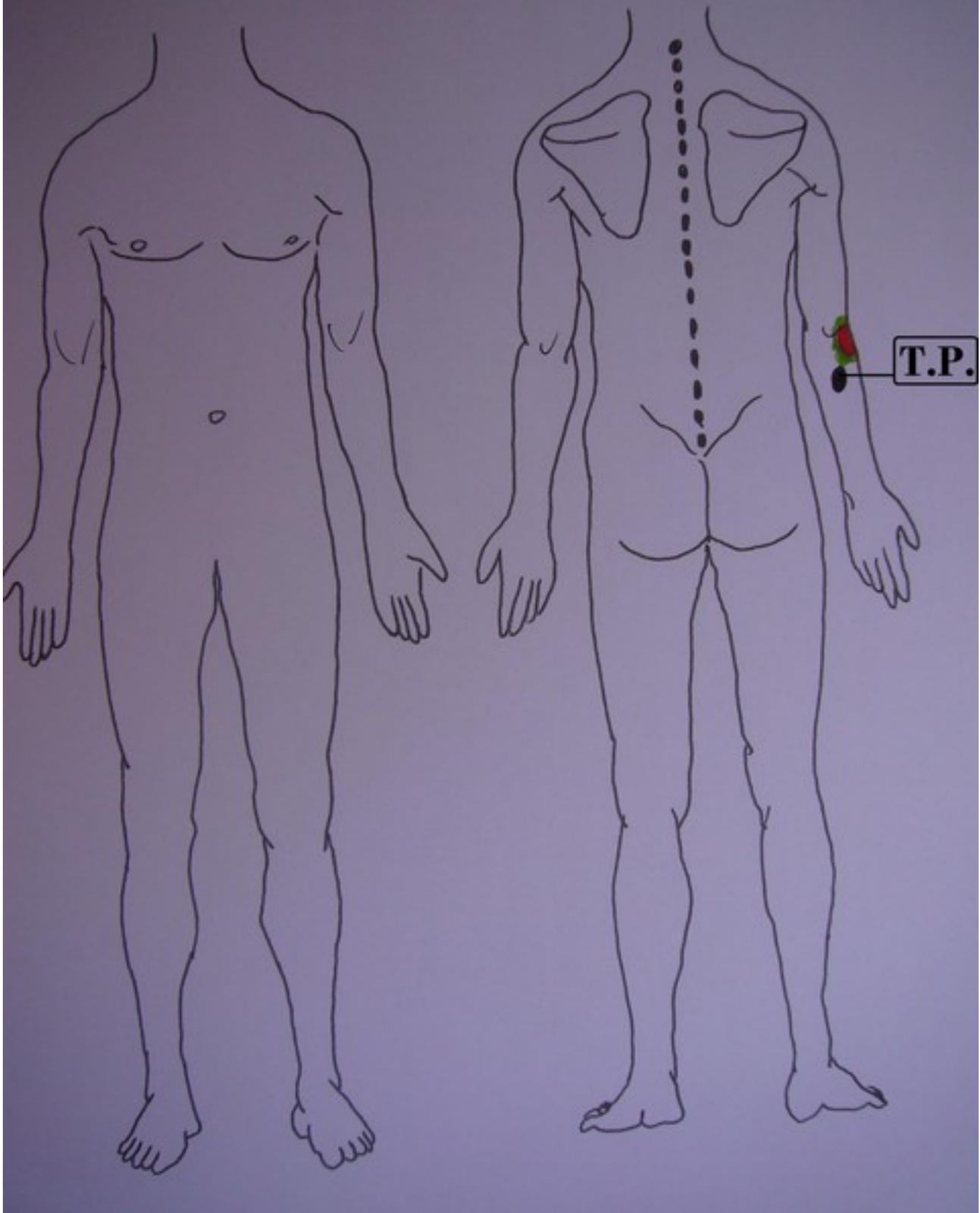

# M. BICIPITE BRACHIALE



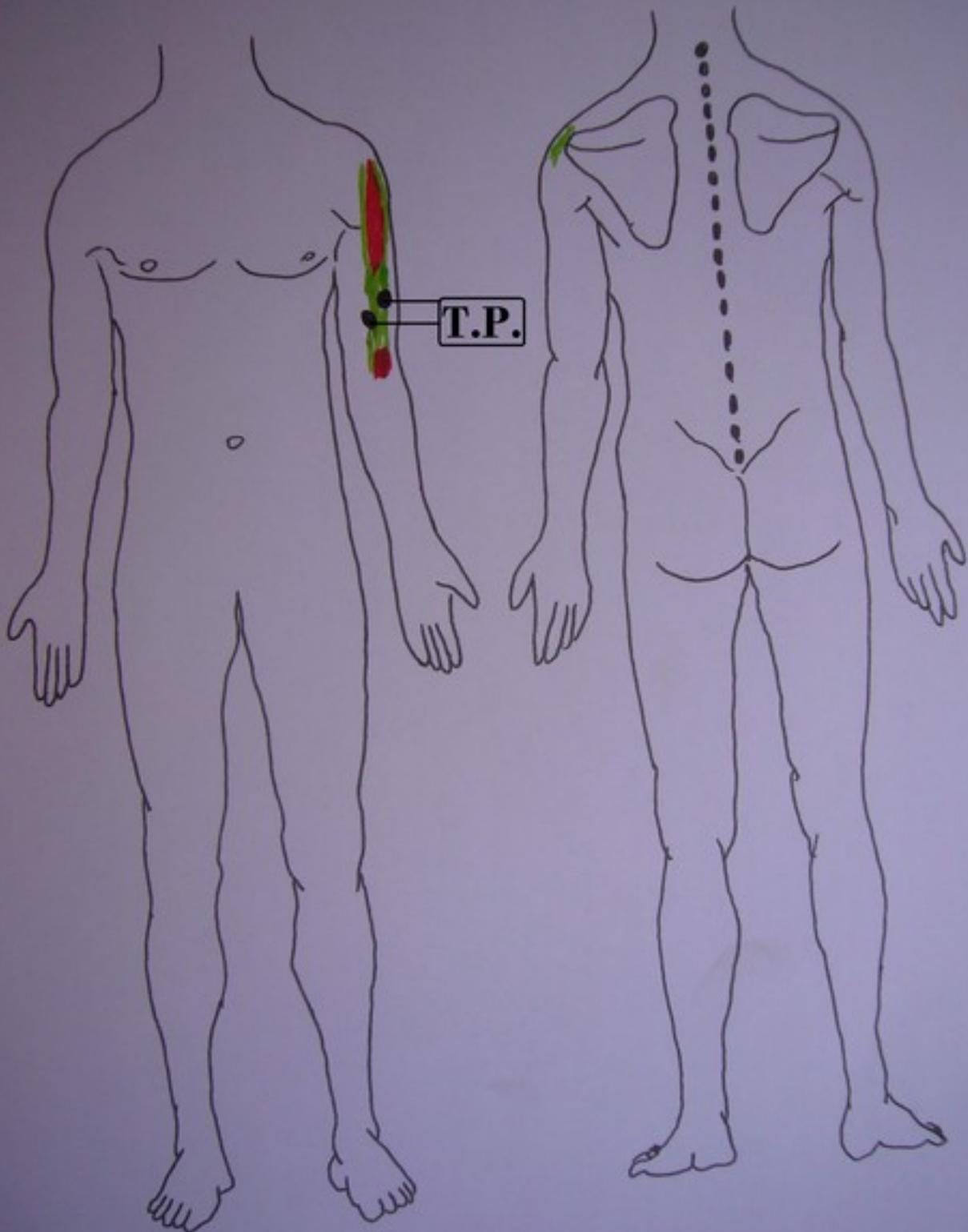

# M. BRACHIALE



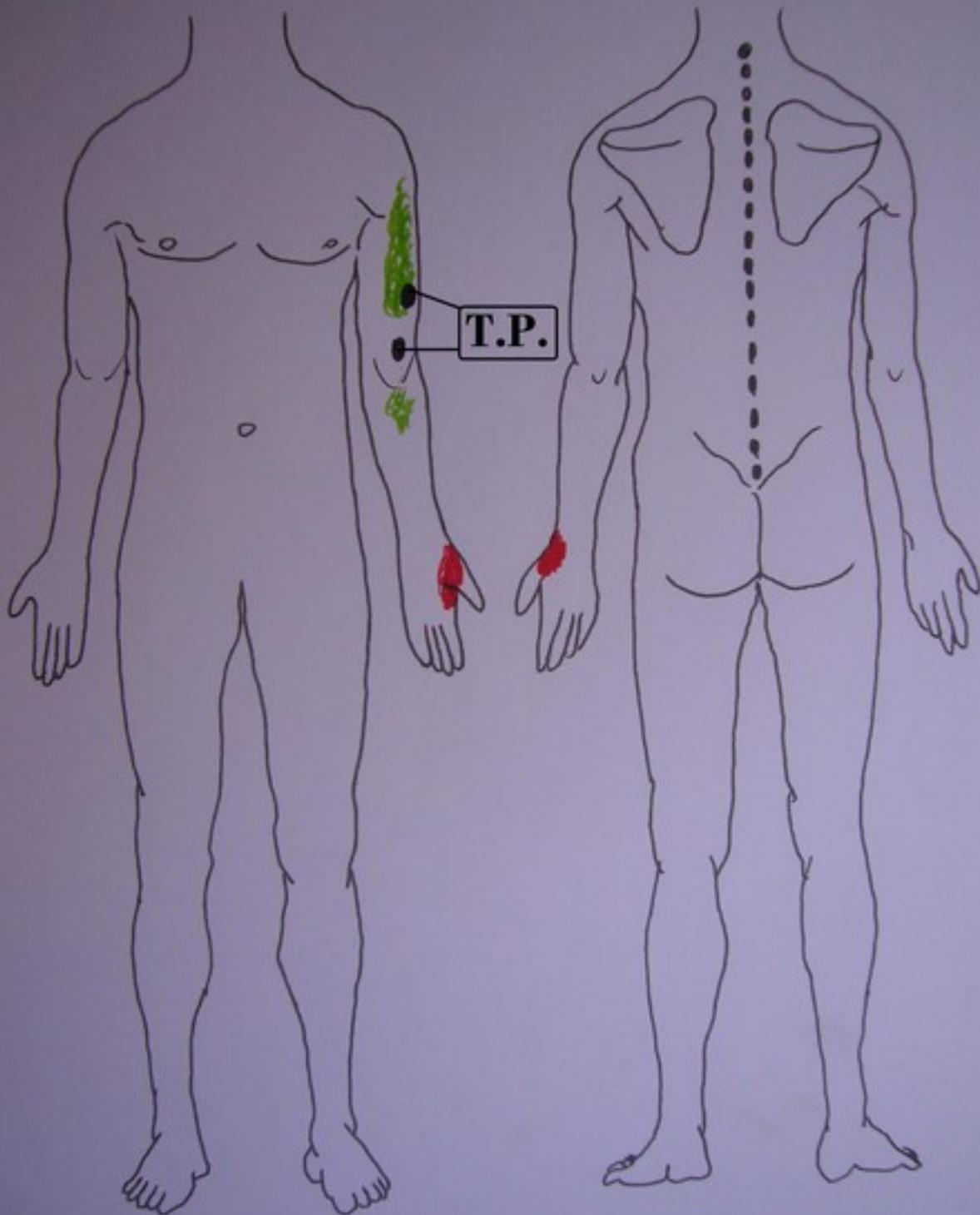

# M. CORACOBRACHIALE



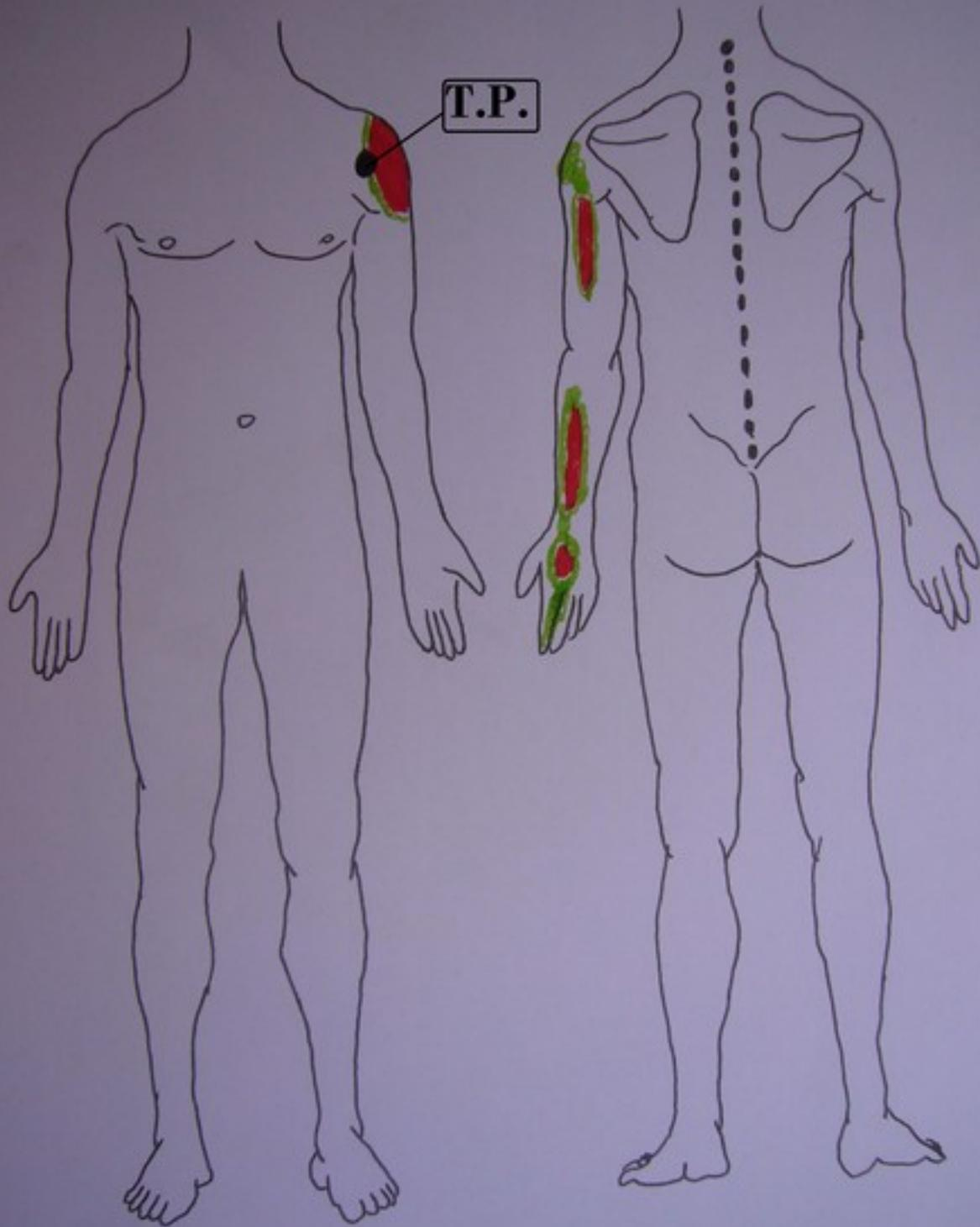

# M. DELTOIDE



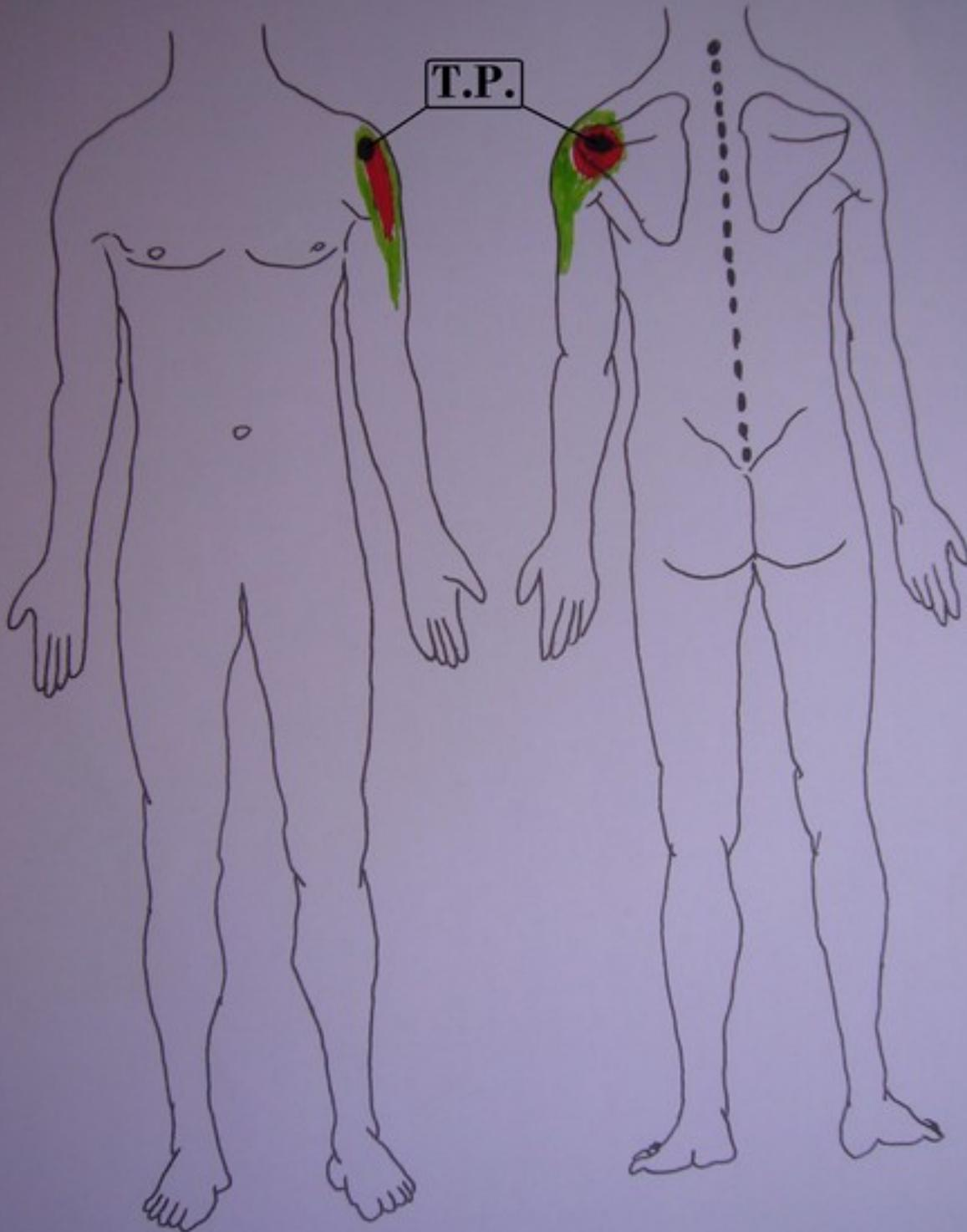

# M. DENTATO ANTERIORE



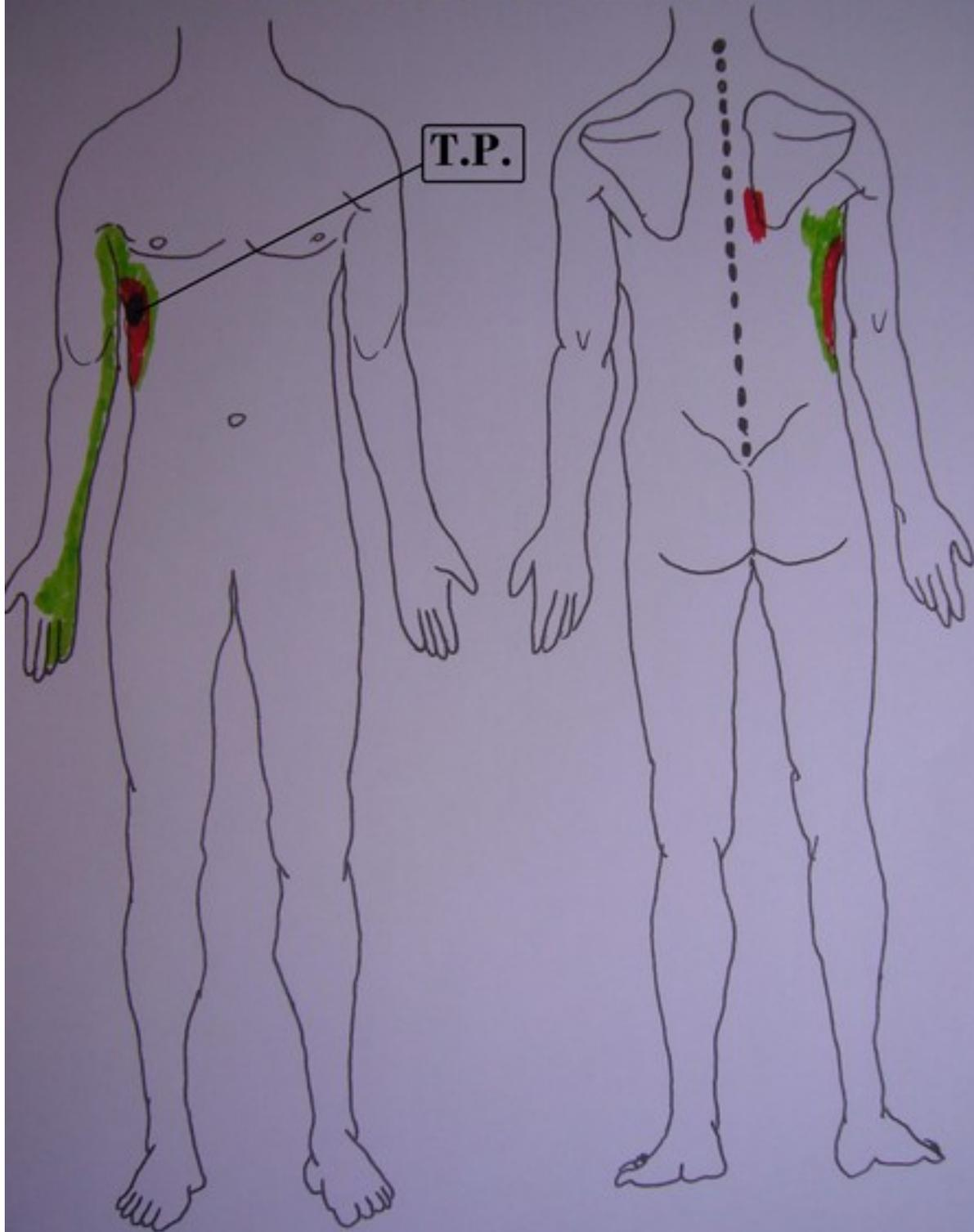

# M. DENTATO POSTERIORE SUPERIORE



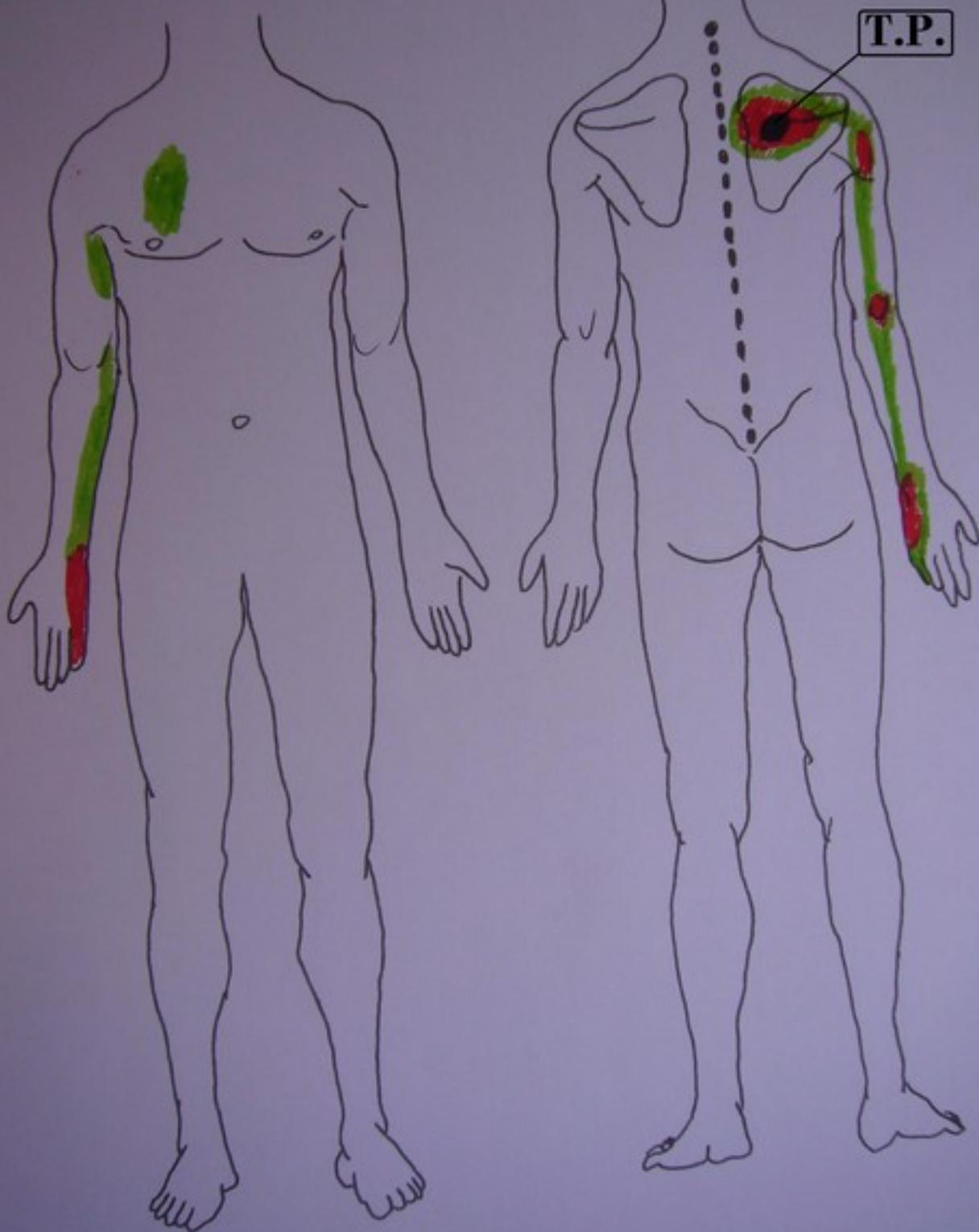

## M. ELEVATORI DELLE SCAPOLE



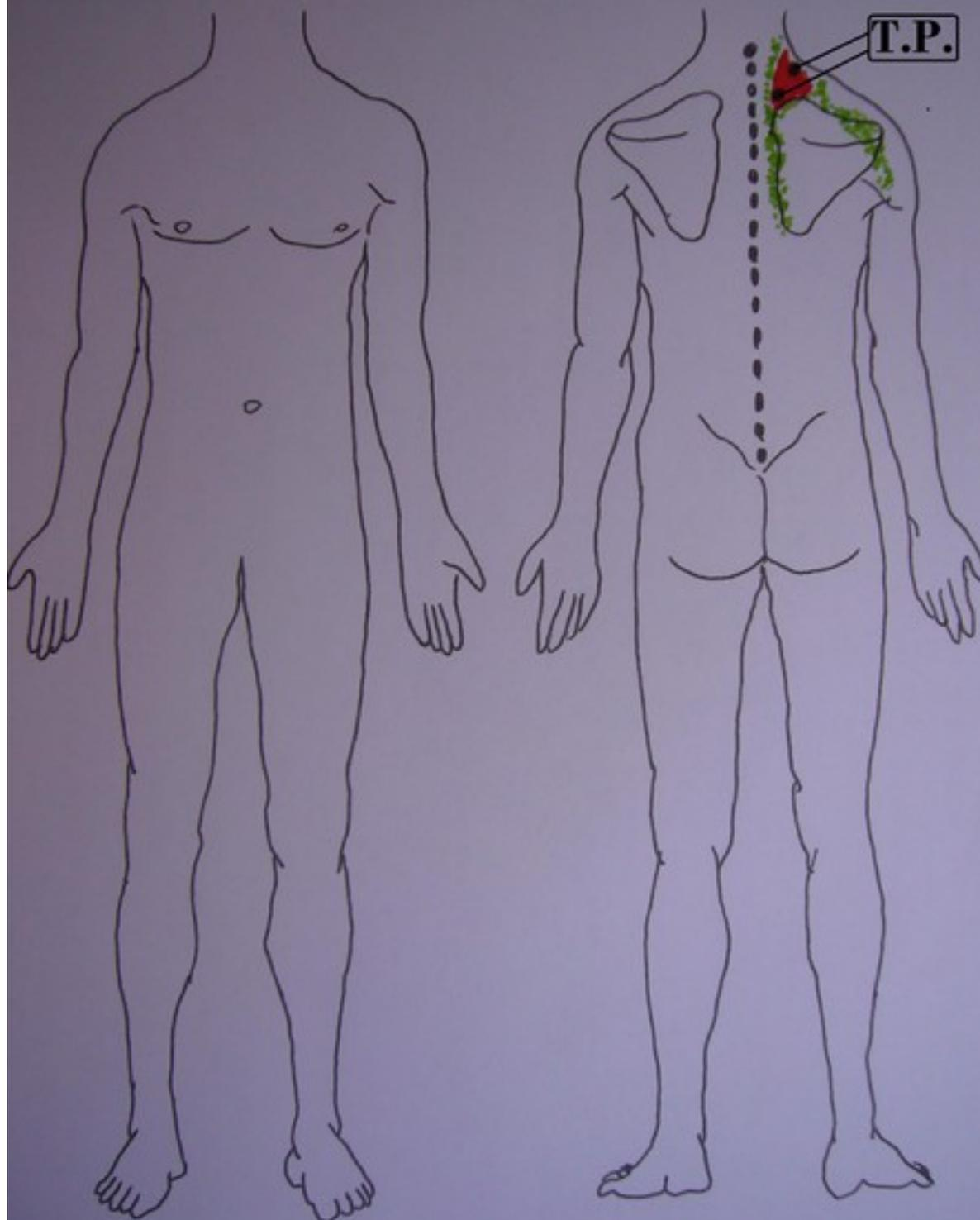

# M. GRANDE DORSALE



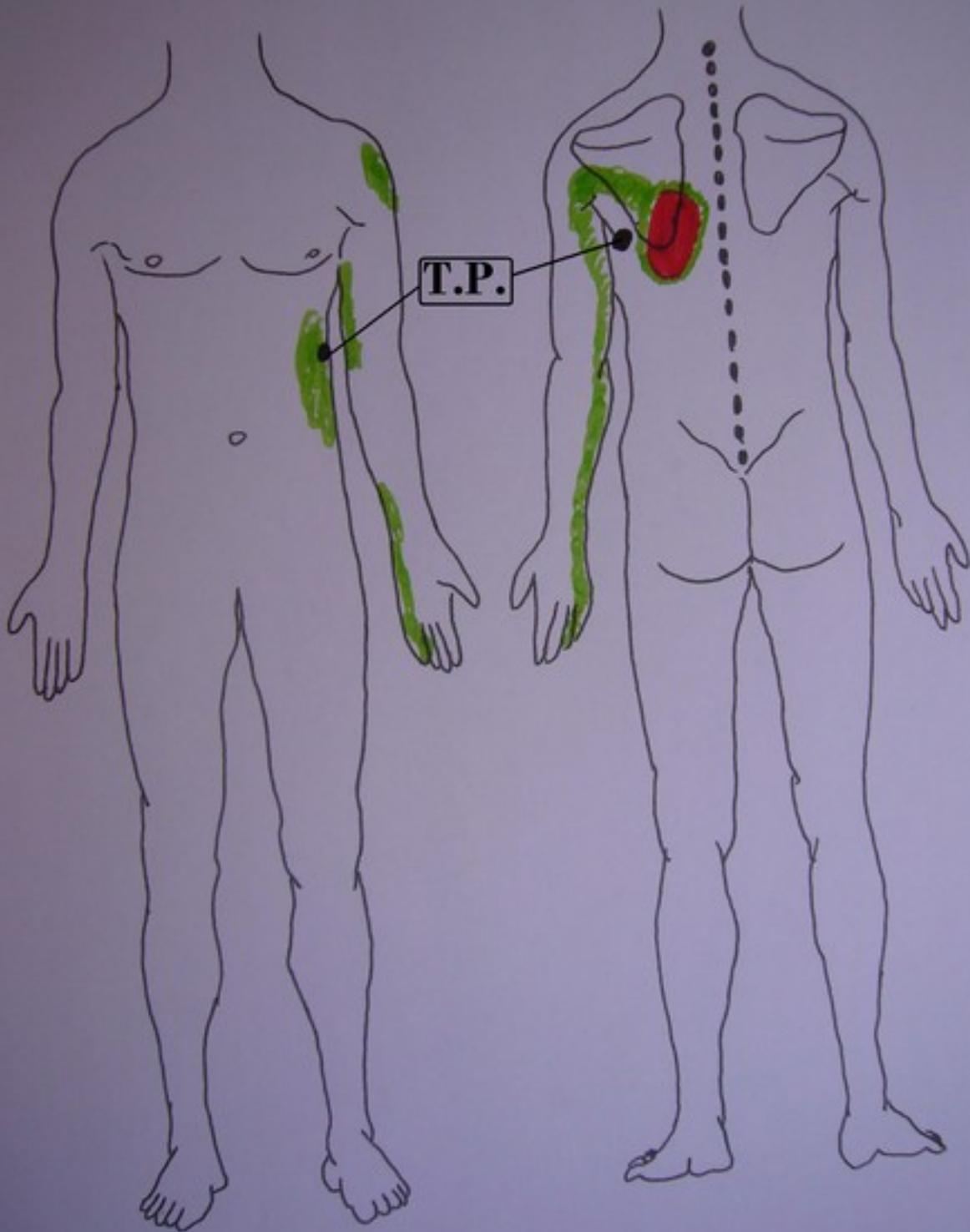

# M. GRANDE PETTORALE



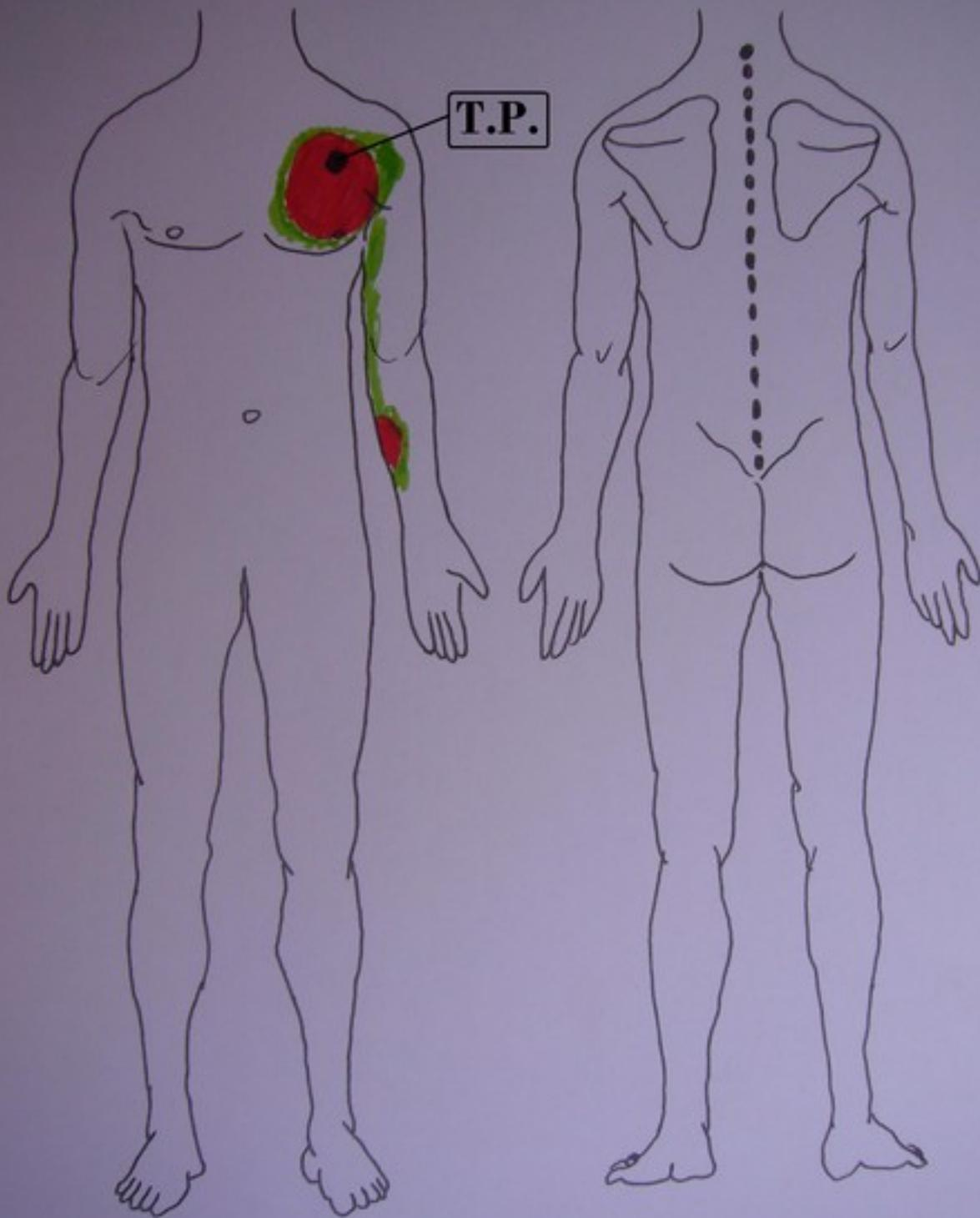

# M. GRANDE PETTORALE



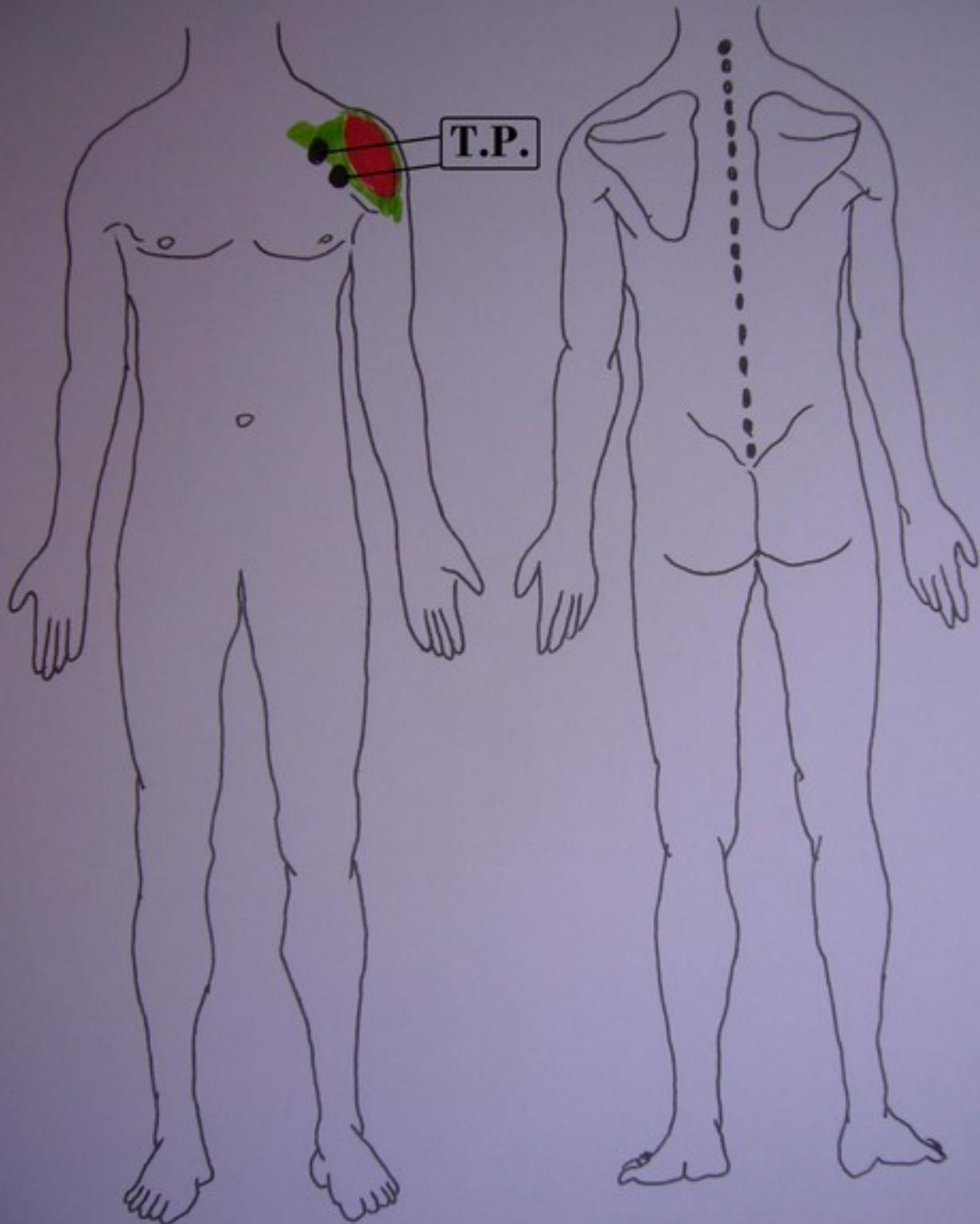

# M. GRANDE ROTONDO



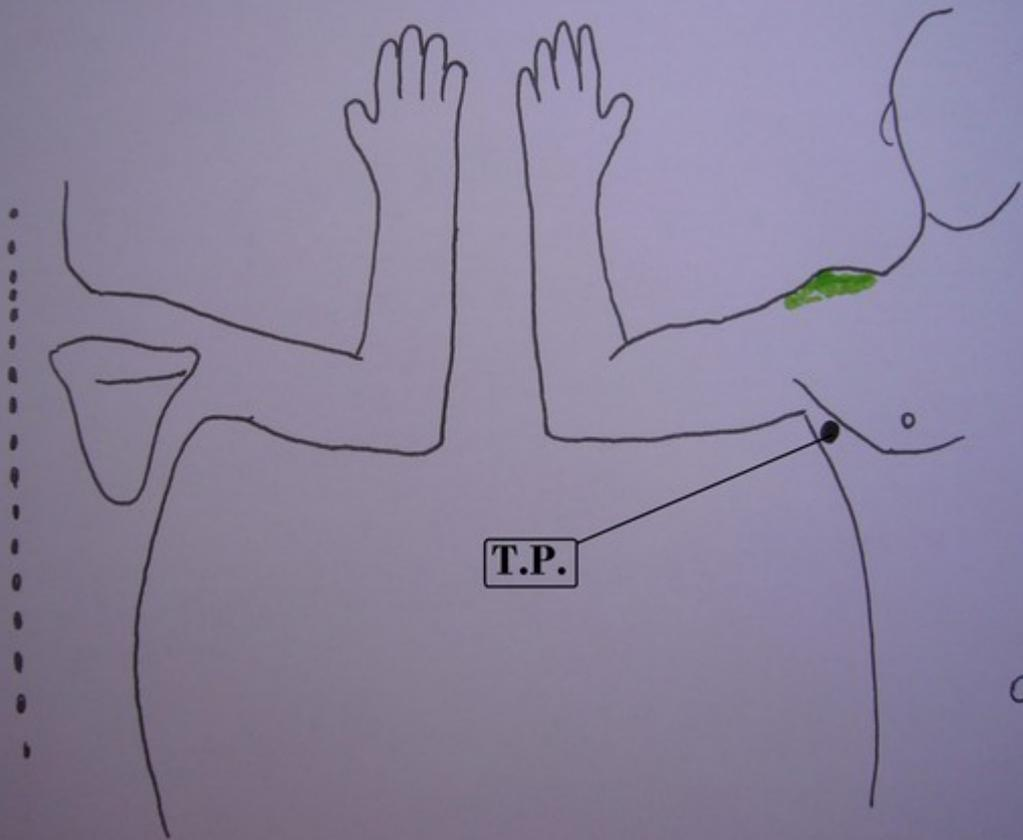

# M. GRANDE ROTONDO



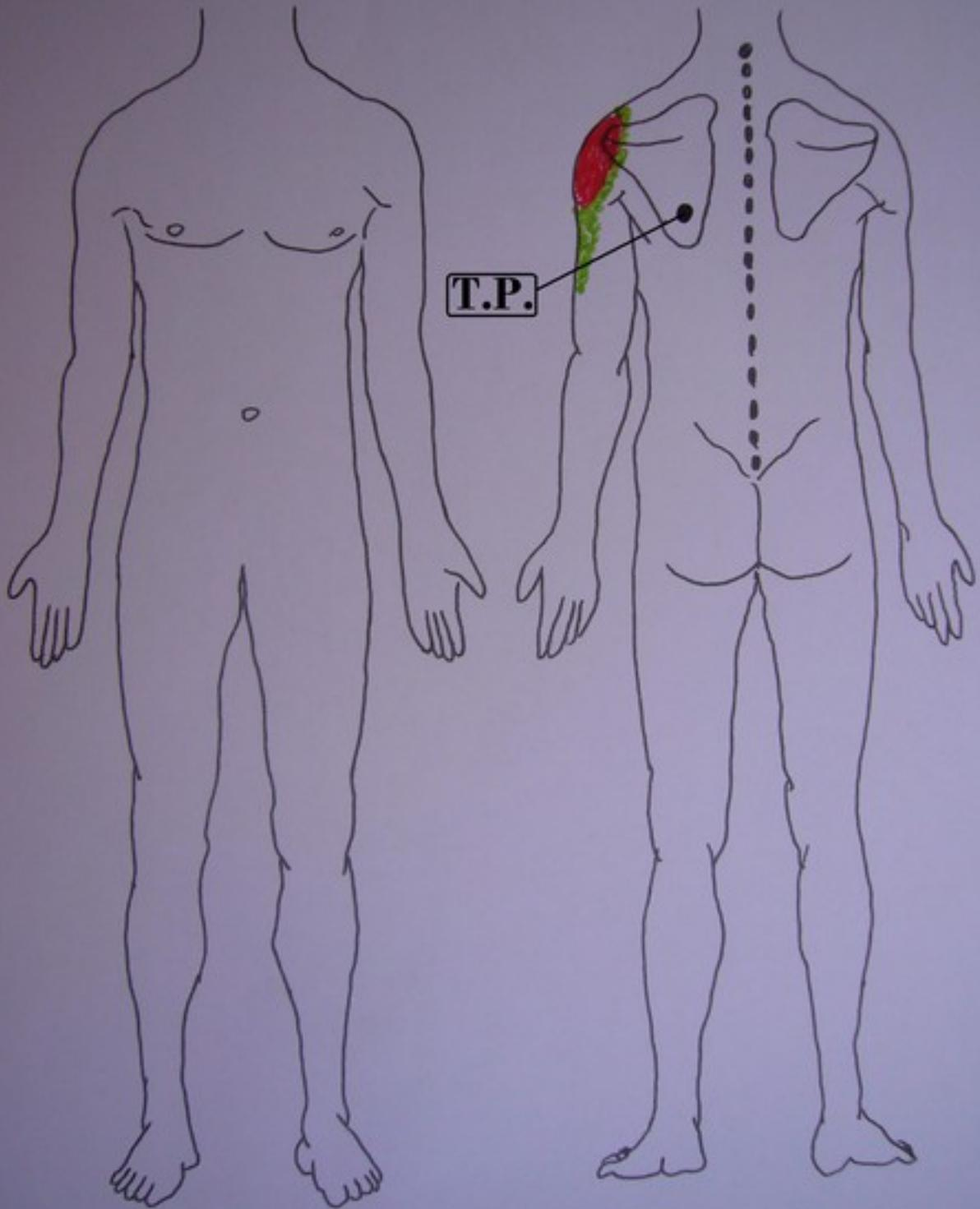

# M. PICCOLO E GRANDE ROMBOIDE



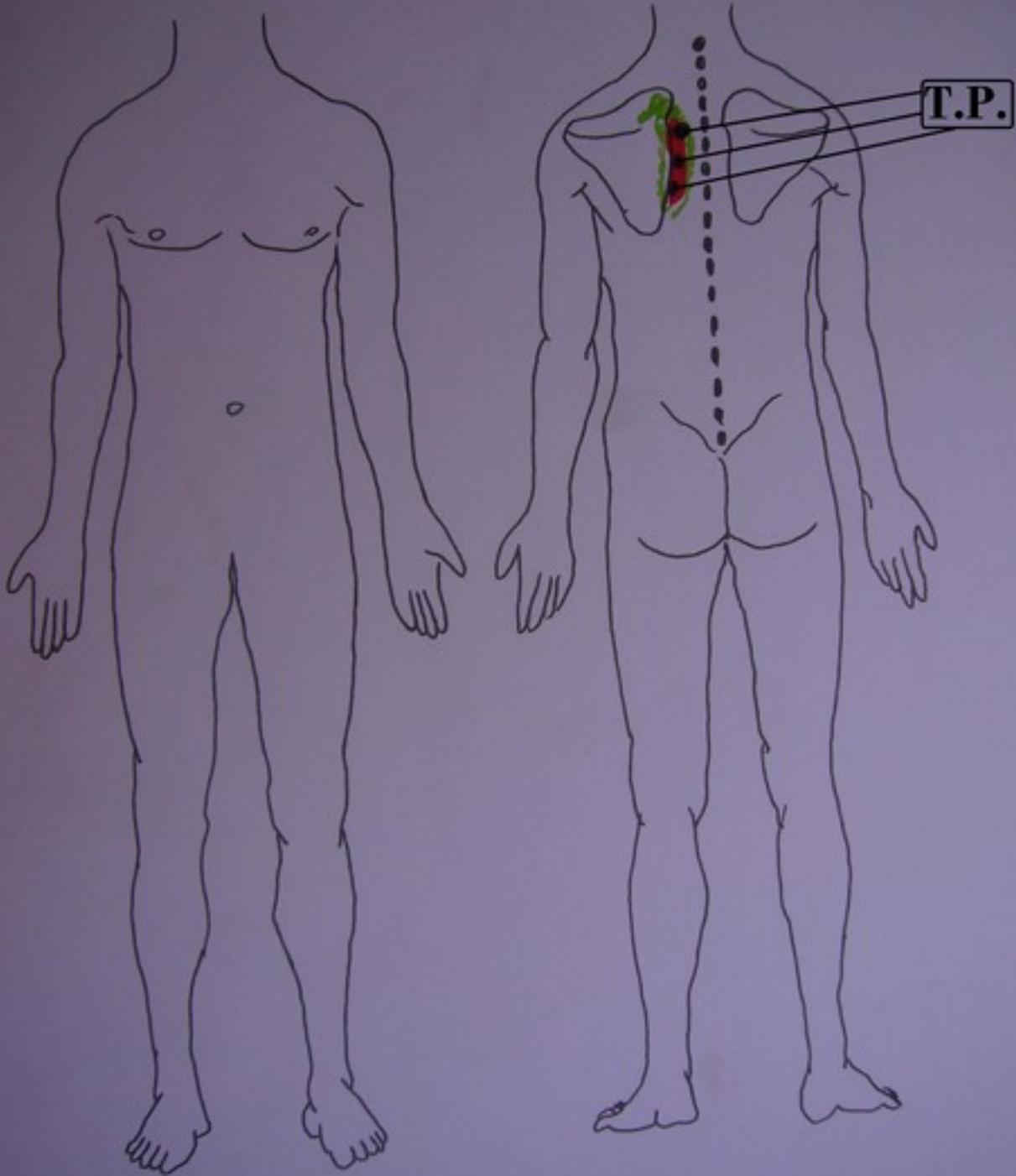

# M. PICCOLO PETTORALE



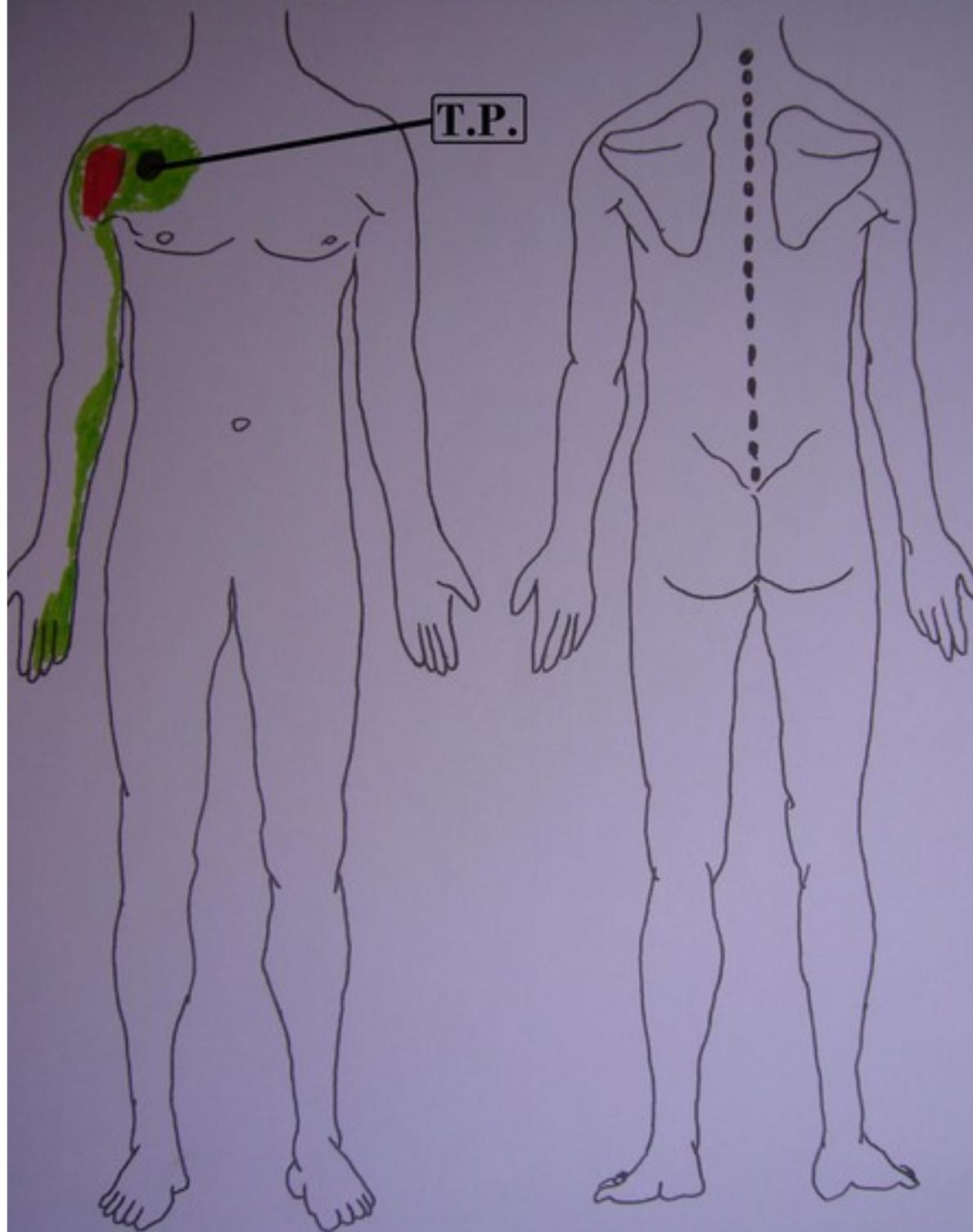

## M. PICCOLO ROTONDO



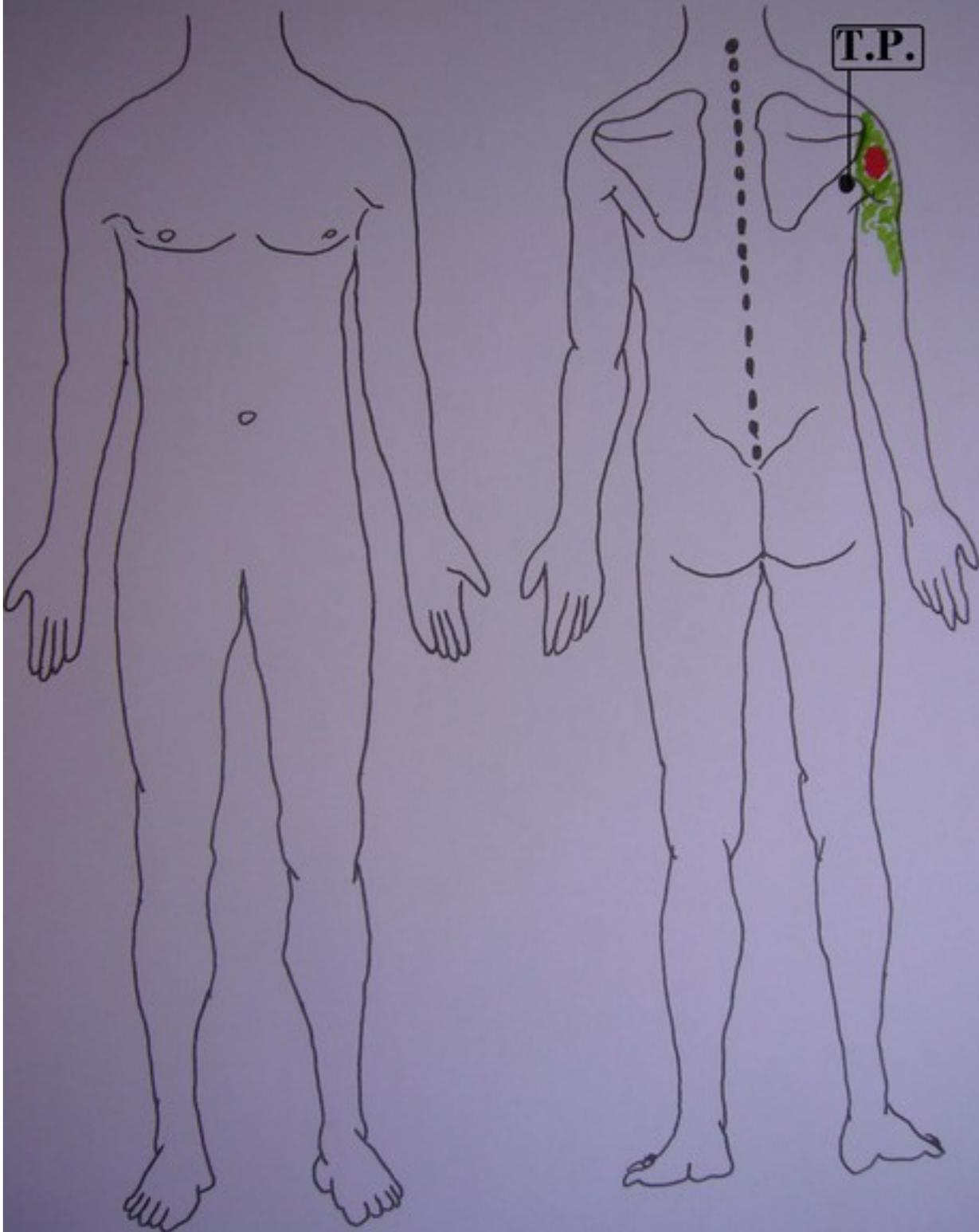

# M. SCALENI



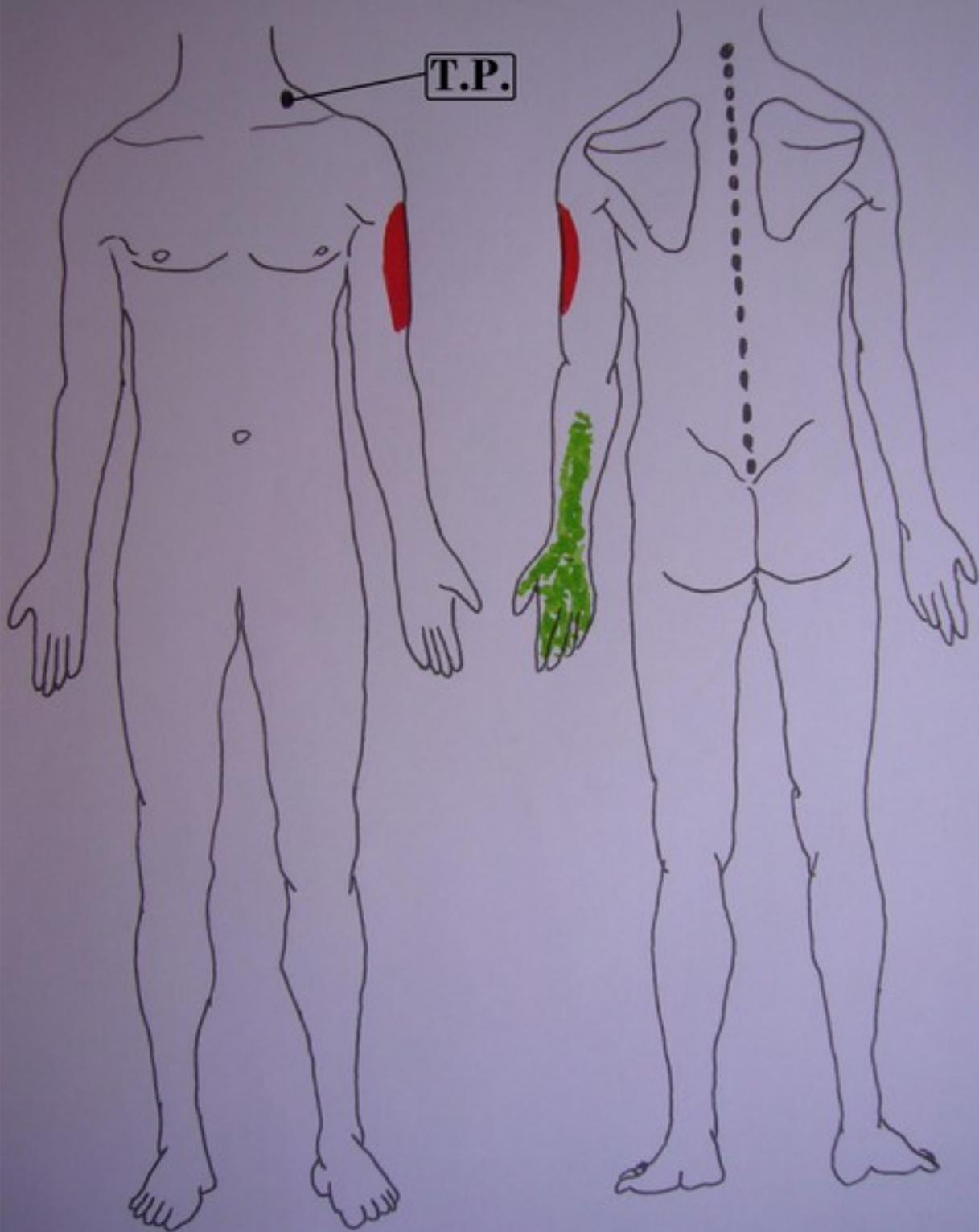

# M. SOPRASPINATO



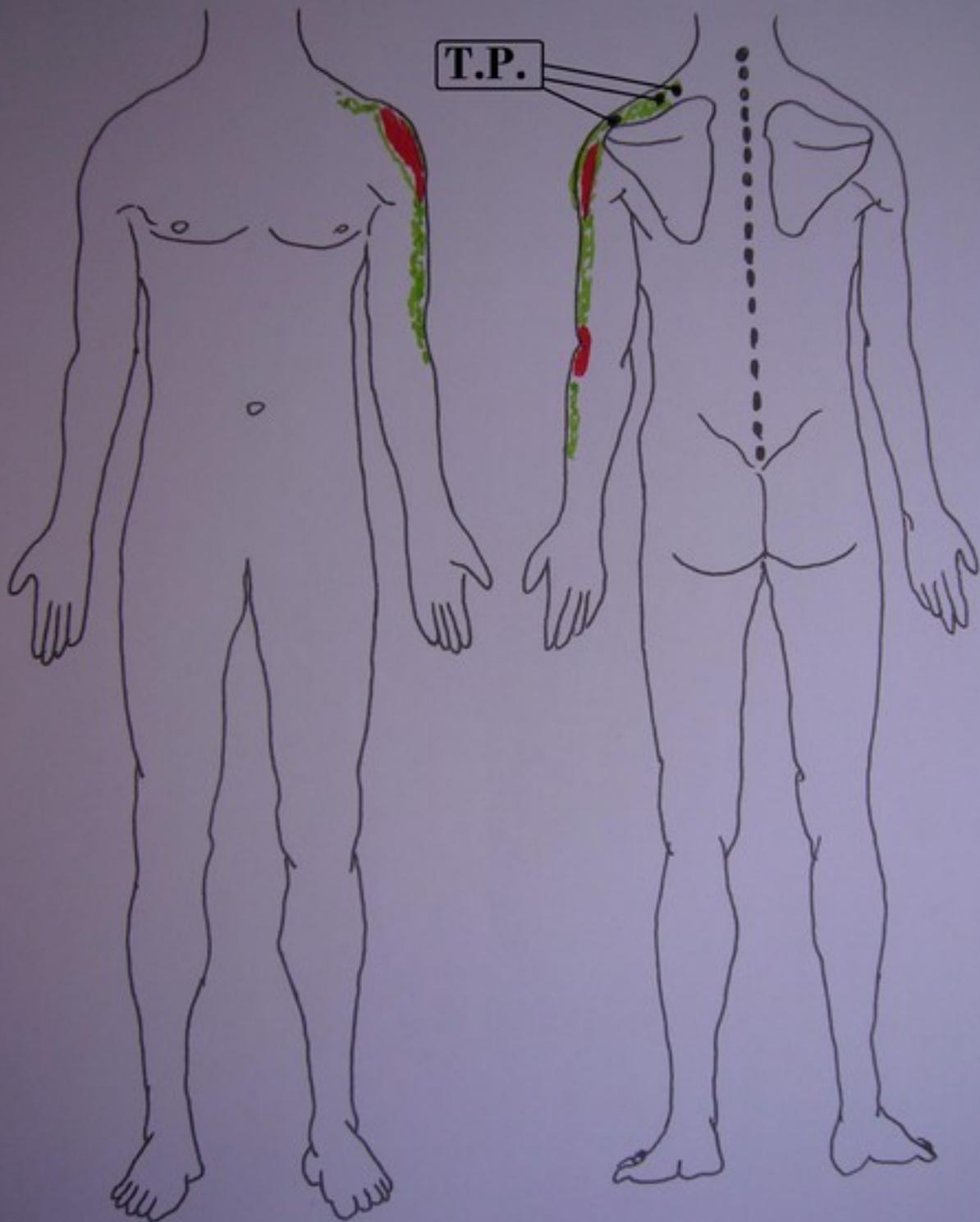

# M. SOTTOSCAPOLARE



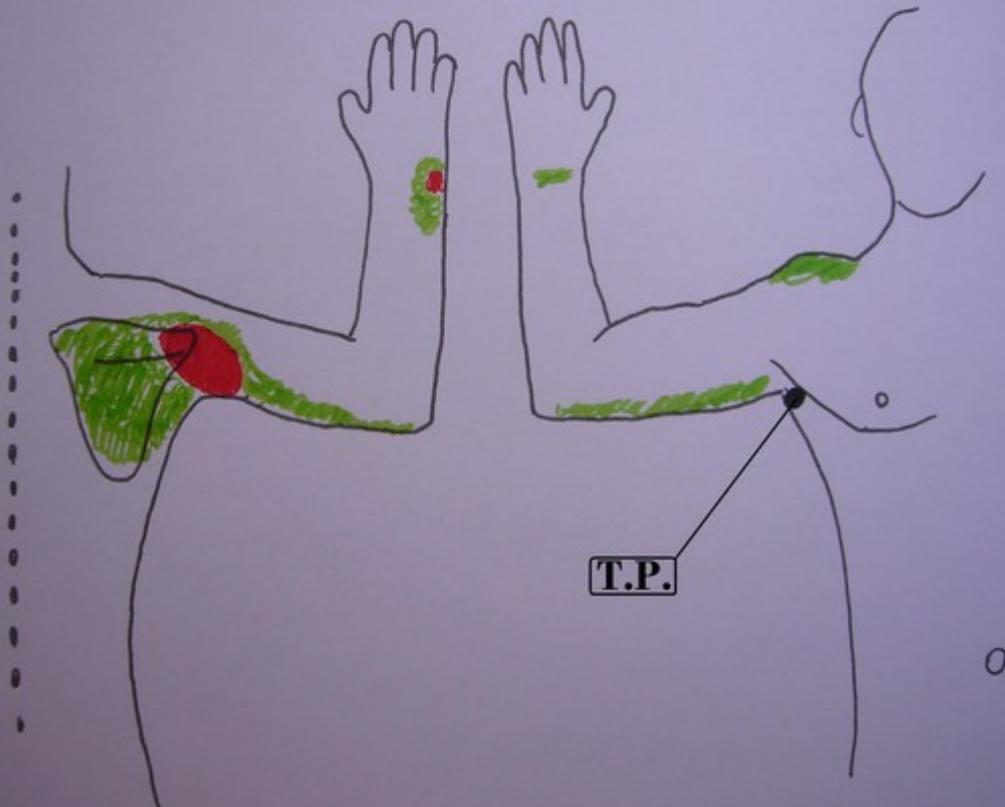

# M. SOTTOSPINATO



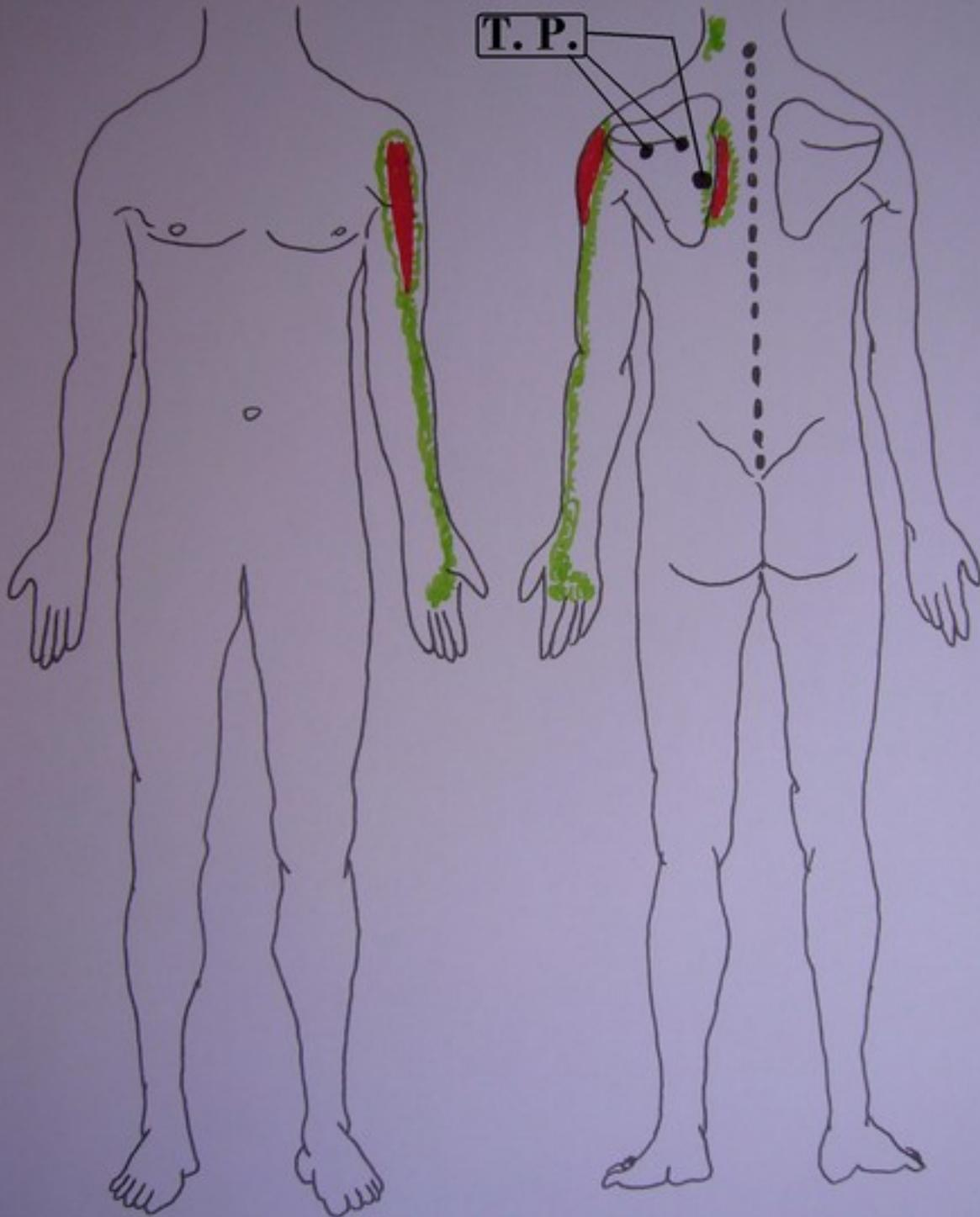

# M. SUCCLAVIO



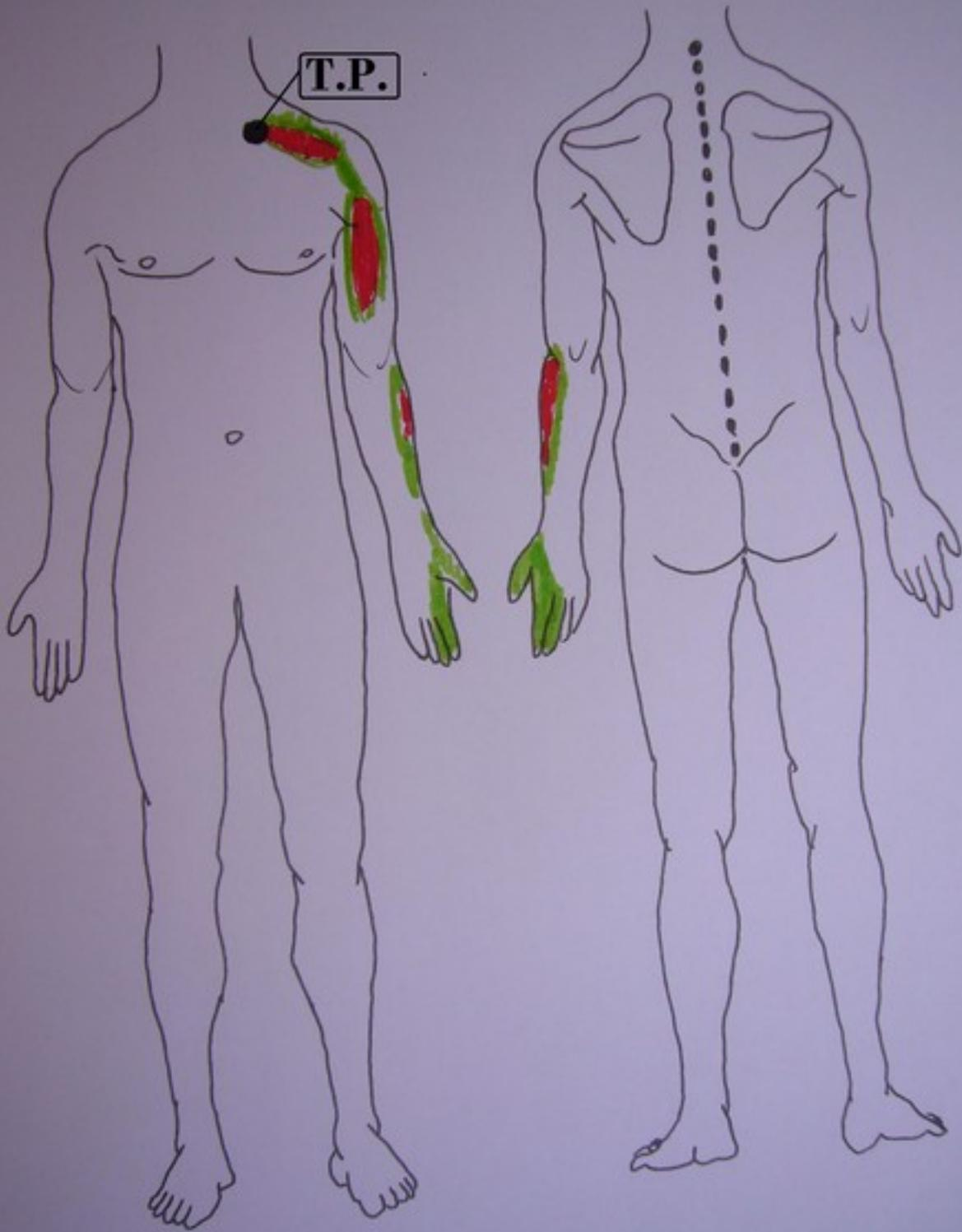

# M. TRICIPITE BRACHIALE



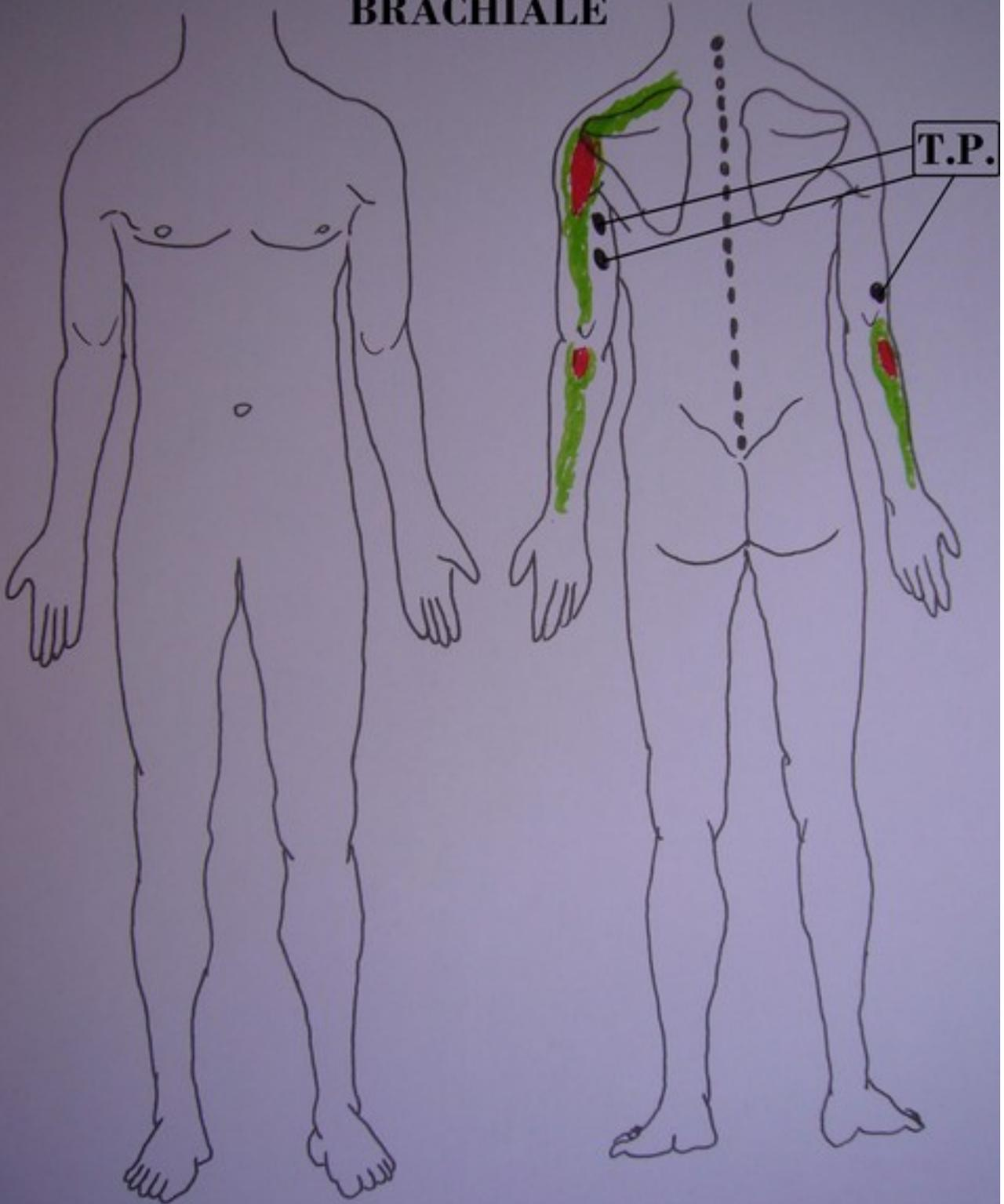

# M. TRICIPITE BRACHIALE

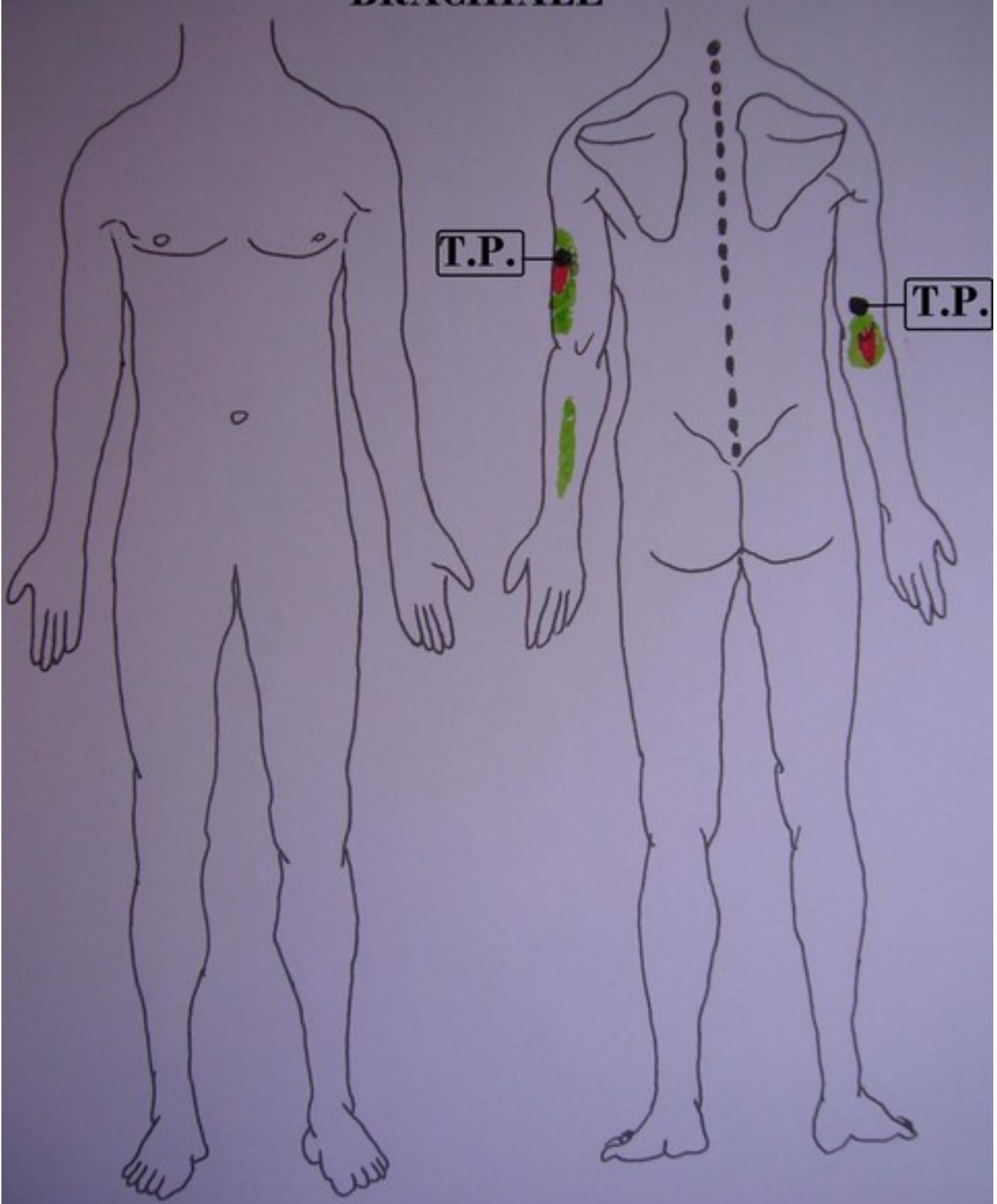

## M. TRICIPITE BRACHIALE



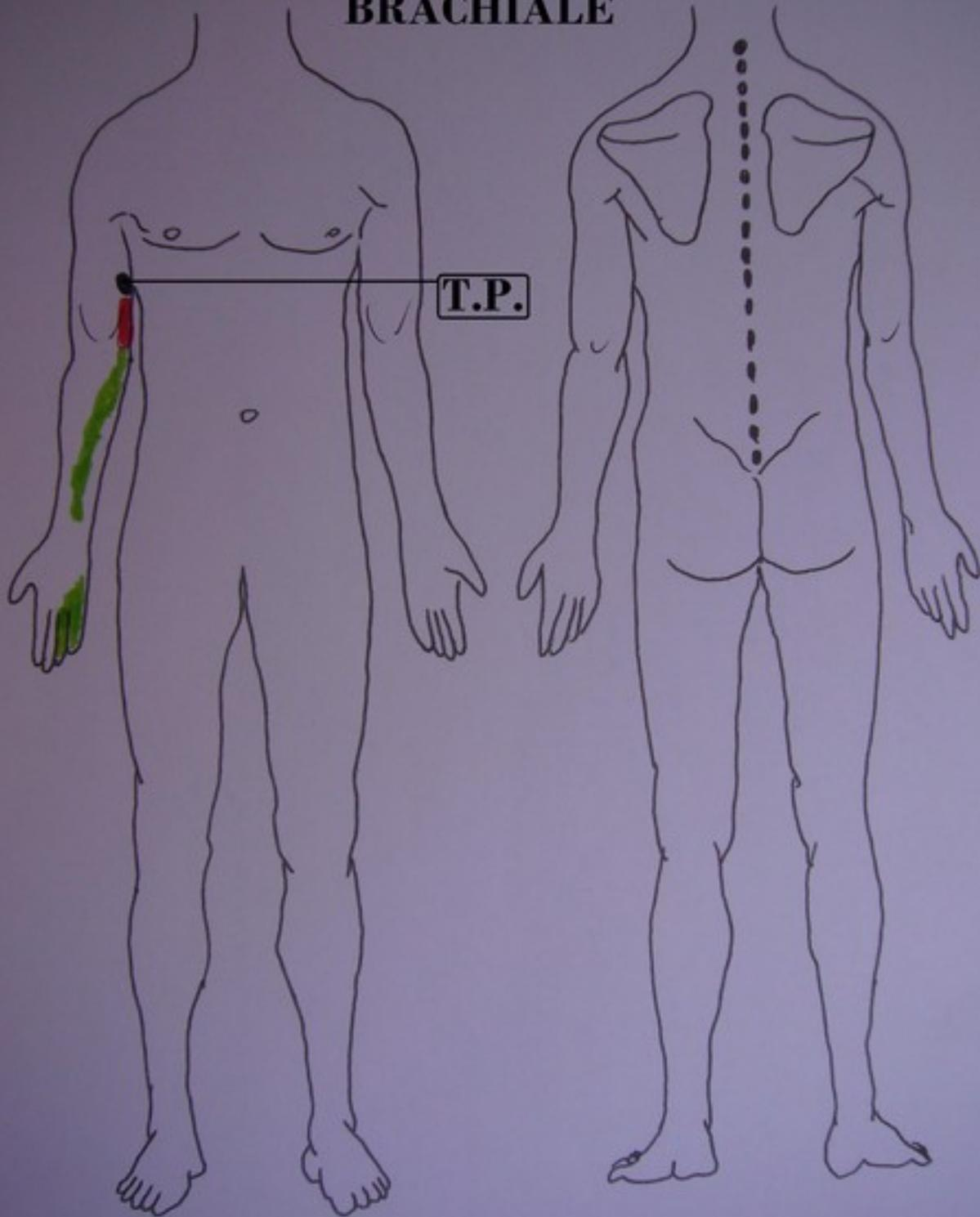

## TRICEPS BRAQUIAL



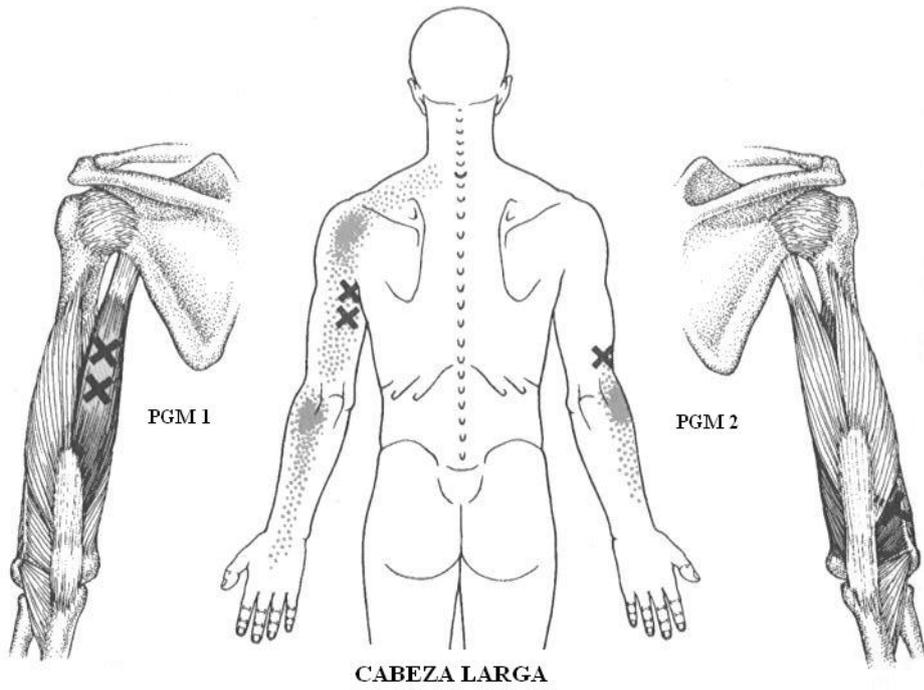

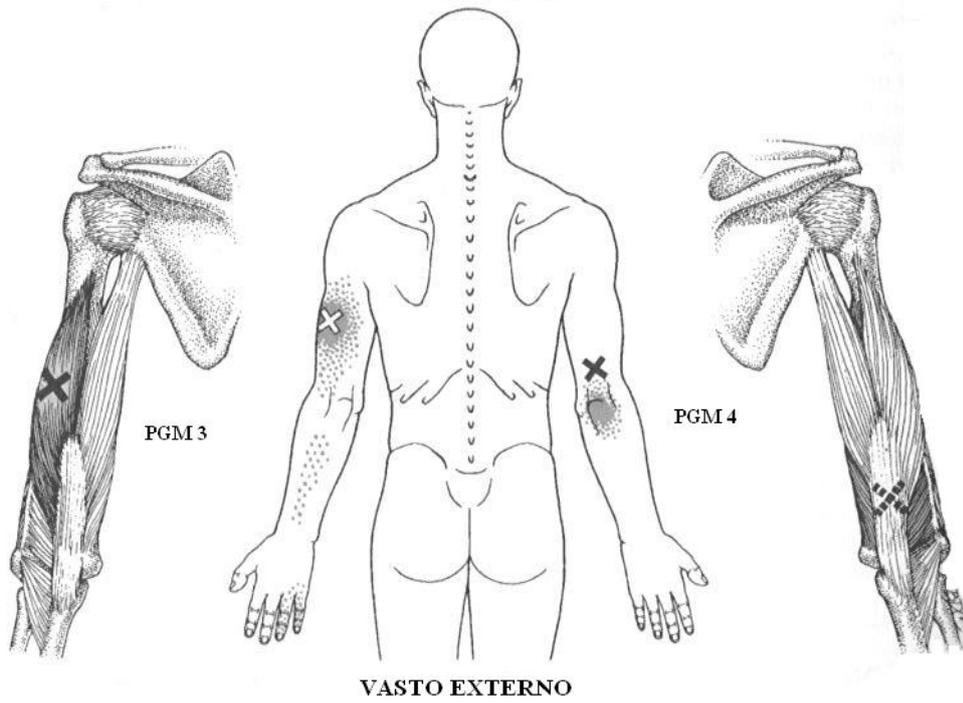

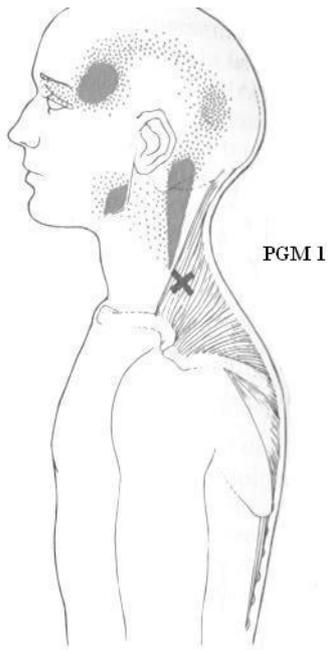

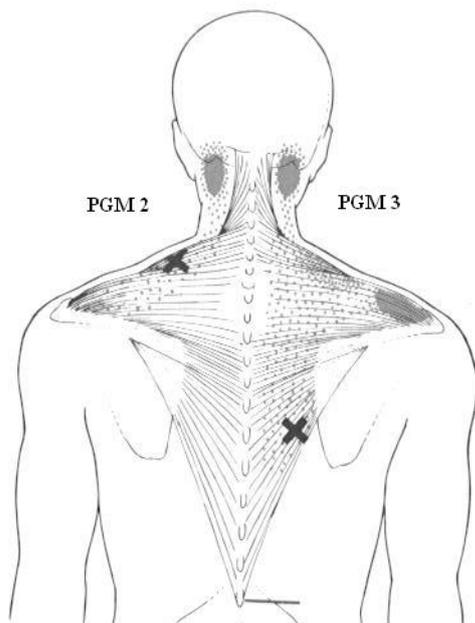

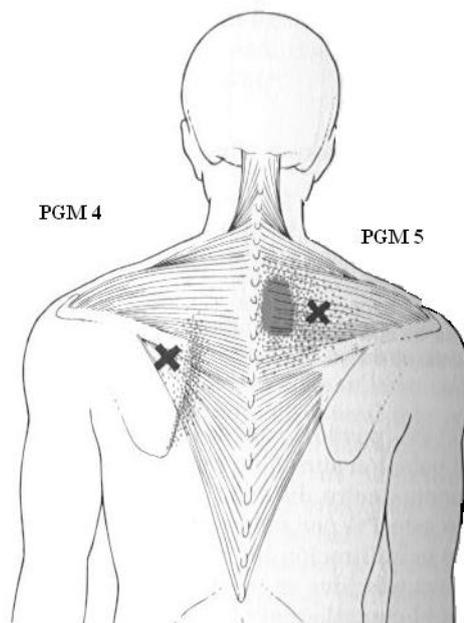

PGM 6

PGM 7



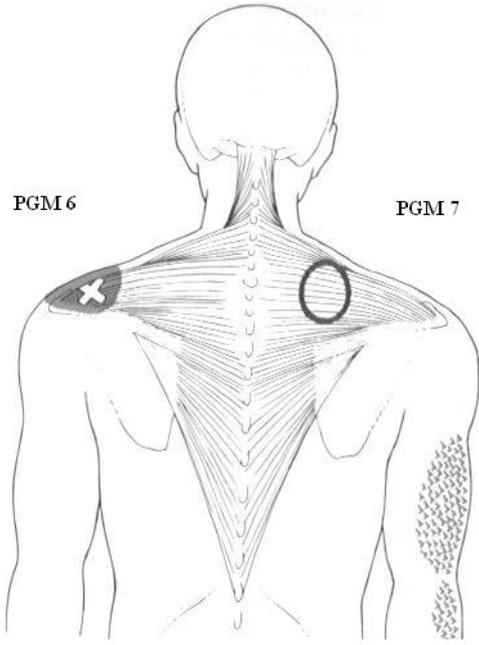

## MUSCULATURA ABDOMINAL: OBLICUOS Y TRANSVERSO



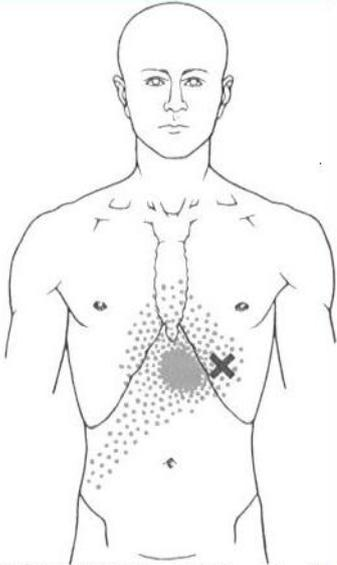

OBLICUO EXTERNO: PGM insercional  
(ardor de estómago)



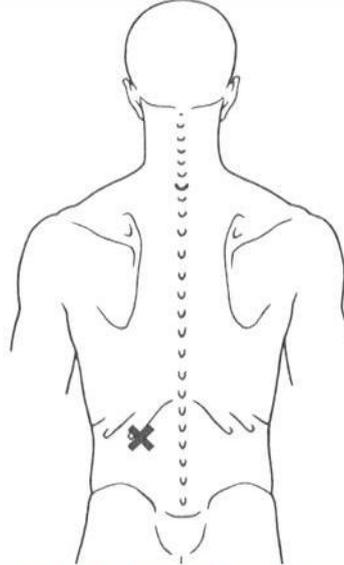

BOTÓN DEL ERUCTO (muscultura  
abdominal o tejido conectivo más posterior)

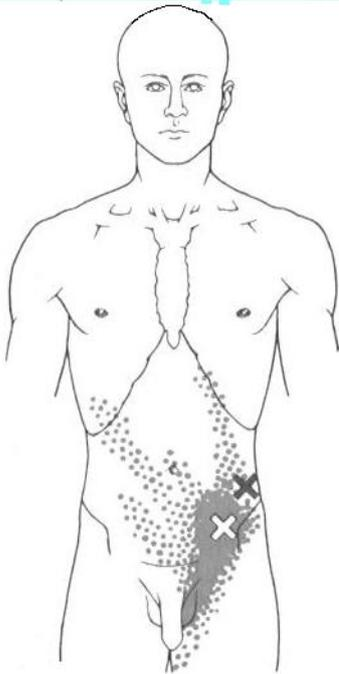

PGM Musculatura infero-lateral

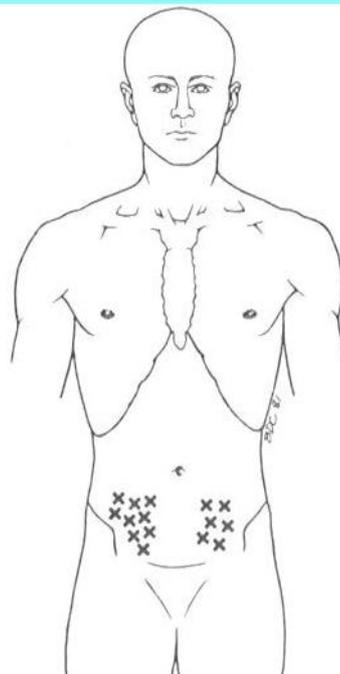

PGMs Musculatura inferior  
(causantes de diarrea)

## **RECTO ANTERIOR DEL ABDÓMEN**

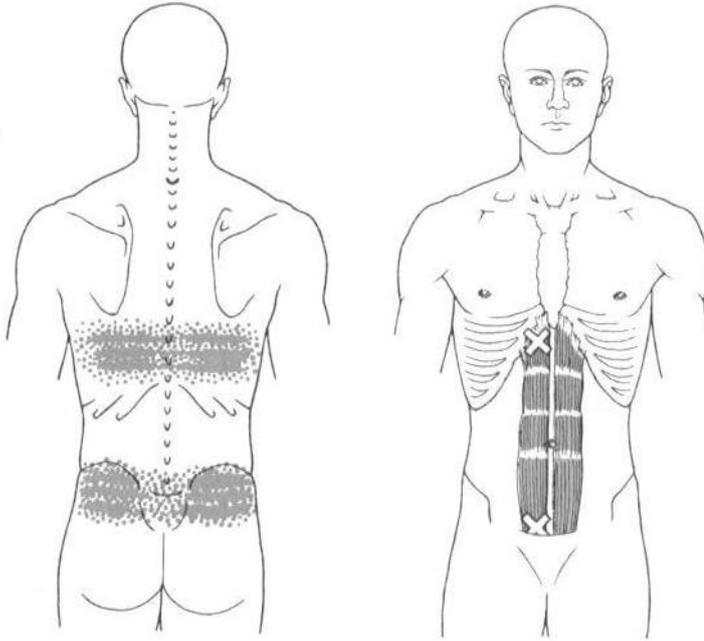

**PGM RECTO ANTERIOR: sensación de plenitud abdominal, náuseas y vómitos**

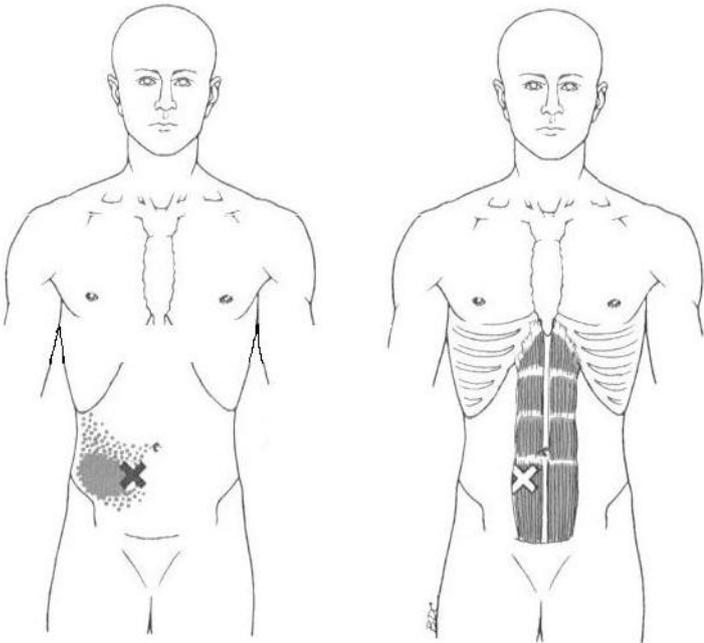

**PUNTO DE McBURNEY**

**MÚSCULOS ABDOMINALES:  
RECTO ANTERIOR Y PIRAMIDAL**



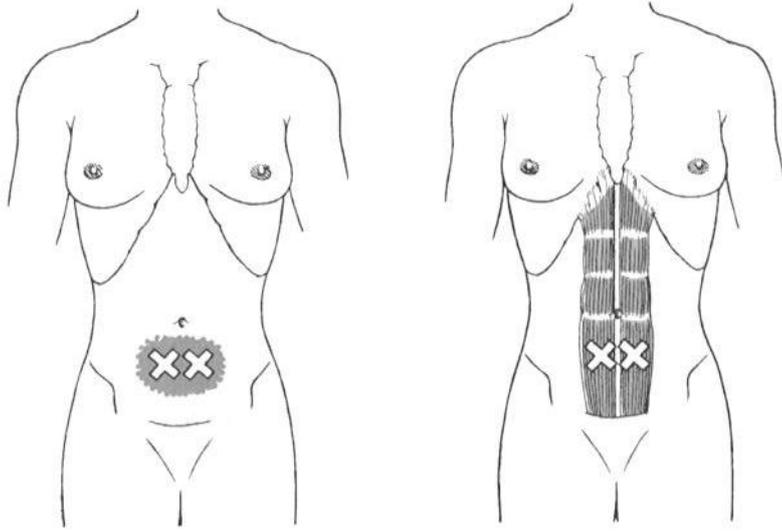

**RECTO ANTERIOR  
(dismenorrea)**



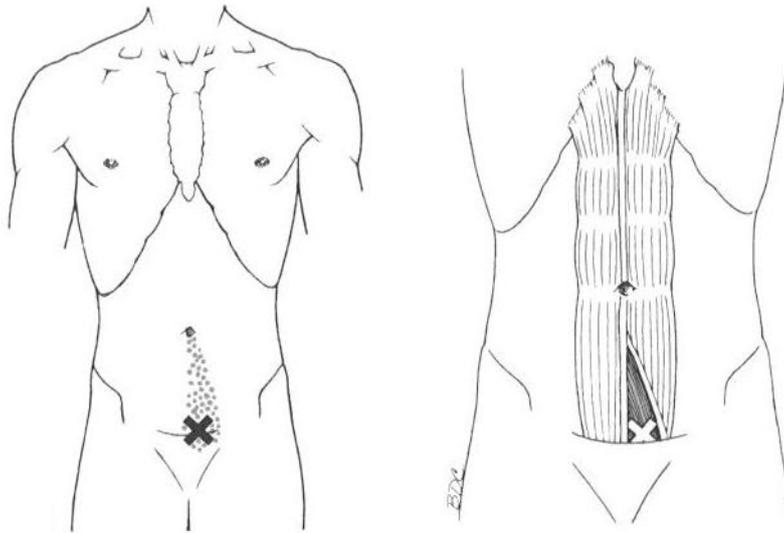

**PIRAMIDAL**

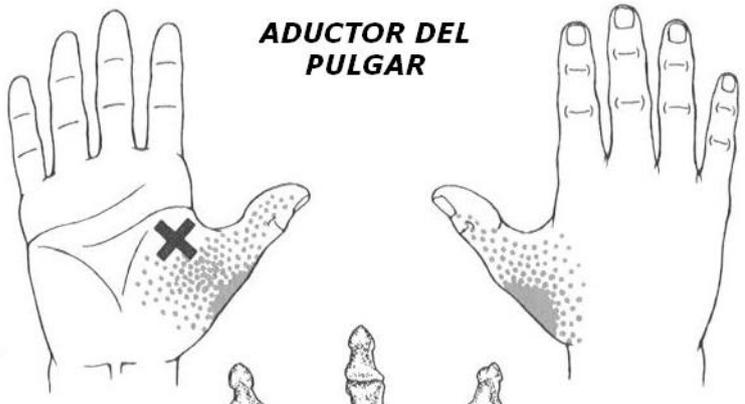

**ADUCTOR DEL PULGAR**

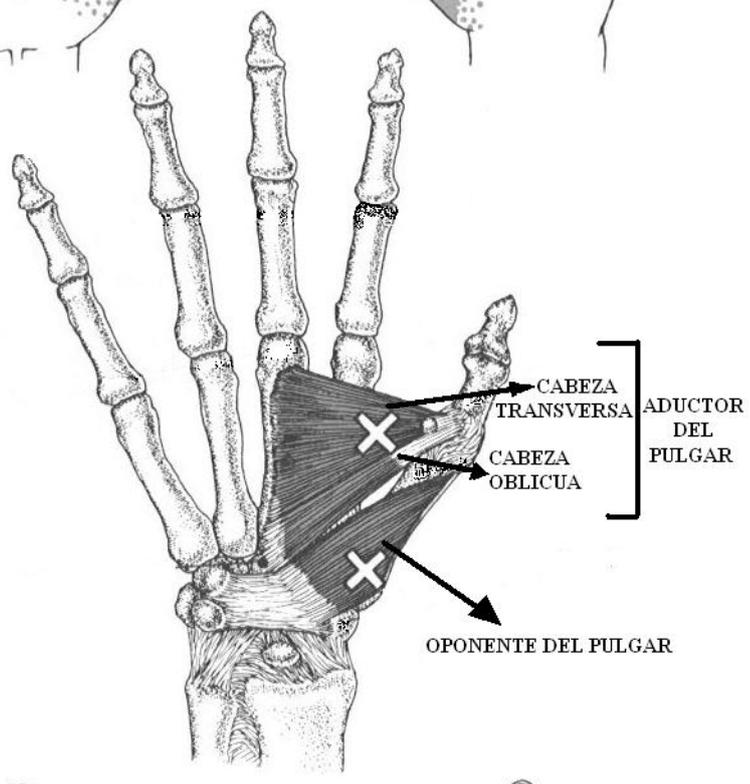

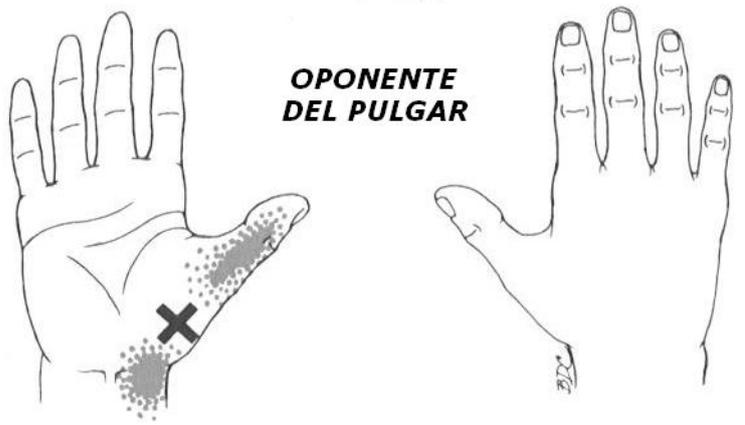

**OPONENTE DEL PULGAR**

**ANCÓNEO**

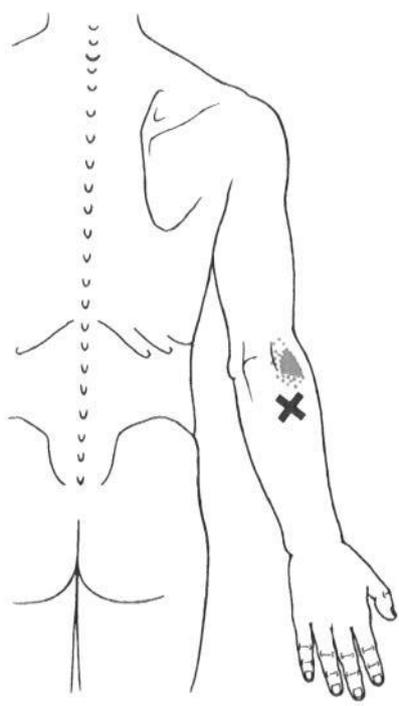

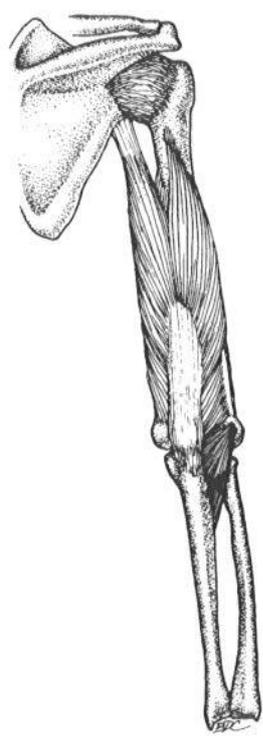

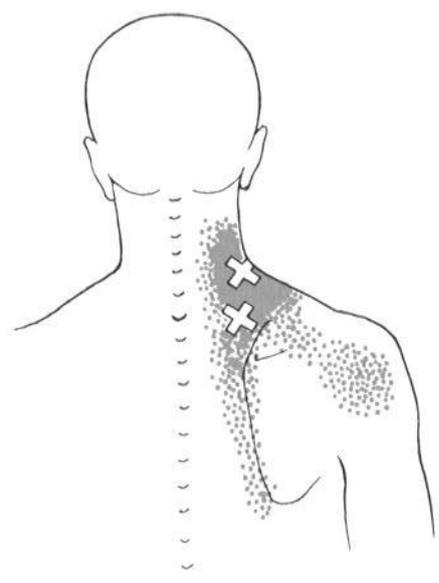

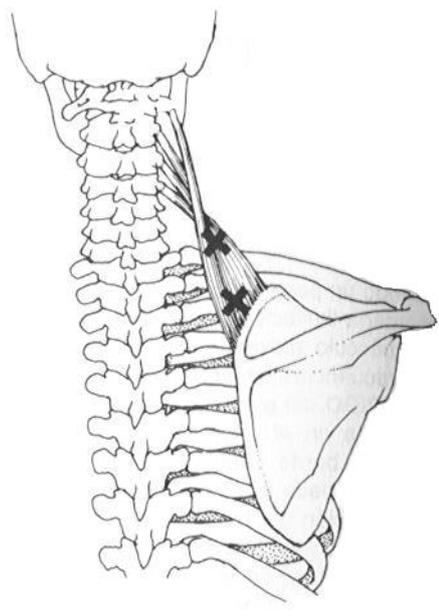

## **BICEPS BRAQUIAL**

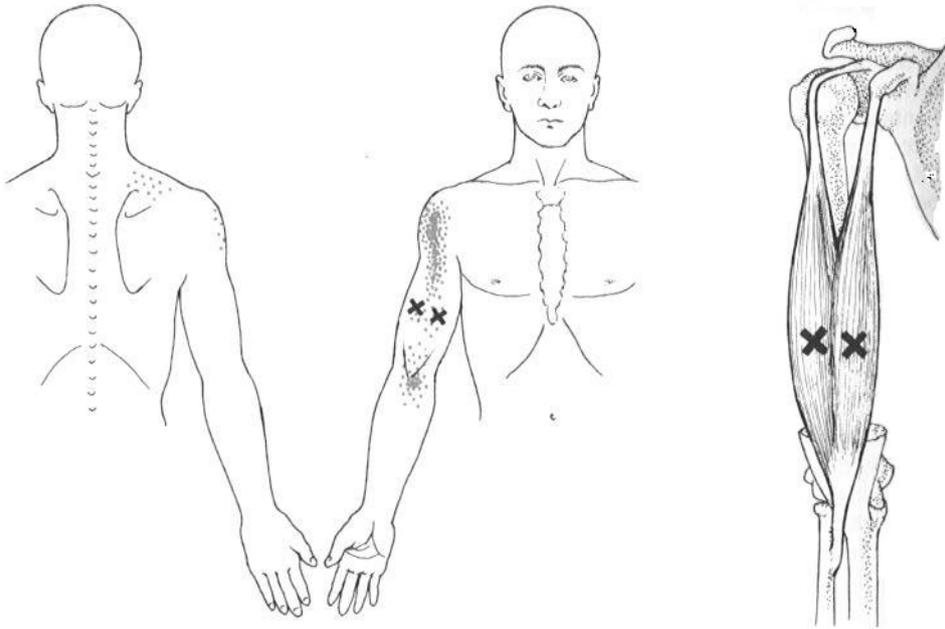

## **BRAQUIAL ANTERIOR**

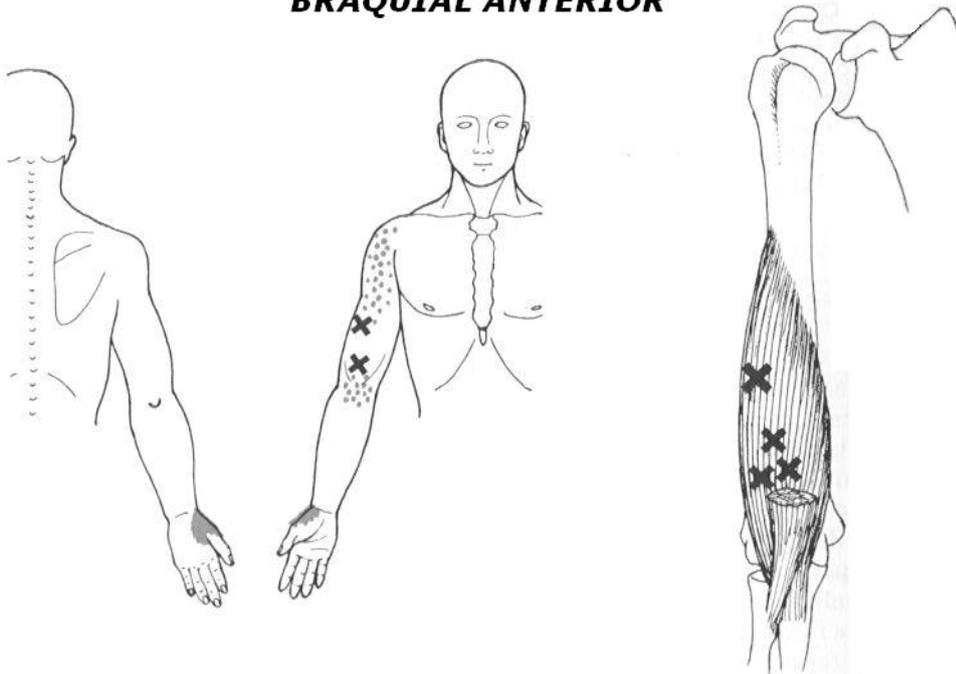

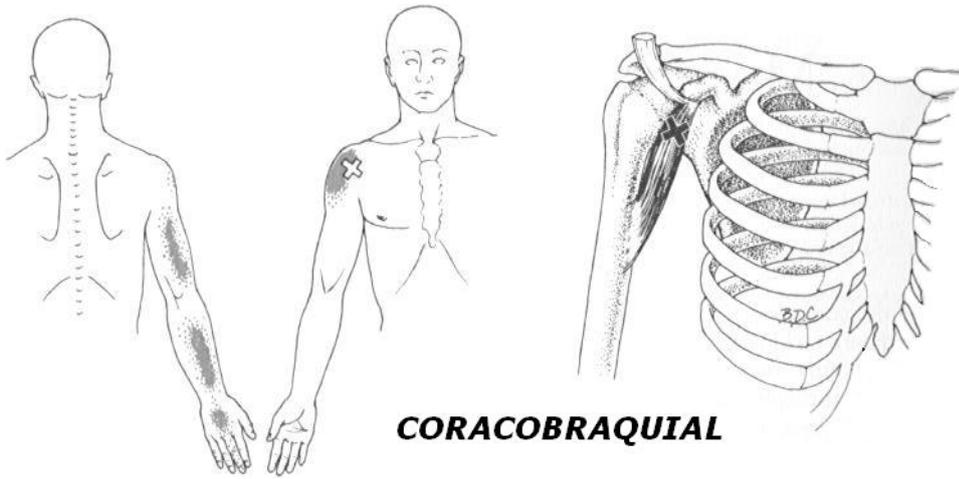

**DELTOIDES**

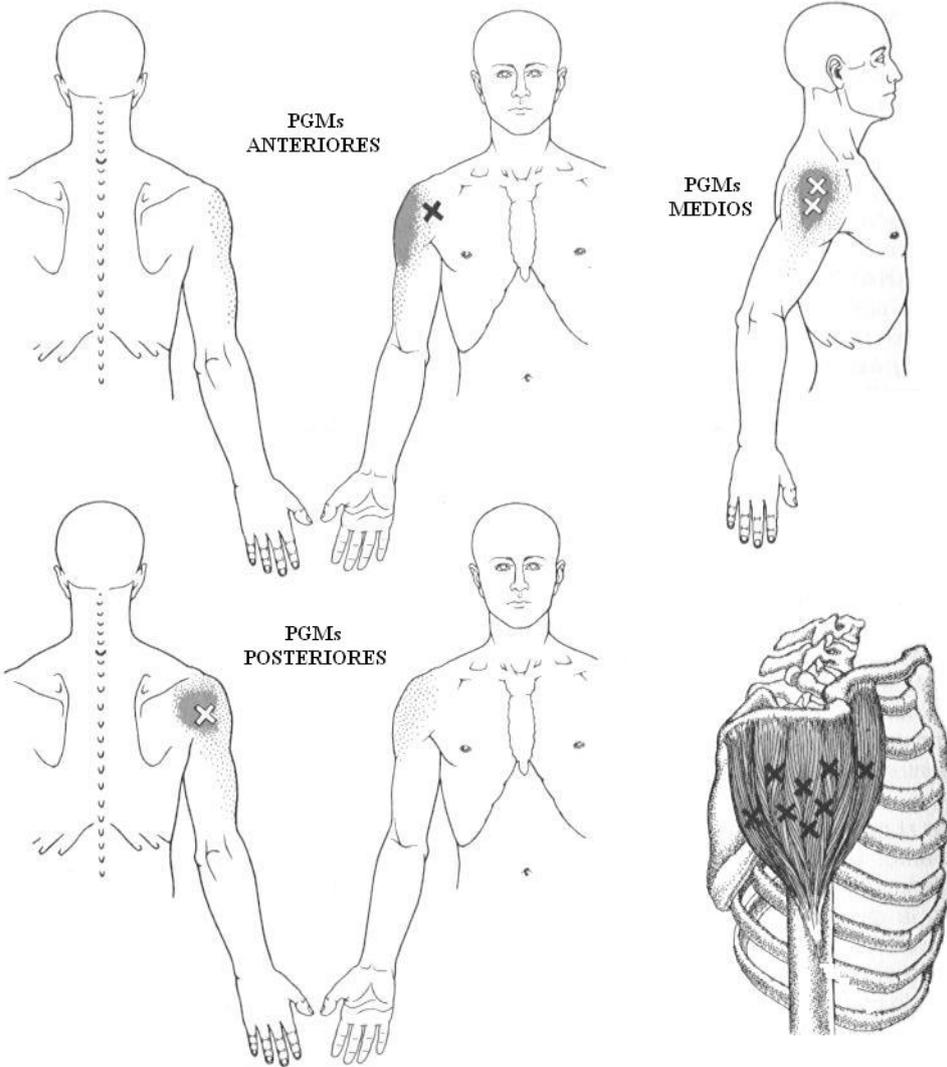

# DORSAL ANCHO

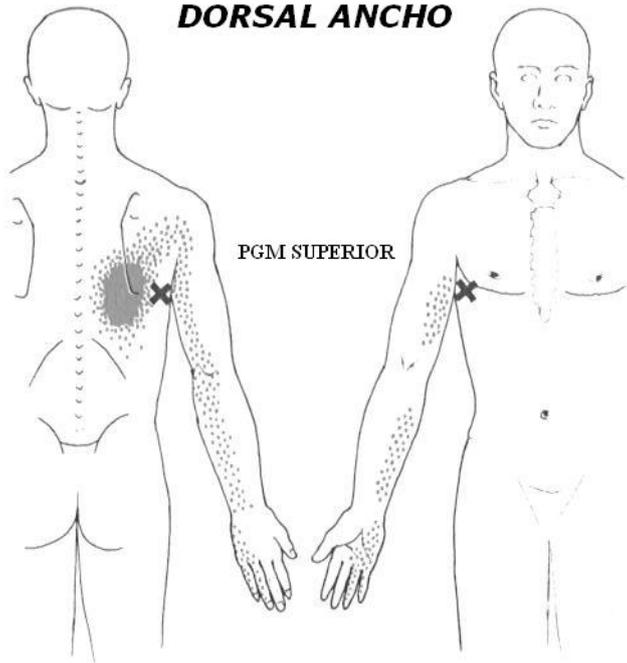

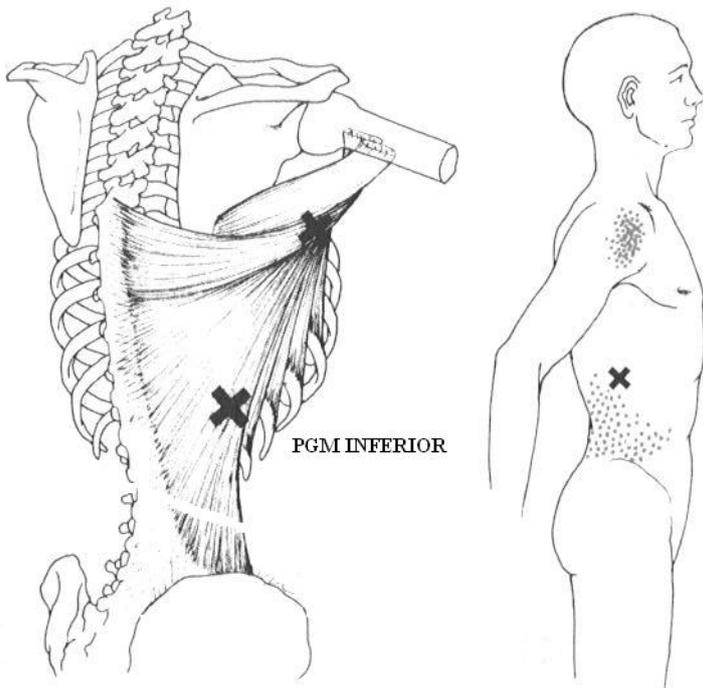

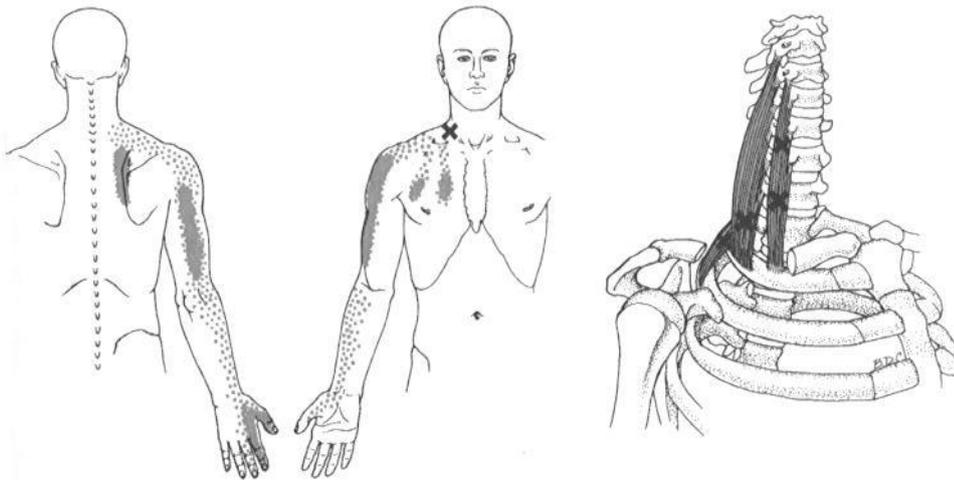

PGMs ESCALENOS ANTERIOR, MEDIO Y POSTERIOR



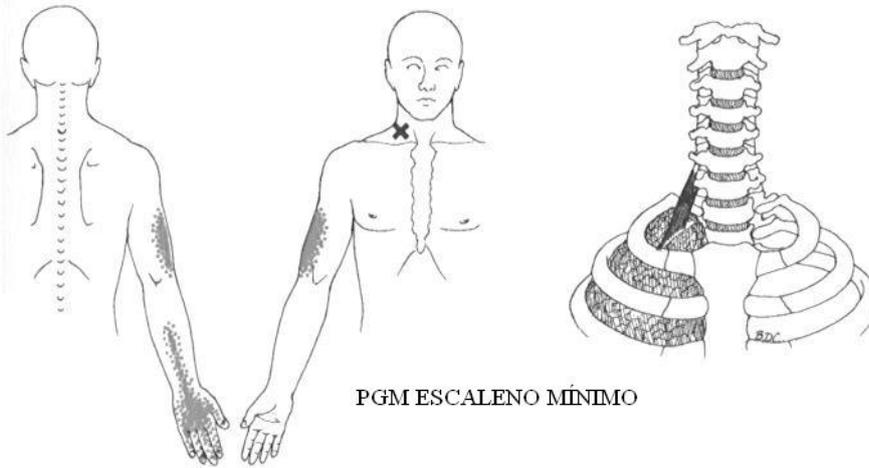

PGM ESCALENO MÍNIMO



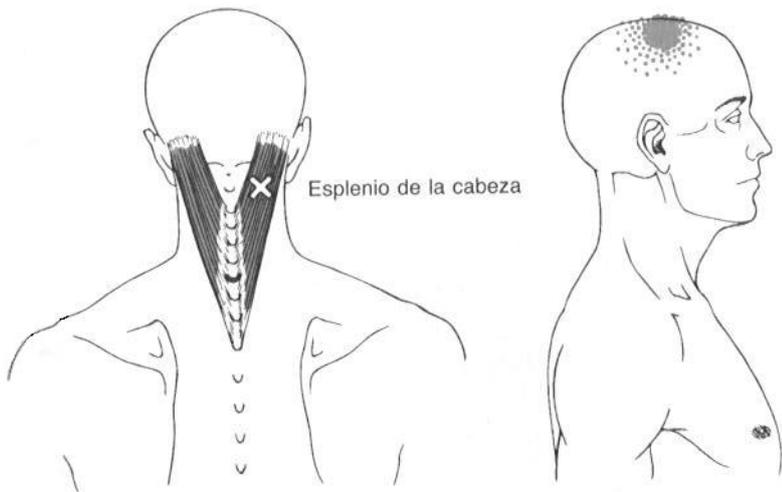

Esplenio de la cabeza



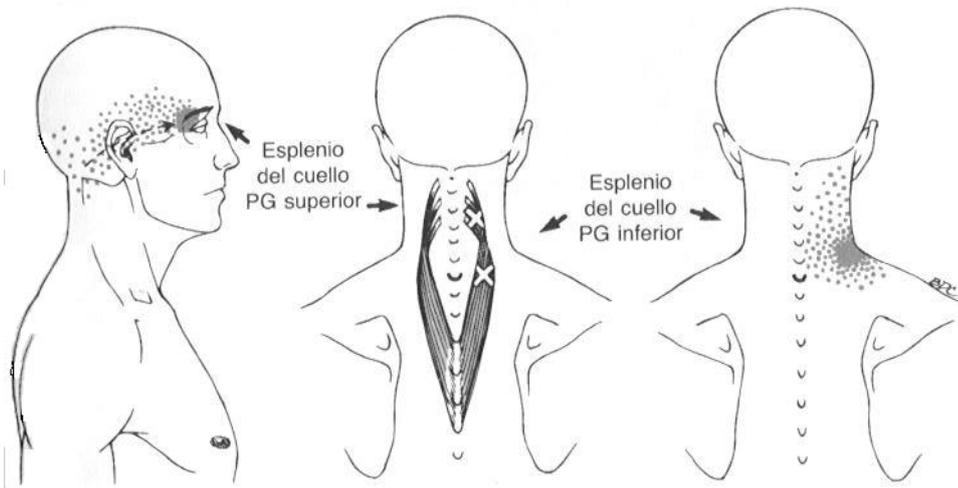

Esplenio del cuello  
PG superior

Esplenio del cuello  
PG inferior

**ESTERNAL**



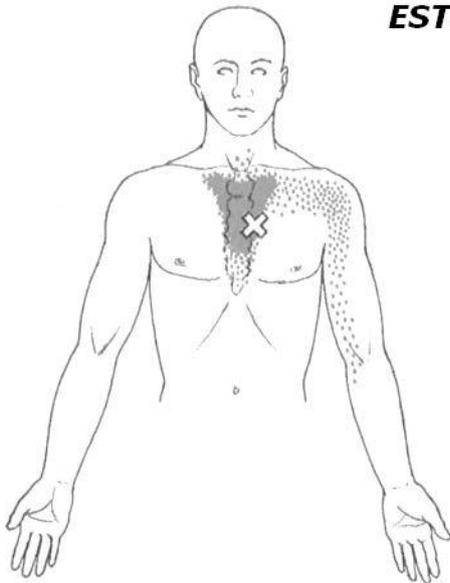

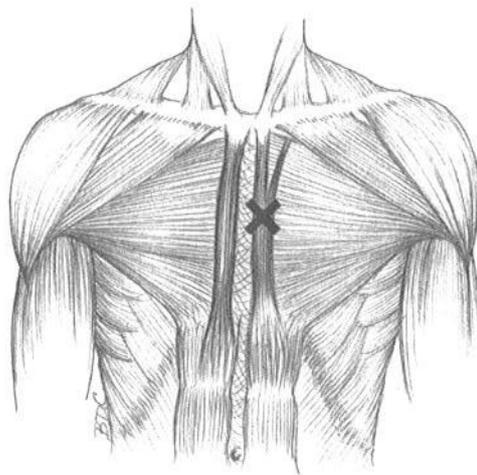

## ESTERNOCLEIDOMASTOIDEO

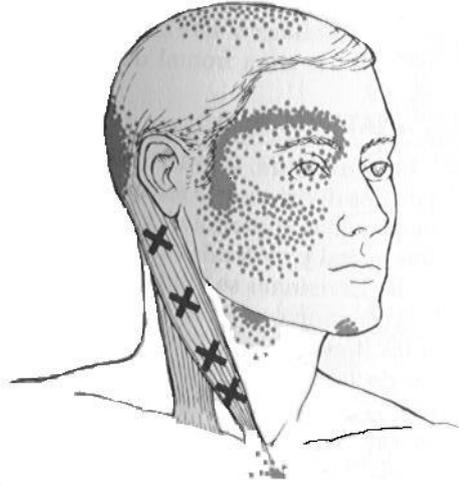

PORCIÓN CLAVICULAR

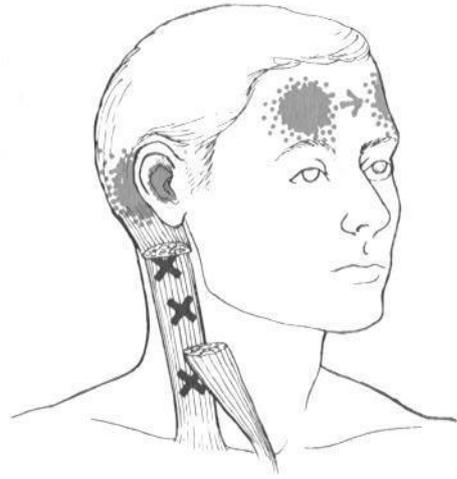

PORCIÓN ESTERNAL

## **EXTENSOR COMÚN DE LOS DEDOS**

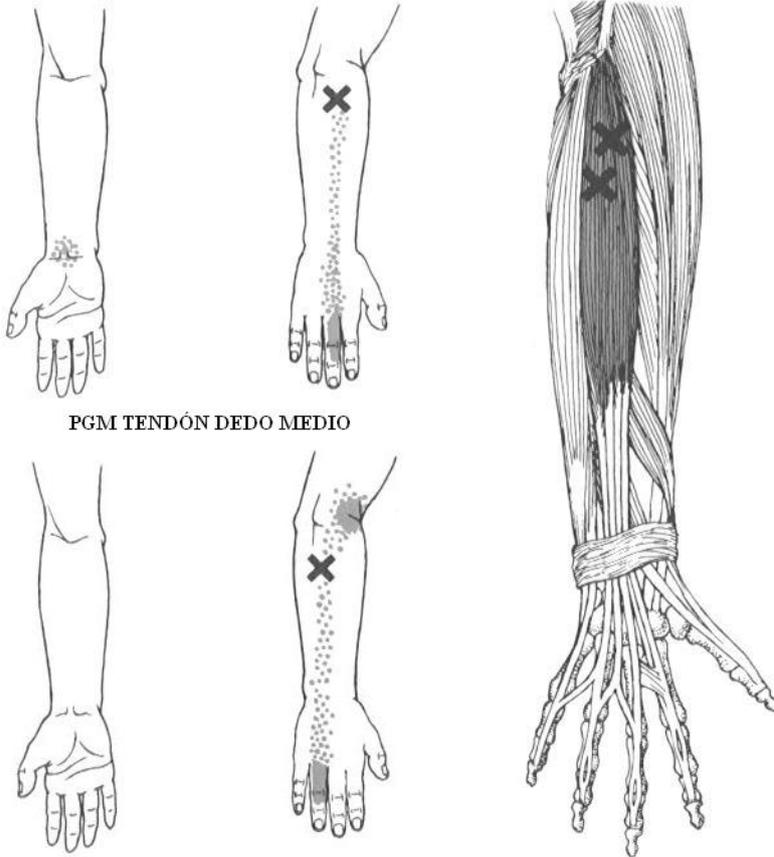

PGM TENDÓN DEDO MEDIO

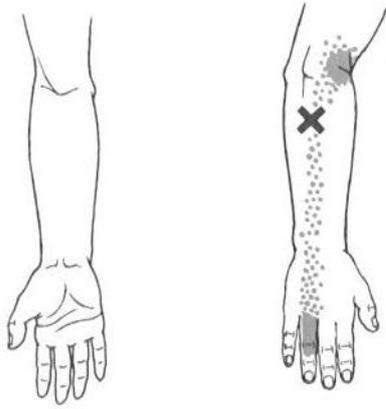

PGM TENDÓN DEDO ANULAR

## **EXTENSOR DEL ÍNDICE**

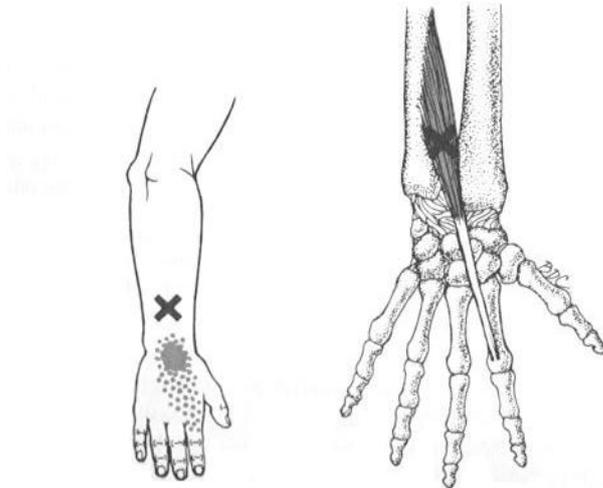

## EXTENSORES DEL CARPO



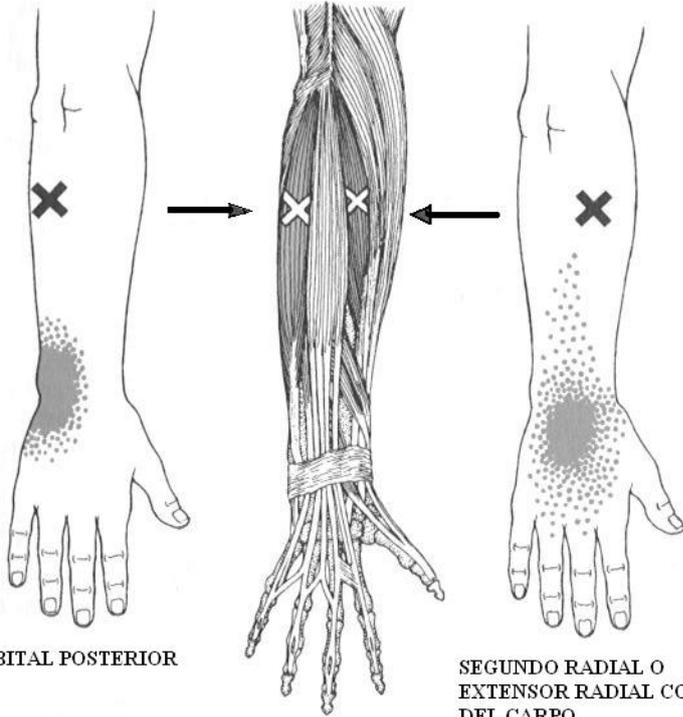

CUBITAL POSTERIOR

SEGUNDO RADIAL O  
EXTENSOR RADIAL CORTO  
DEL CARPO

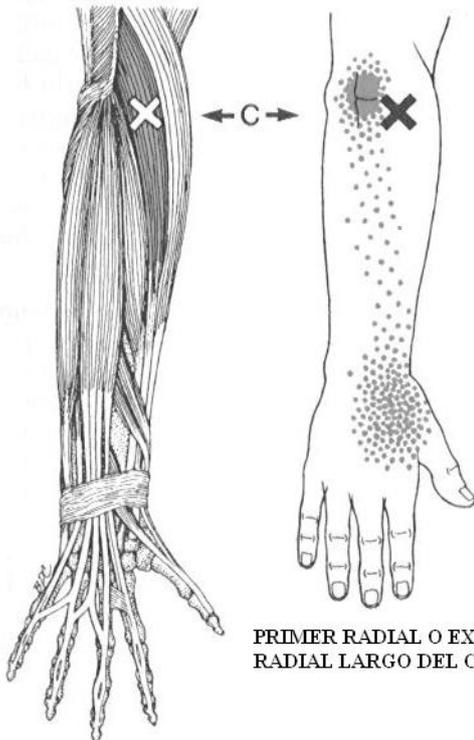

PRIMER RADIAL O EXTENSOR  
RADIAL LARGO DEL CARPO.

**PRONADOR REDONDO Y  
FLEXOR LARGO DEL PULGAR**

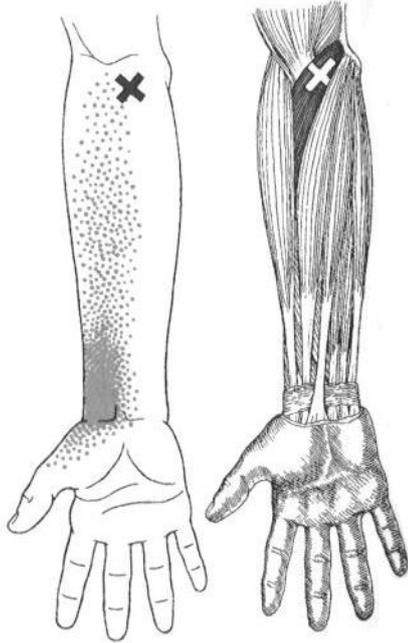

PRONADOR REDONDO

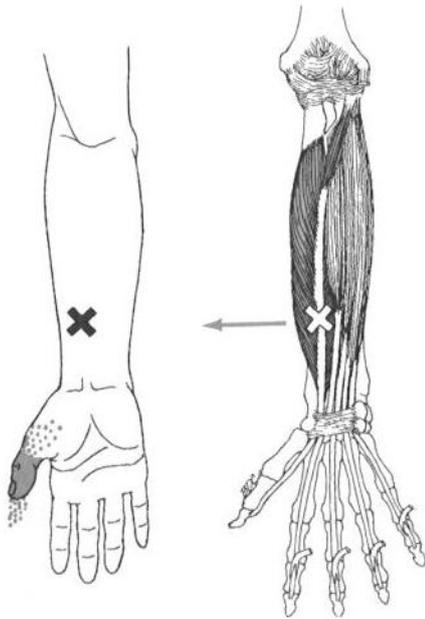

FLEXOR LARGO DEL PULGAR

## **INFRAESPINOSO**

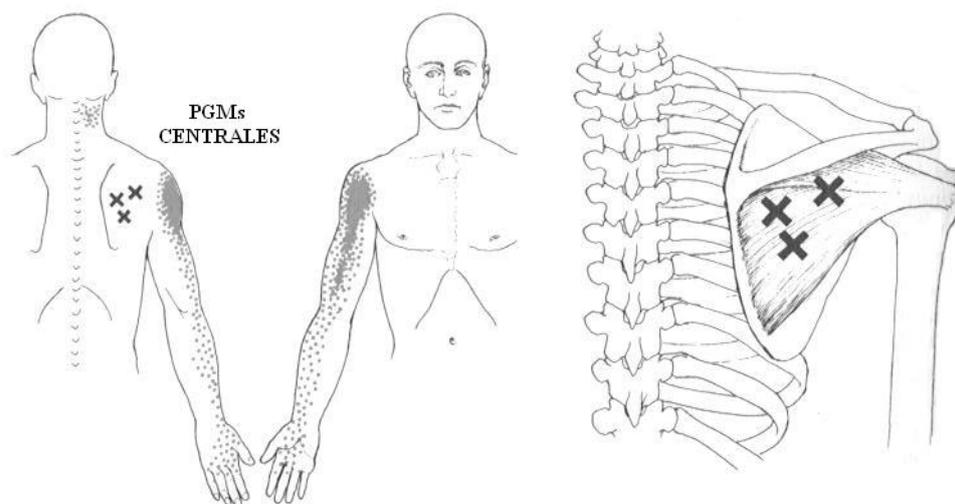

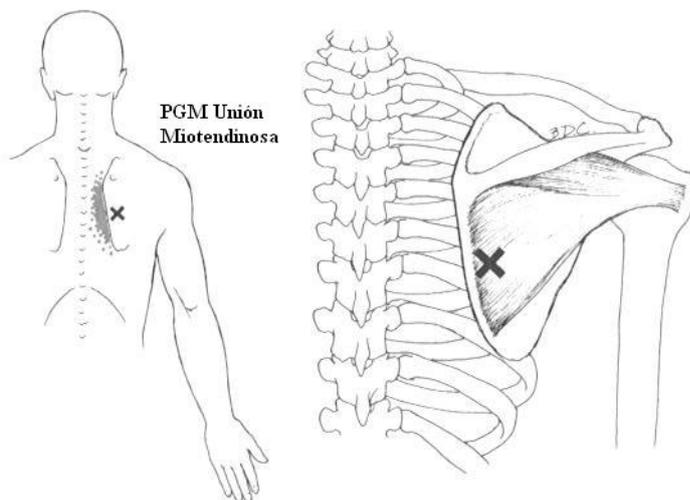

## **INTERCOSTALES**



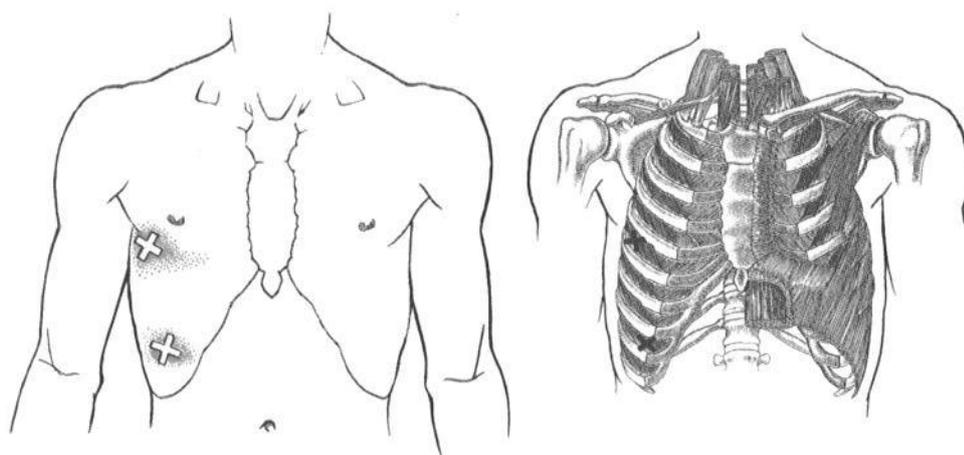

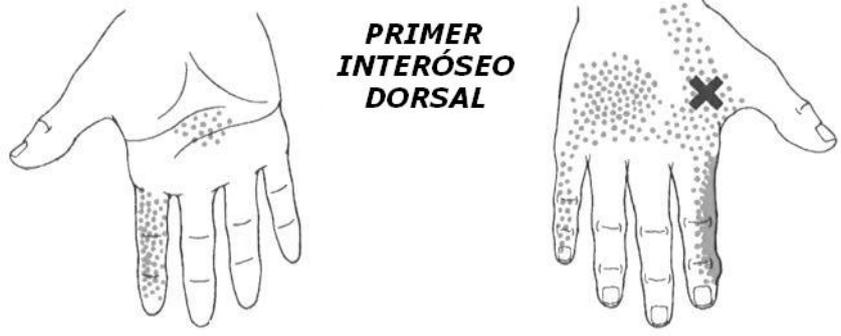

**PRIMER  
INTERÓSEO  
DORSAL**



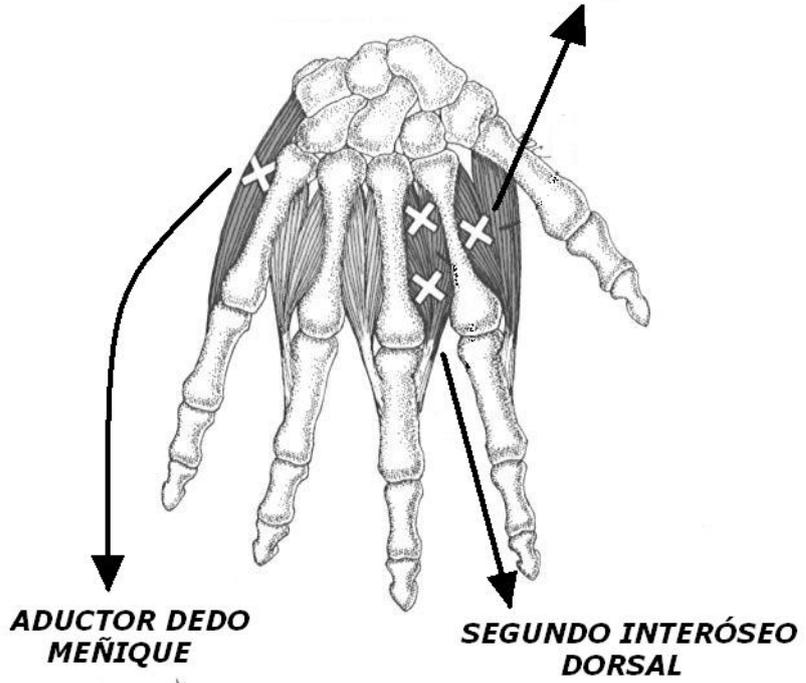

**ADUCTOR DEDO  
MEÑIQUE**

**SEGUNDO INTERÓSEO  
DORSAL**





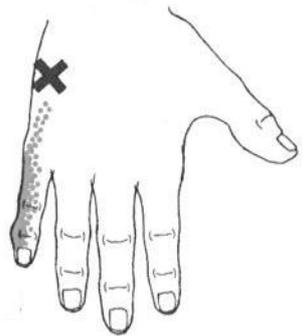

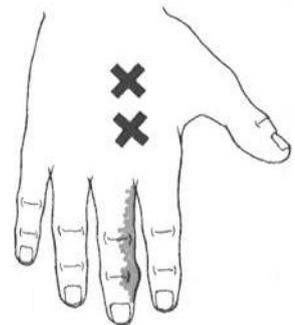

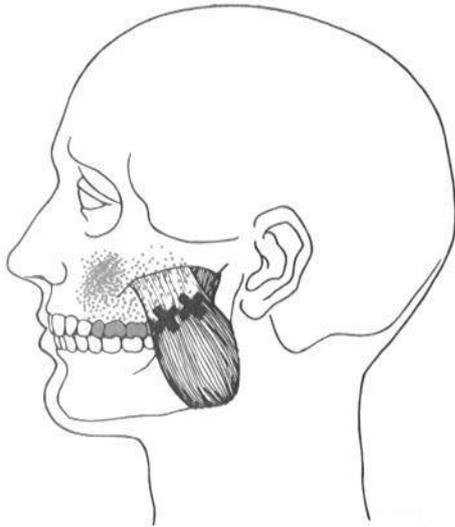

PGM insercionales parte superior porción superficial.



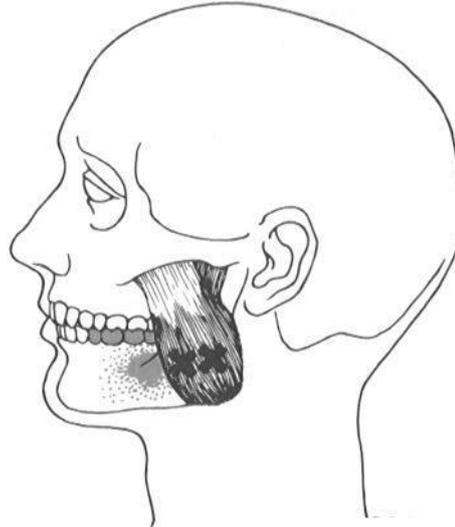

PGM centrales de la porción superficial



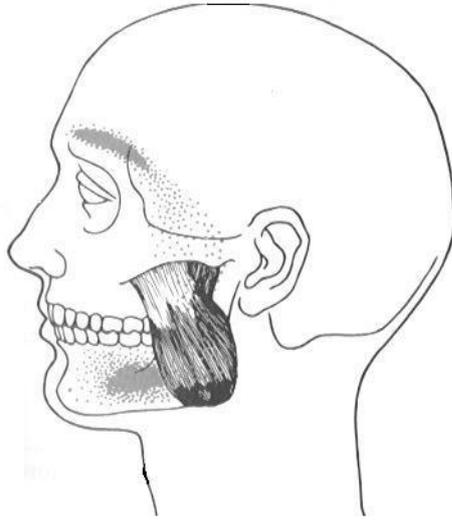

PGM insercionales parte inferior porción superficial



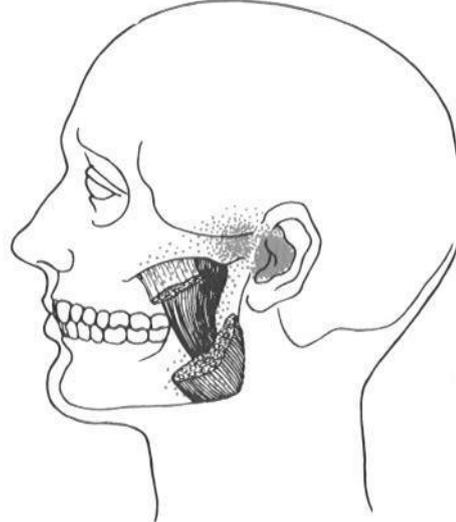

PGM parte posterior y superior de la porción profunda

## MASETERO

**MÚSCULOS  
DORSO-  
LUMBARES**



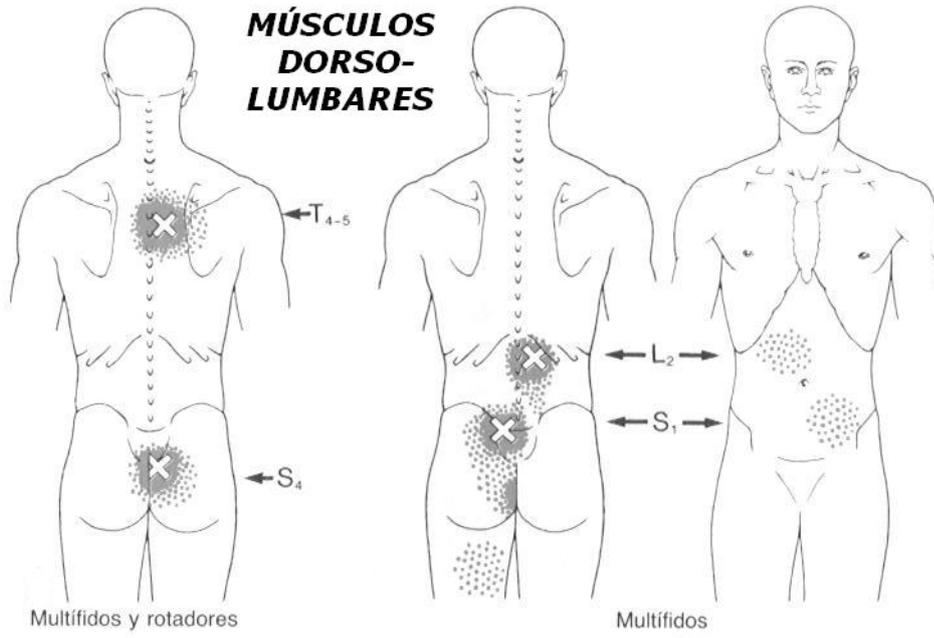

# MÚSCULOS TORACODORSALES



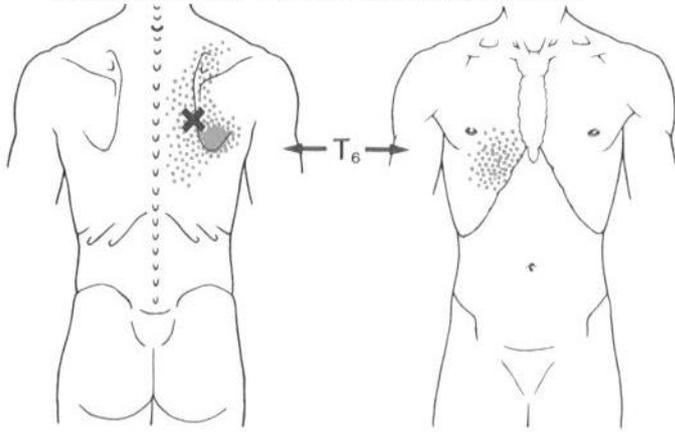

Iliocostal torácico



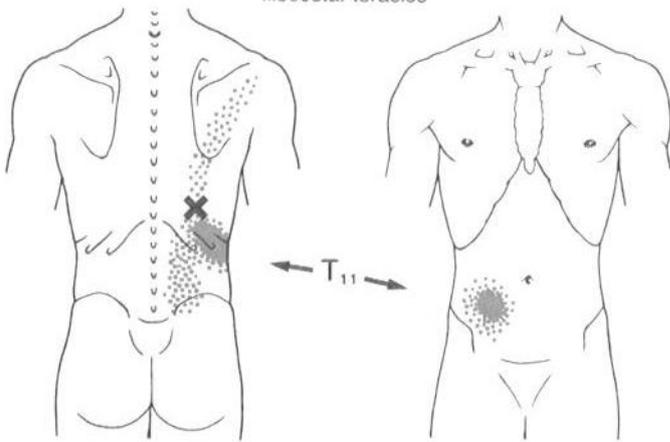

Iliocostal torácico



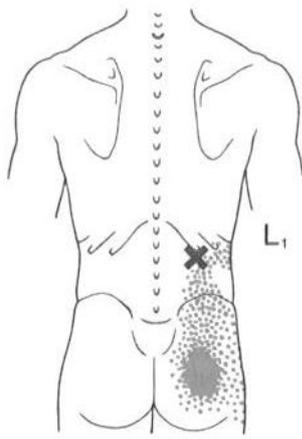

Iliocostal lumbar

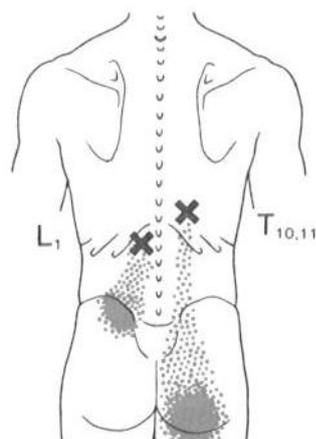

Longísimo del tórax

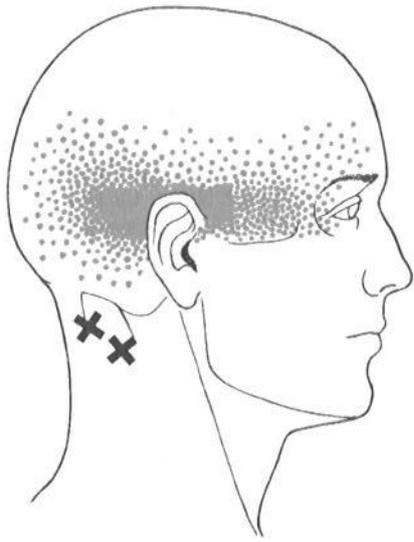

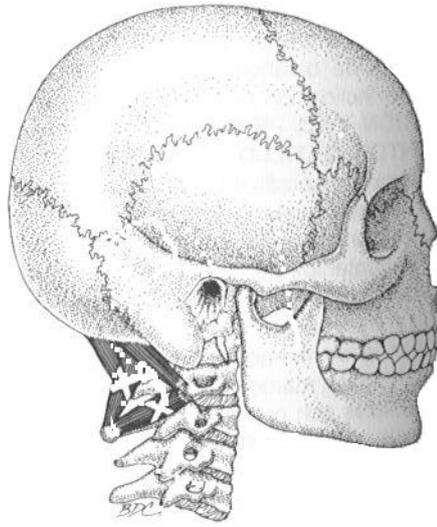

MÚSCULOS SUBOCCIPITALES

**PALMAR MAYOR Y CUBITAL ANTERIOR**



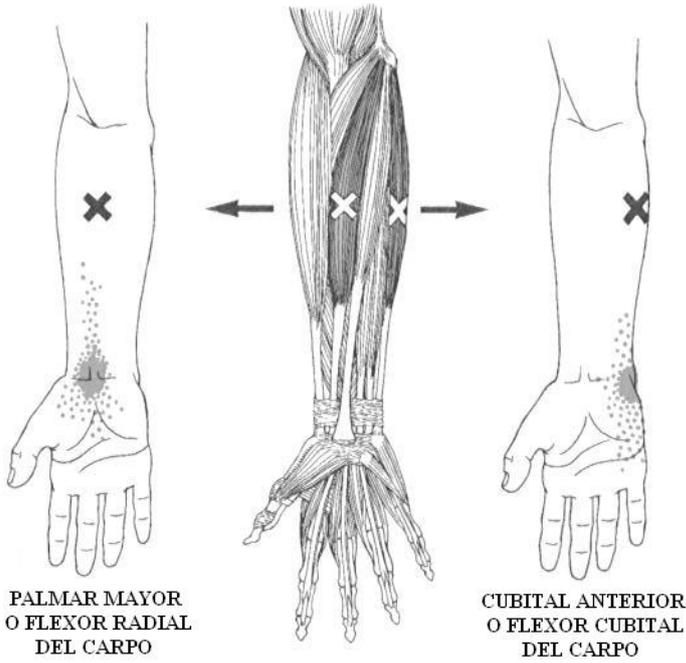

**FLEXOR COMÚN SUPERFICIAL Y PROFUNDO  
DE LOS DEDOS**



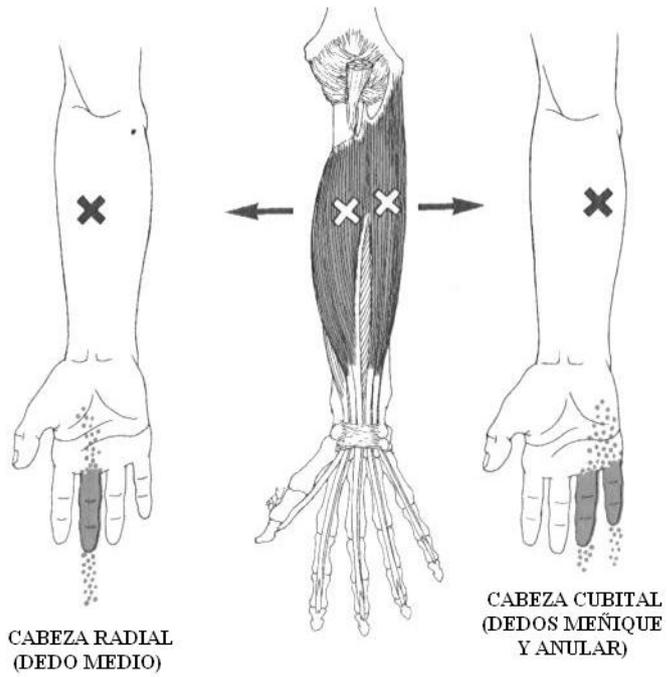

**PALMAR MENOR O LARGO**



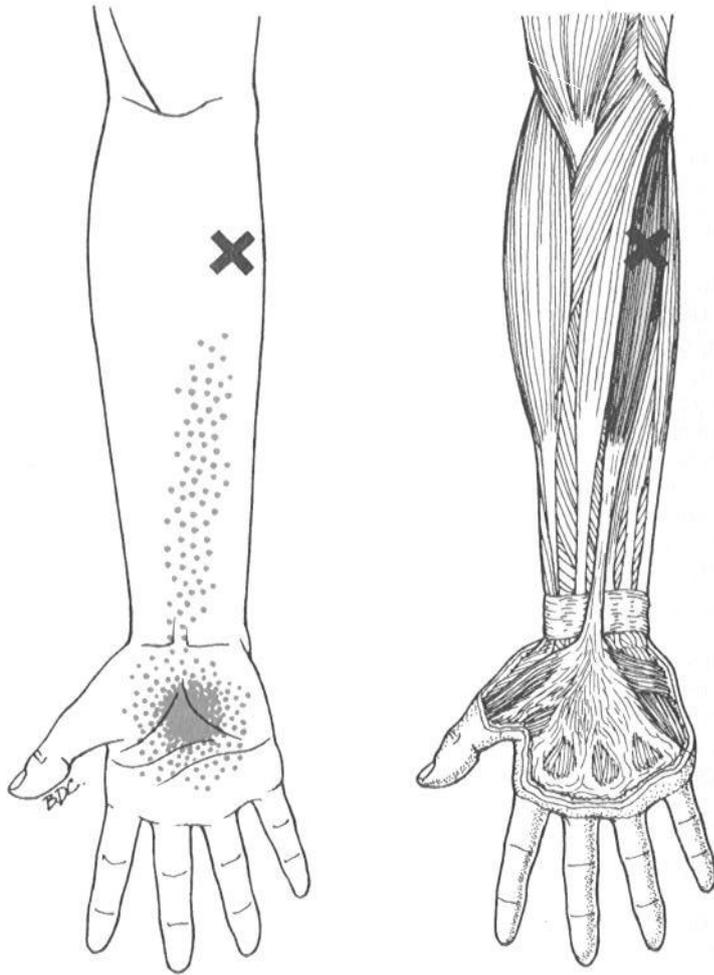

# PATRÓN COMPUESTO LUMBAR



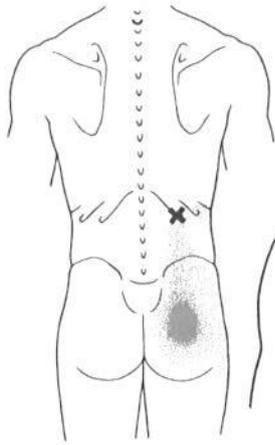

ILICOSTAL LUMBAR



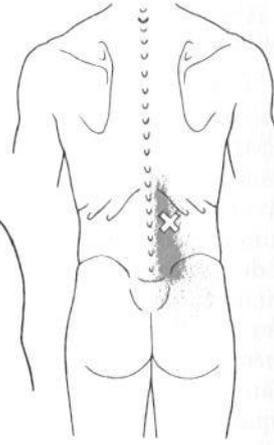

ILIOPSOAS

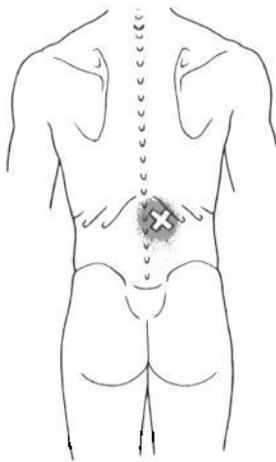

MULTÍFIDO L2

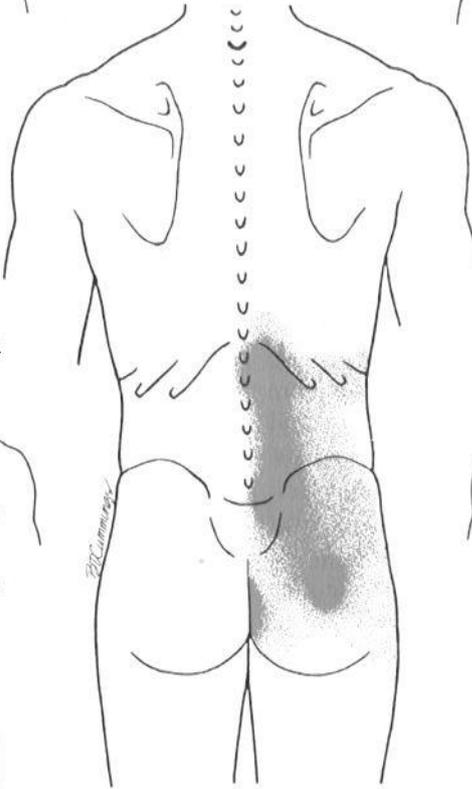

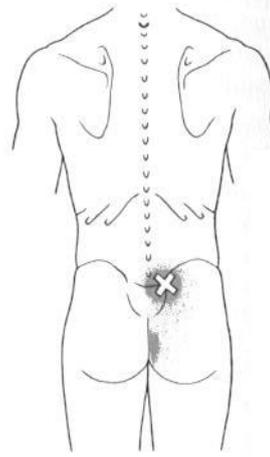

MULTÍFIDO S1

## **PATRÓN COMPUESTO REGIÓN GLÚTEA**



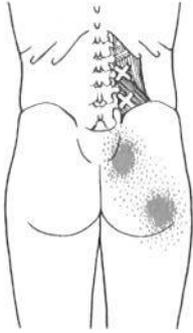

**CUADRADO LUMBAR  
PROFUNDO**



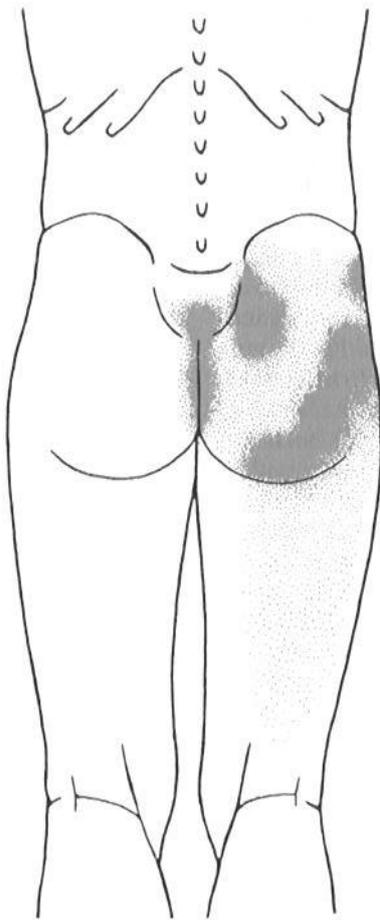

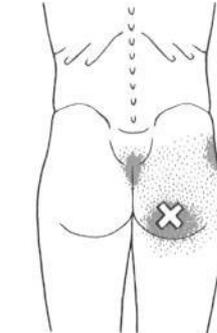

**PGM2 GLÚTEO MAYOR**



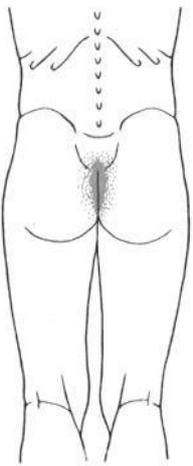

**ELEVADOR DEL ANO**



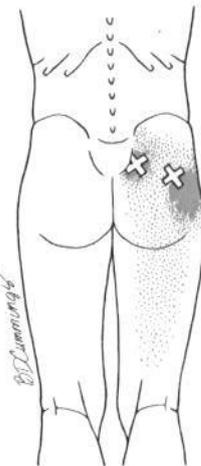

**PISIFORME**

*BDLumbaring6*

# PECTORAL MAYOR



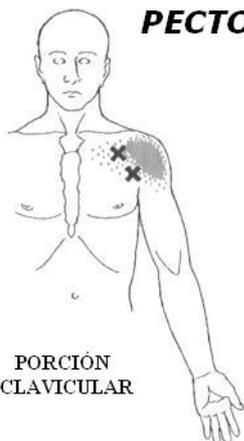

PORCIÓN  
CLAVICULAR



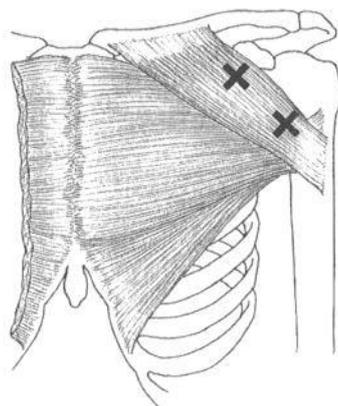

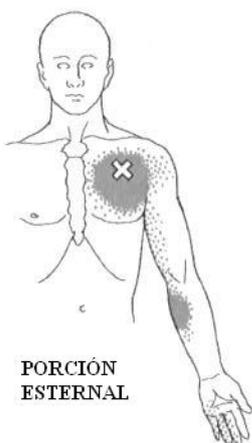

PORCIÓN  
ESTERNAL



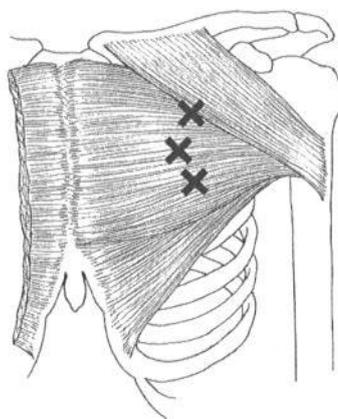

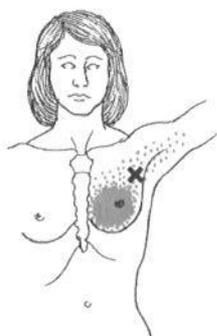

PORCIÓN  
ABDOMINAL

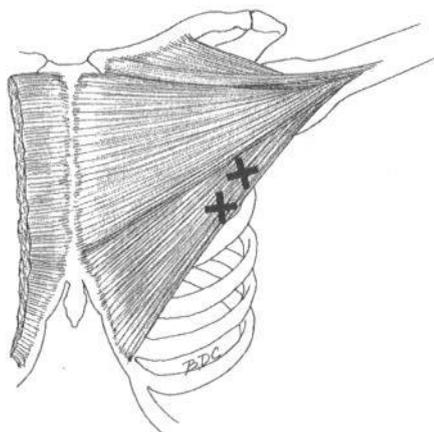

**PECTORAL MENOR**

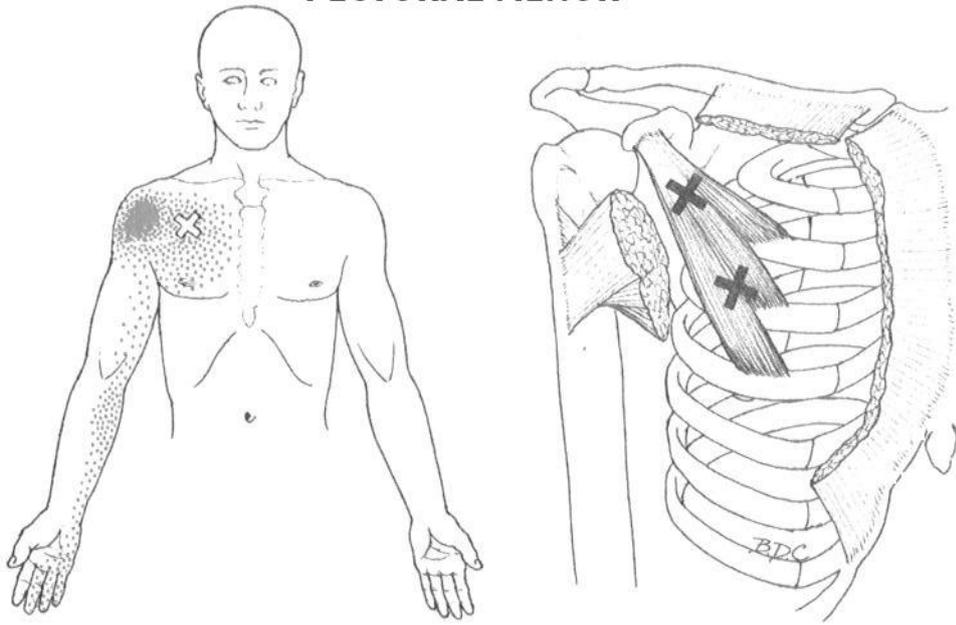

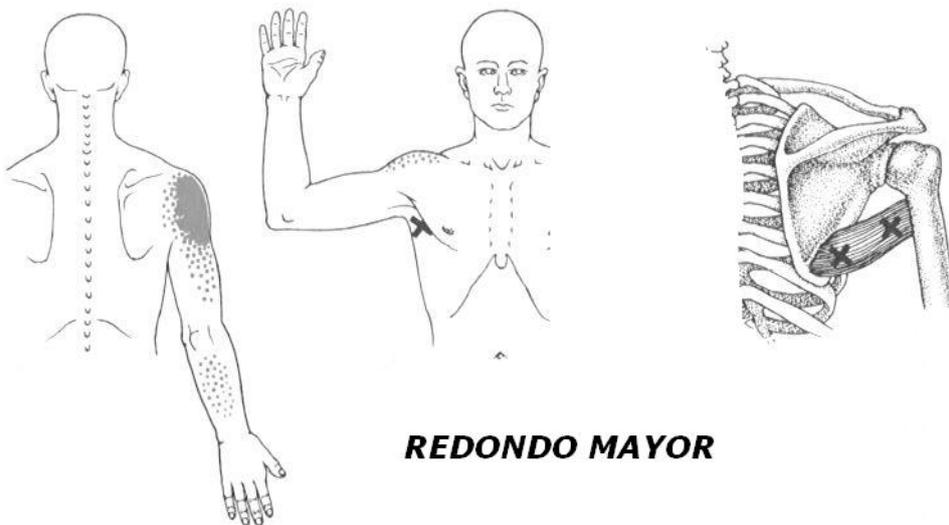

**REDONDO MAYOR**

**REDONDO MENOR**

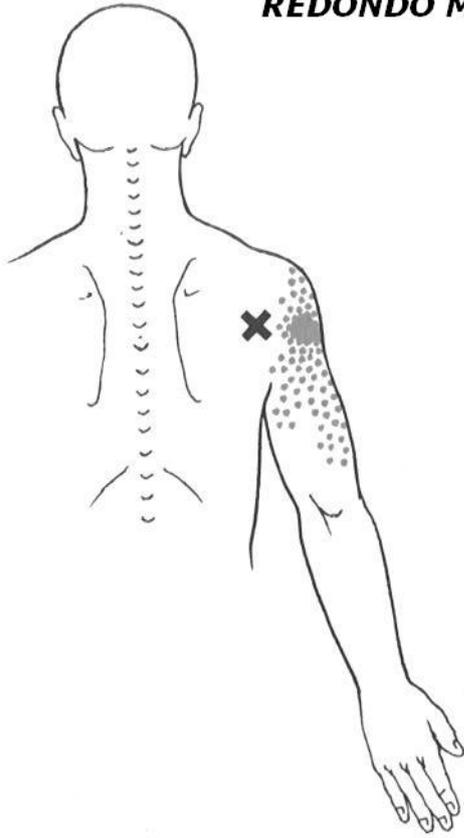

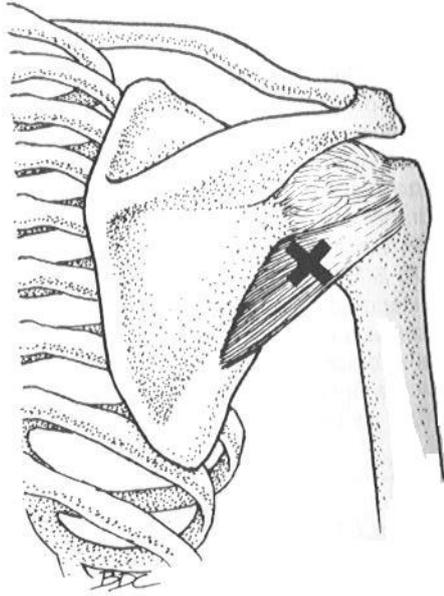

**ROMBOIDES**

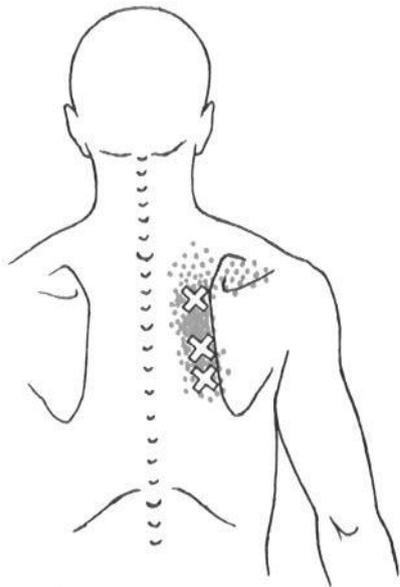

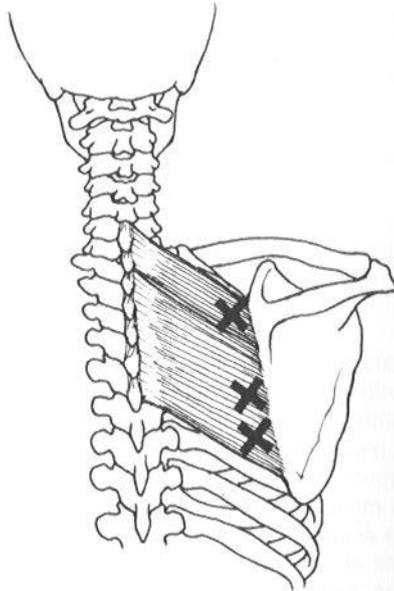

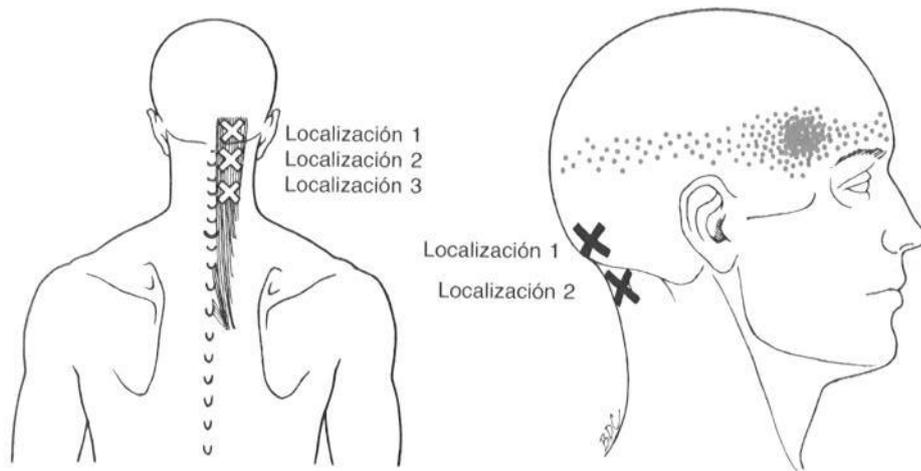

SEMIESPINOSO DE LA CABEZA SUPERIOR

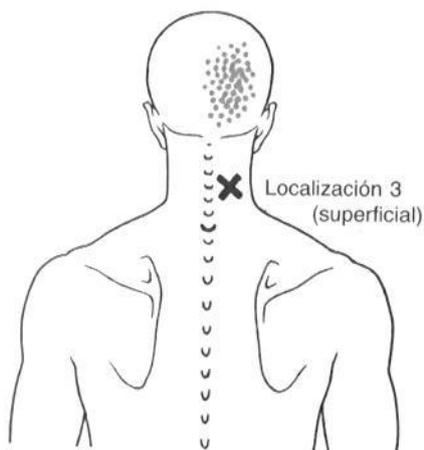

SEMIESPINOSO DE LA CABEZA MEDIO

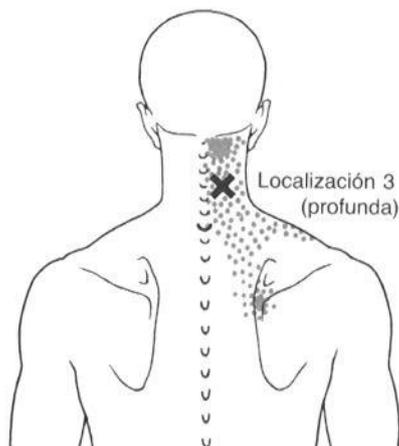

MULTÍFIDOS

**SERRATO  
MAYOR O  
ANTERIOR**



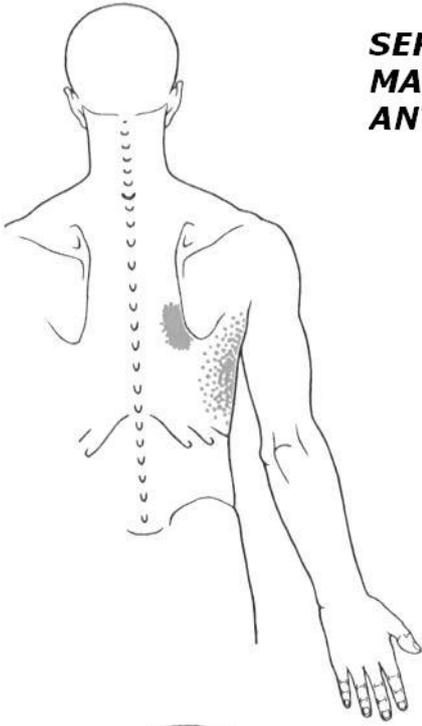

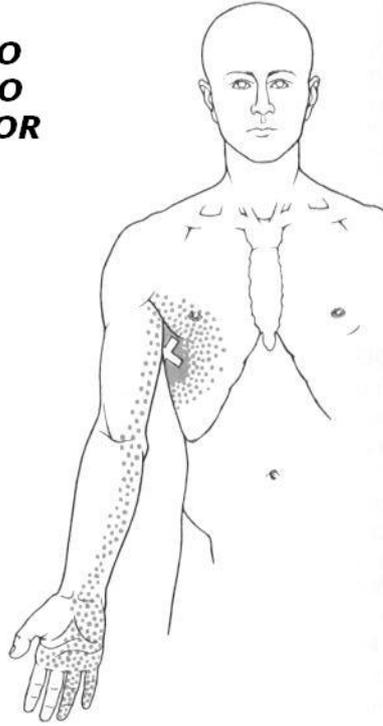

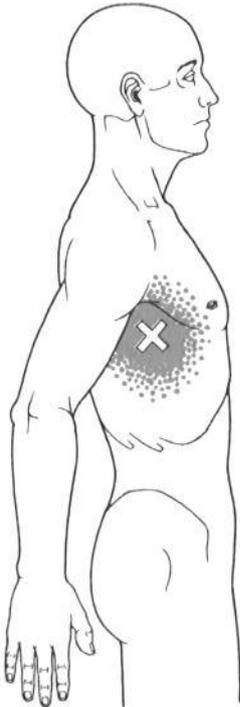

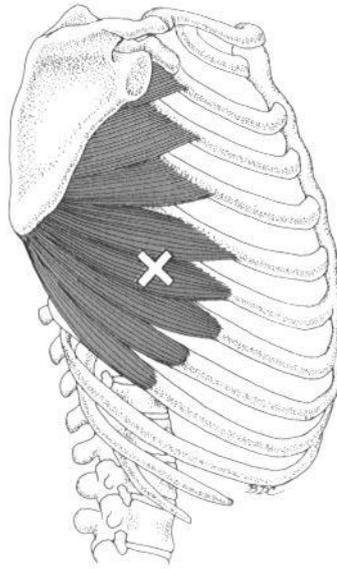

**SERRATO POSTERO-INFERIOR**



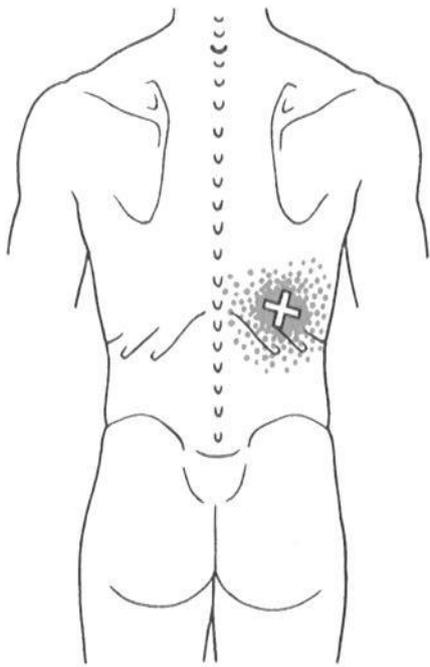

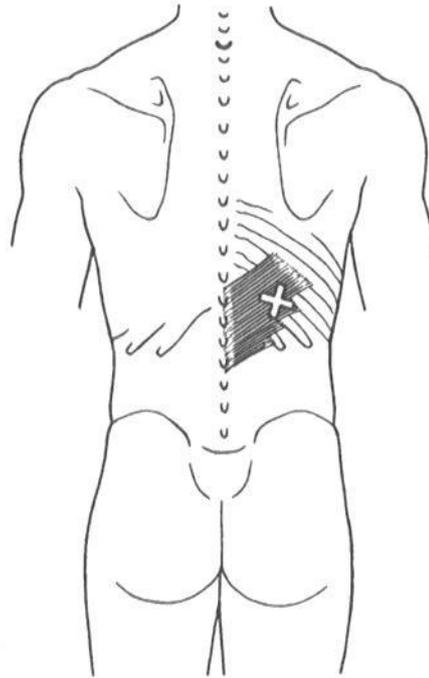

**SERRATO  
POSTEROSUPERIOR**

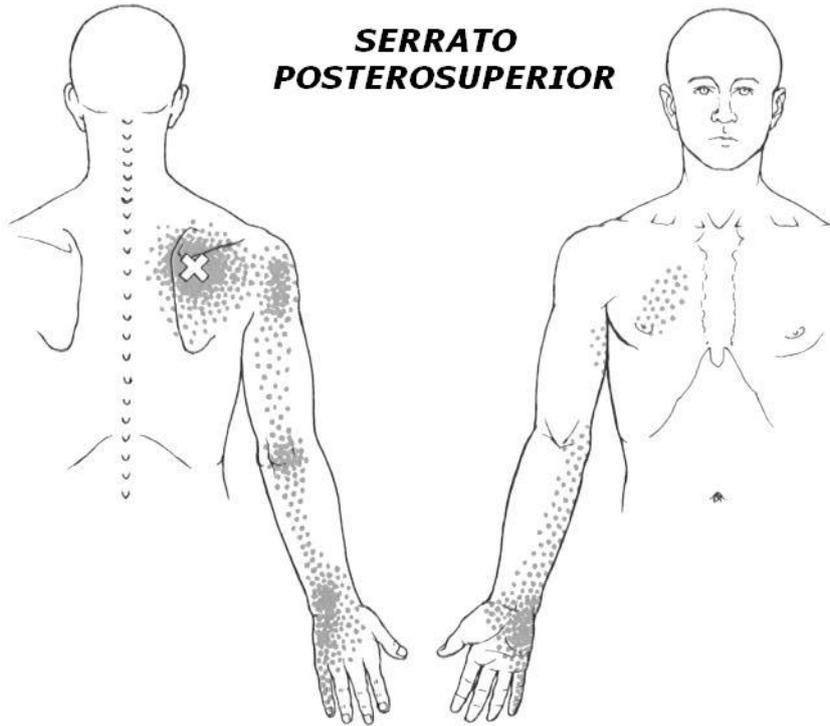

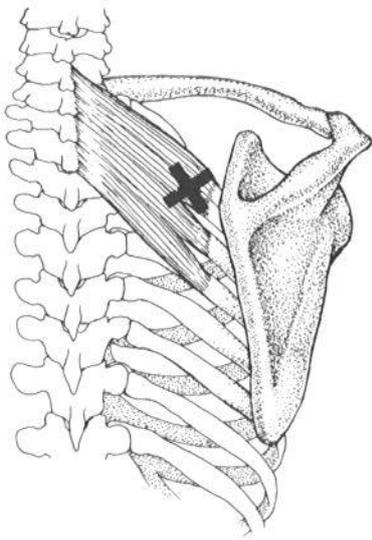

Punto gatillo palpable



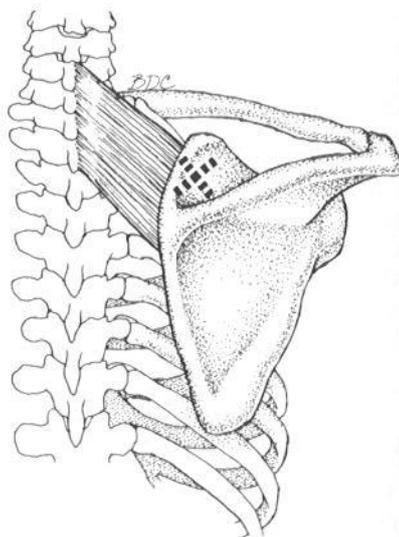

Punto gatillo no palpable

**SUBCLAVIO**

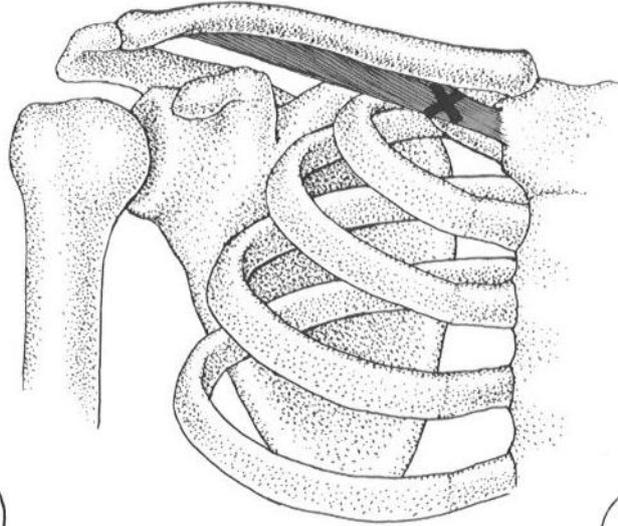

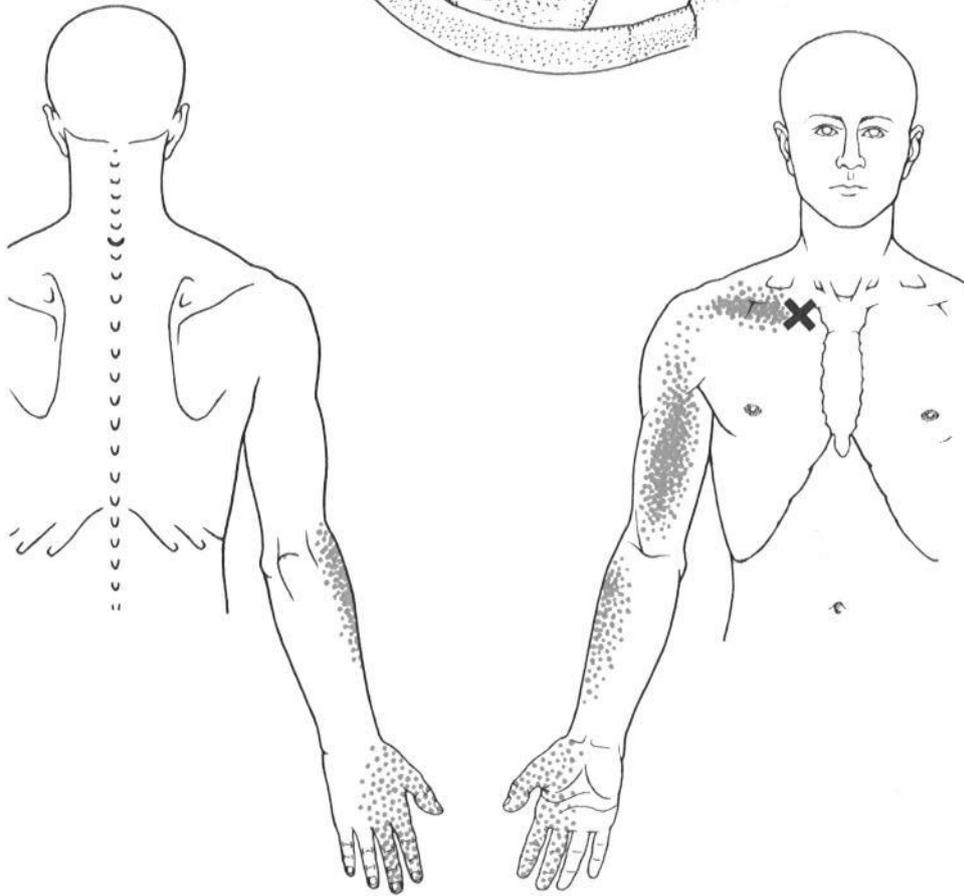

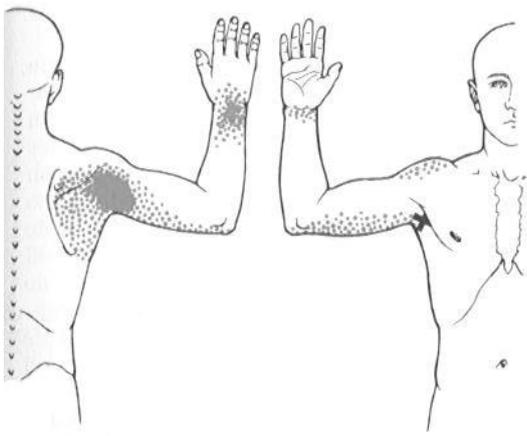

**SUBESCAPULAR**



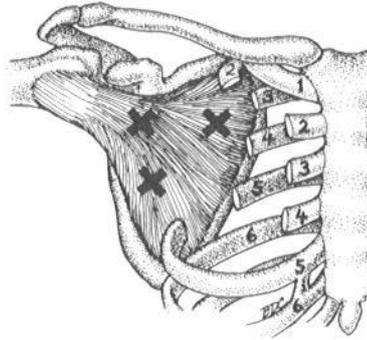

**SUPINADOR CORTO**

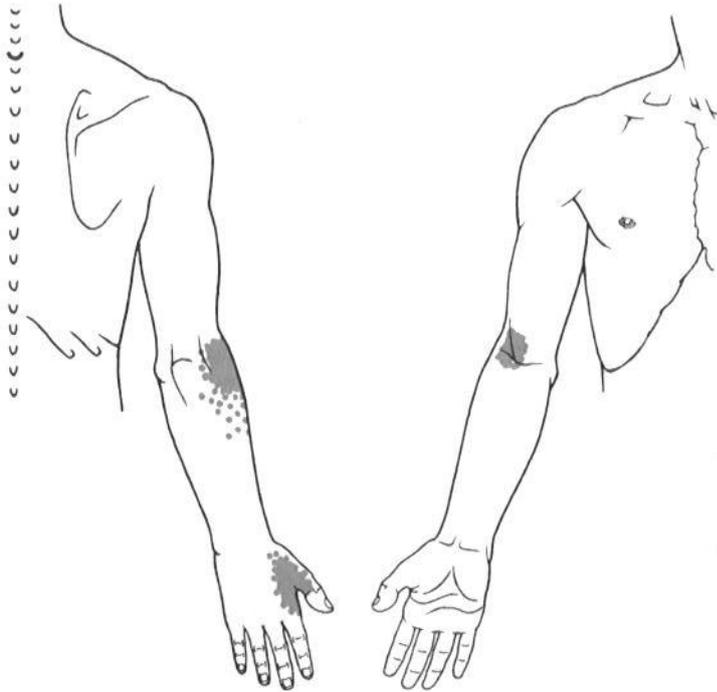

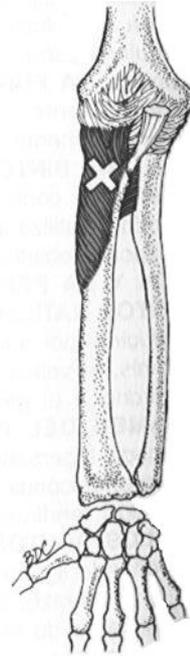

**SUPINADOR LARGO  
O BRAQUIORADIAL**

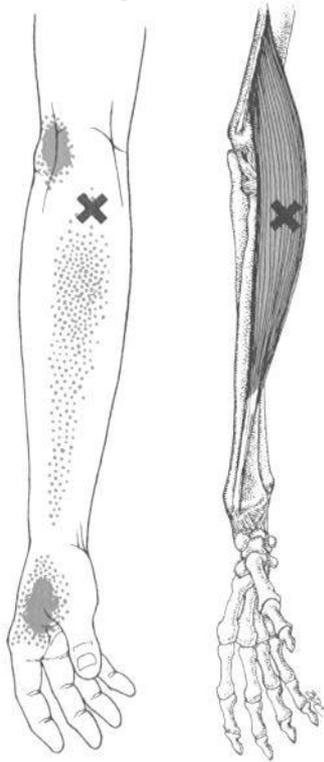

**SUPRAESPINOSO**

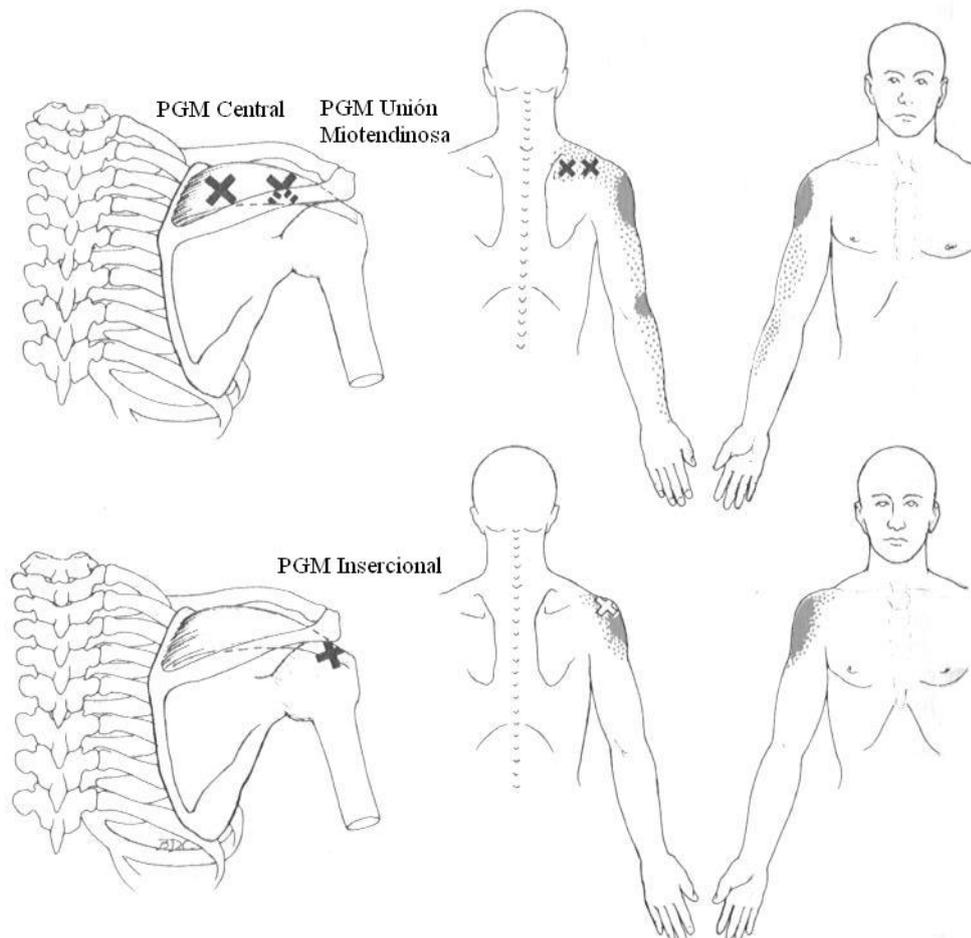

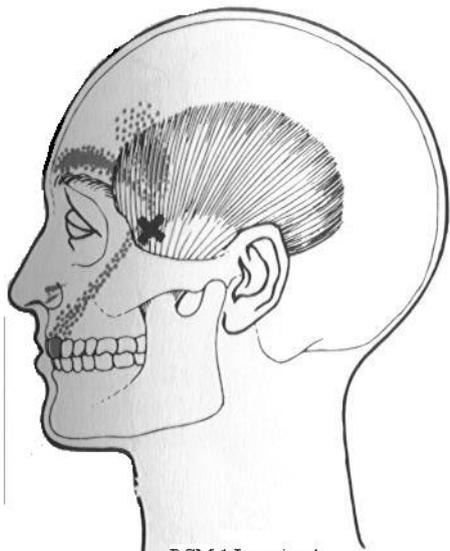

PGM 1 Insercional



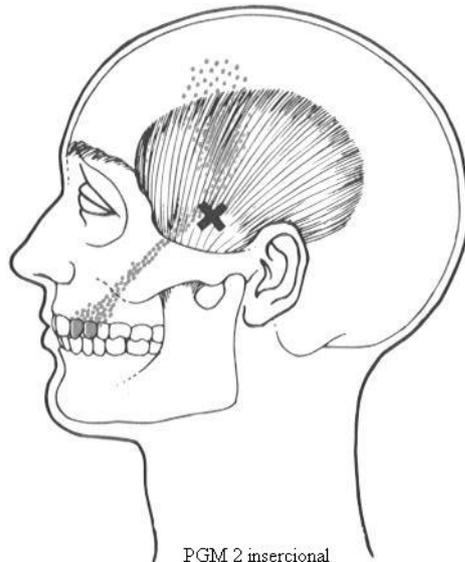

PGM 2 insercional

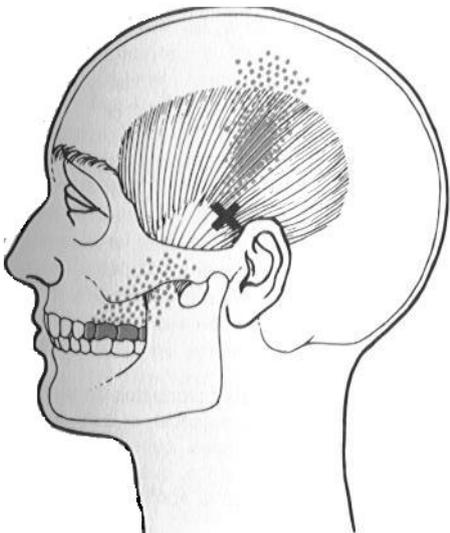

PGM 3 insercional



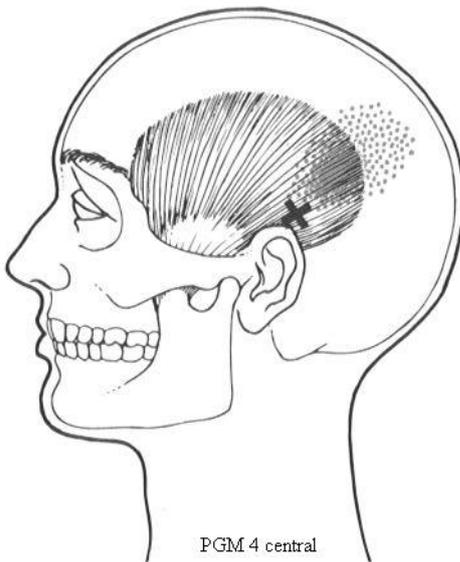

PGM 4 central

## **TRICEPS BRAQUIAL**



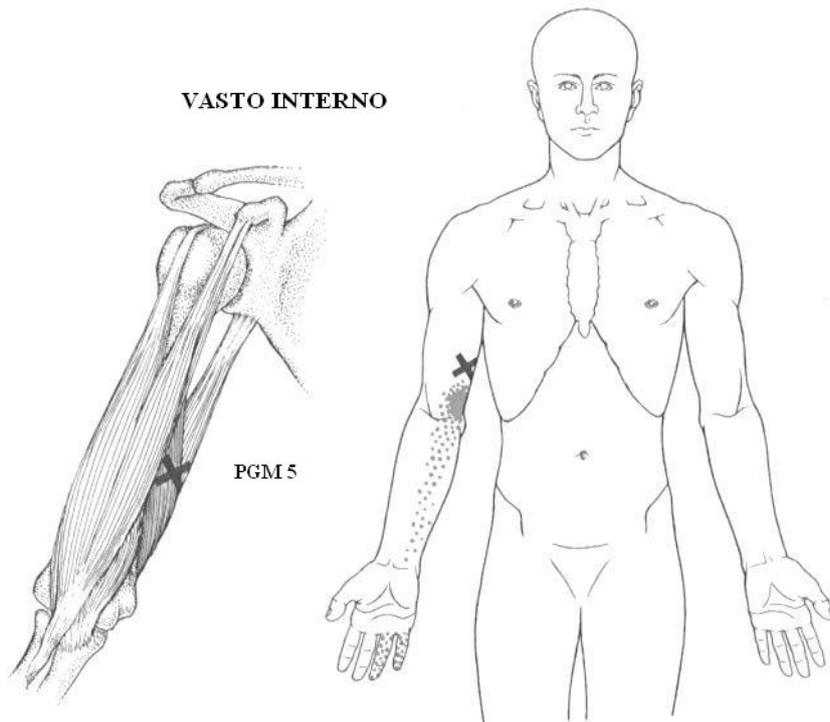

[WWW.FISIOKINESITERAPIA.BIZ](http://WWW.FISIOKINESITERAPIA.BIZ)