DEFINIZIONE

La pelvi è una cavità delimitata da pareti ossee e muscolari in cui sono contenuti gli organi dell'apparato genitale e la parte più distale degli apparati urinario e digerente.

GRANDE PELVI

PICCOLA PELVI



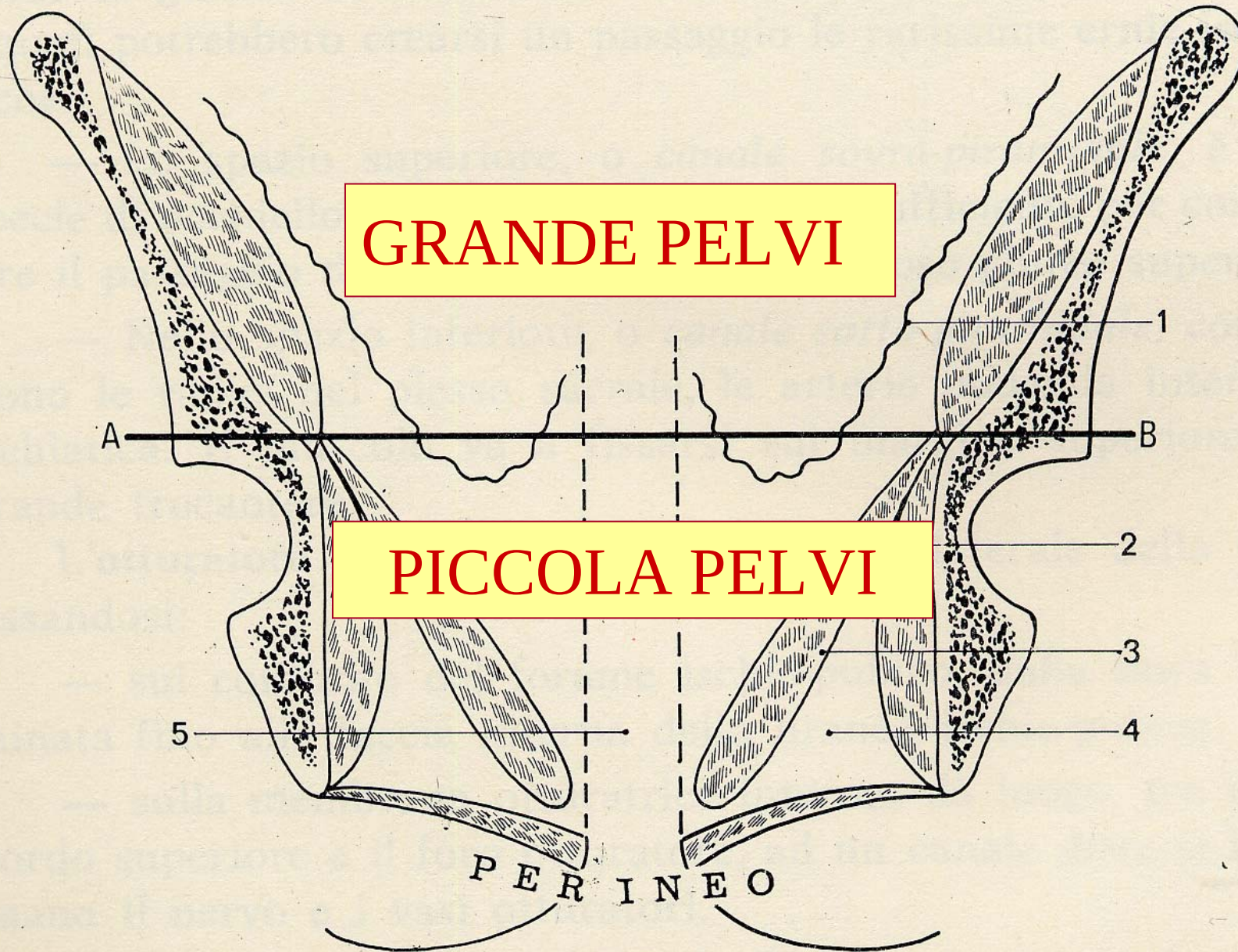

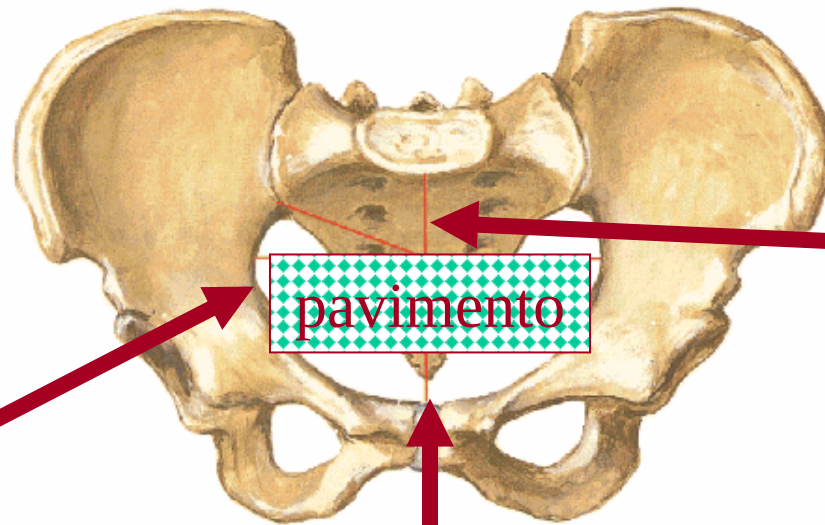

pavimento

parete laterale

parete anteriore

parete posteriore



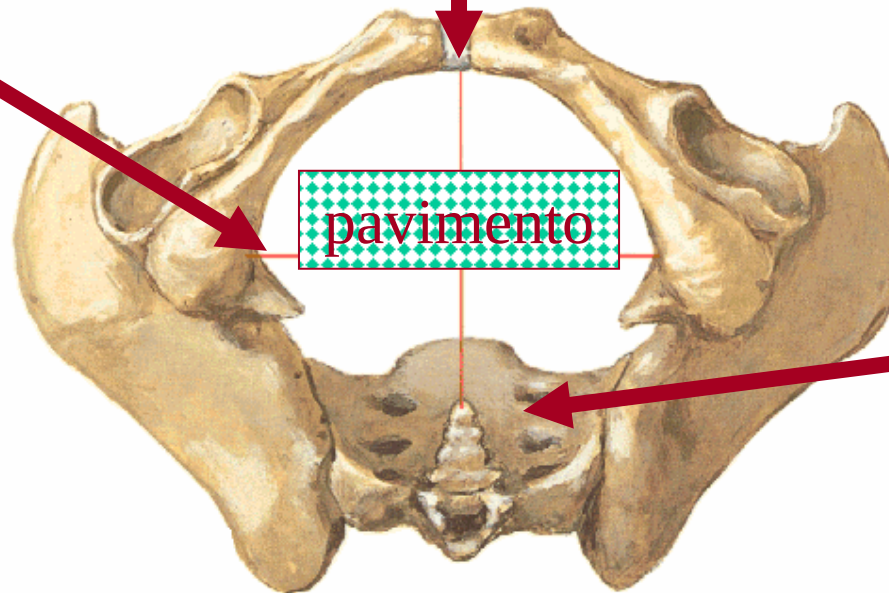

pavimento

SEGMENTI SCHELETRICI

ANCHE



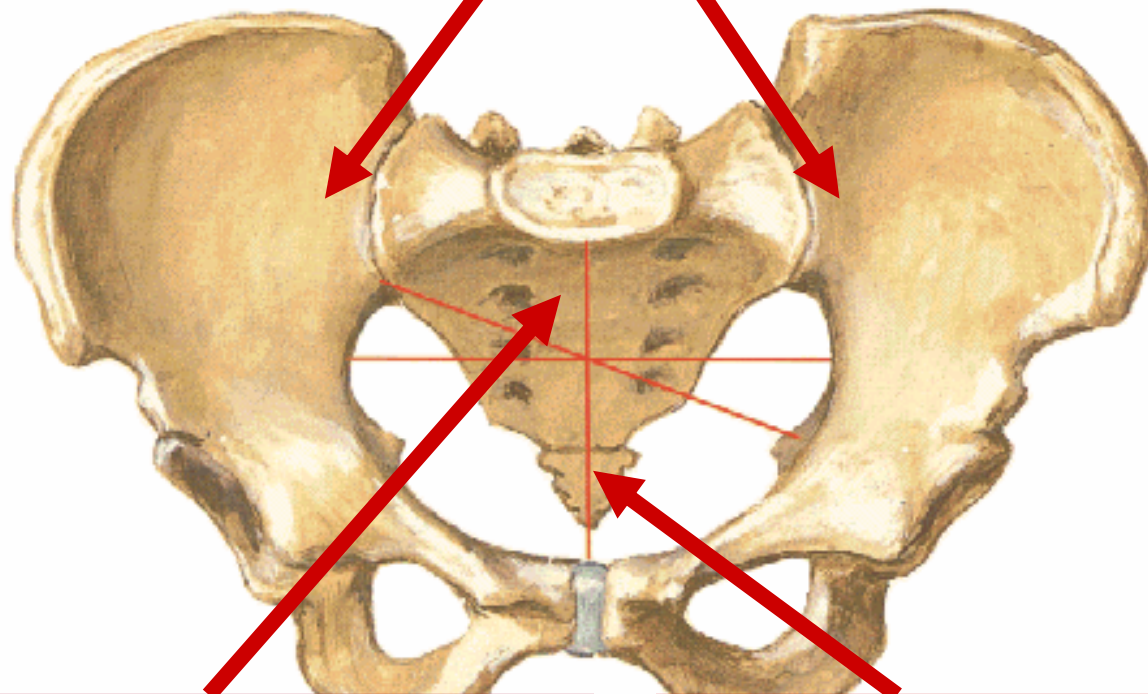

SACRO

COCCIGE

GIUNTURE

SACRO-ILIACHE

SACRO-COCCIGEA

SINFISI PUBICA

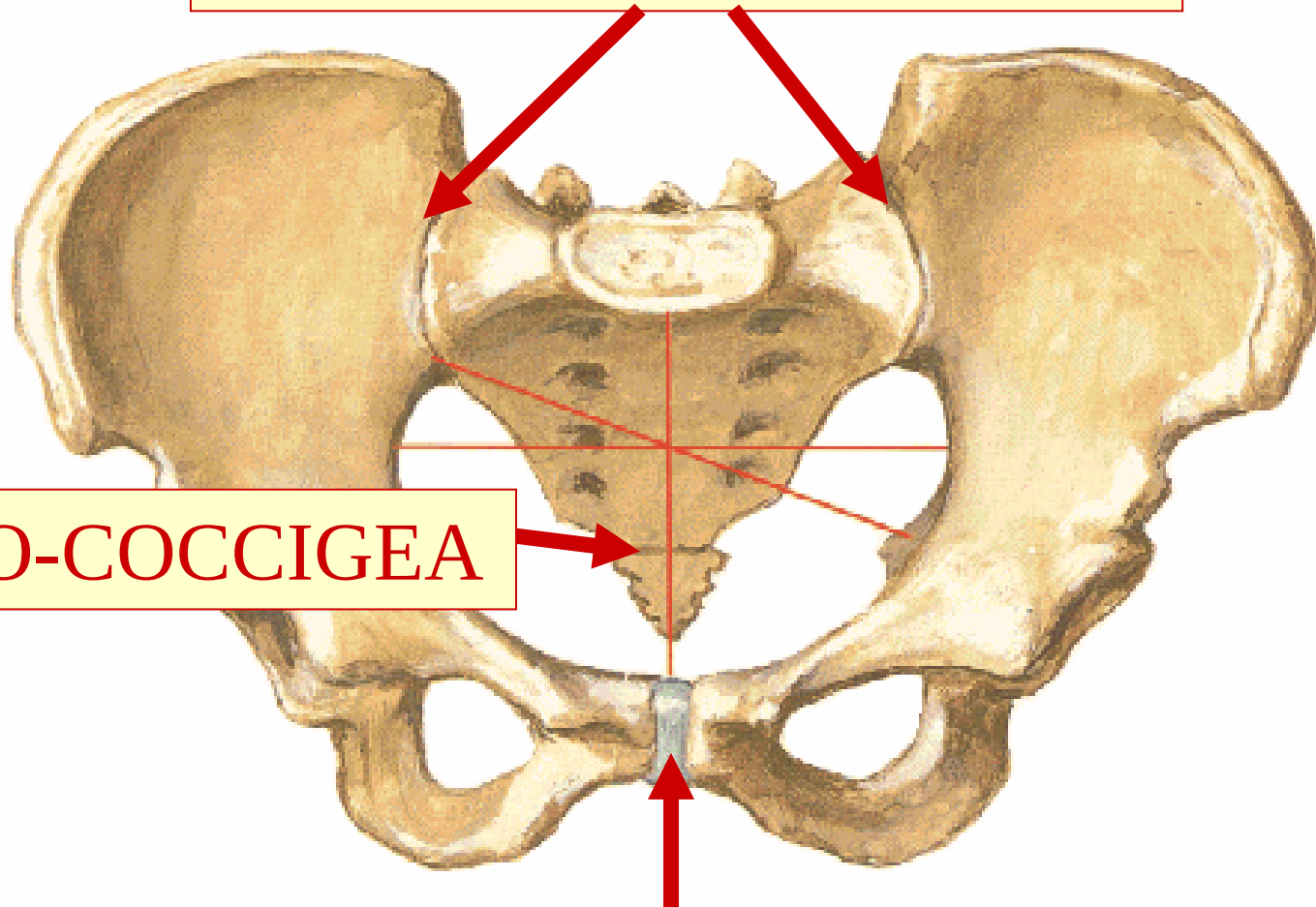

LIGAMENTI SACRO-TUBEROSI



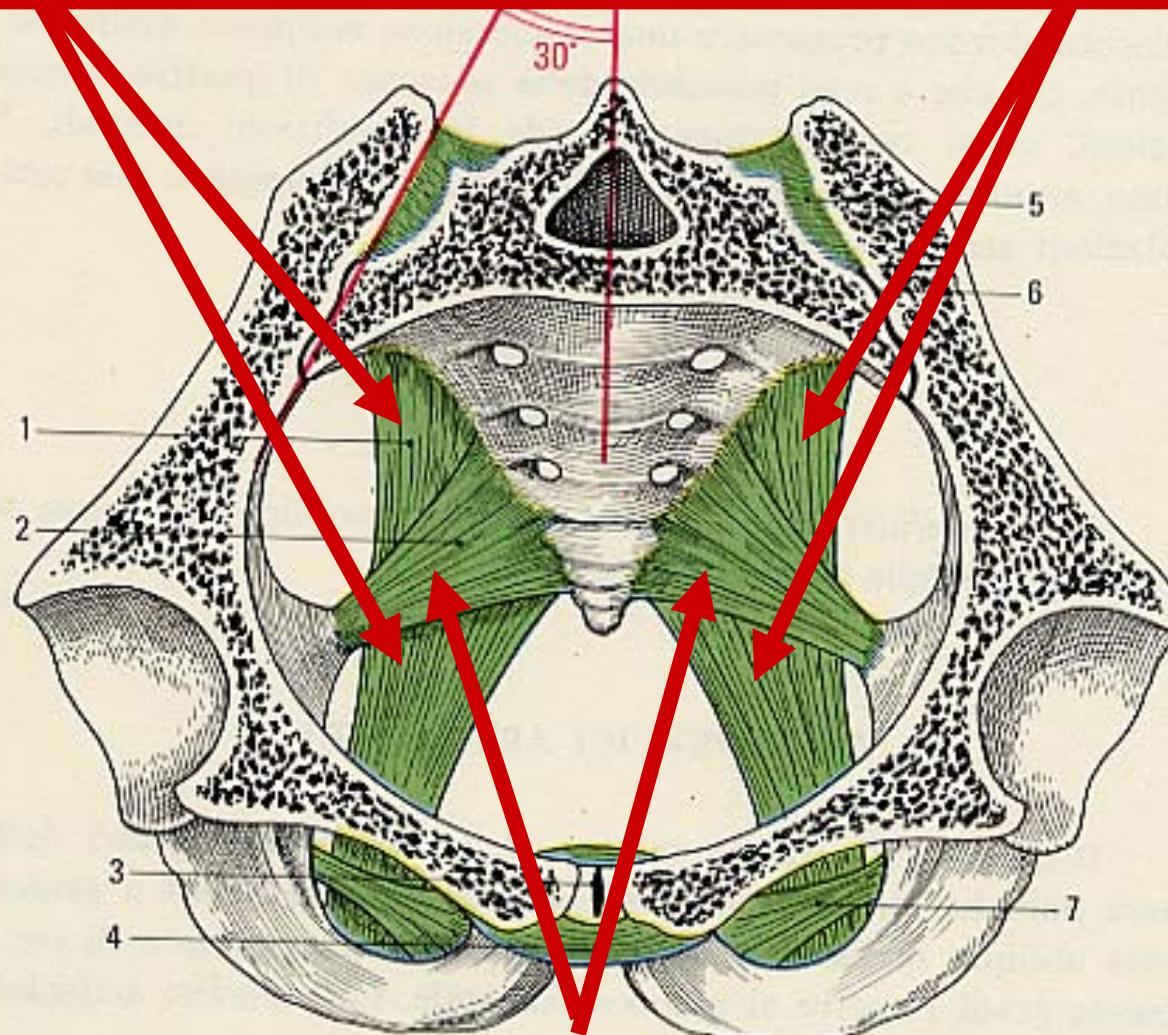

LIGAMENTI SACRO-SPINOSI

GRANDE FORO ISCHIATICO



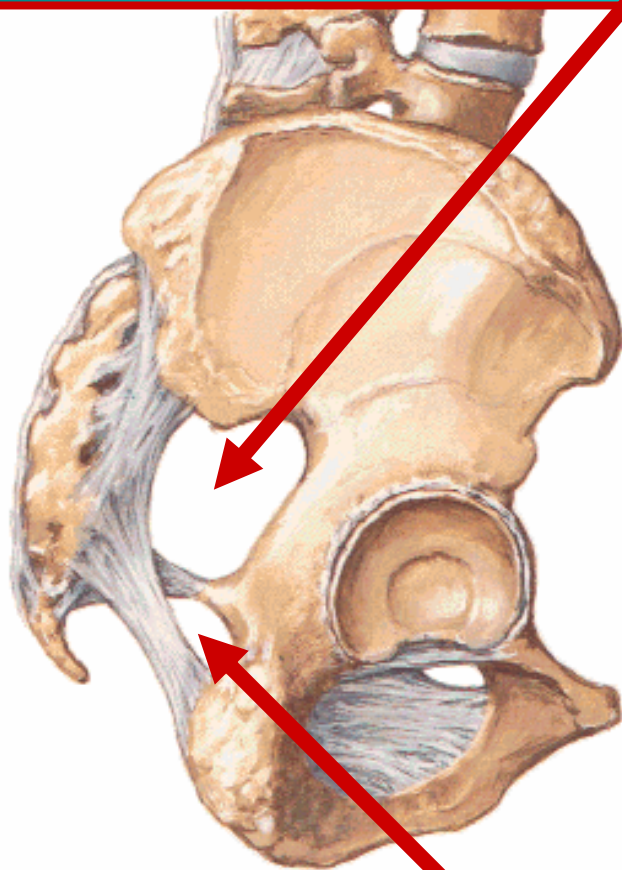

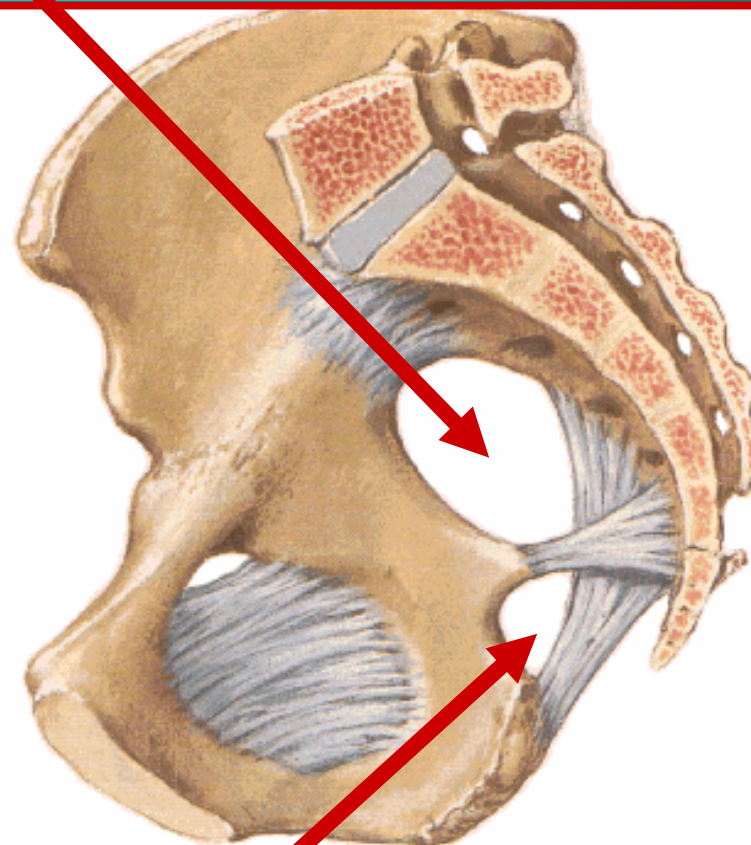

PICCOLO FORO ISCHIATICO

MEMBRANA OTTURATORIA

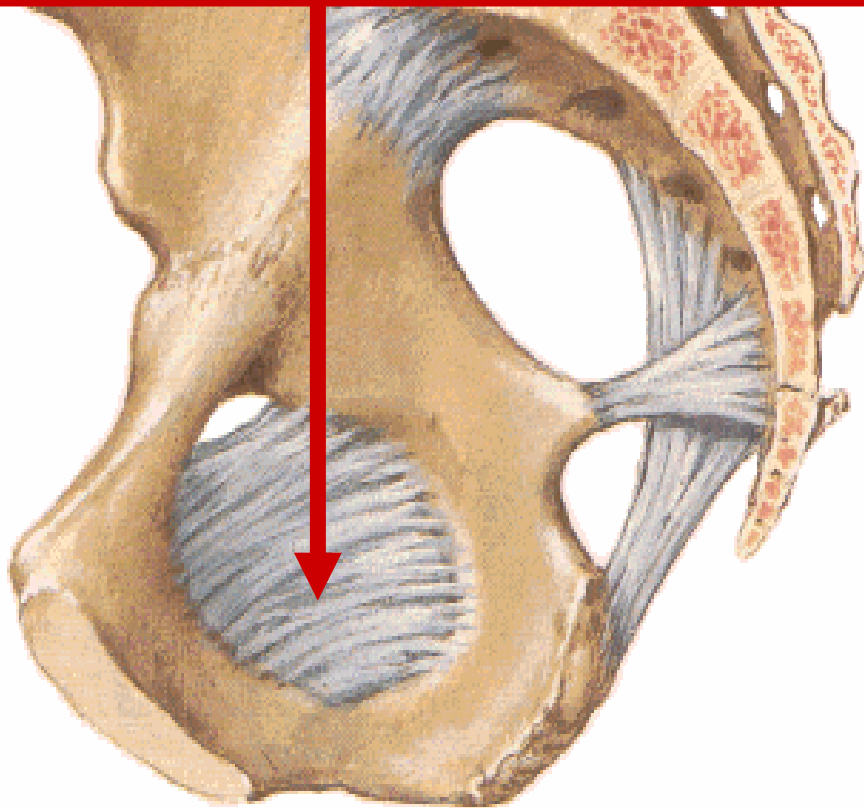

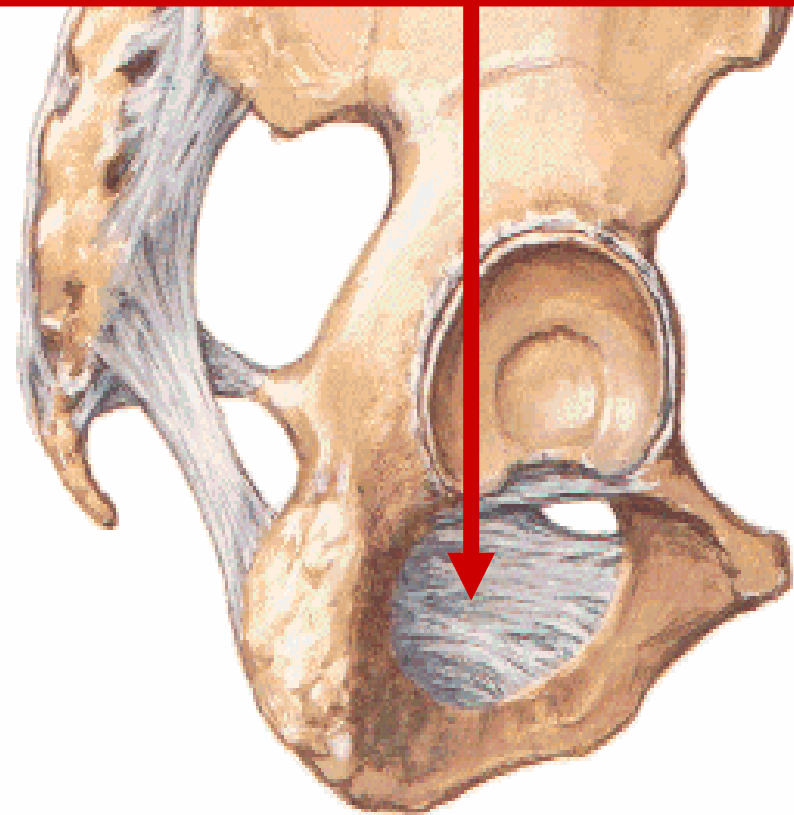

forami sacrali

lig. long anteriore

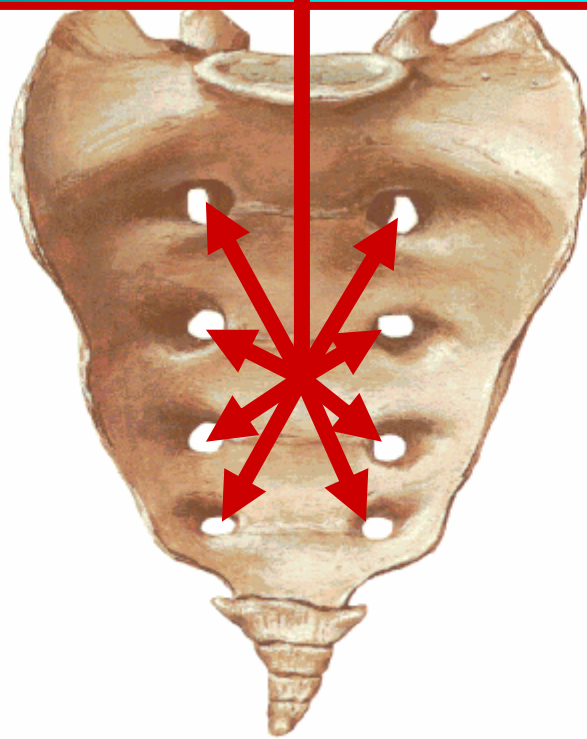

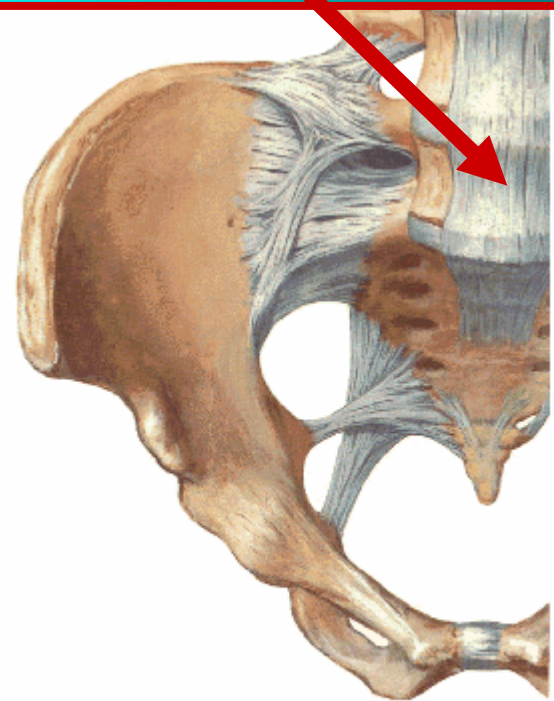

Piano muscolare: parete anteriore



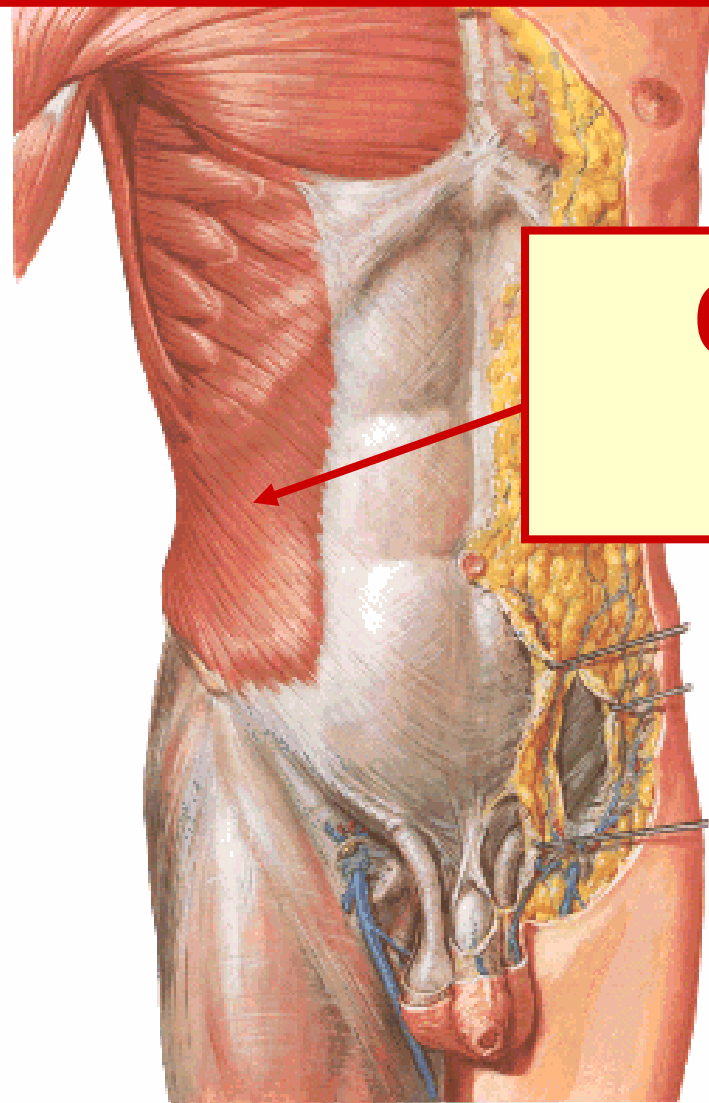

Obliquo
esterno

Piano muscolare: parete anteriore



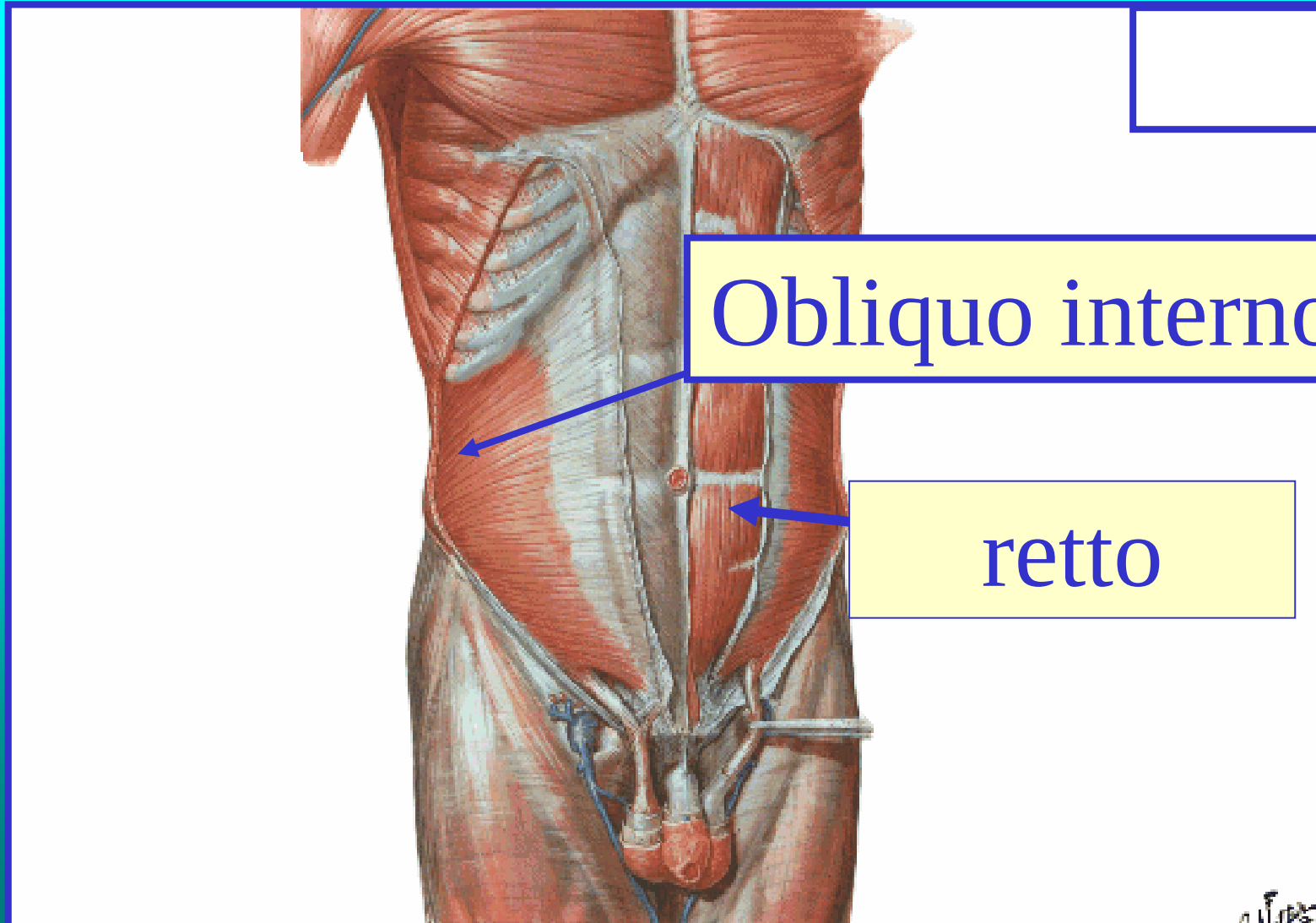

Obliquo interno

retto

Piano muscolare: parete anteriore



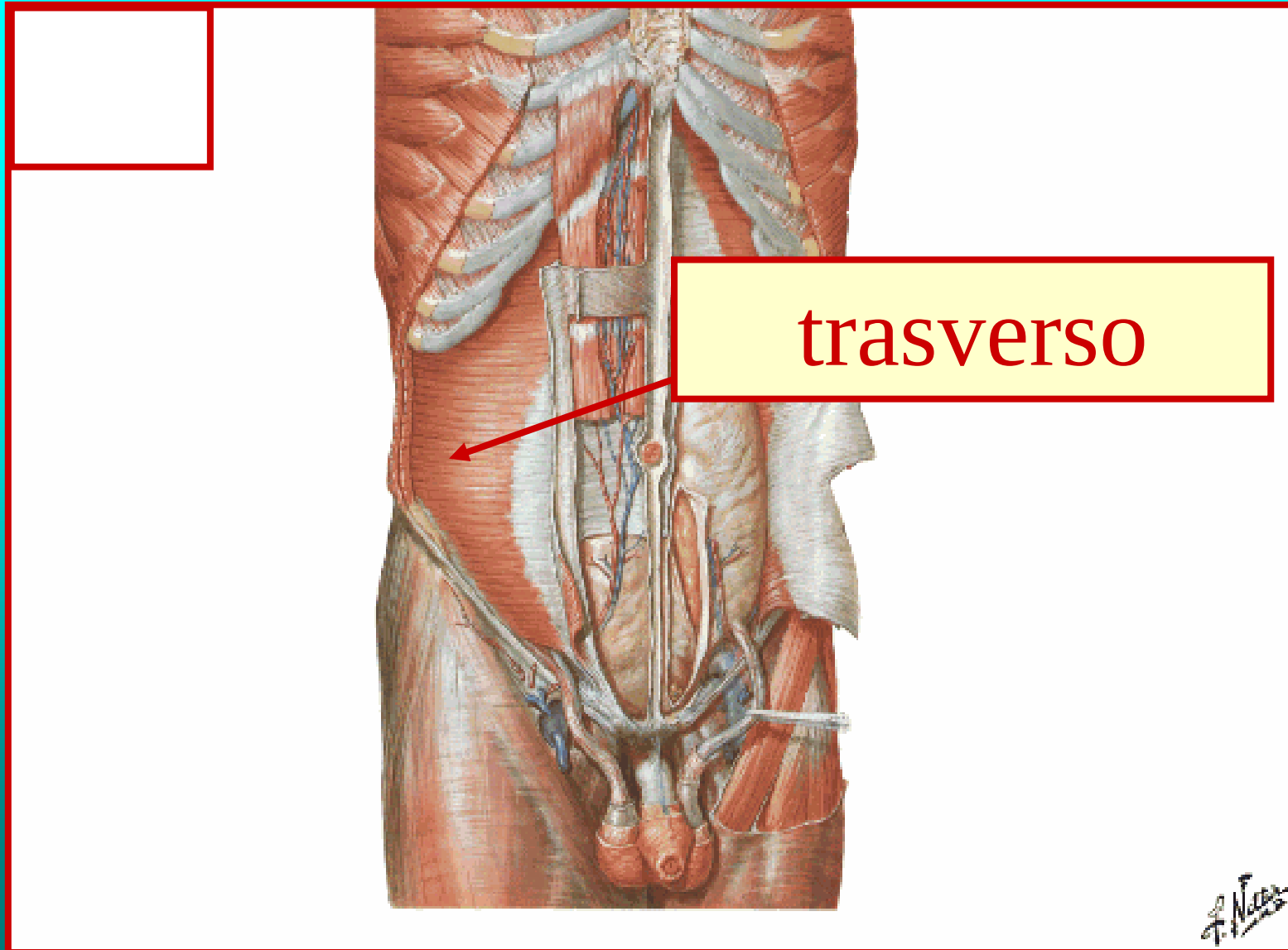

Piano muscolare: parete laterale

piriforme

otturatore interno

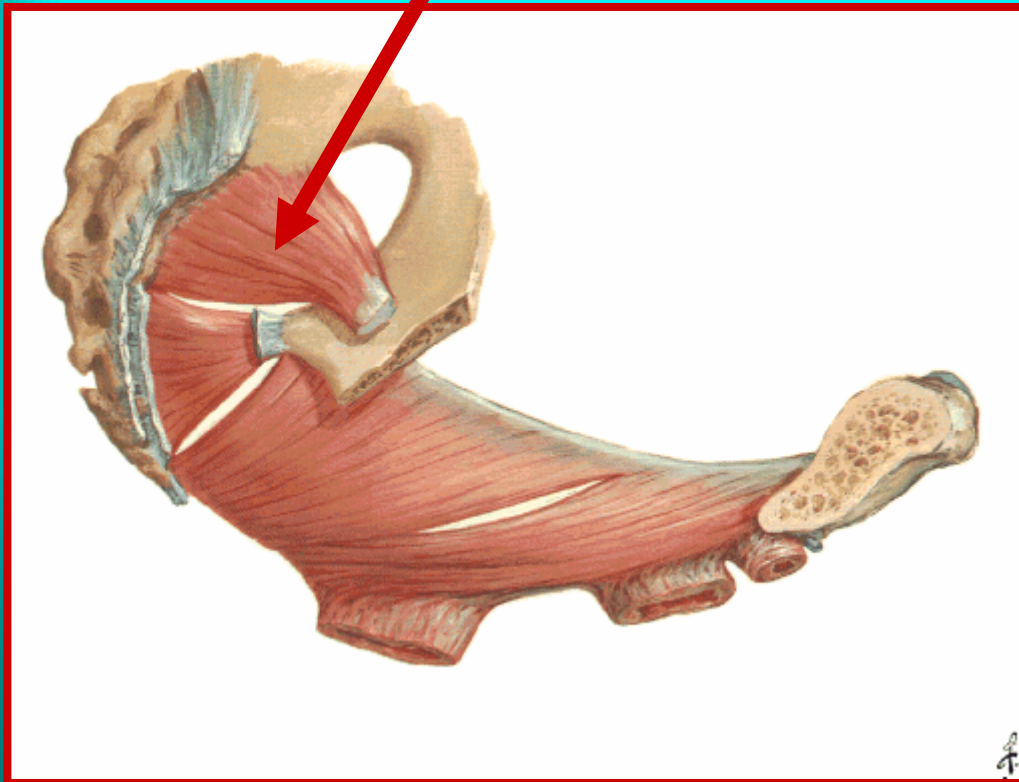

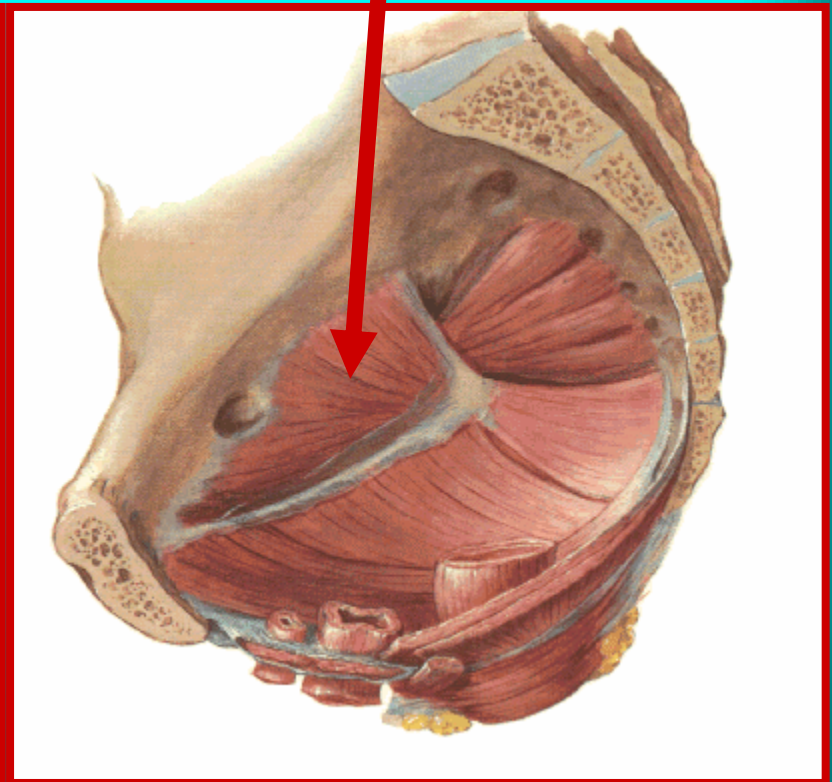

Piano muscolare: parete posteriore



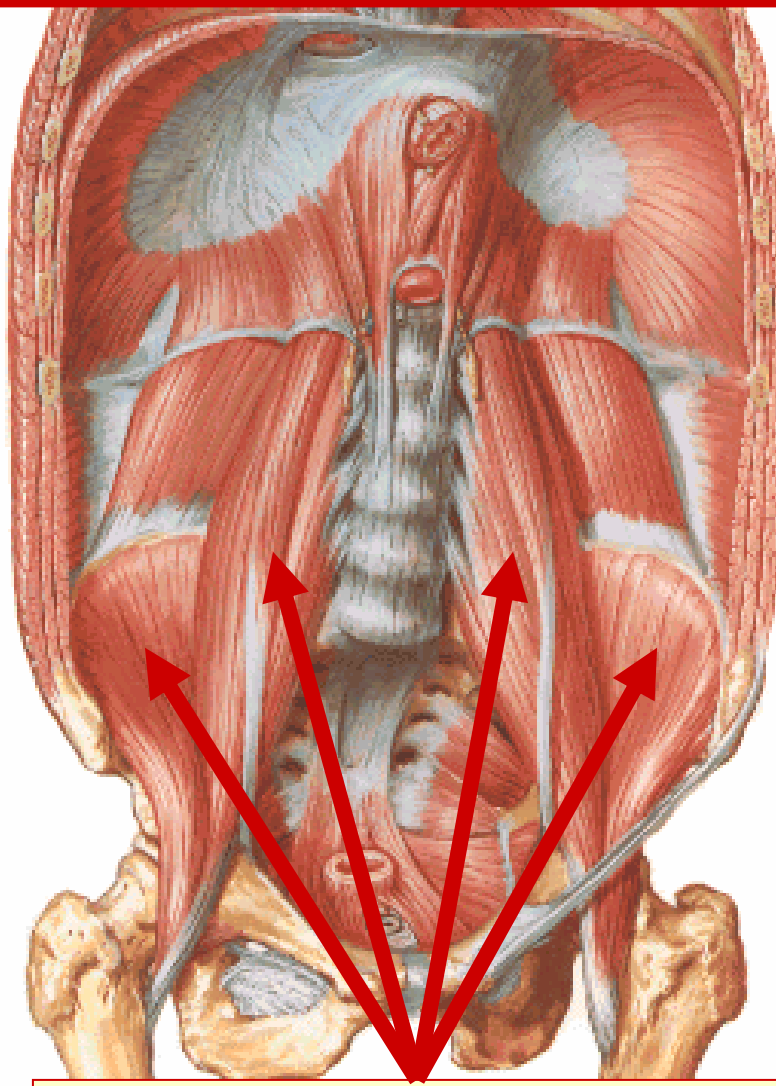

m. ileo-psoas

Piano muscolare: pavimento pelvico



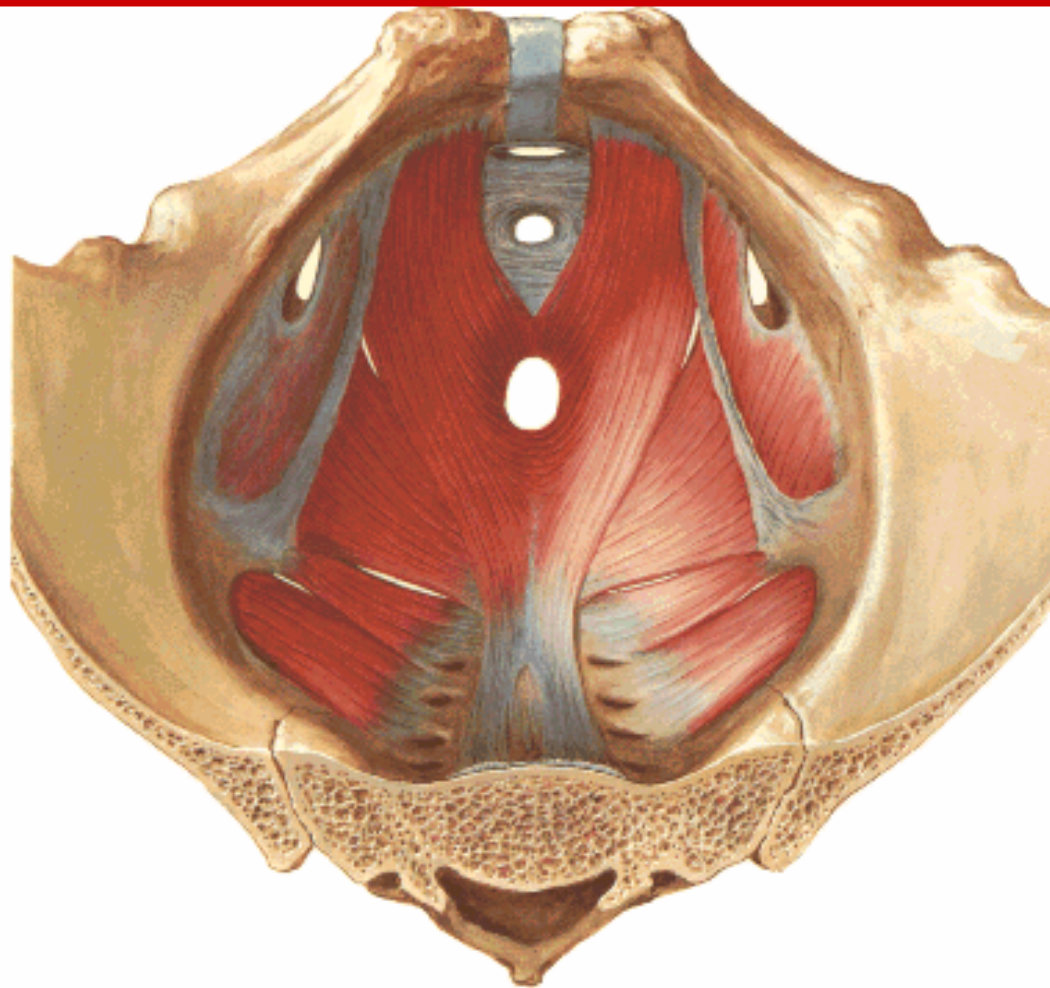

La fascia pelvica è rinforzata da:

Benderella ischiatica

Legamento sacro-spinoso

Arco tendineo

APONEUROSIS PELVICA



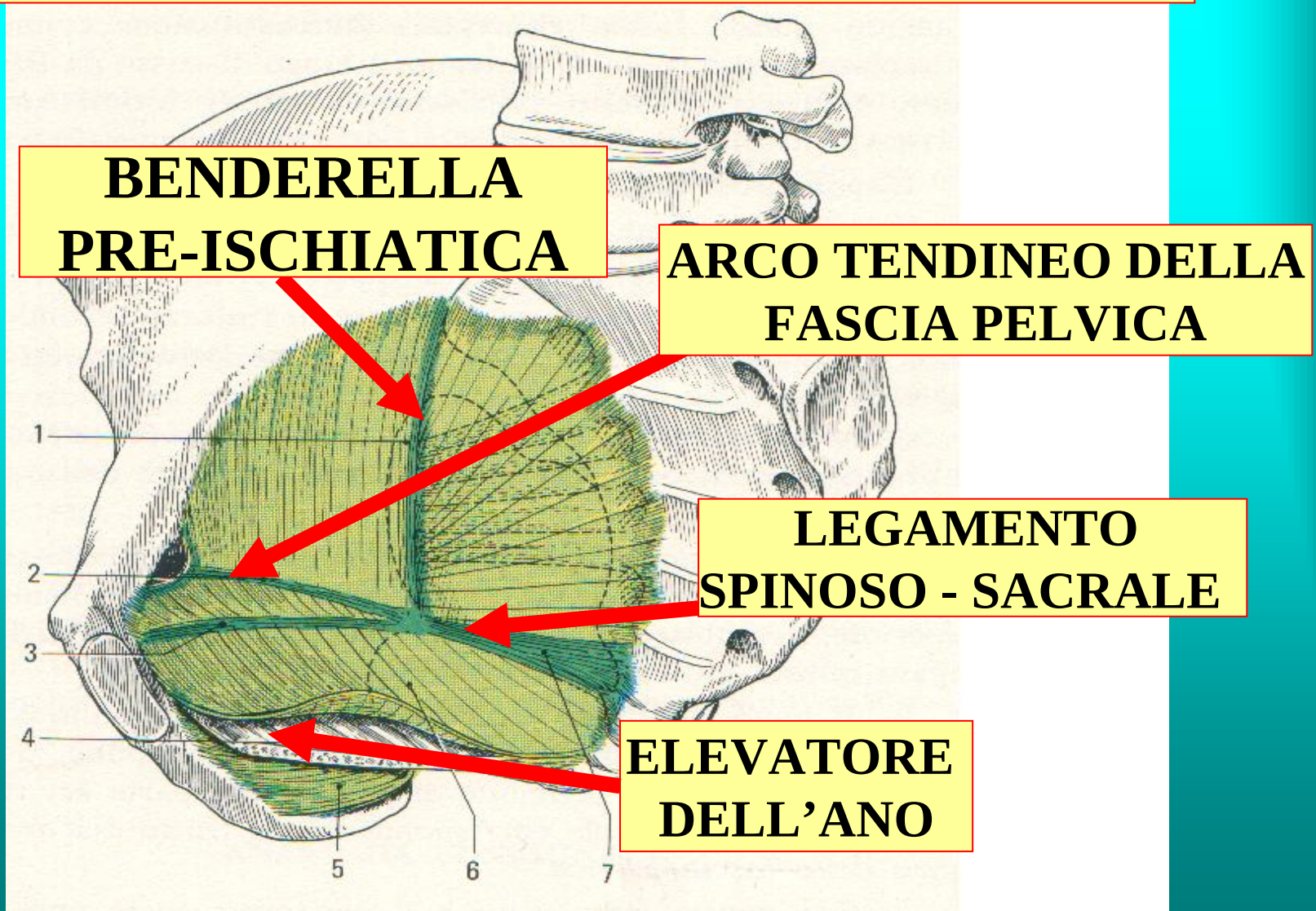

* Elevatore dell'ano

* Pubo-rettale

* Pubo-coccigeo

* Ileo-coccigeo

Ischio-coccigeo



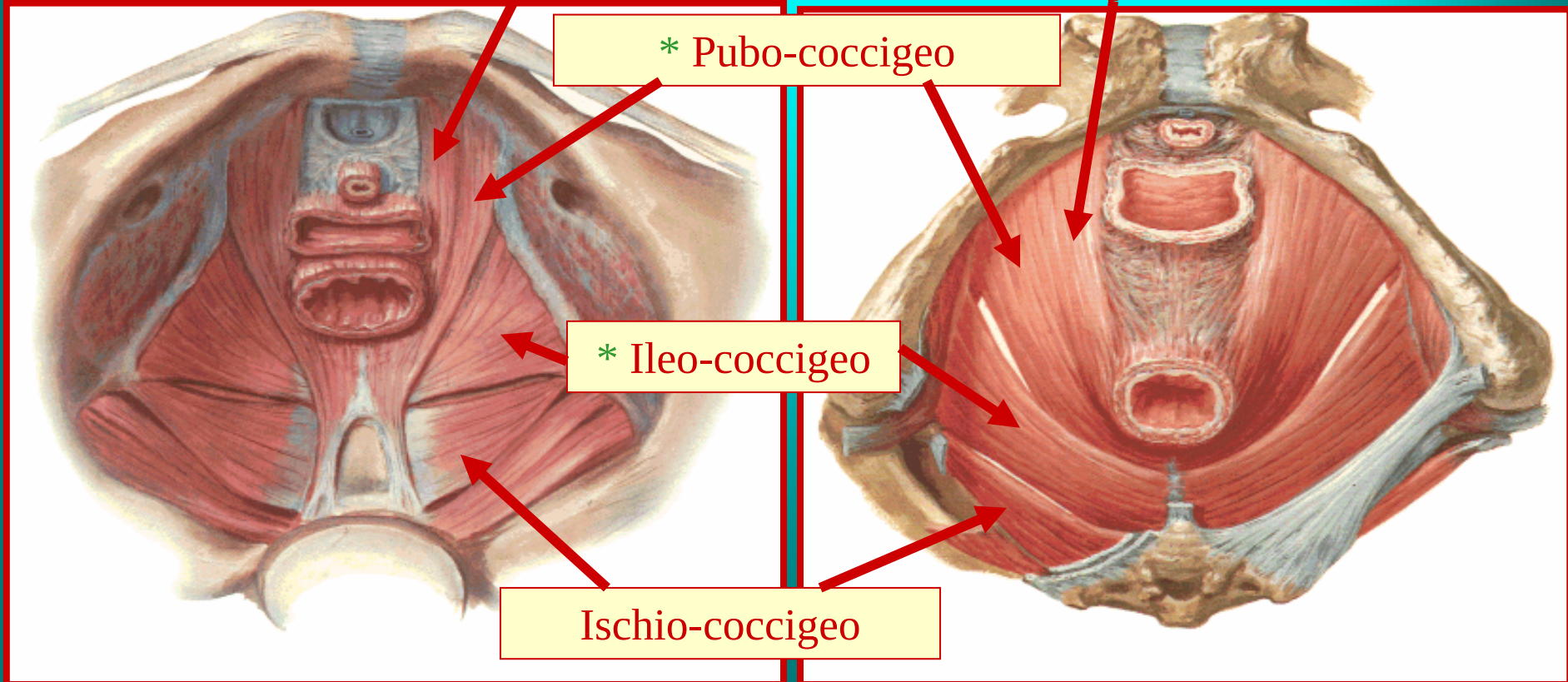

LOSANGA PERINEALE

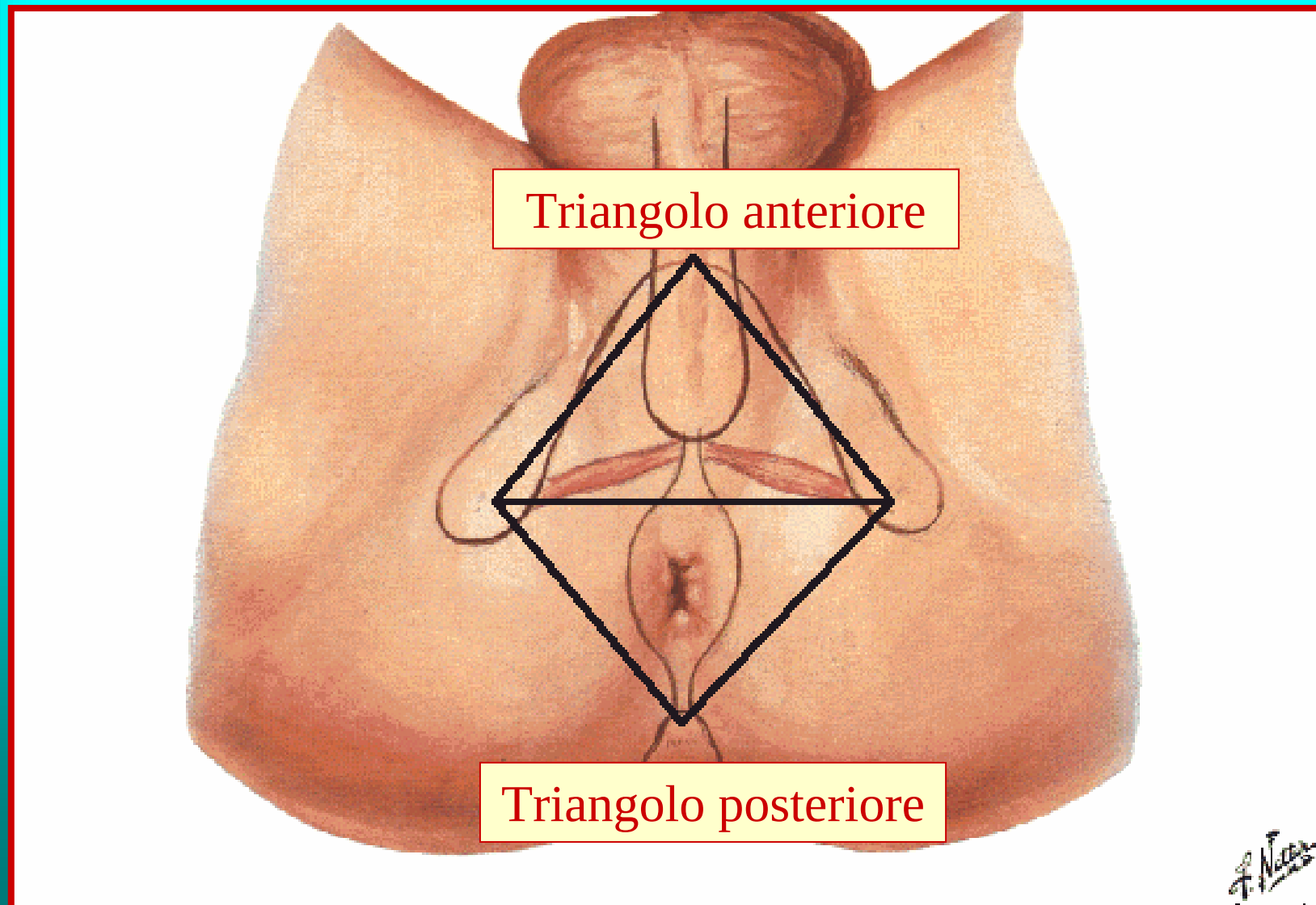

F. Neri

PIANI DEL PERINEO POSTERIORE

- CUTE
- SOTTOCUTE
- FOSSE ISCHIORETTALI

Sezione frontale della pelvi

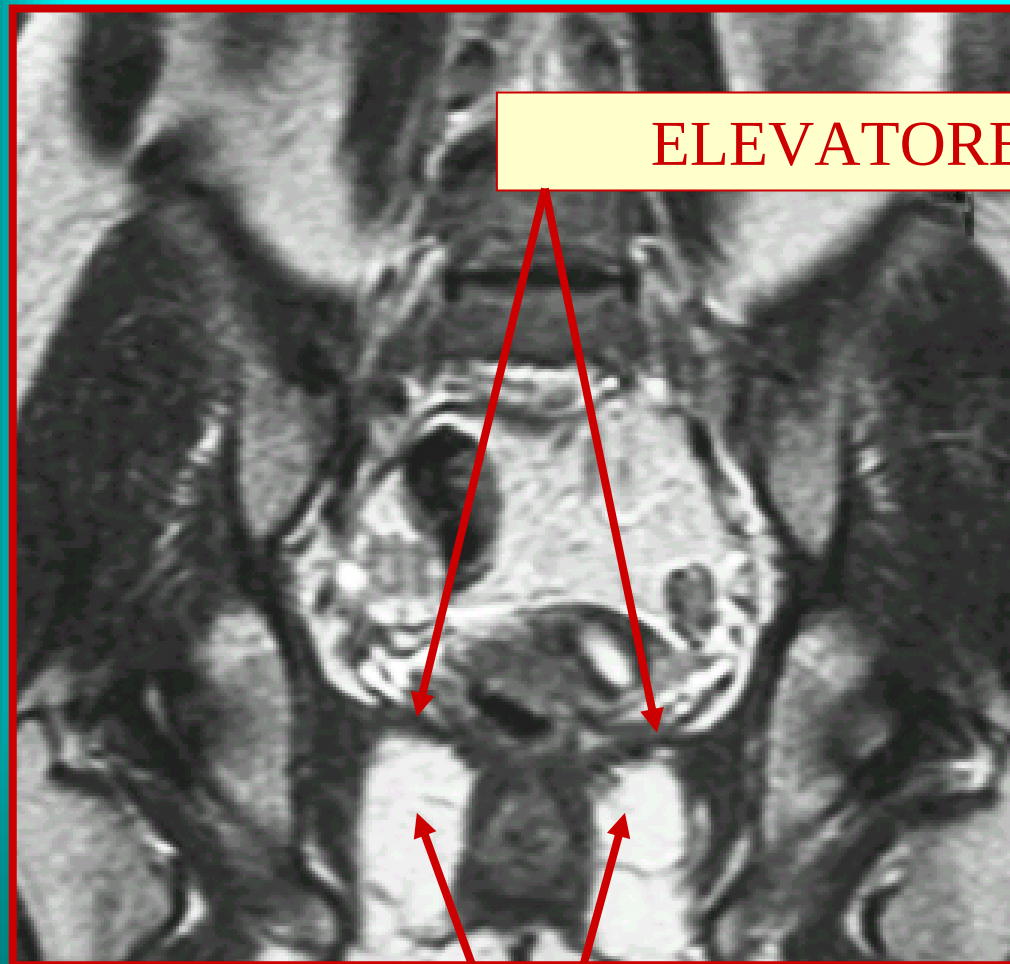

ELEVATORE DELL'ANO

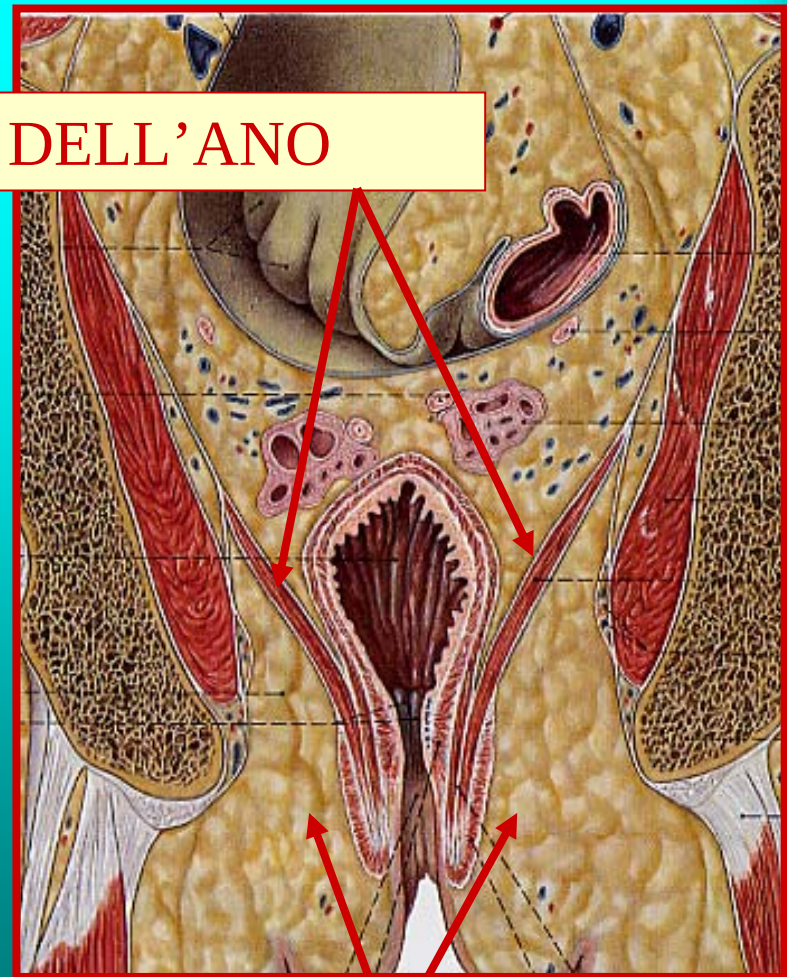

FOSSE ISCHIO-RETTALI

Perineo maschile



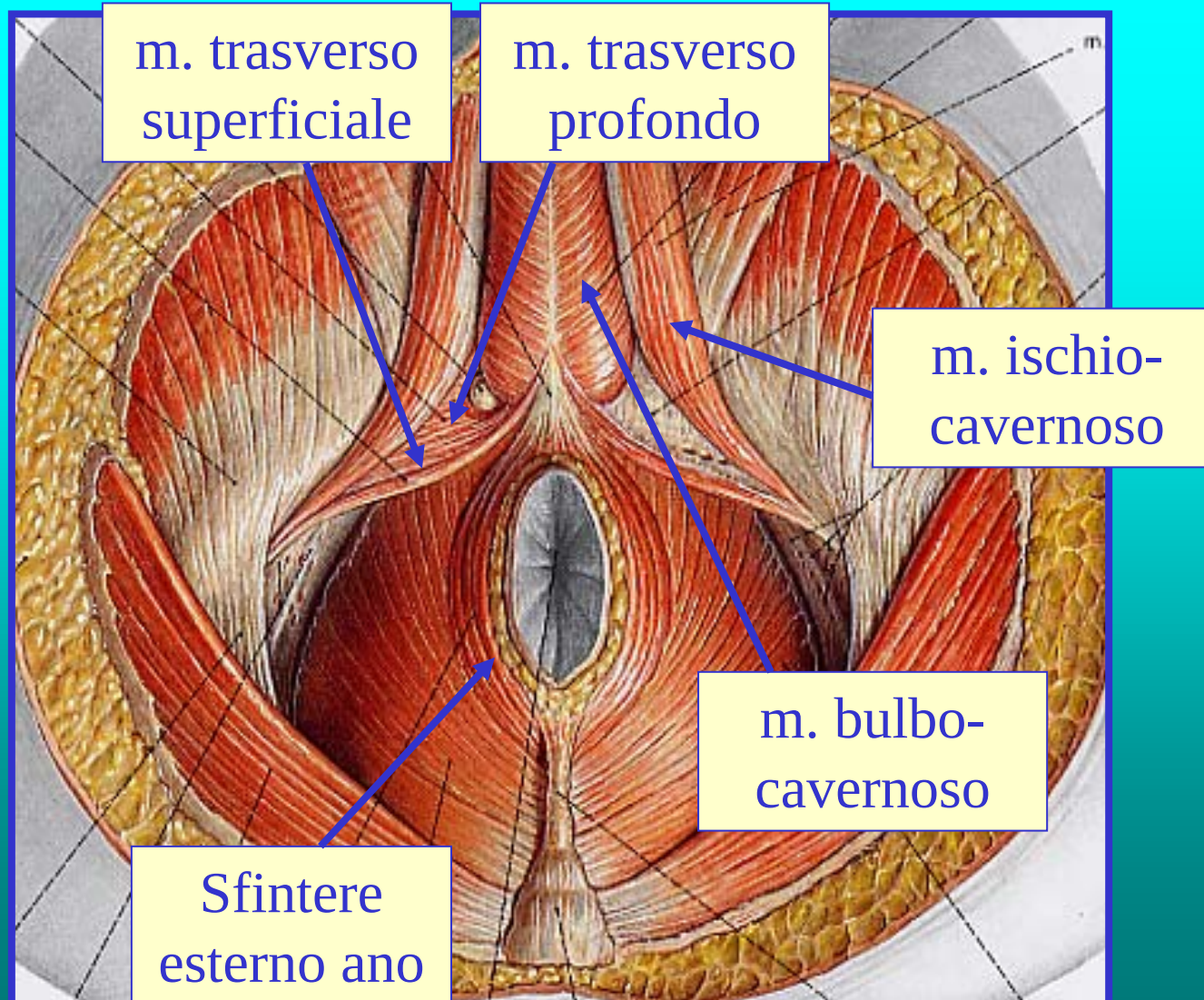

LOGGIA PERINEALE ANTERIORE



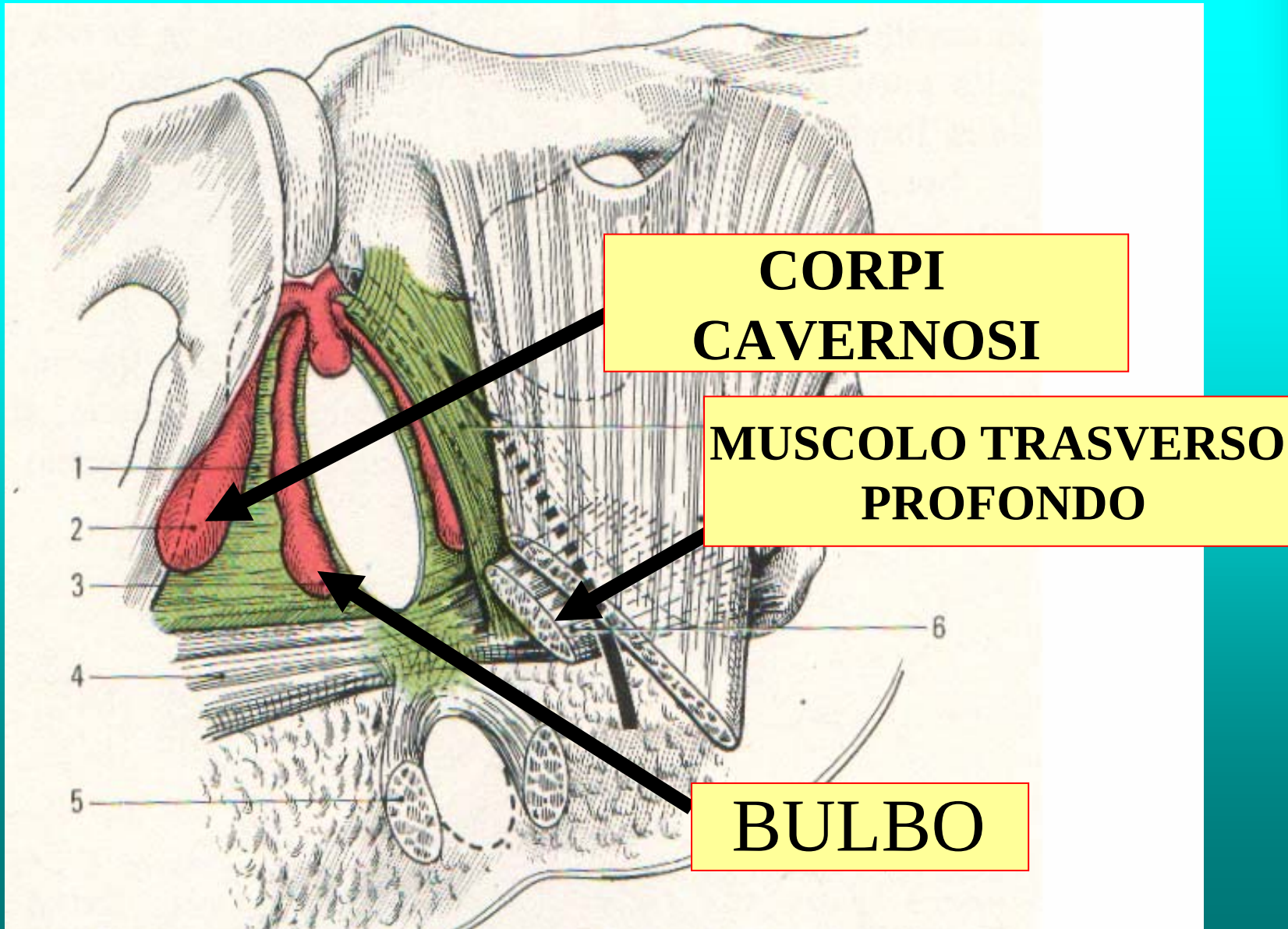

Perineo femminile



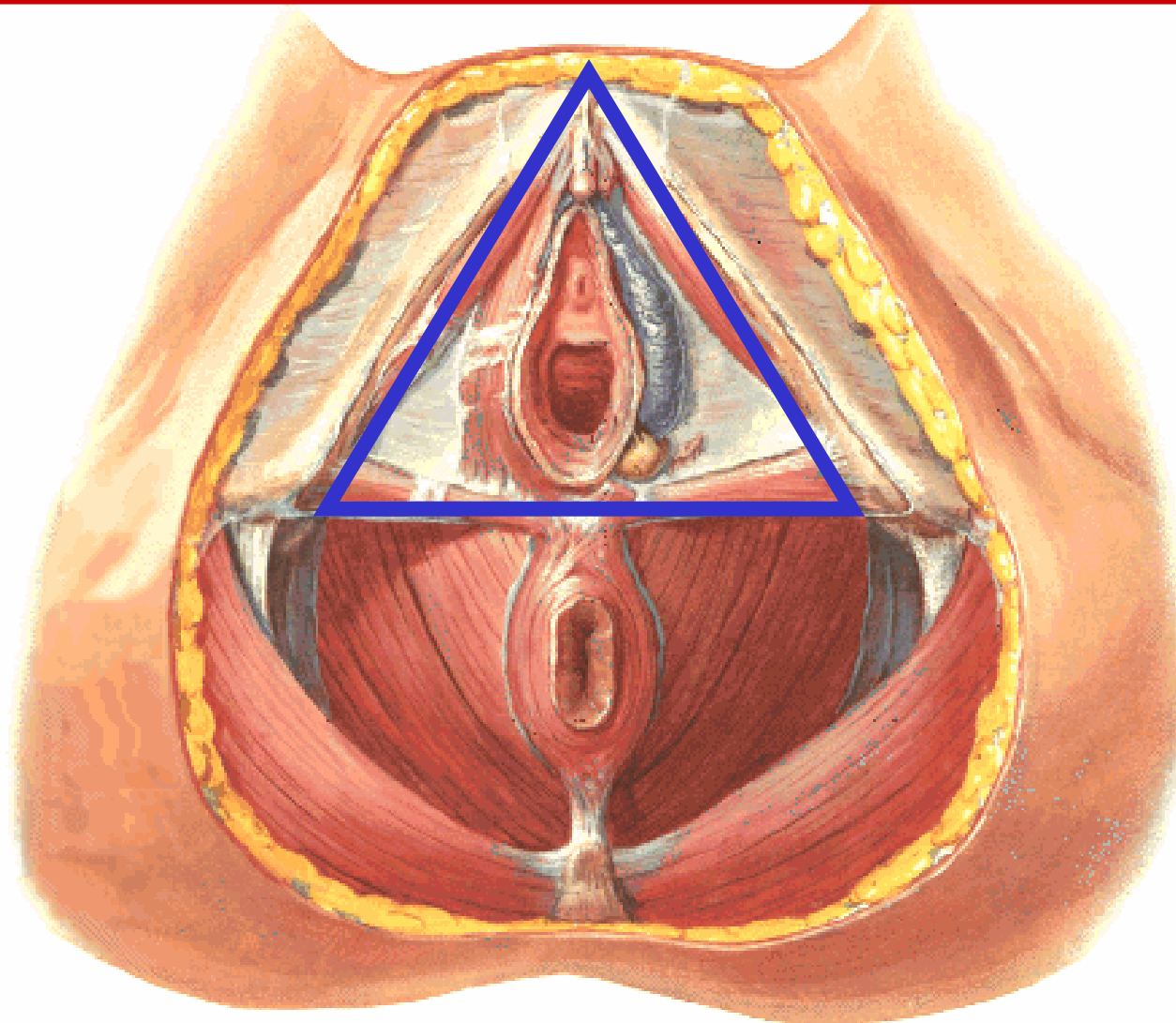

Perineo femminile



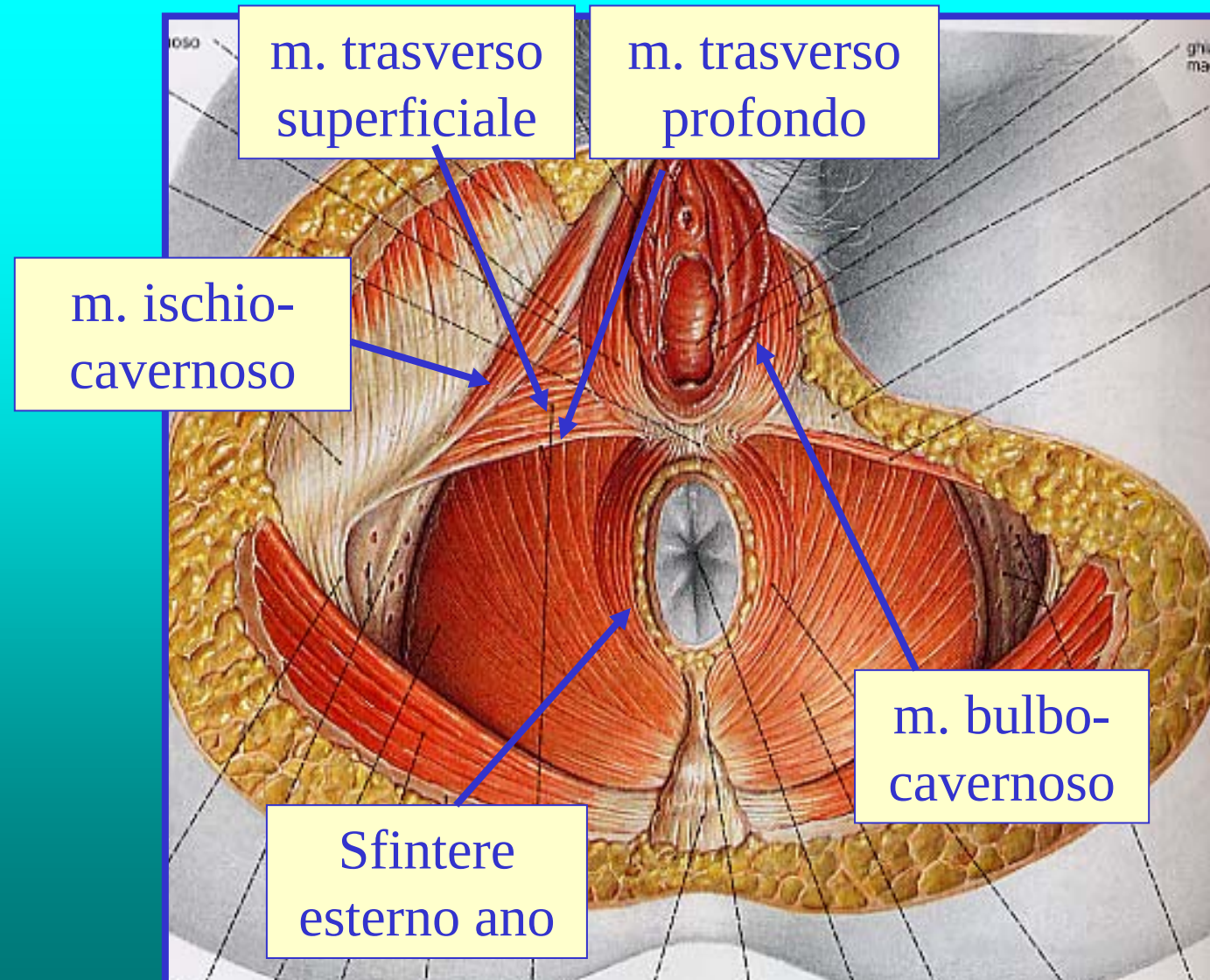

I MUSCOLI DEL PERINEO



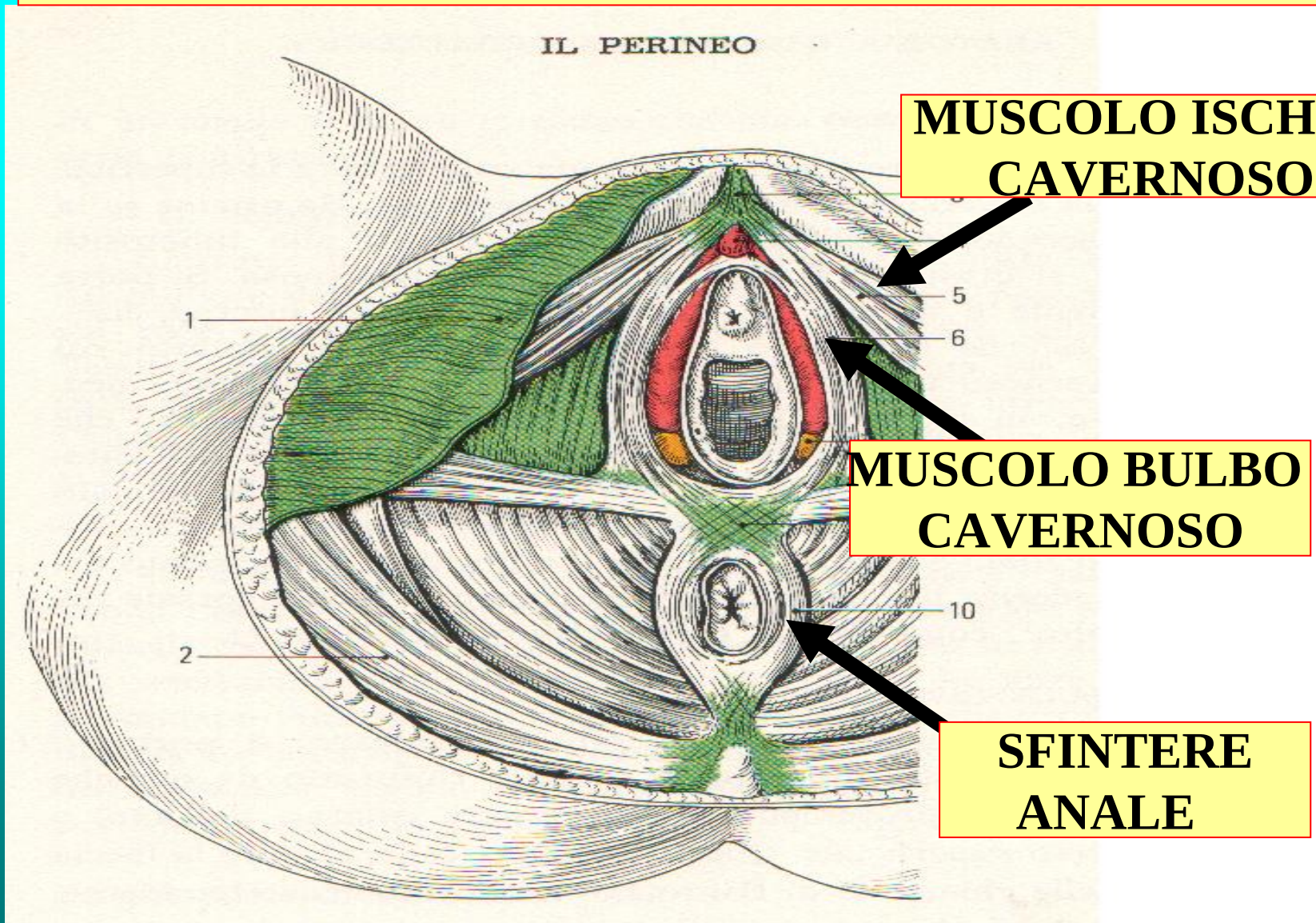

RAPPORTI DEL
PAVIMENTO
PELVICO CON
LA VAGINA



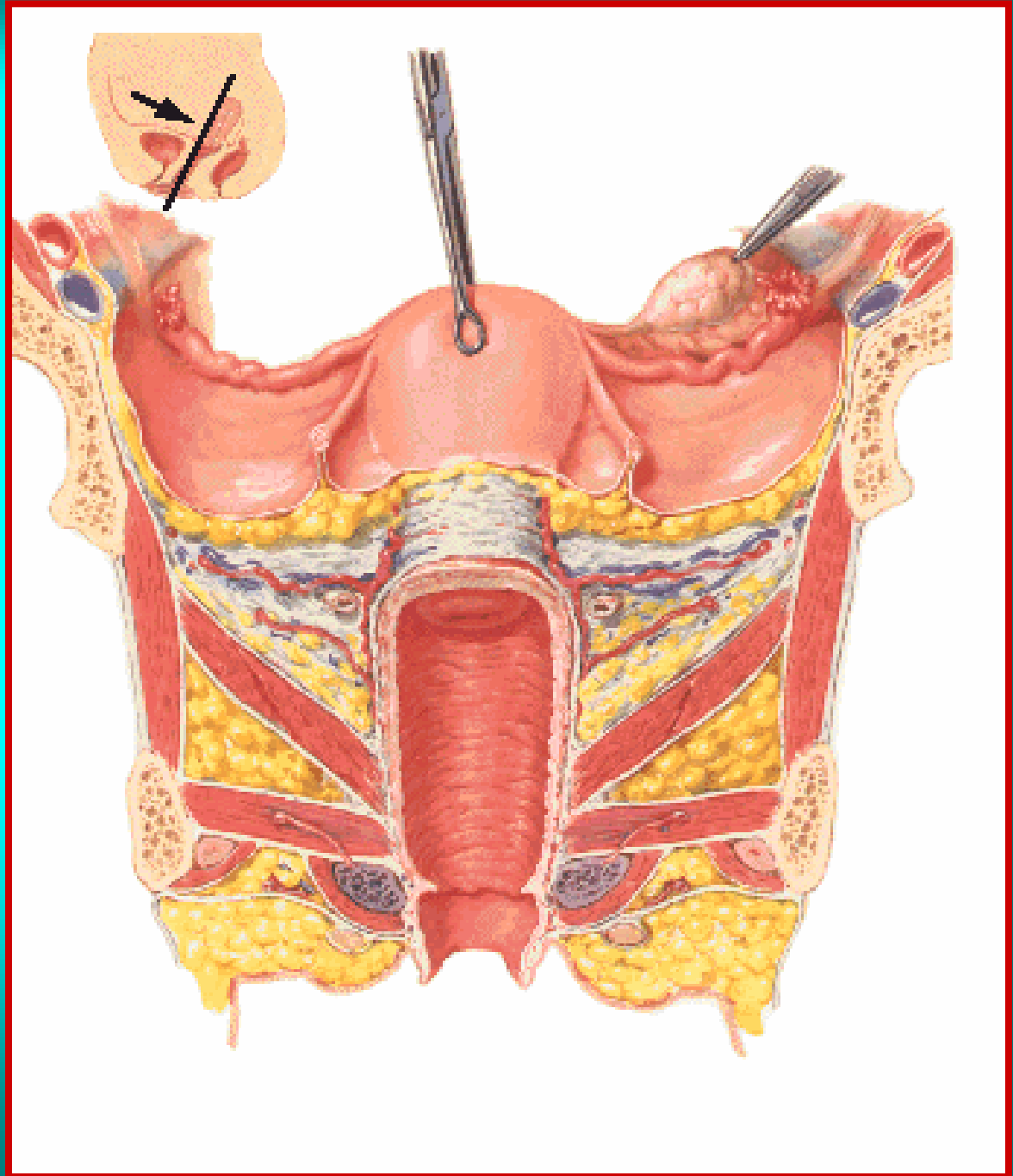

Delimitazione spaziale



Cavo peritoneale



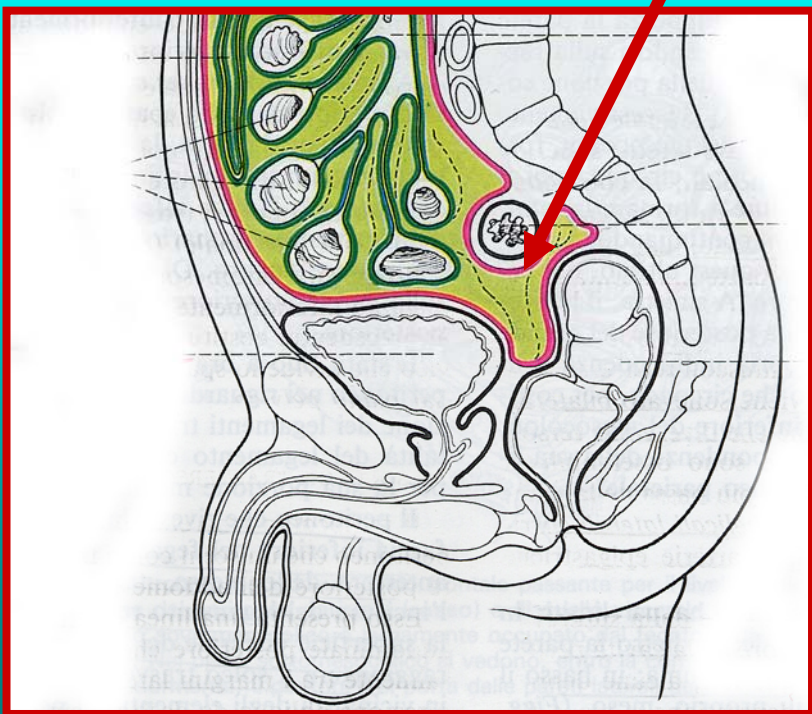

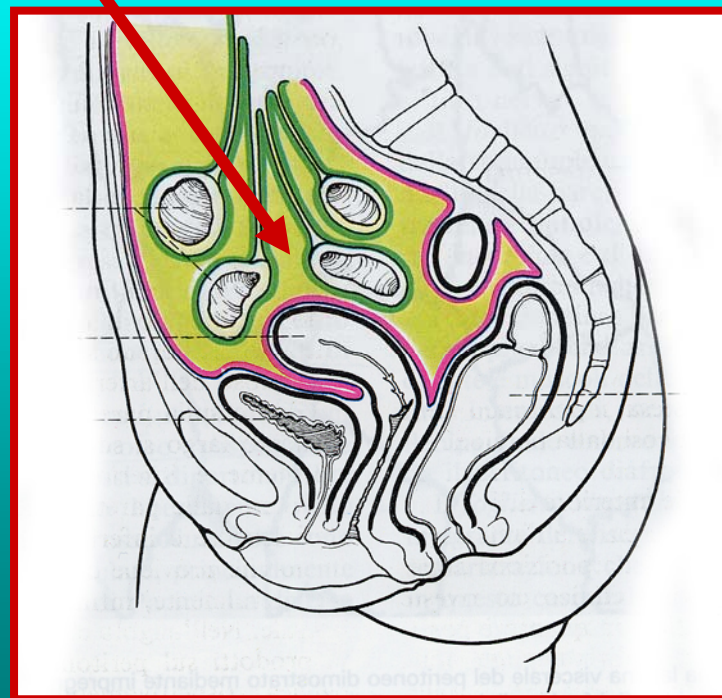

Contenuto della cavità pelvica

