- 1.Sutura lambdoidea
- 2.Sutura parietomastoidea
- 3.Sutura squamosa
- 4.Sutura coronalis
- 5.Linea temporalis superior
- 6.Tuberculum articulare
- 7.Fossa temporalis
- 8.Orbita
- 9.Os nasale
- 10.Os zygomaticum
- 11.Spina nasalis anterior

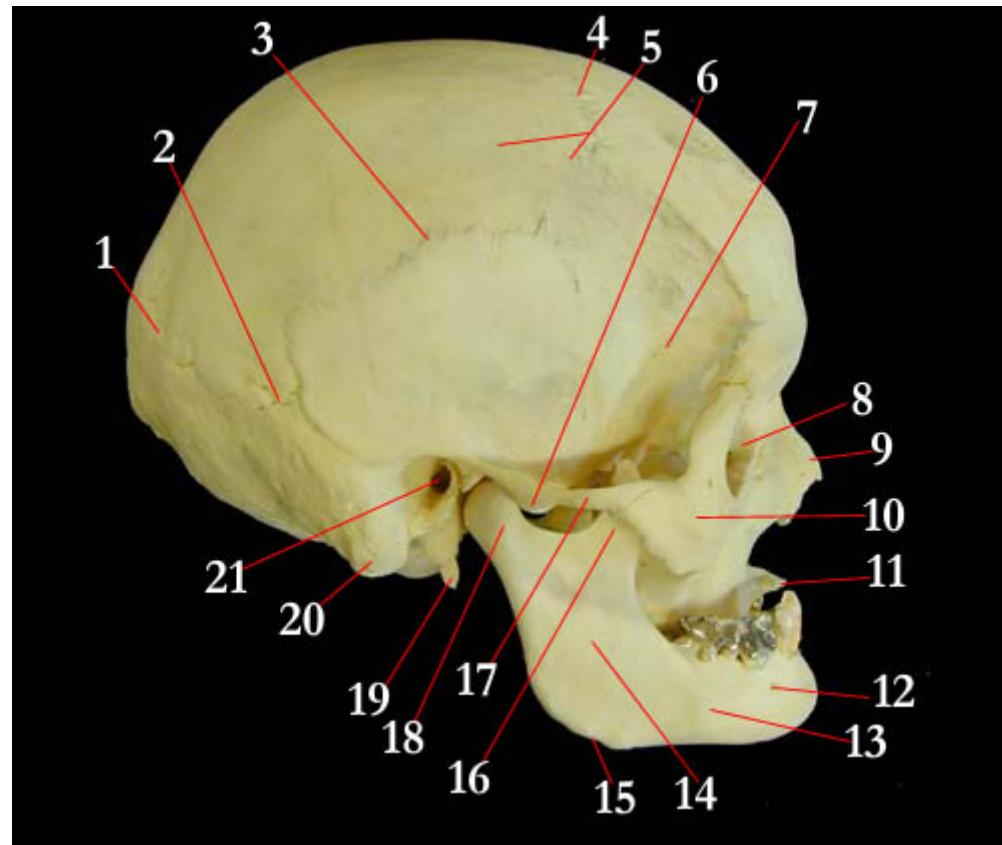

- 12.Foramen mentale
- 13.Corpus mandibulae
- 14.Ramus mandibulae
- 15.Angulus mandibulae
- 16.Processus coronoideus
- 17.Arcus zygomaticus
- 18.Processus condylaris
- 19.Processus styloideus
- 20.Processus mastoideus
- 21.Meatus acusticus externus

Fossa cranii

anterior

- 1.Lamina & foramina cribrosa
- 2.Ala cristae galli
- 3.Crista galli
- 4.Foramen caecum
- 5.Sulcus sinus sagittalis superioris
- 6.Crista frontalis
- 7.Jugum sphenoidale
- 8.Impressiones digitatae
- 9.Ala minor ossis sphenoidalis
- 10.Sulcus chiasmatis
- 11.Canalis opticus



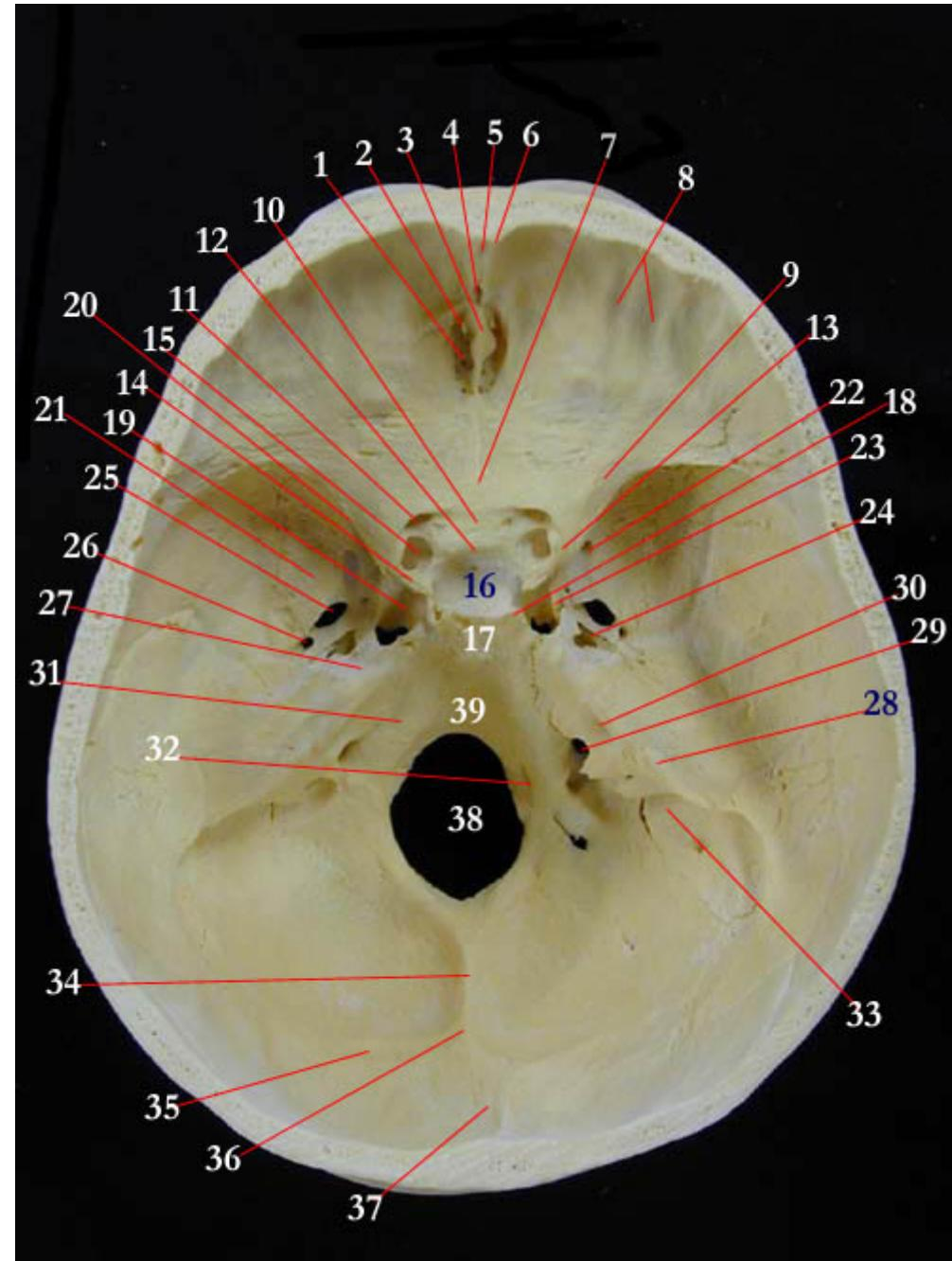

Sella turcica

- 12.Tuberculum sellae
- 13.Processus clinoides anterior
- 14.Processus clinoides medium (both build an osseous bridge over the Carotid sulcus-15,19)
- 15.Sulcus caroticus
- 16.Fossa hypophysialis
- 17.Dorsum sellae
- 18.Processus clinoides posterior
- 19.Sulcus caroticus

Fossa cranii media

- 20.Fissura orbitalis
superior
- 21.Ala maior ossis
sphenoidalis
- 22.Foramen rotundum
- 23.Lingula
sphenoidalis
- 24.Foramen lacerum
- 25.Foramen ovale
- 26.Foramen spinosum
- 27.Impressio trigemini

Fossa cranii posterior

- 28.Margo superior partis
petrosae
with Sulcus sinus petrosi
superioris
- 29.Foramen jugulare
- 30.Meatus acusticus
internus
- 31.Sulcus sinus petrosi
inferioris
- 32.Canalis hypoglossi
- 33.Sulcus sinus sigmoidei
- 34.Crista occipitalis interna
- 35.Sulcus sinus transversi
- 36.Protuberantia occipitalis
interna
- 37.Sulcus sinus sagittalis
superioris
- 38.Foramen magnum
- 39.Clivus

- 1.Processus pyramidalis ossis palatini
- 2.Foramen palatinum maius
- 3.Lamina horizontalis ossis palatini
- 4.Spina nasalis posterior
- 5.Sutura palatina mediana
- 6.Fossa & Foramen incisivum
- 7.Processus palatinus maxillae
- 8.Processus alveolaris maxillae
- 9.Sutura palatina transversa



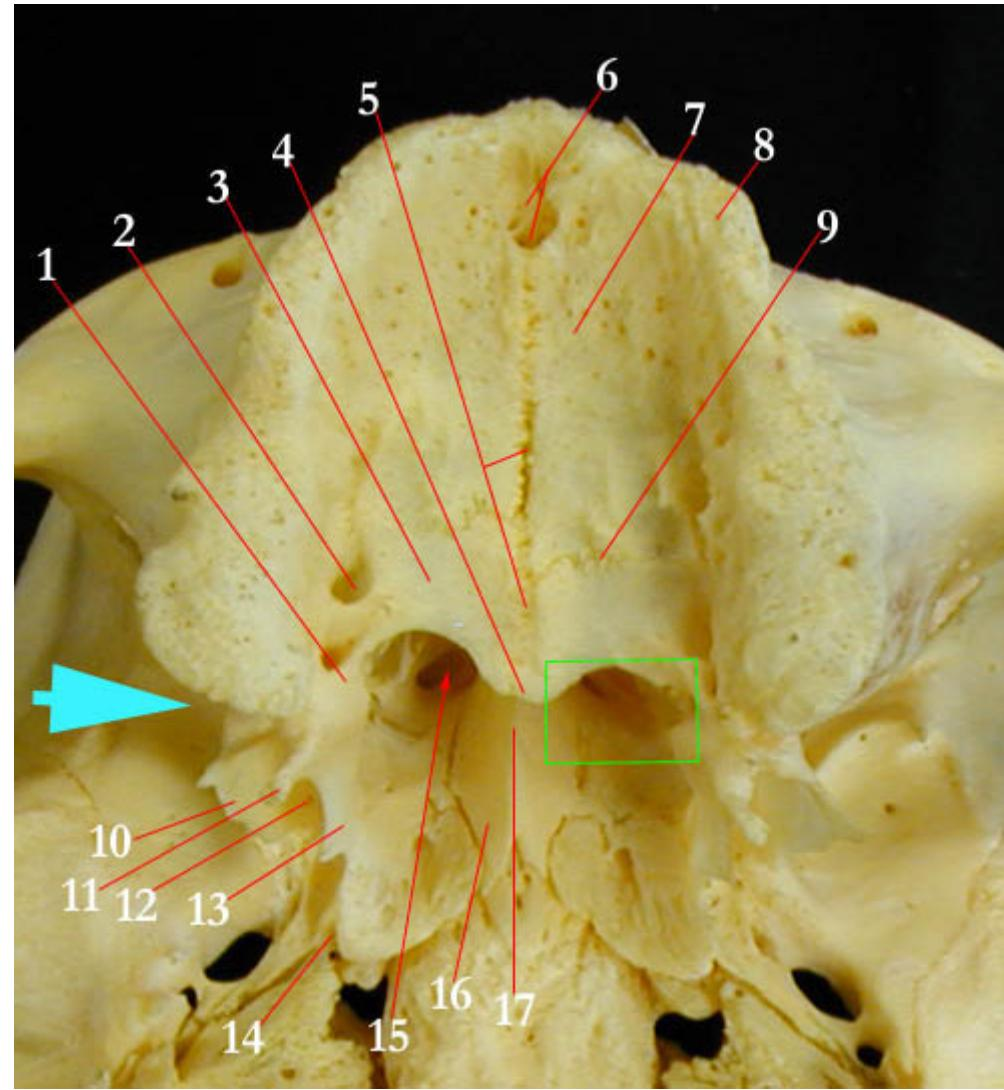

- 10.Lamina lateralis processus pterygoidei
- 11.Hamulus pterygoideus
- 12.Fossa pterygoidea
- 13.Lamina medialis processus pterygoidei
- 14.Fossa scaphoidea
- 15.Choana
- 16.Ala vomeris
- 17.Vomer

- 1.Crista infratemporalis
- 2.Arcus zygomaticus
- 3.Foramen ovale
- 4.Foramen spinosum
- 5.Foramen lacerum
- 6.Canalis caroticus
- 7.Canalis musculotubarius
- 8.Crista tegmentalís (between Fissura petrotympanica and Fissura petrosquamosa)
- 9.Processus styloideus
- 10.Tuberculum articulare

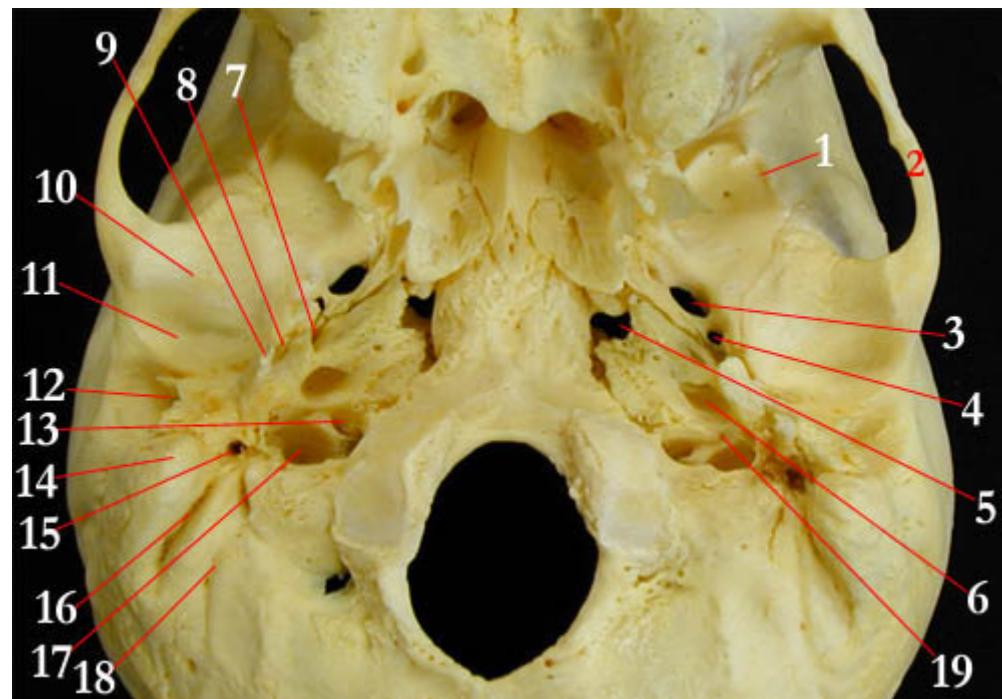

- 11.Fossa mandibularis
- 12.Porus acusticus externus
- 13.Fossula petrosa
- 14.Processus mastoideus
- 15.Foramen stylomastoideum
- 16.Incisura mastoidea
- 17.Fossa jugularis (Foramen jugulare)
- 18.Sulcus arteriae occipitalis
- 19.Canaliculus mastoideus

- 1.Foramen magnum
- 2.Condylus occipitalis
- 3.Fossa & Canalis condylaris
- 4.Linea nuchae superior
- 5.Crista occipitalis externa
- 6.Protuberantia occipitalis externa
- 7.Linea nuchae inferior
- 8.Tuberculum pharyngeum
- 9.Canalis hypoglossi (arrow)

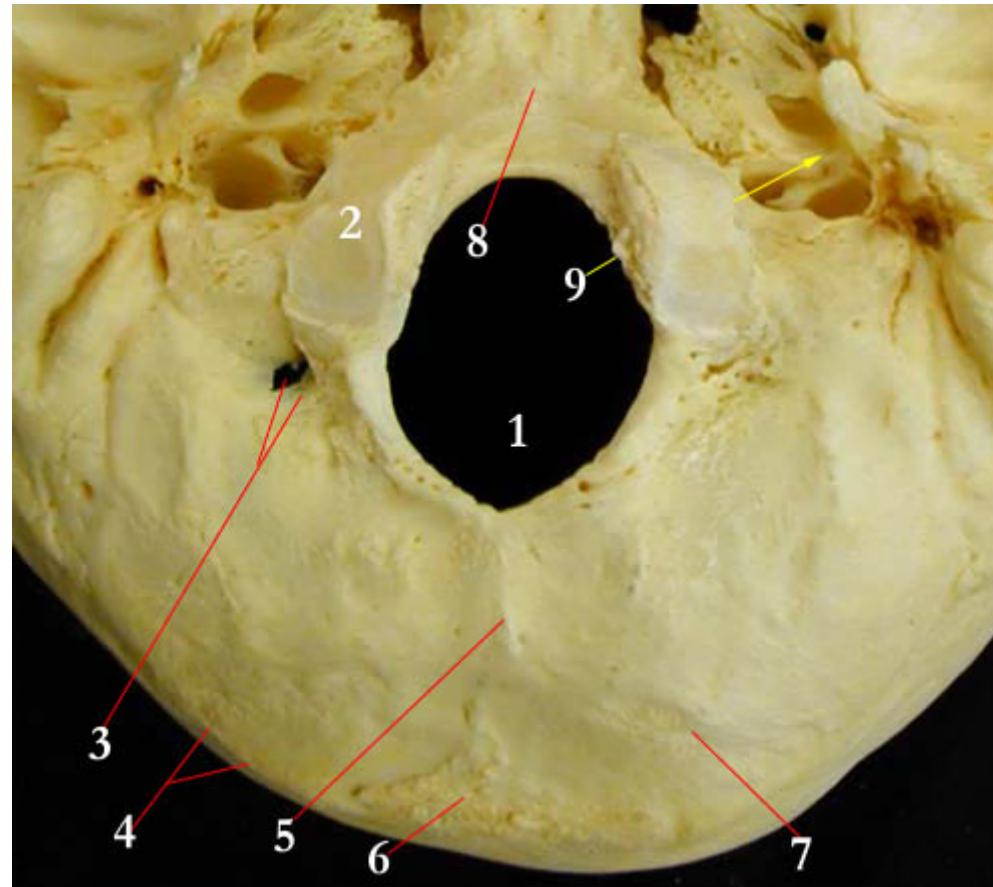

- 1.Sinus frontalis
- 2.Os lacrimale
- 3.Processus frontalis maxillae
- 4.Os nasale
- 5.Concha nasalis inferior
- 6.Meatus nasi inferior
- 7.Spina nasalis anterior
- 8.Processus palatinus maxillae
- 9.Lamina horizontalis ossis palatini
- 10.Processus pyramidalis ossis palatini
- 11.Lamina medialis processus pterygoidei

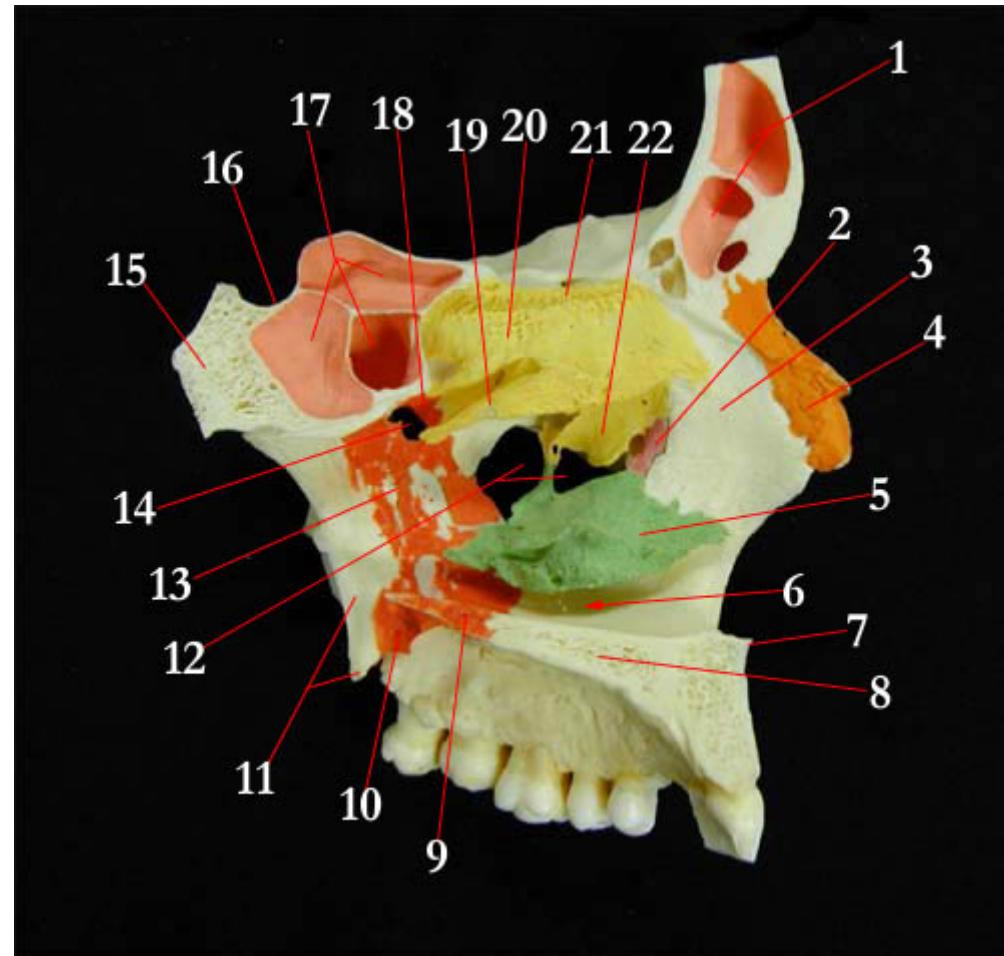

- 12.Hiatus maxillaris
- 13.Lamina perpendicularis ossis palatini
- 14.Foramen sphenopalatinum
- 15.Corpus ossis sphenoidalis
- 16.Fossa hypophysialis
- 17.Sinus sphenoidalis
- 18.Processus orbitalis ossis palatini
- 19.Concha nasalis media
- 20.Concha nasalis superior
- 21.Lamina cribrosa
- 22.Processus uncinatus

- 1.Sinus maxillaris
- 2.Os nasale
- 3.Os lacrimale
- 4.Lamina orbitalis
ossis ethmoidalis
- 5.Sinus frontalis
- 6.Hiatus maxillaris
- 7.Processus
orbitalis ossis
palatini
- 8.Foramen
sphenopalatinum
- 9.Tuber maxillae
- 10.Fossa
pterygopalatina
and Fissura
pterygomaxillaris
- 11.Lamina lateralis
processus
pterygoidei
- 12.Lamina
perpendicularis
ossis palatini
- 13.Concha nasalis
inferior



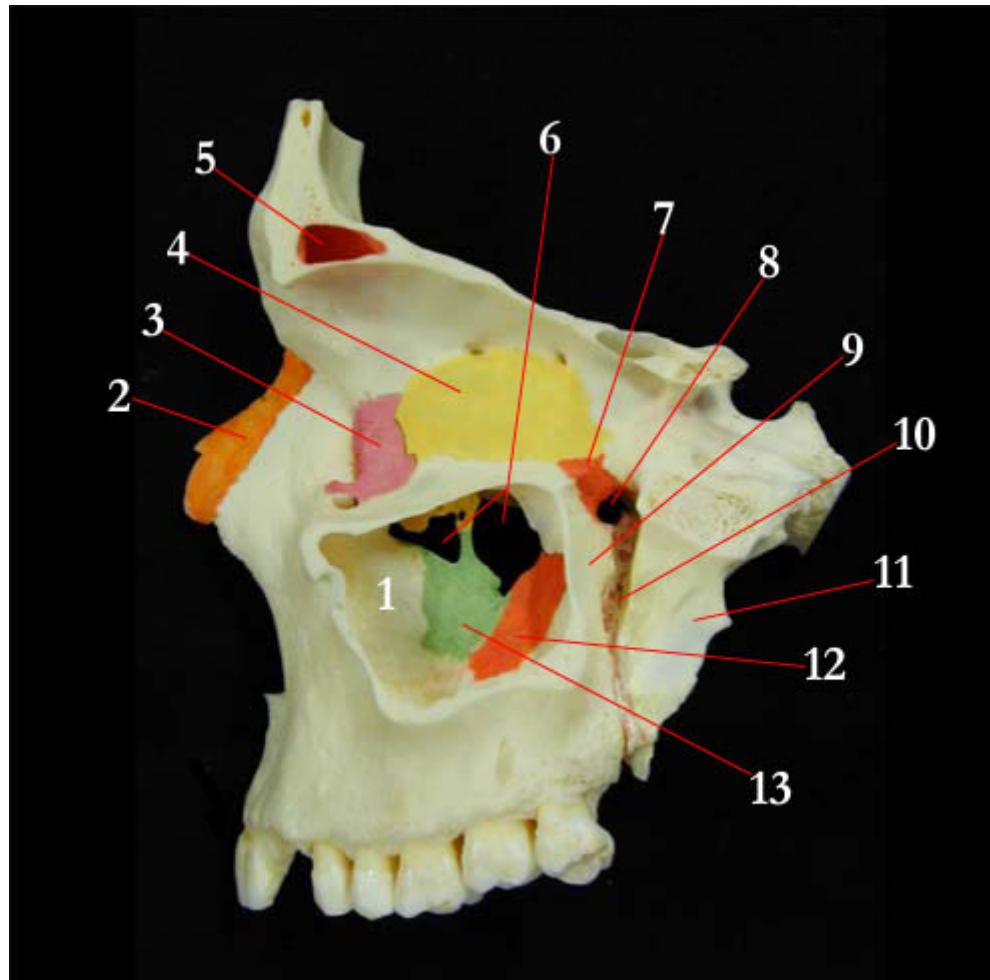

- 1.Vomer
- 2.Ala vomeris
- 3.Concha nasalis media
- 4.Concha nasalis inferior
- 5.Lamina medialis processus pterygoidei
- 6.Hamulus pterygoideus
- 7.Fossa pterygoidea
- 8.Lamina lateralis processus pterygoidei
- 9.Palatum durum
- 10.Condylus occipitalis



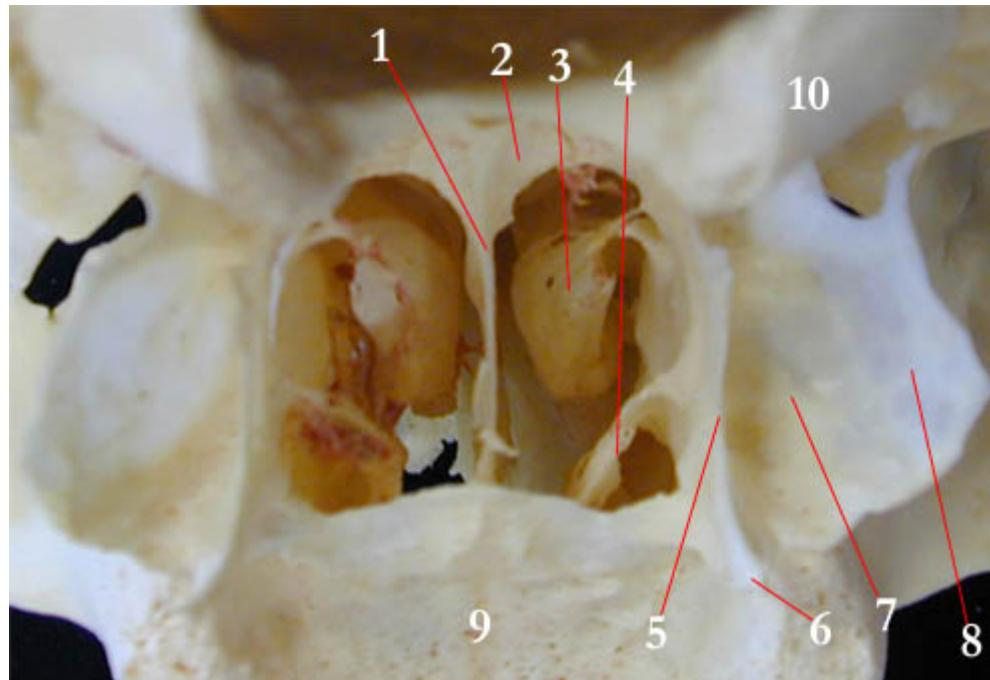

- 1.Sinus frontalis
- 2.Cellulae ethmoidales
- 3.Septum nasi
- 4.Concha nasalis inferior
- 5.Processus alveolaris mandibulae with teeth
- 6.Sinus maxillaris
- 7.Margo infraorbitalis
- 8.Linea innominata
- 9.Lamina orbitalis ossis ethmoidalis
- 10.Margo supraorbitalis



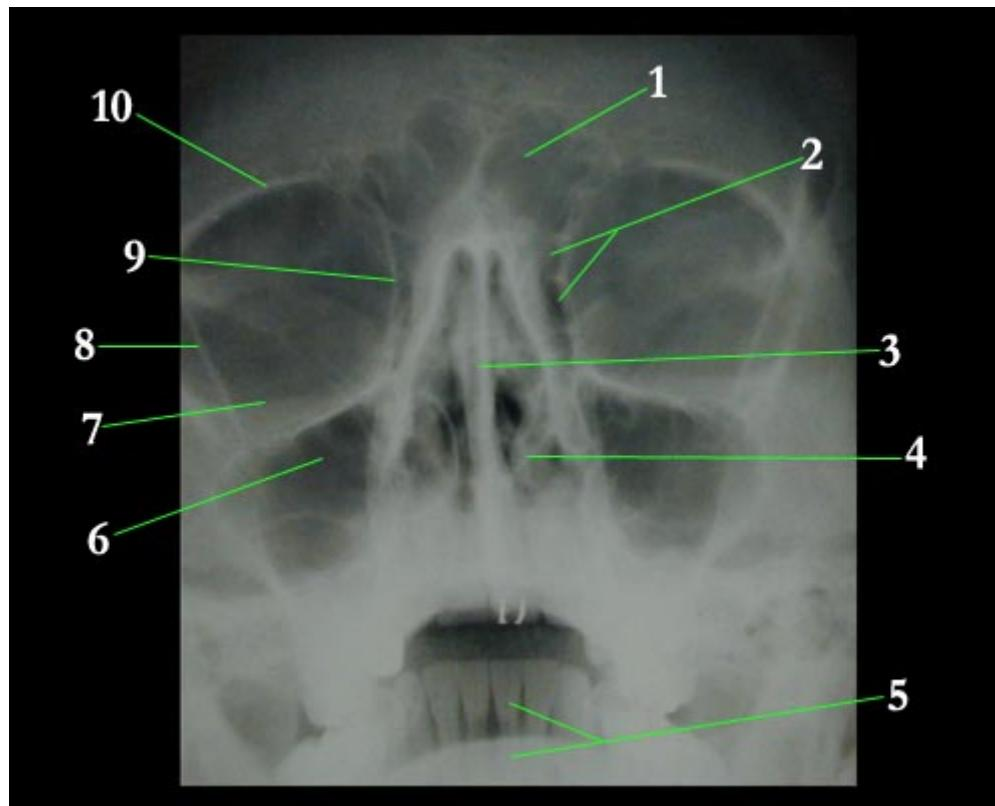

- 1.Processus condylaris
- 2.Processus coronoideus
- 3.Ramus mandibulae
- 4.Angulus mandibulae
- 5.Foramen mentale
- 6.Corpus mandibulae
- 7.Protuberantia mentalis
- 8.Septum interalveolare
- 9.Fovea dentalis



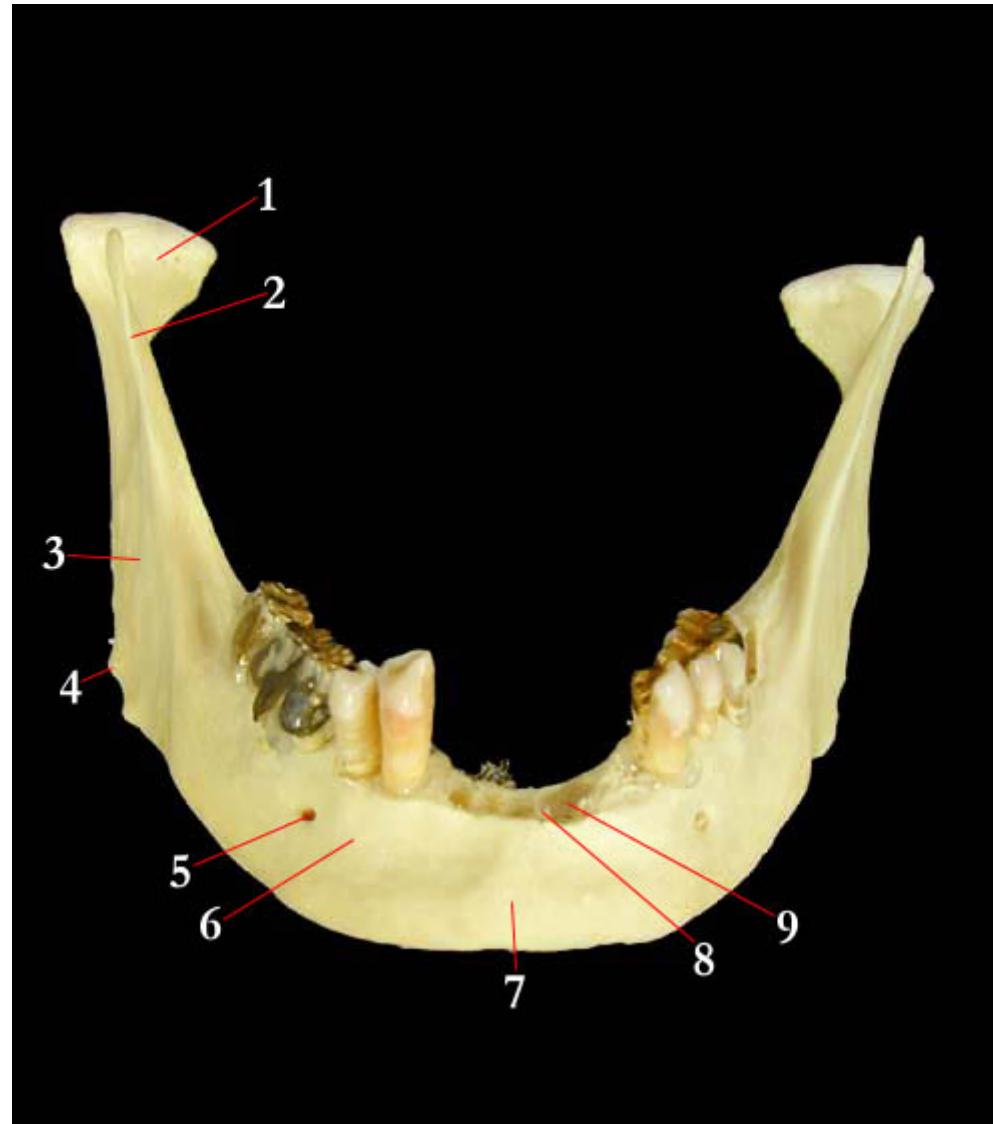

1. Caput mandibulae
2. Fovea pterygoidea
3. Processus coronoideus
4. Processus condylaris
5. Incisura mandibulae
6. Angulus mandibulae
7. Foramen mentale
8. Protuberantia mentalis
9. Jugum alveolare
10. Ramus mandibulae
11. Corpus mandibulae
12. Tuberousitas masseterica



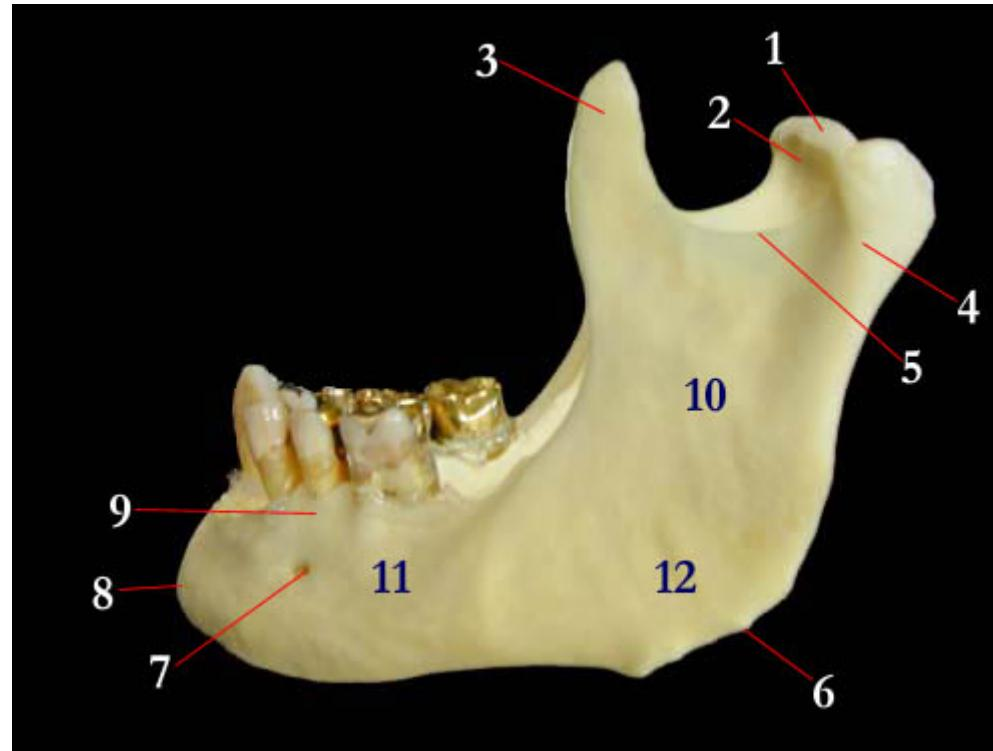

1. Spina mentalis
2. Angulus mandibulae
3. Tuber ositas pterygoidea
4. Sulcus mylohyoideus
5. Foramen mandibulae
6. Processus condylaris
7. Incisura mandibulae
8. Processus coronoideus
9. Lingula mandibulae
10. Fovea submandibularis
11. Linea mylohyoidea
12. Fovea sublingualis
13. Collum mandibulae



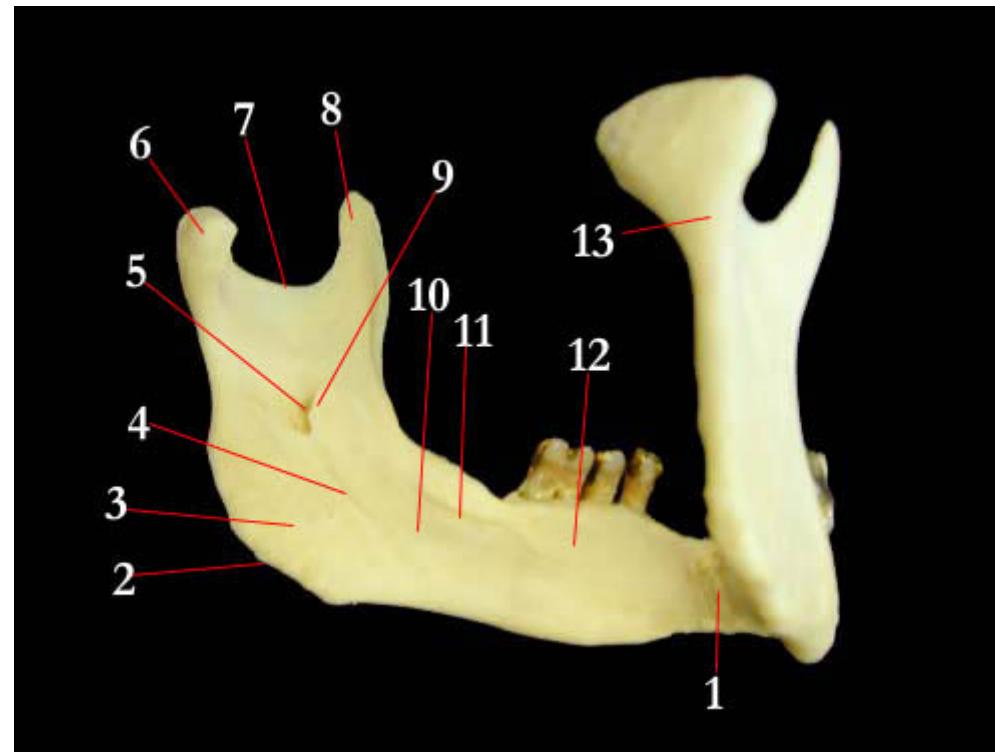

- 1.Angulus mandibulae
- 2.Foramen mandibulae
- 3.Lingula mandibulae
- 4.Fossa digastrica
- 5.Spina mentalis
- 6.Fovea sublingualis
- 7.Fovea submandibularis
- 8.Linea mylohyoidea
- 9.Sulcus mylohyoideus
- 10.Processus coronoideus
- 11.Incisura mandibulae
- 12.Processus condylaris
- 13.Tuberositas pterygoidea



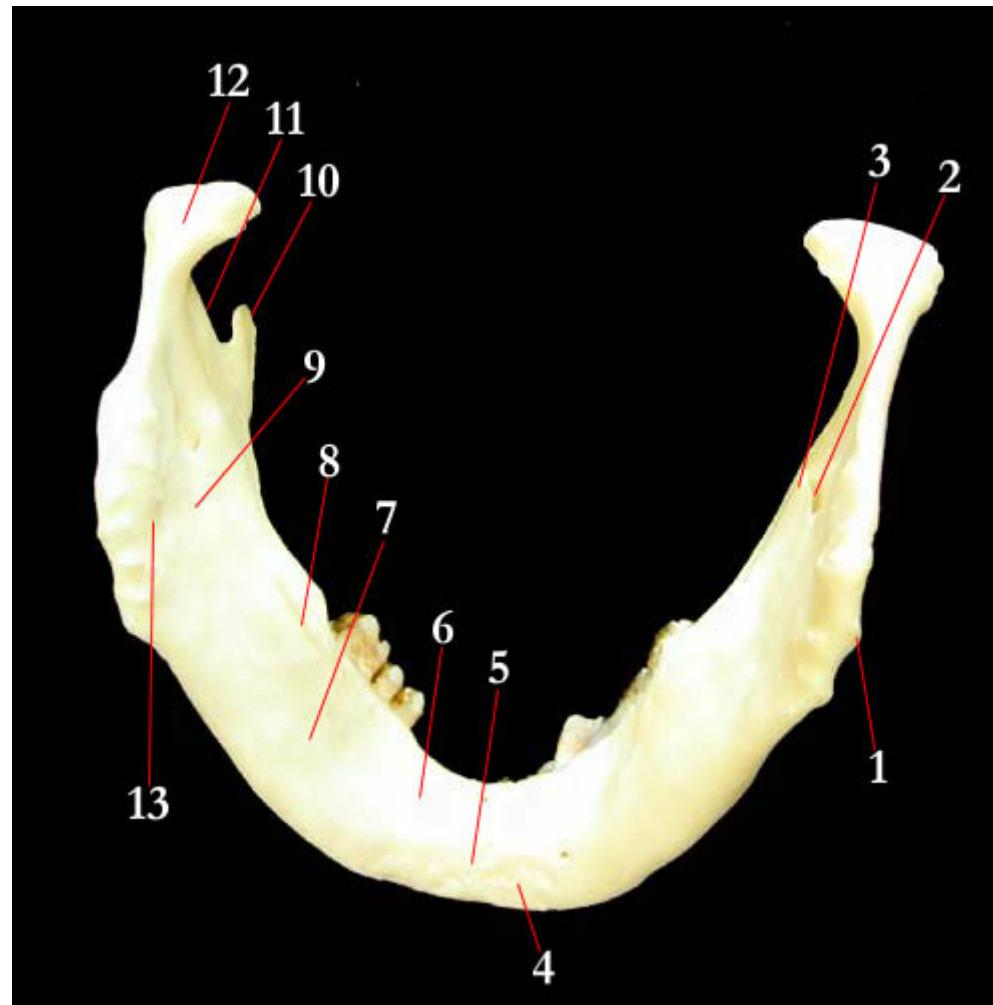

- 1.Fissura orbitalis superior
- 2.Canalis opticus
- 3.Margo supraorbitalis
- 4.Foramen ethmoidale posterius
- 5.Foramen ethmoidale anterius
- 6.Spina trochlearis
- 7.Incisura frontalis
- 8.Crista lacrimalis posterior
- 9.Fossa sacci lacrimalis
- 10.Crista lacrimalis anterior
- 11.Foramen zygomaticofaciale
- 12.Fissura orbitalis inferior
- 13.Sulcus infraorbitalis
- 14.Margo infraorbitalis
- 15.Foramen infraorbitale



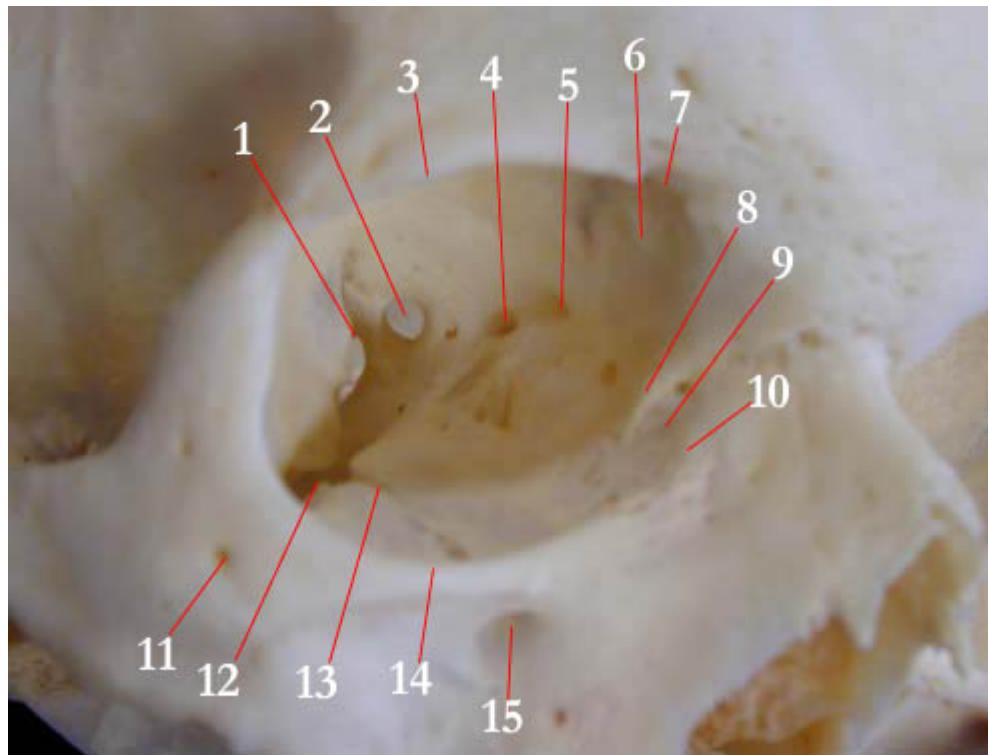

- 1.Margo supraorbitalis
- 2.Sinus frontalis
- 3.Foramen ethmoidale anterius
- 4.Lamina orbitalis ossis ethmoidalis
- 5.Foramen ethmoidale posterius
- 6.Processus orbitalis ossis palatini
- 7.Canalis opticus
- 8.Fossa hypophysialis
- 9.Foramen sphenopalatinum
- 10.Facies orbitalis maxillae
- 11.Canalis nasolacrimalis
- 12.Crista lacrimalis posterior
- 13.Fossa sacci lacrimalis
- 14.Crista lacrimalis anterior
- 15.Os nasale



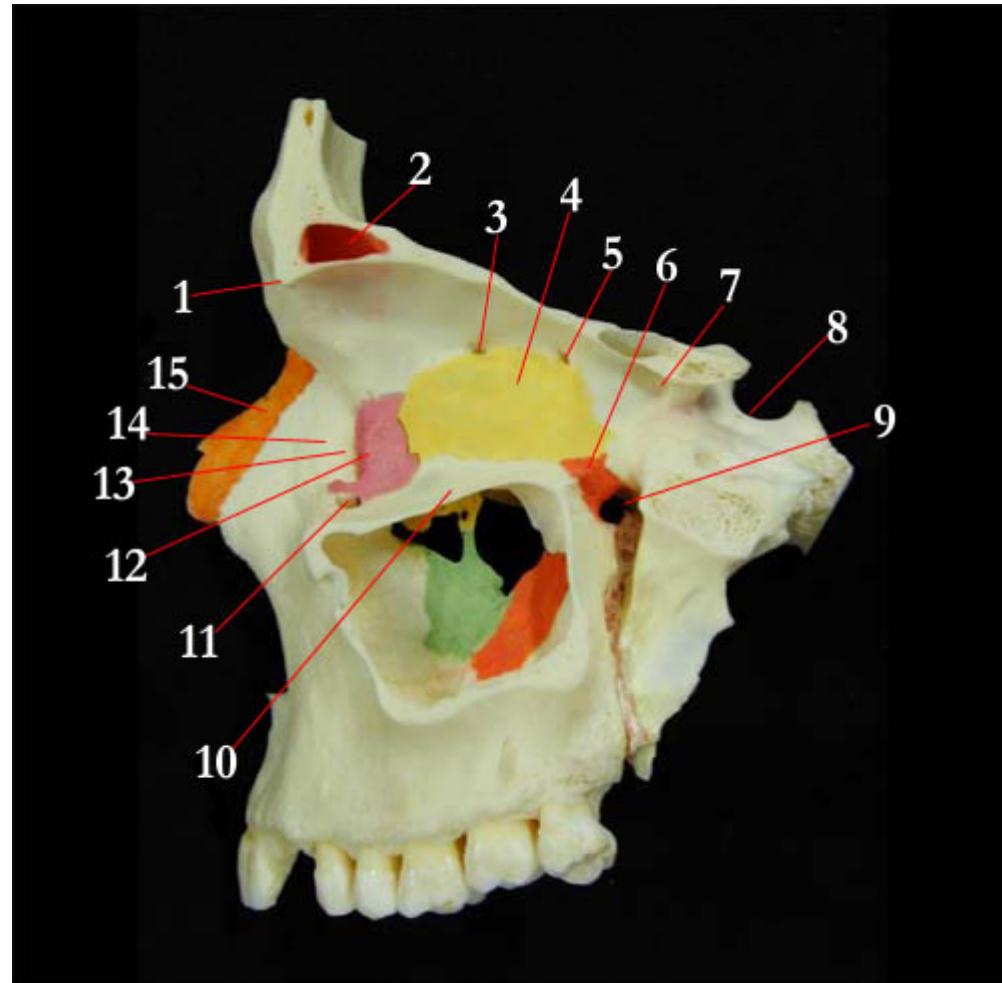

- 1.Sutura sagittalis
- 2.Sutura coronalis
- 3.Os frontale
- 4.Os parietale



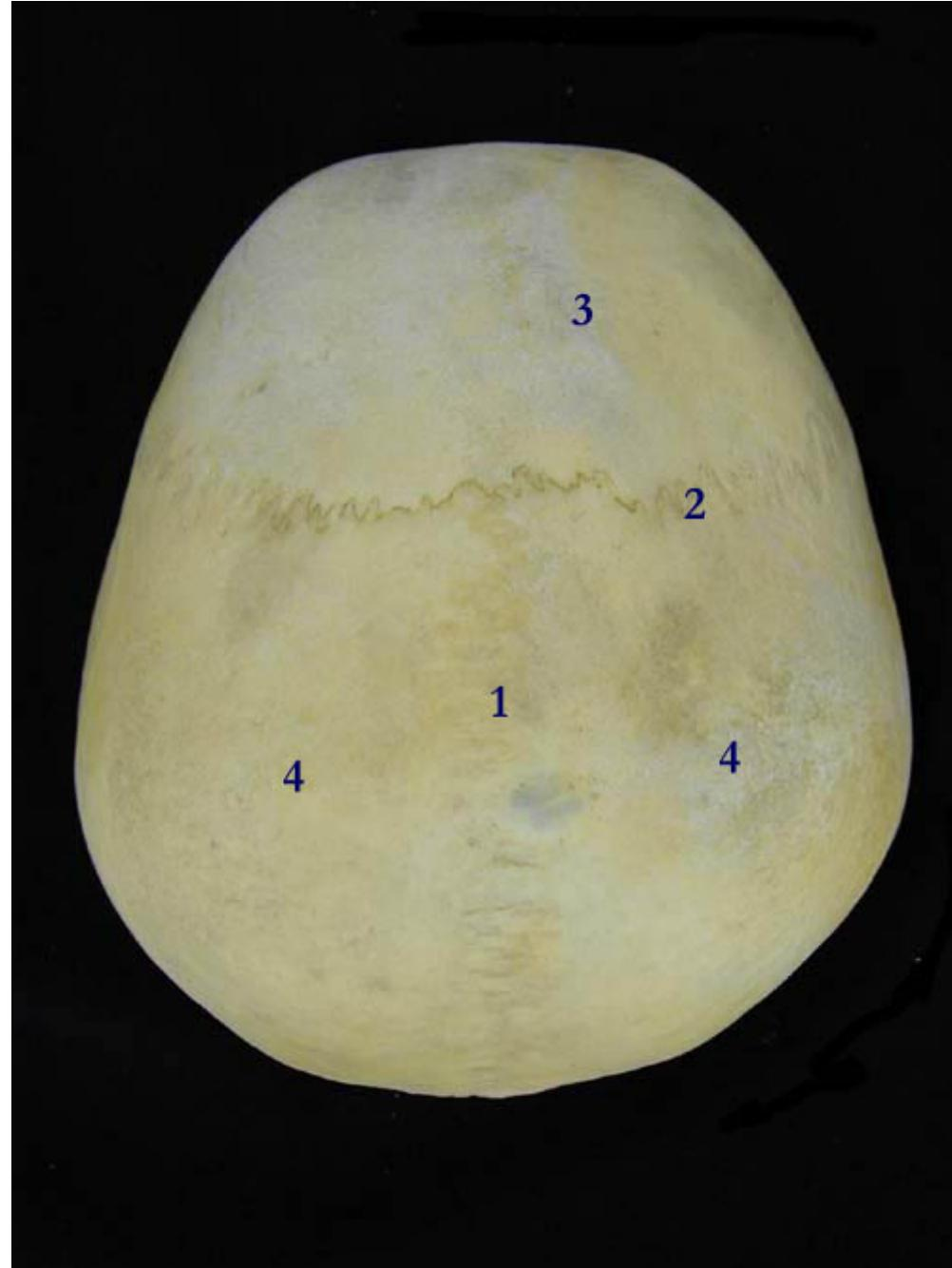

- 1.Sulcus sinus sagittalis superioris
- 2.Sulci arteriosi
- 3.Crista frontalis
- 4.Lamina interna
- 5.Diploe
- 6.Lamina externa
- F=frontal
- O=occipital



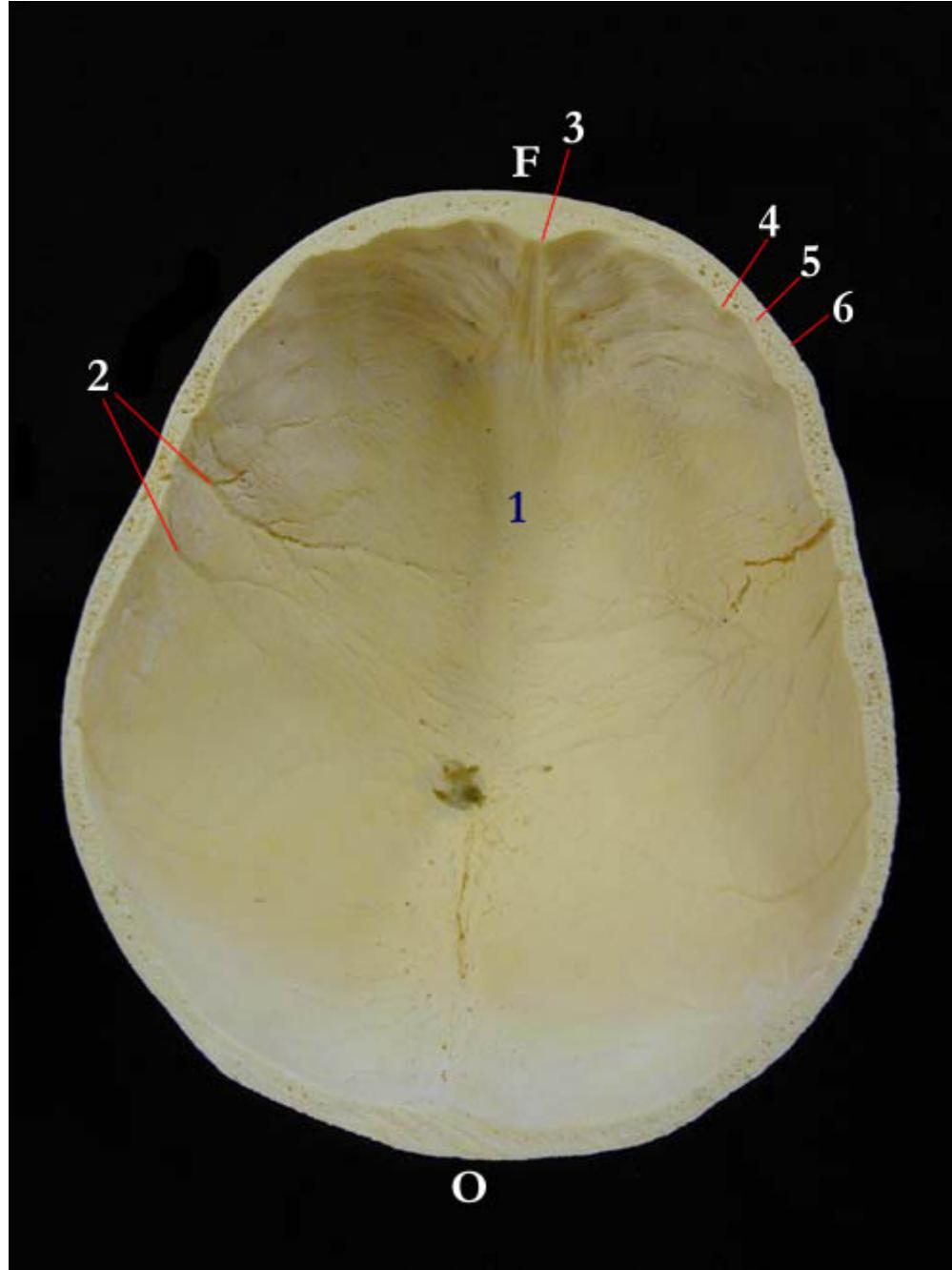

- 1.Fissura orbitalis superior
- 2.Tuber frontale
- 3.Os nasale
- 4.Glabella
- 5.Septum nasi osseum
- 6.Arcus superciliaris
- 7.Incisura frontalis
- 8.Foramen supraorbitale
- 9.Margo supraorbitalis
- 10.Canalis opticus
- 11.Margo infraorbitalis



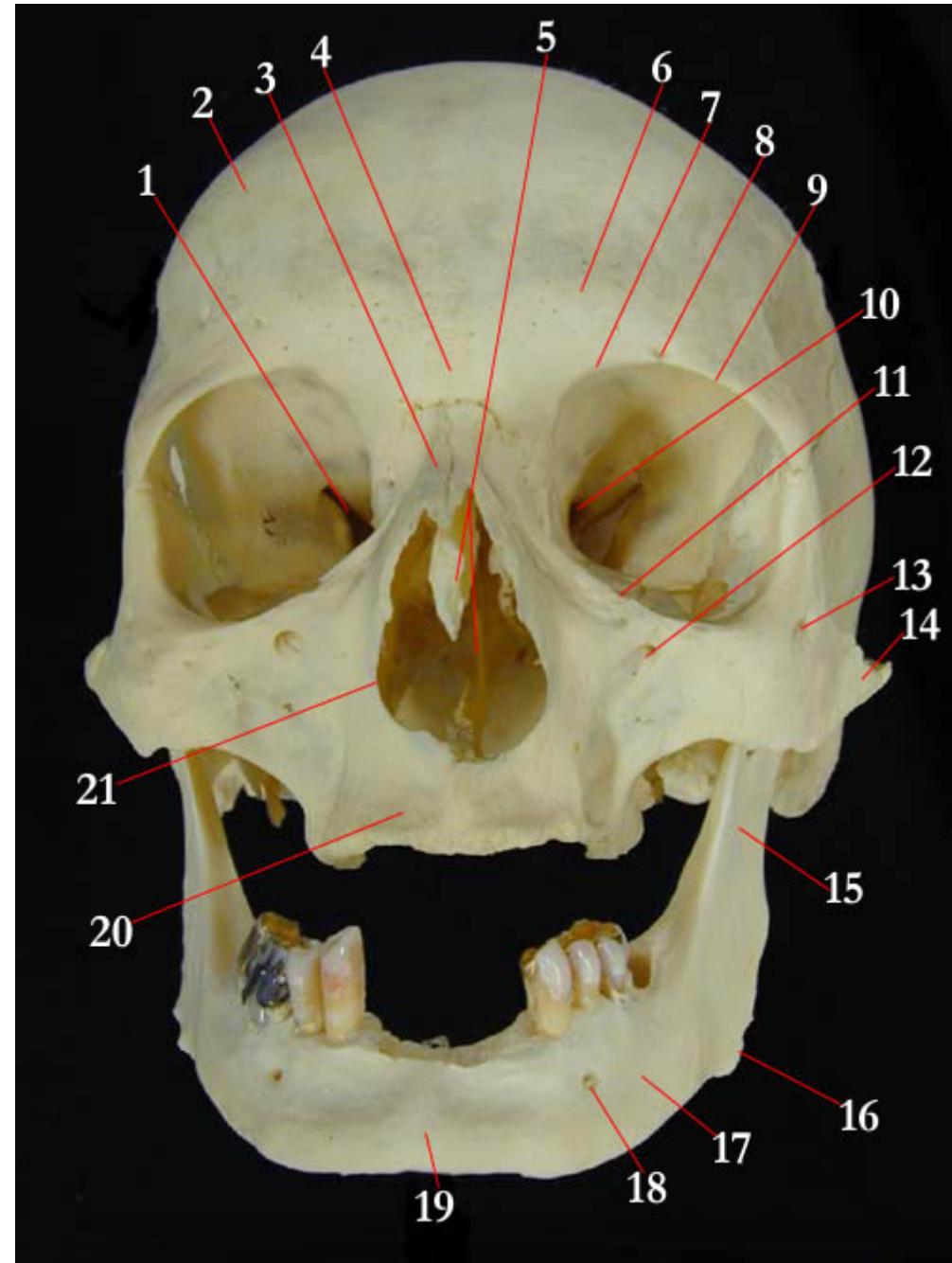

- 12.Fossa canina with Foramen infraorbitale
- 13.Foramen zygomaticofaciale
- 14.Arcus zygomaticus
- 15.Ramus mandibulae
- 16.Angulus mandibulae
- 17.Corpus mandibulae
- 18.Foramen mentale
- 19.Protuberantia mentalis
- 20.Processus alveolaris maxillae
- 21.Apertura piriformis