www.fisiokinesiterapia.biz

Clavicola di destra





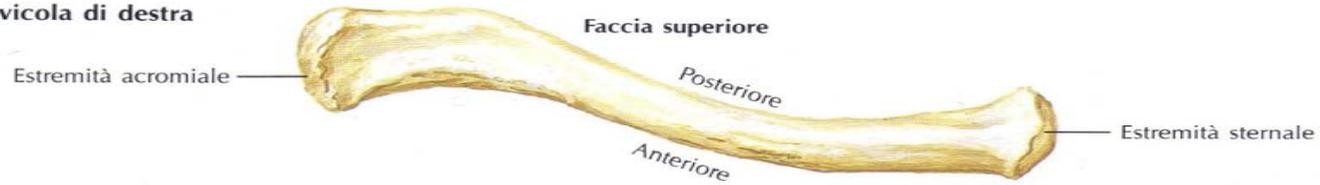

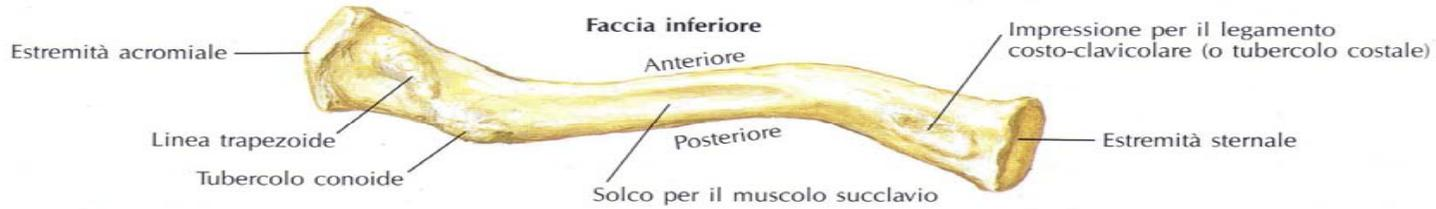

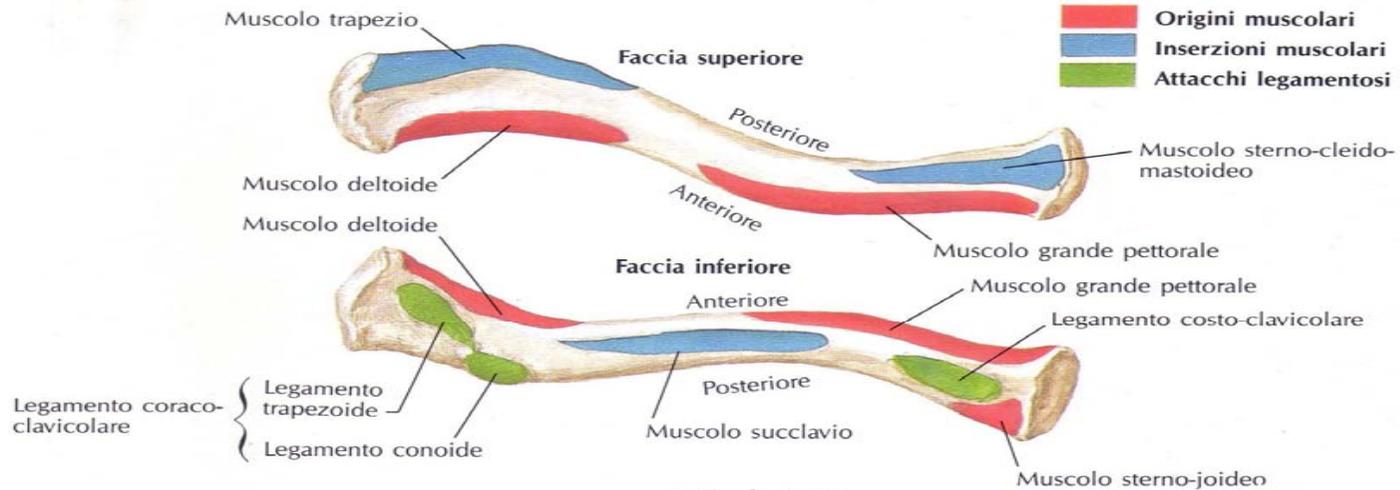

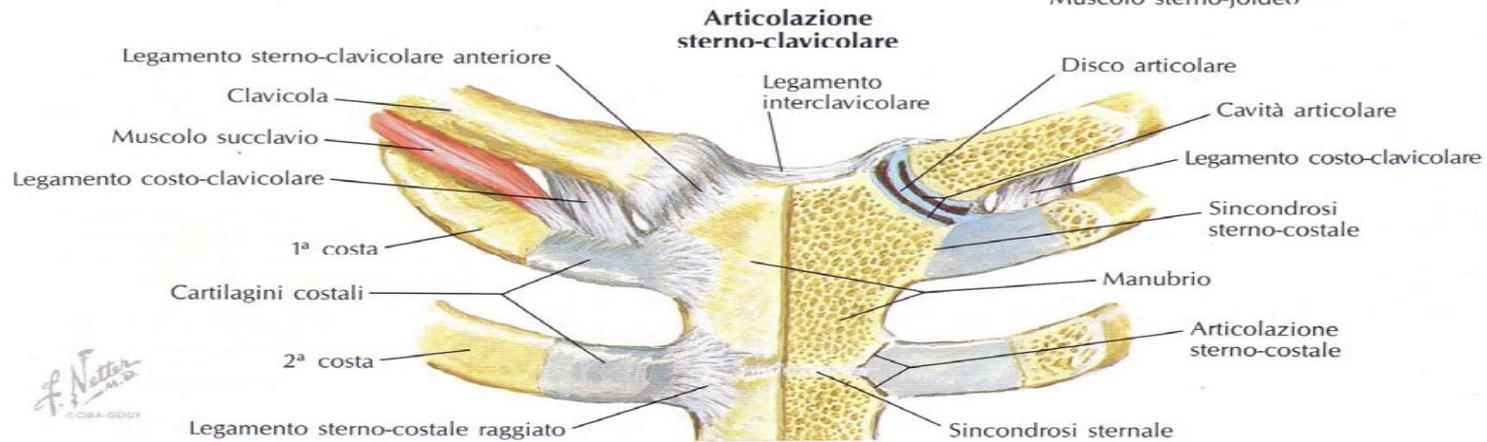

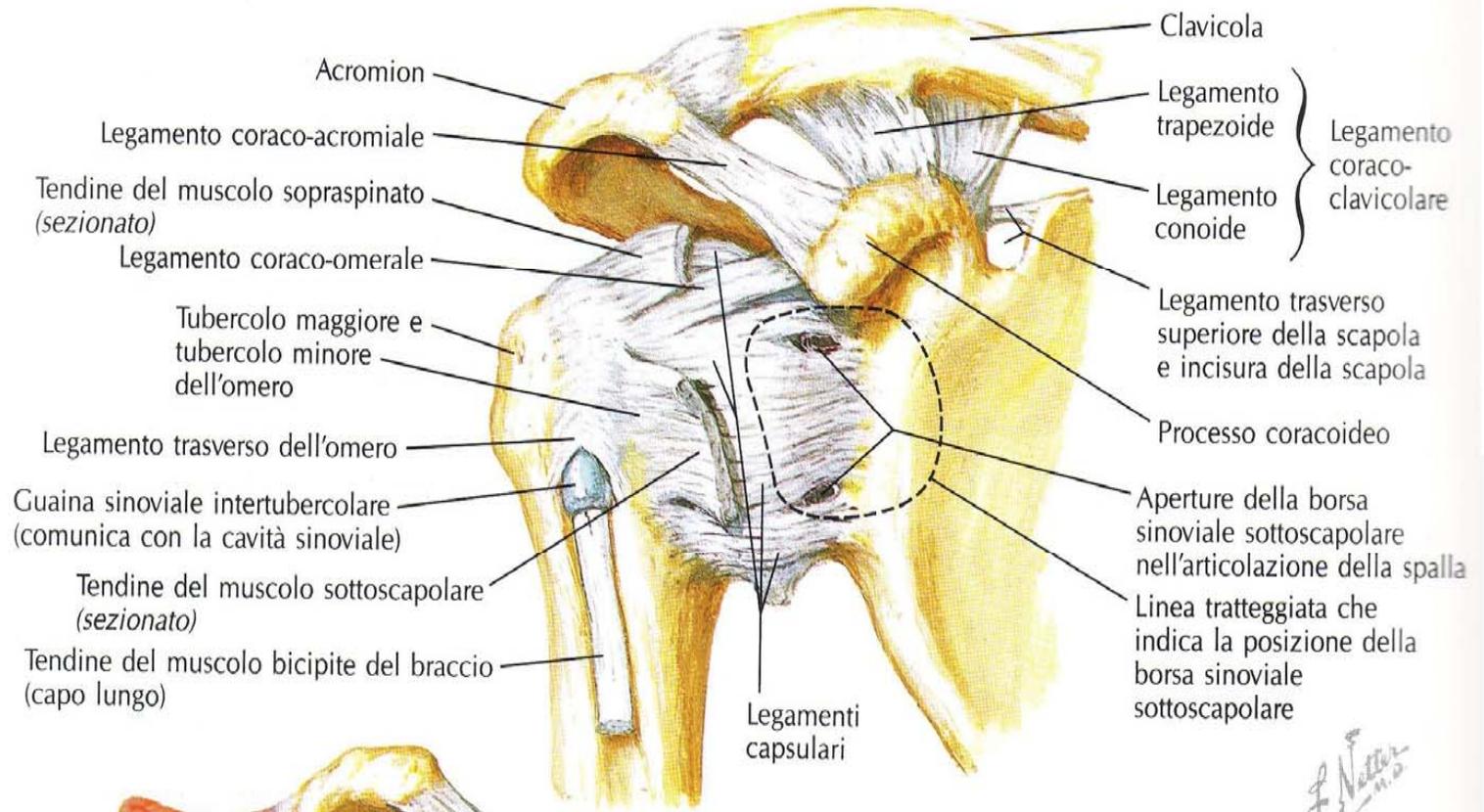

F. Netter M.D.
© CIBA-GEIGY

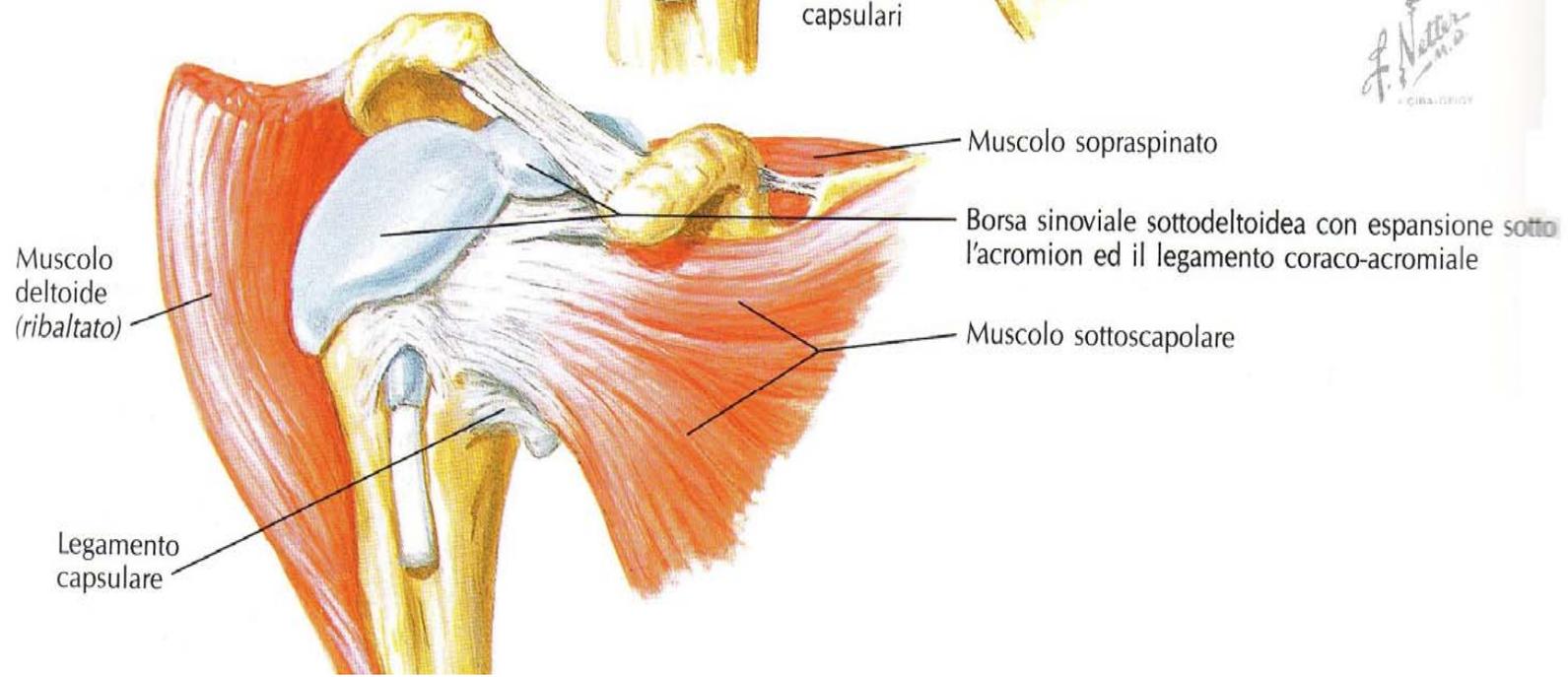

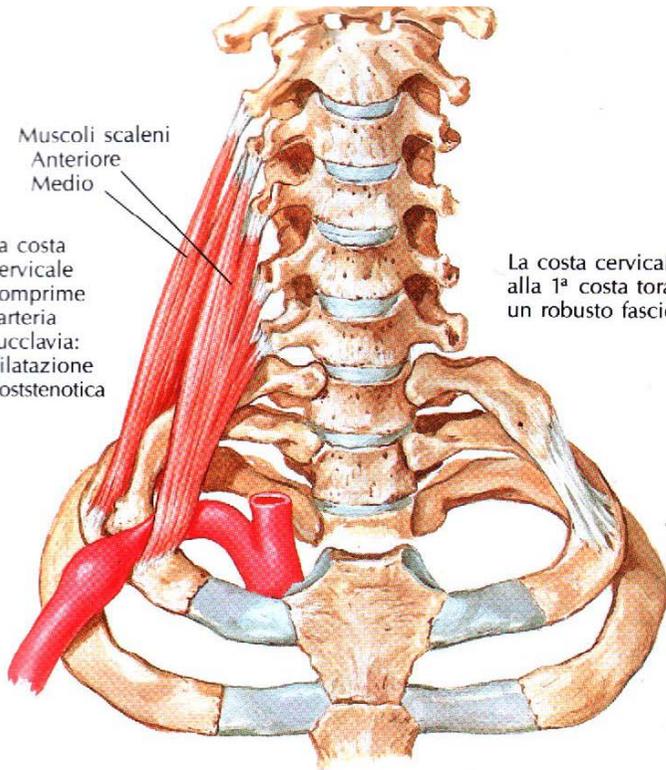

Muscoli scaleni
Anteriore
Medio

La costa
cervicale
comprime
l'arteria
succlavia:
dilatazione
poststenotica

La costa cervicale aderisce
alla 1ª costa toracica con
un robusto fascio fibroso



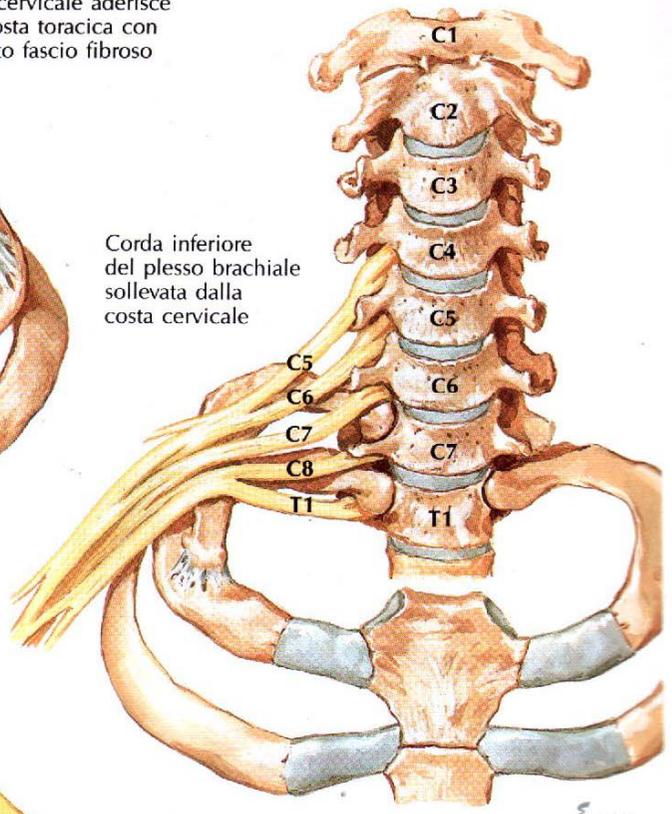

Corda inferiore
del plesso brachiale
sollevata dalla
costa cervicale

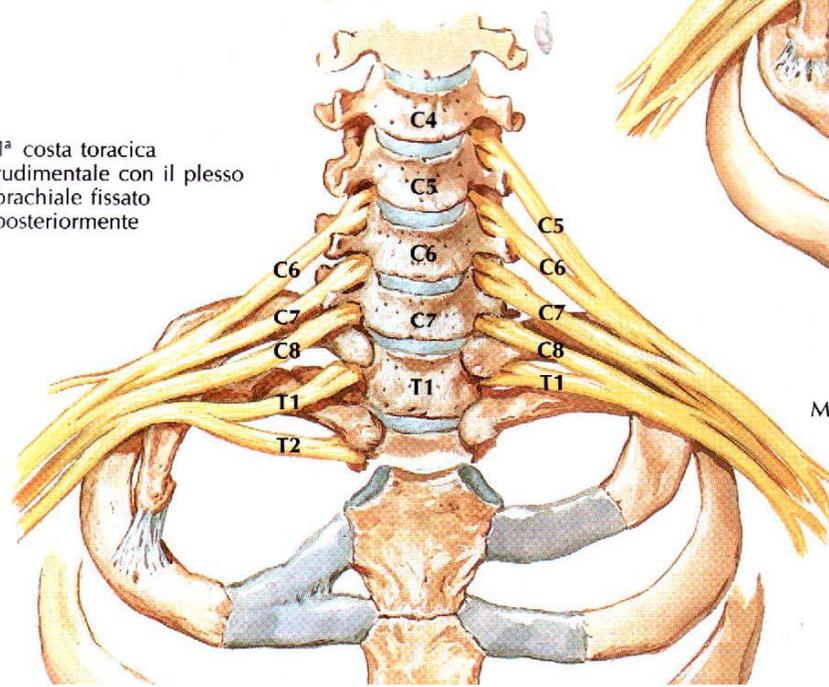

1ª costa toracica
rudimentale con il plesso
brachiale fissato
posteriormente

Morfologia normale

Nota: la costa cervicale è anche
spesso asintomatica

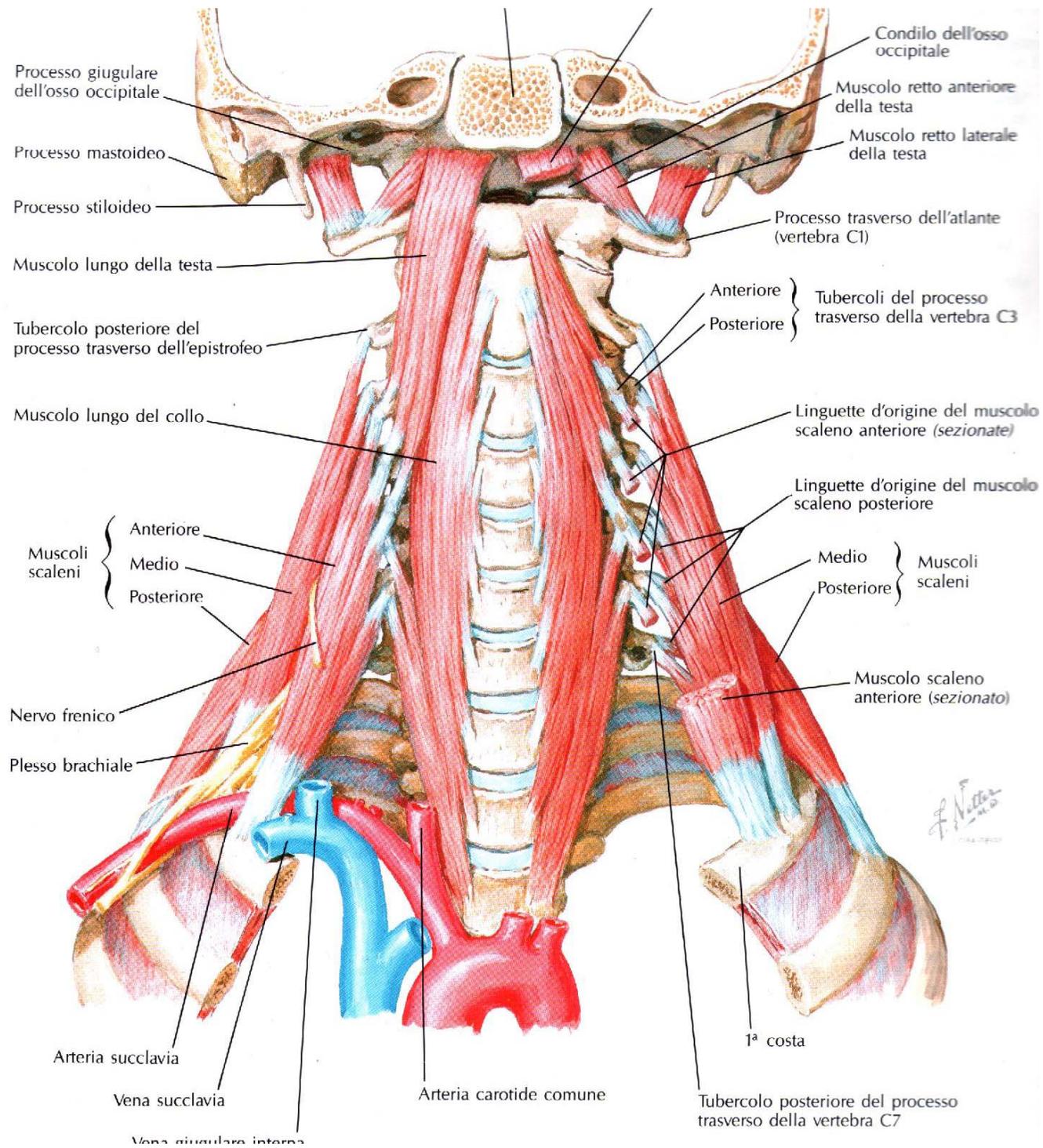

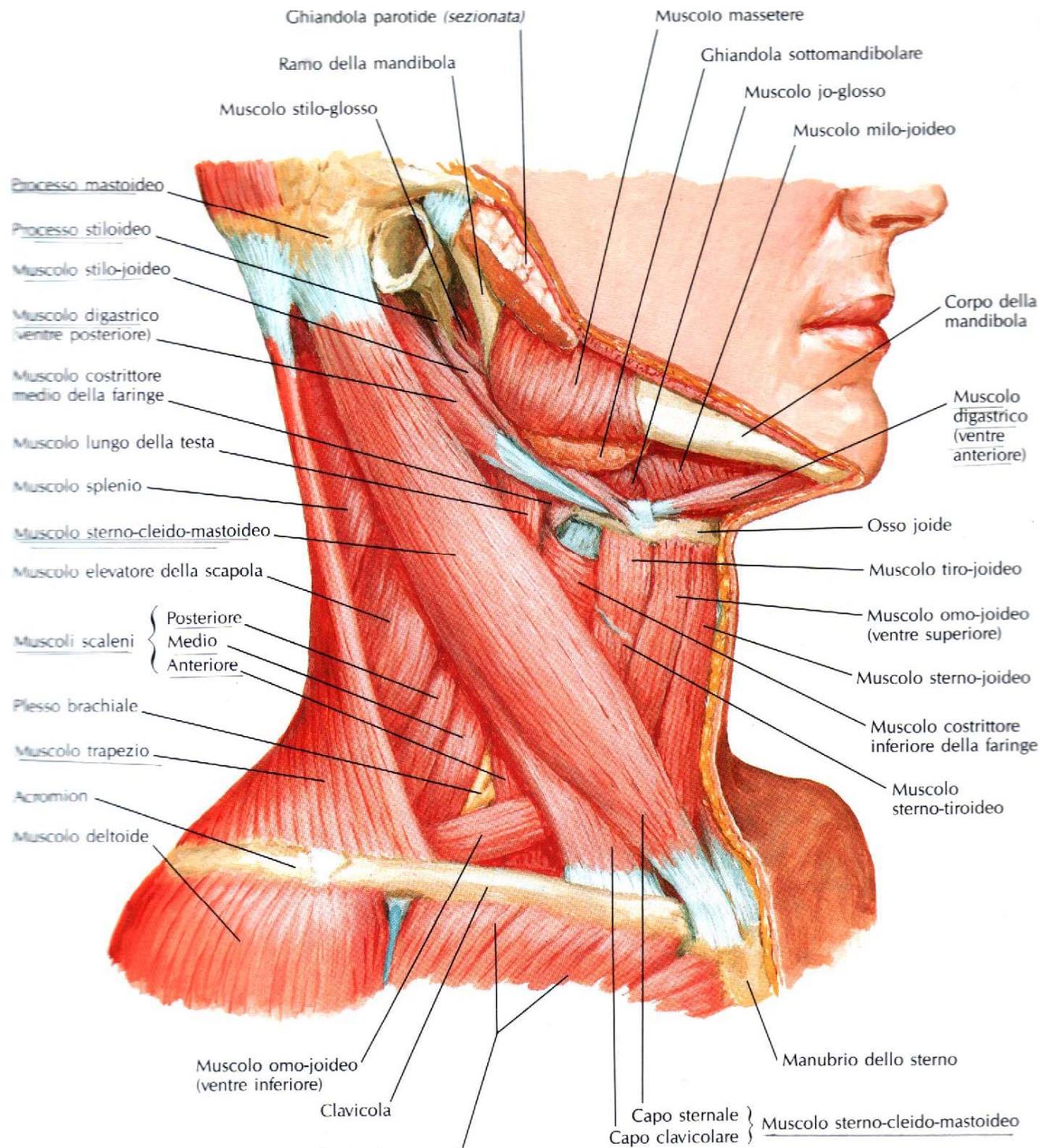

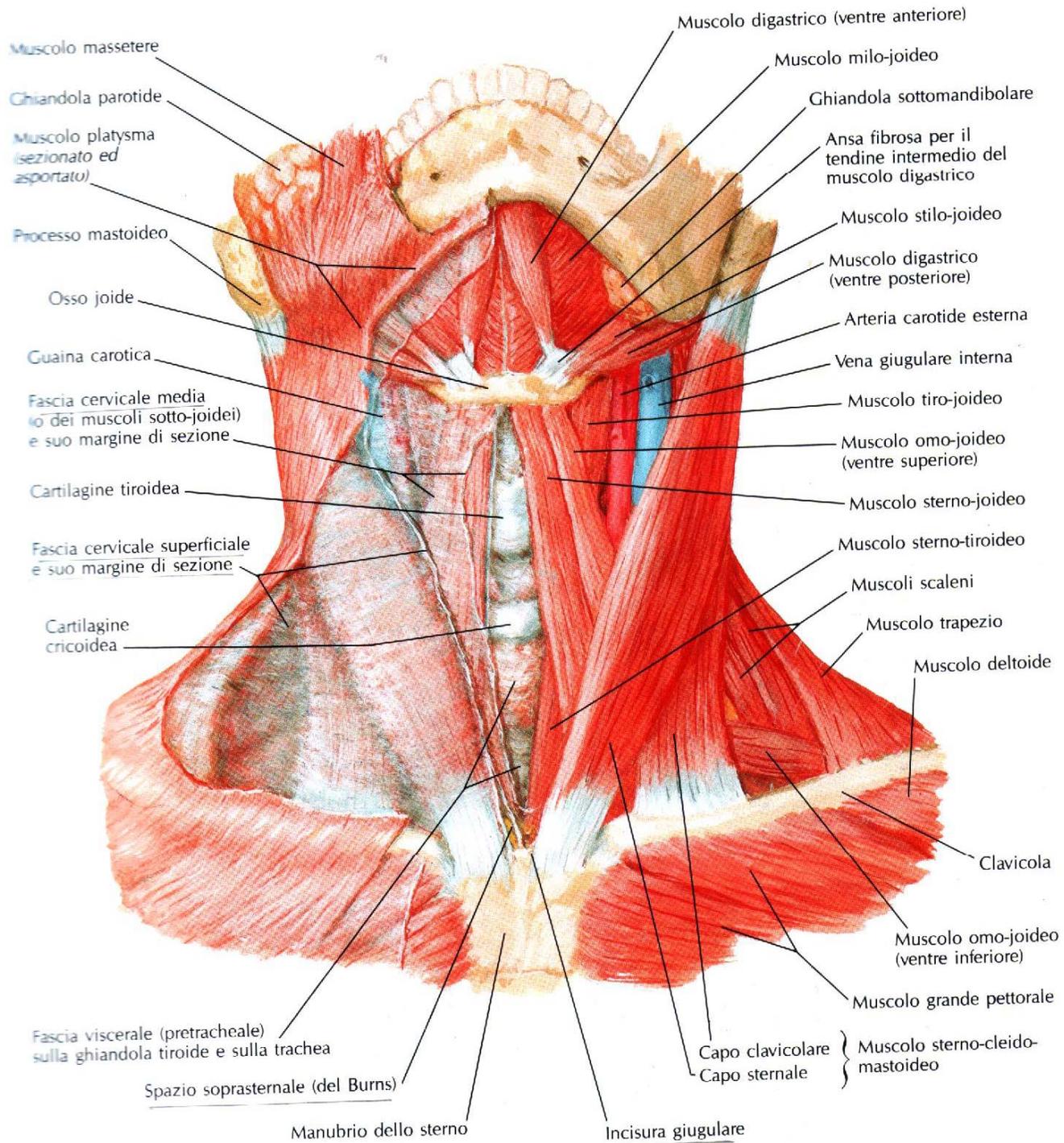

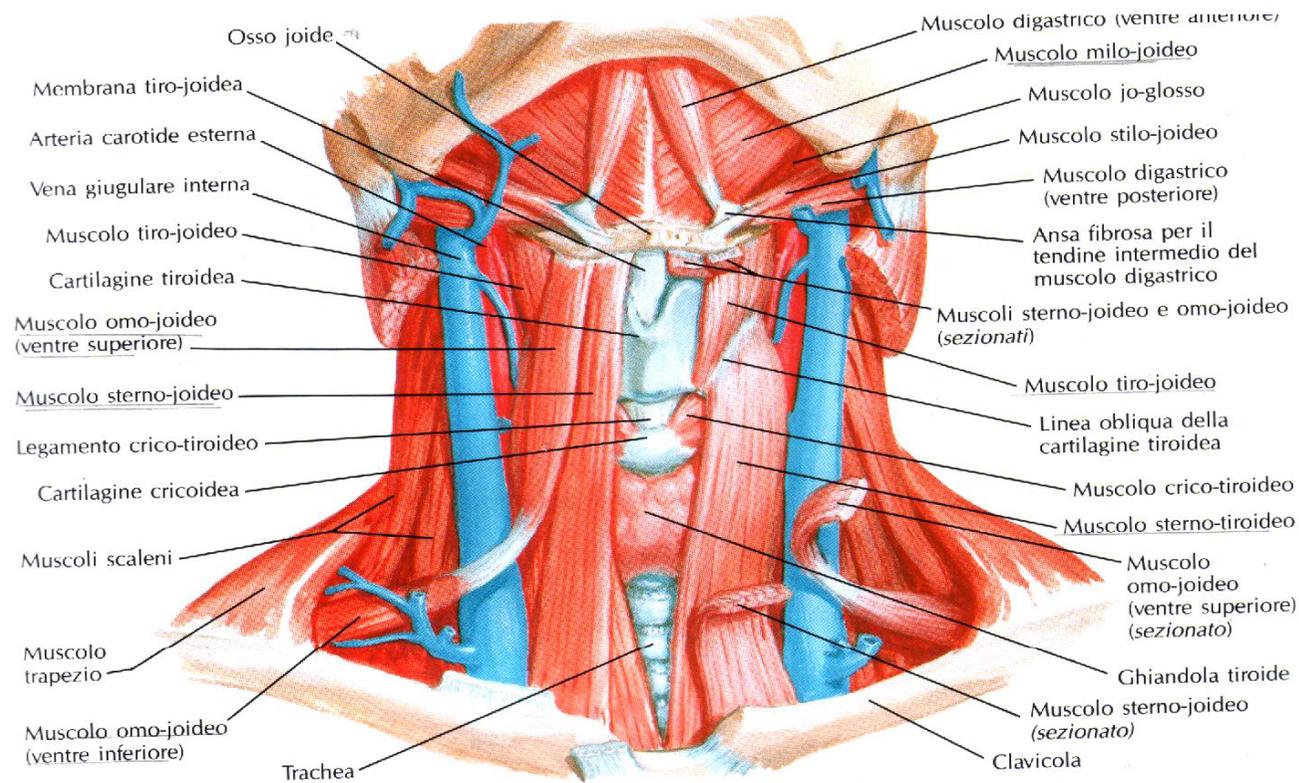

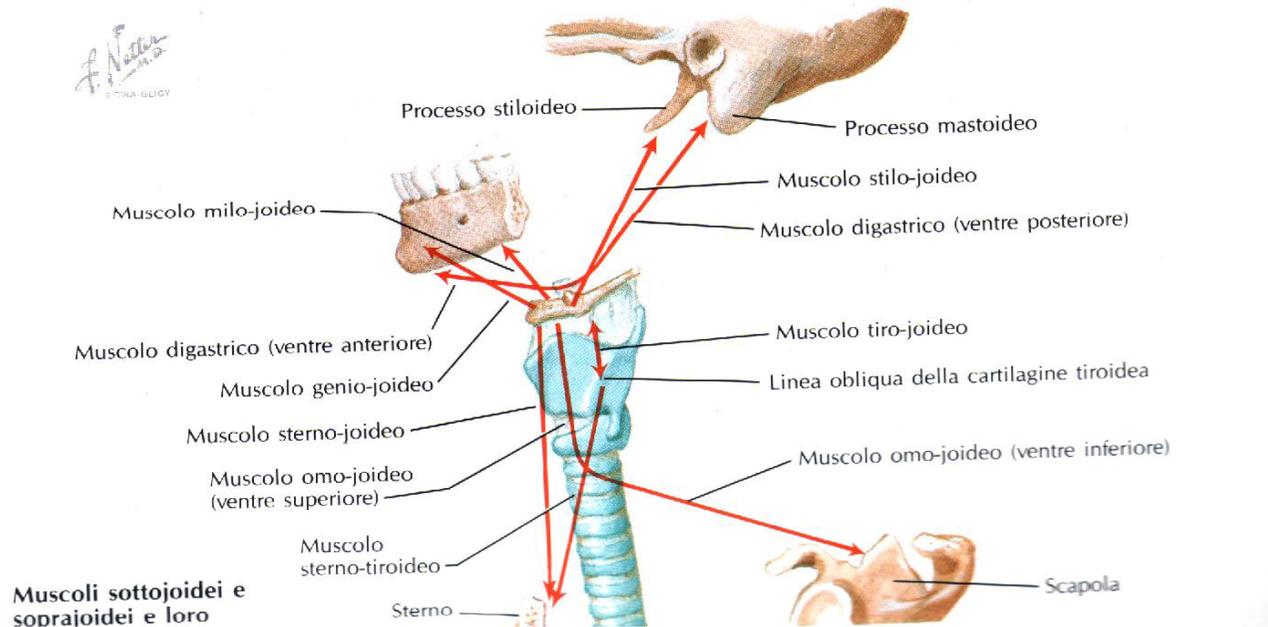

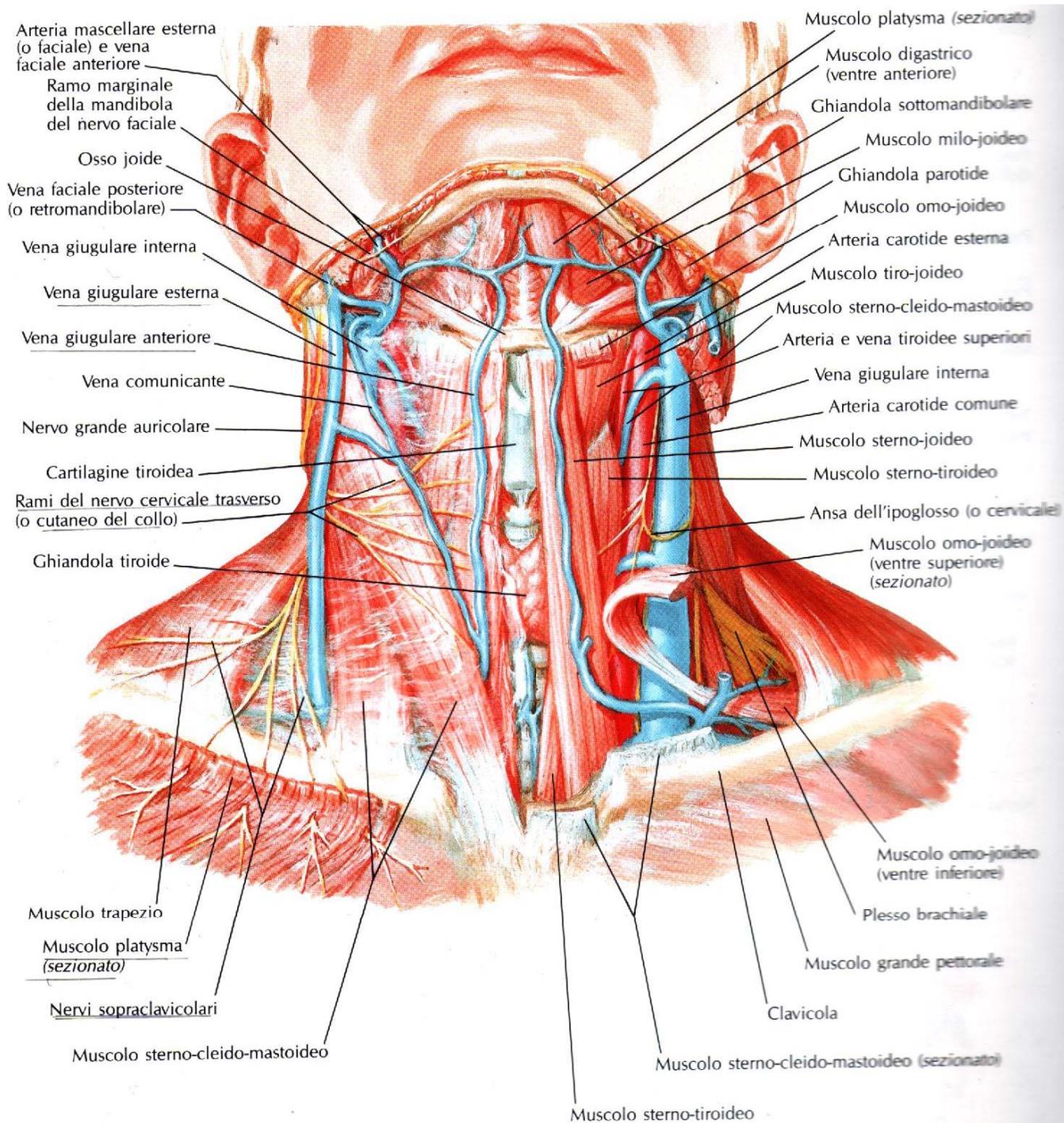

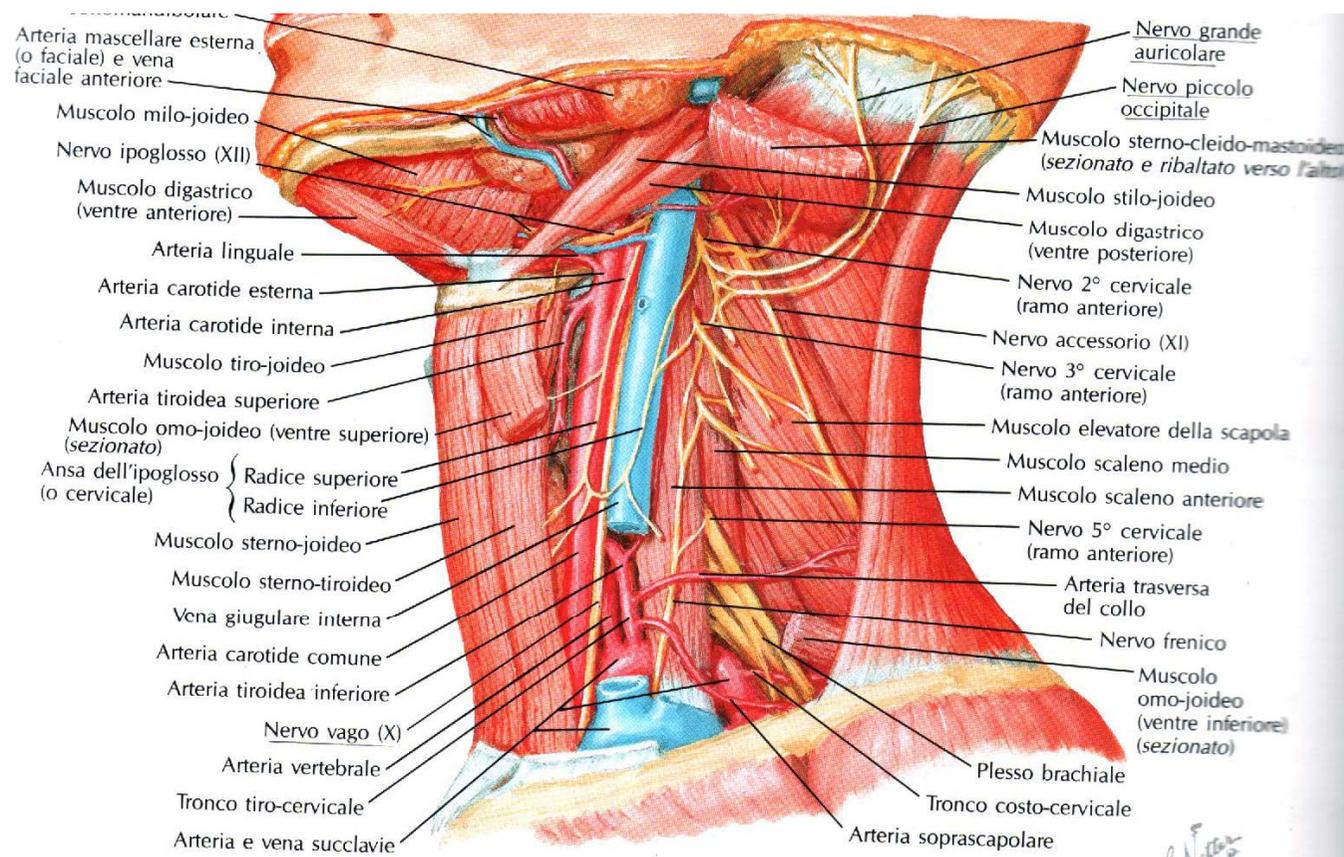

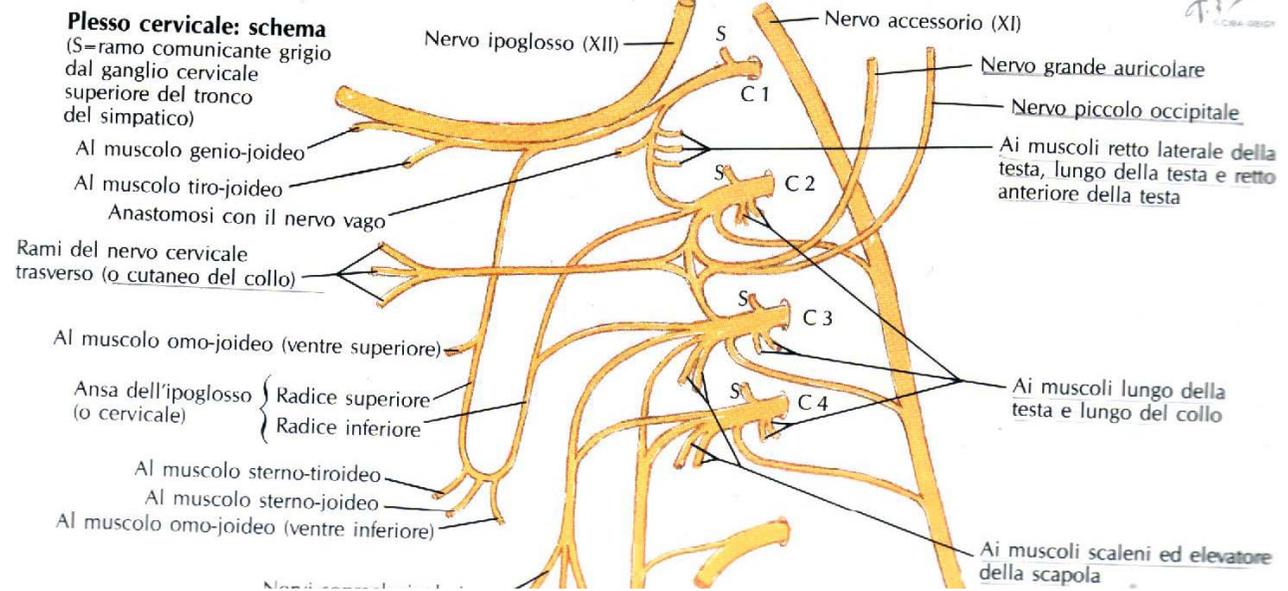

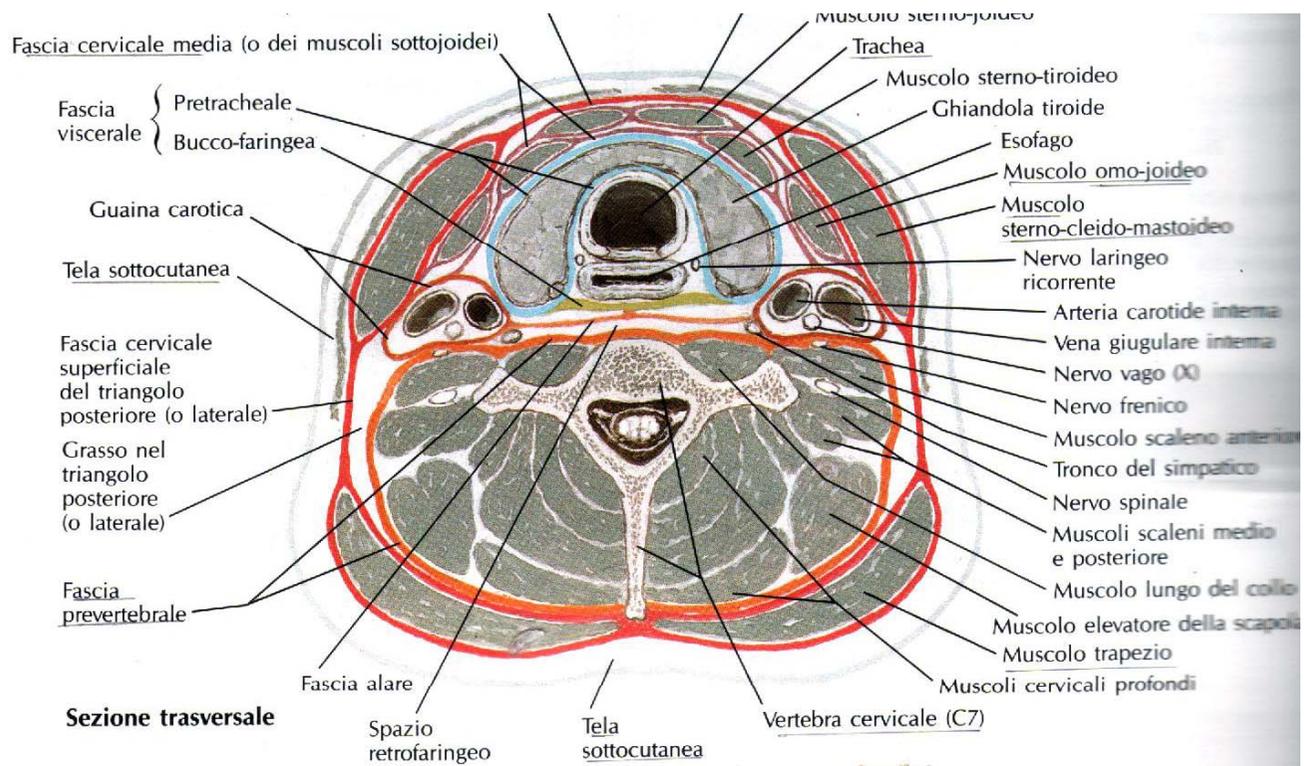

Sezione sagittale

