SCHELETRO ASSILE

- Cranio (22 ossa)
- Ossa associate al cranio (7)
- Colonna vertebrale (26)
- Gabbia toracica (25)

www.fisiokinesiterapia.biz



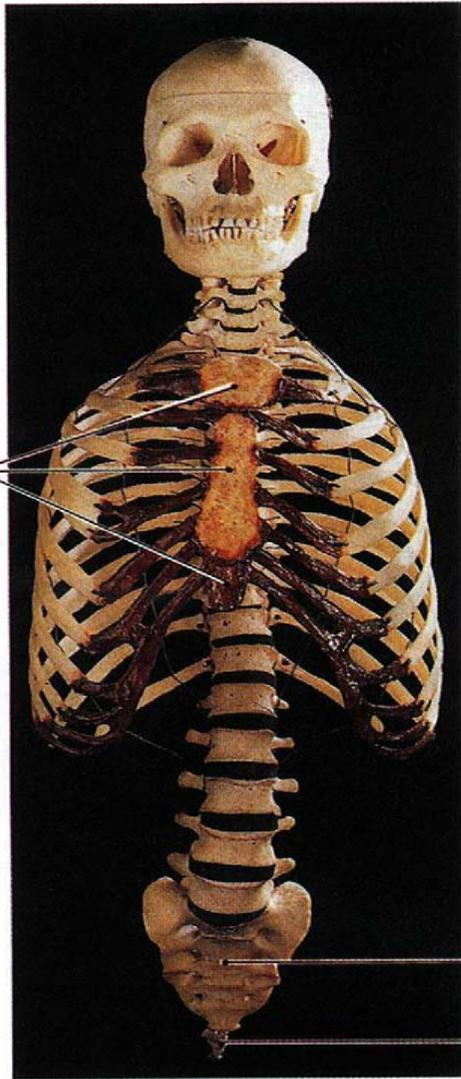

Cranio

Coste

Vertebre lombari

Sacro

Coccige

Sterno

Coste



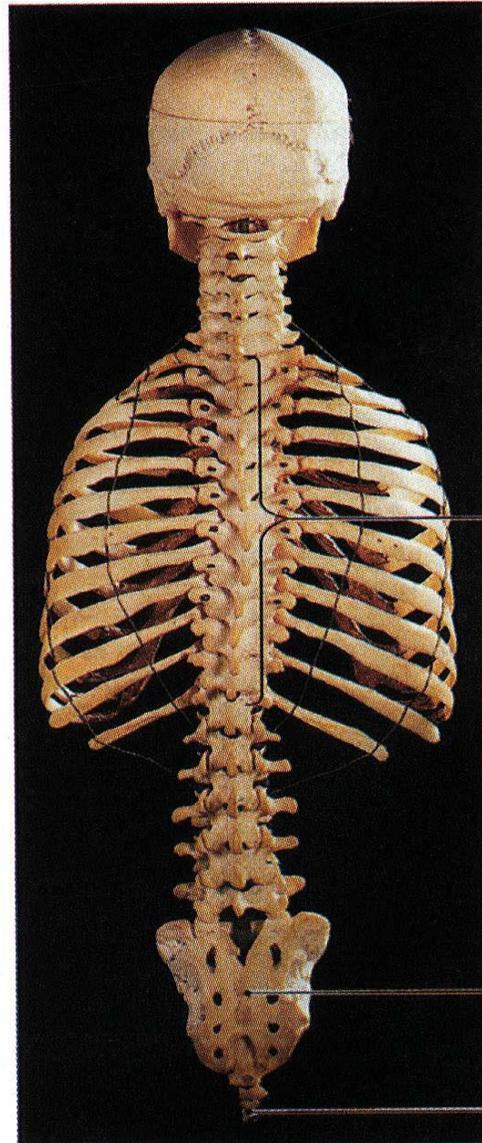

Cranio

Vertebre cervicali

Vertebre toraciche

Vertebre lombari

Sacro

Coccige

LA COLONNA VERTEBRALE



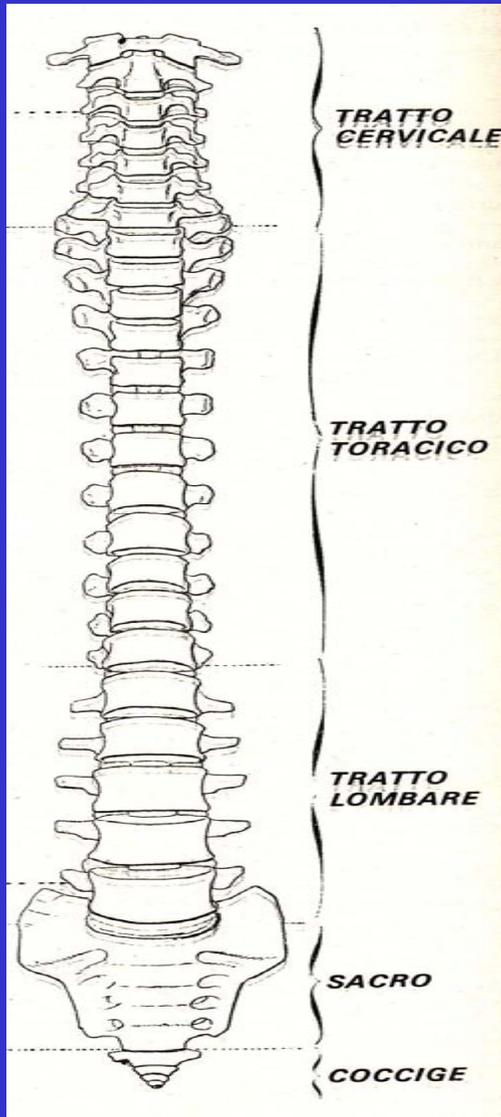

- 7 vertebre cervicali
- 12 vertebre toraciche
- 5 vertebre lombari
- 1 osso sacro
- 1 osso coccigeo



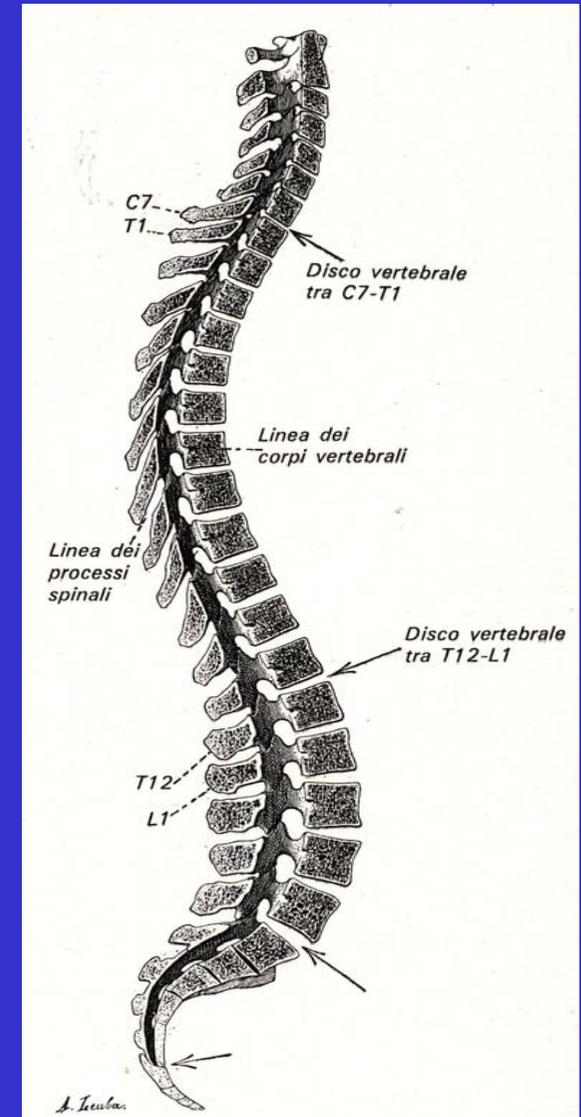

Le curve della colonna vertebrale



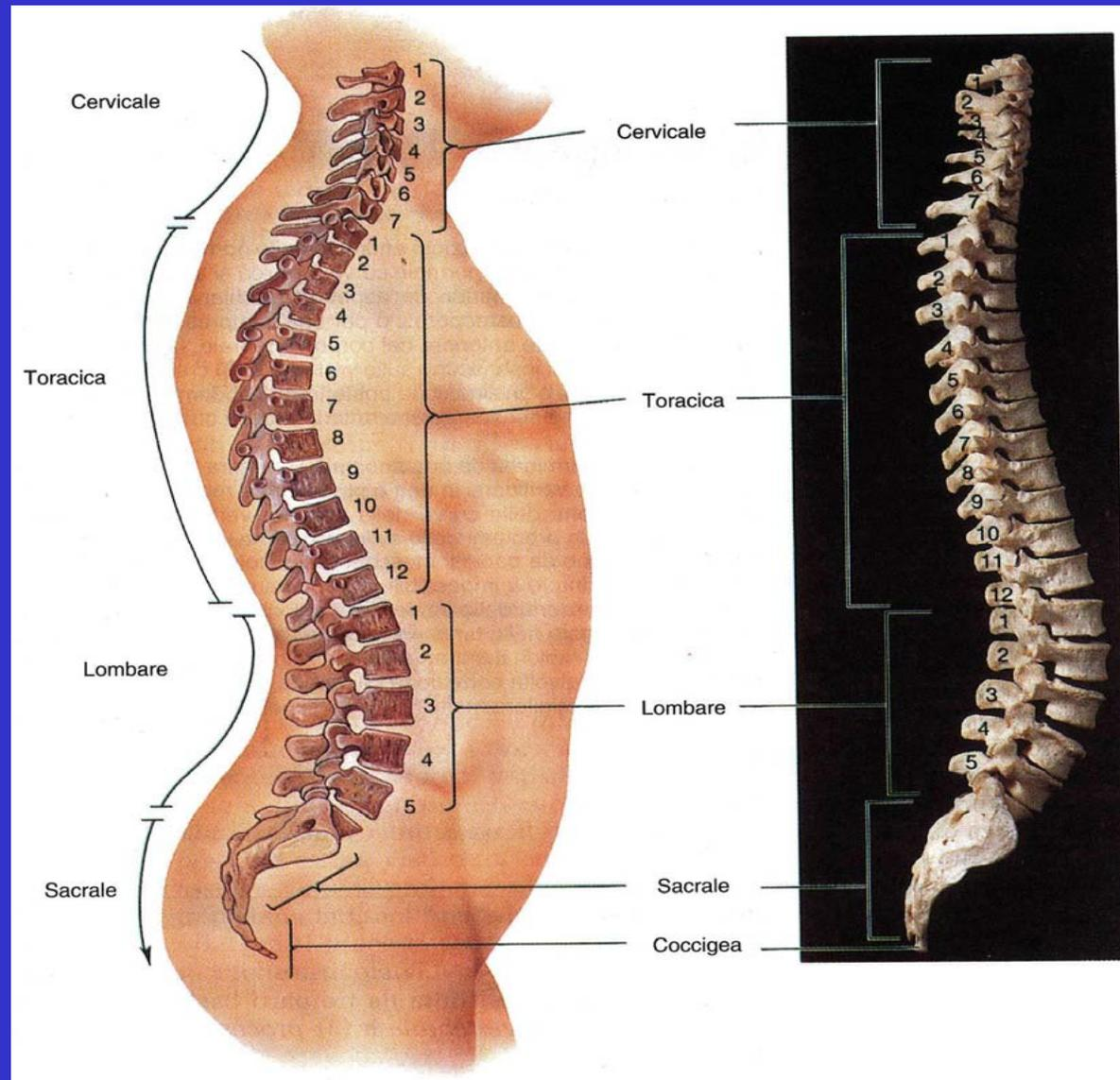

Le modificazioni delle curve della colonna



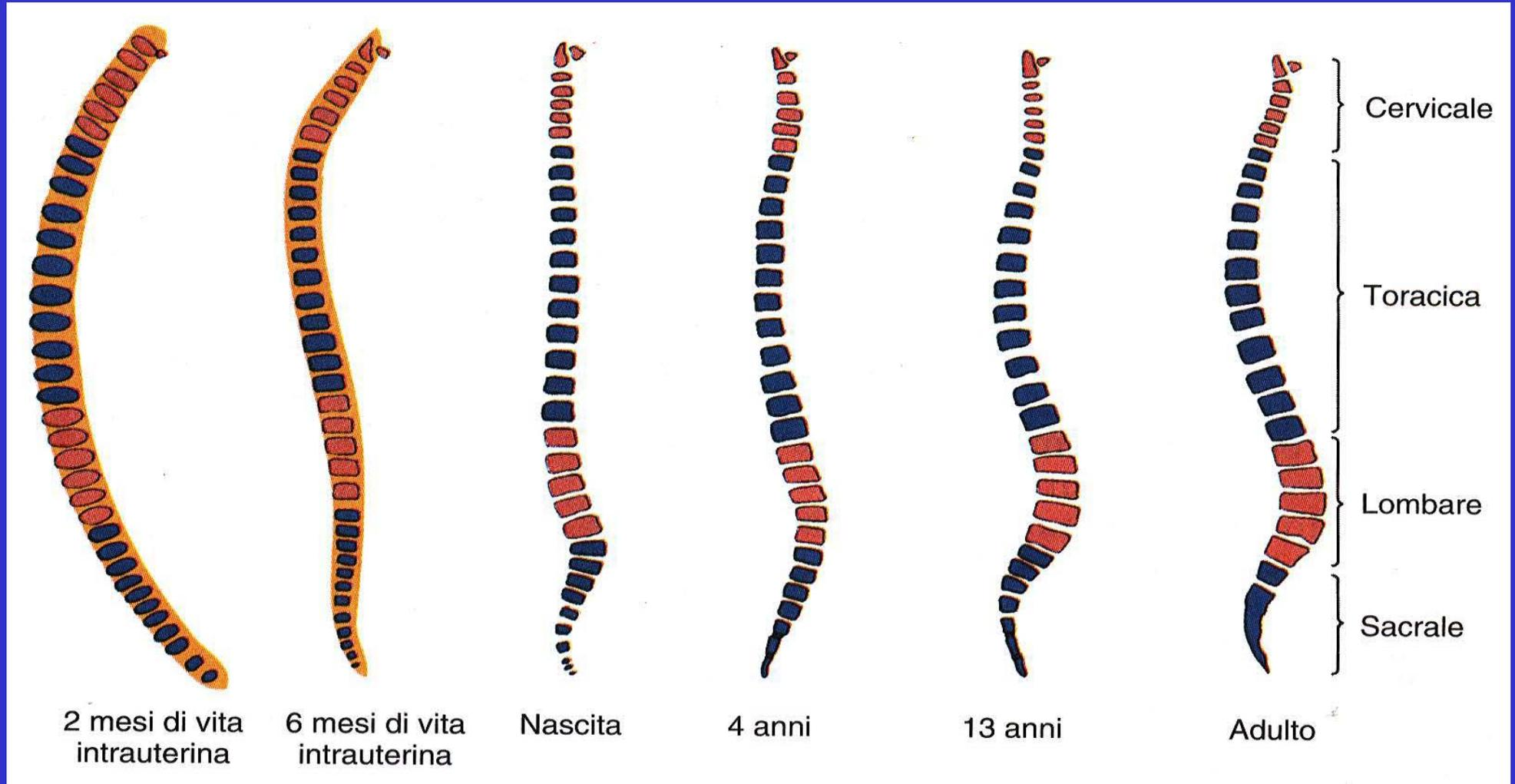

LA VERTEBRA TIPO



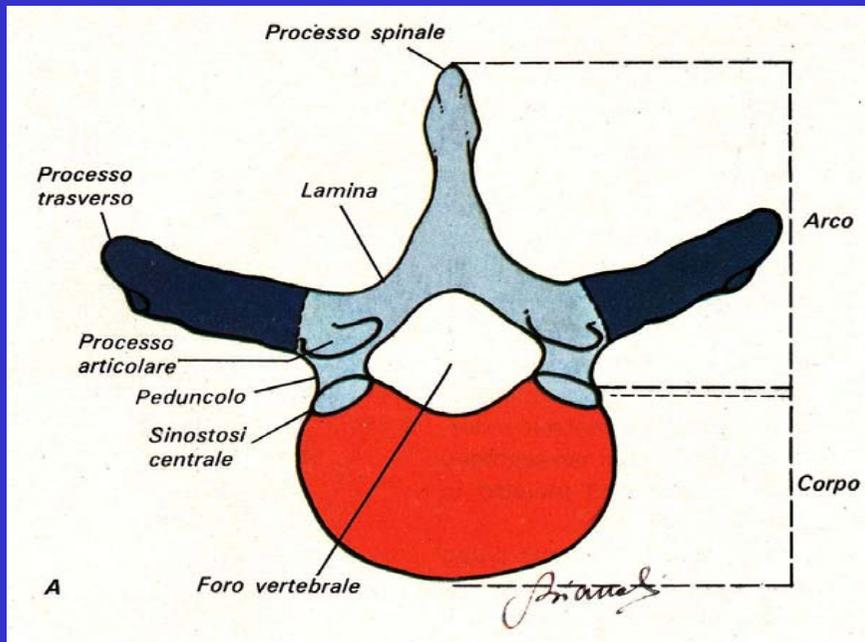

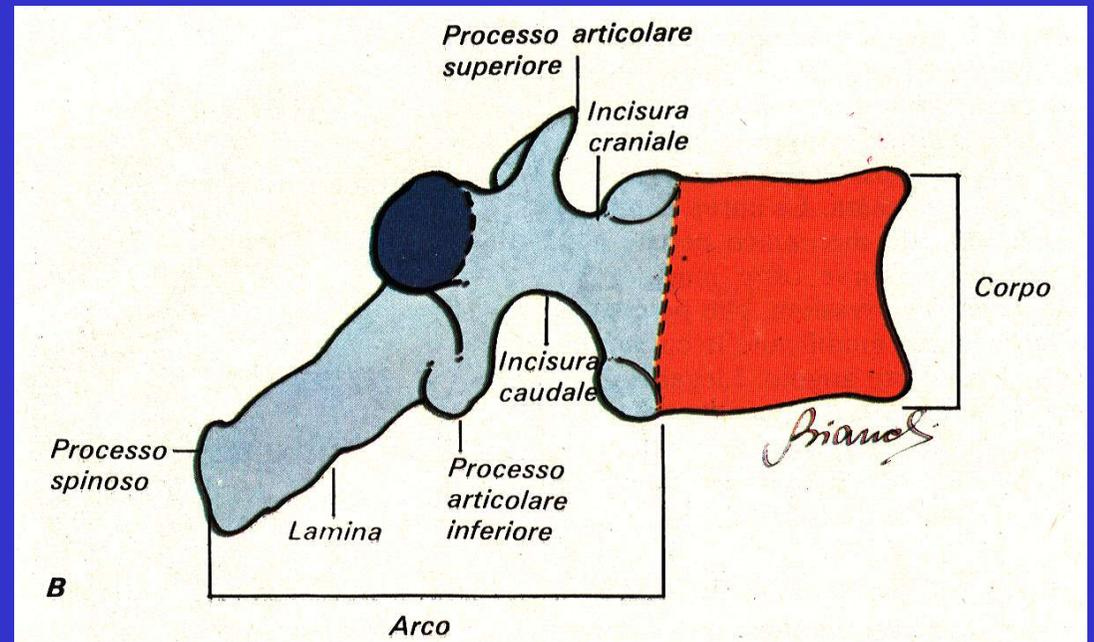

Disposizione delle giunzioni intervertebrali



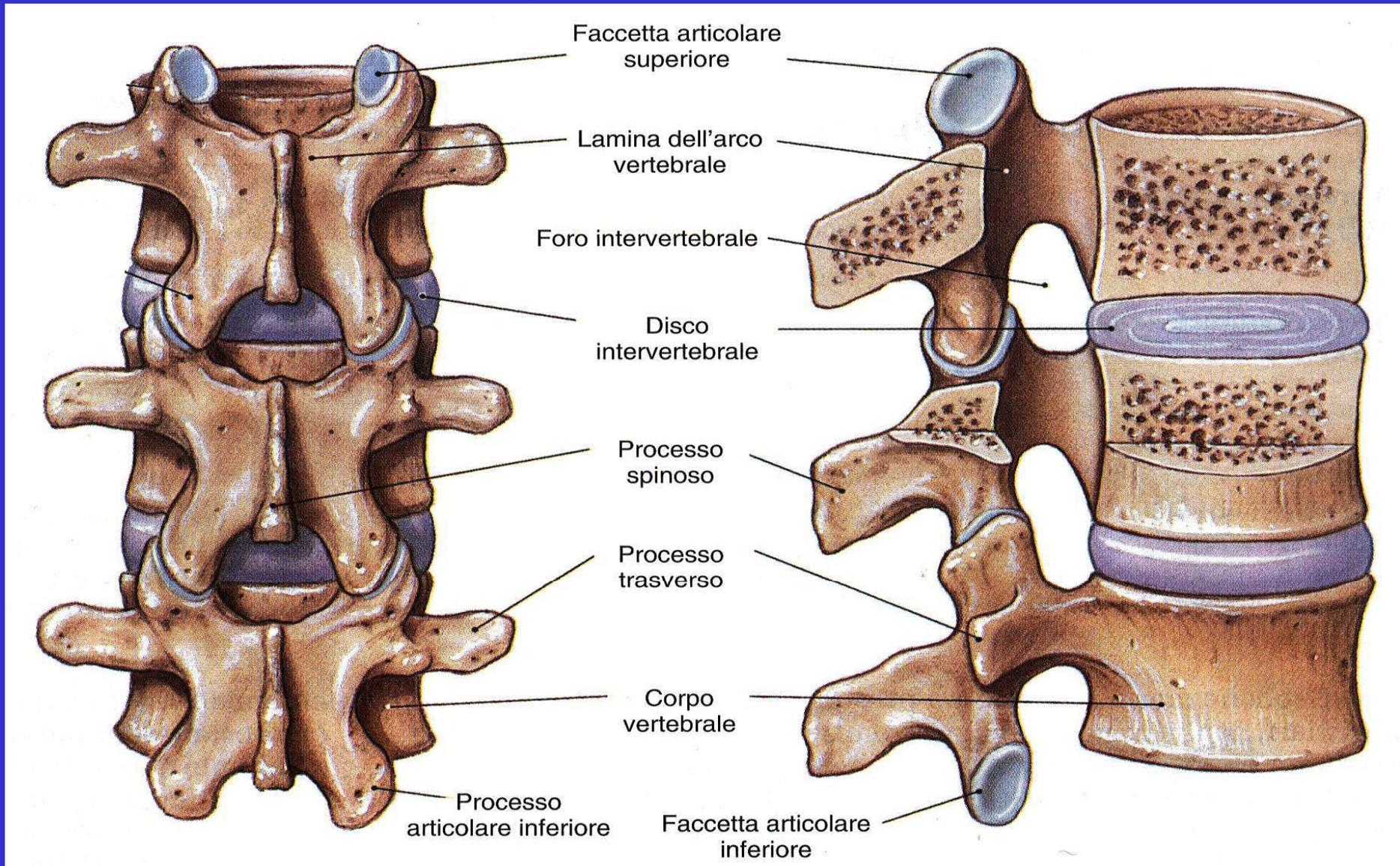

IL TRATTO CERVICALE



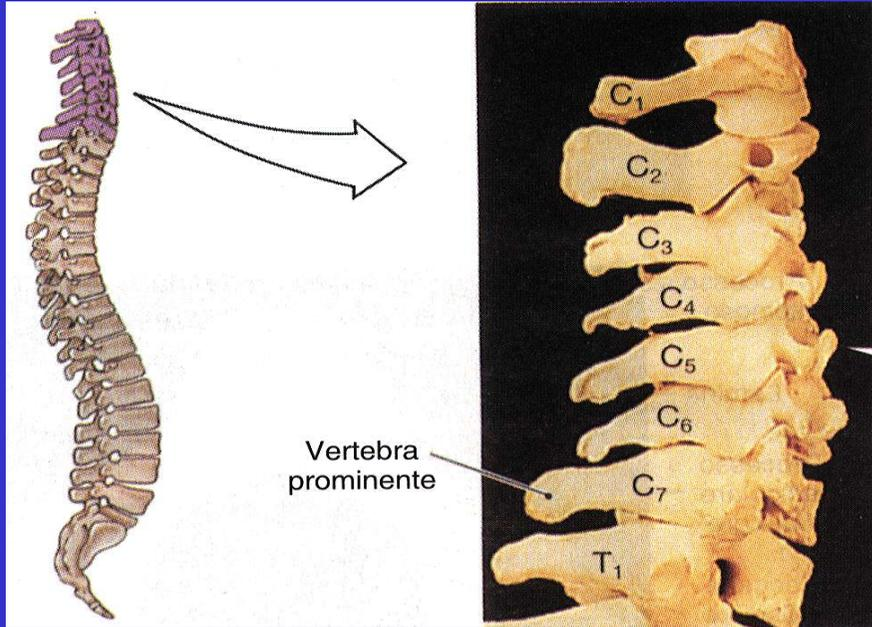

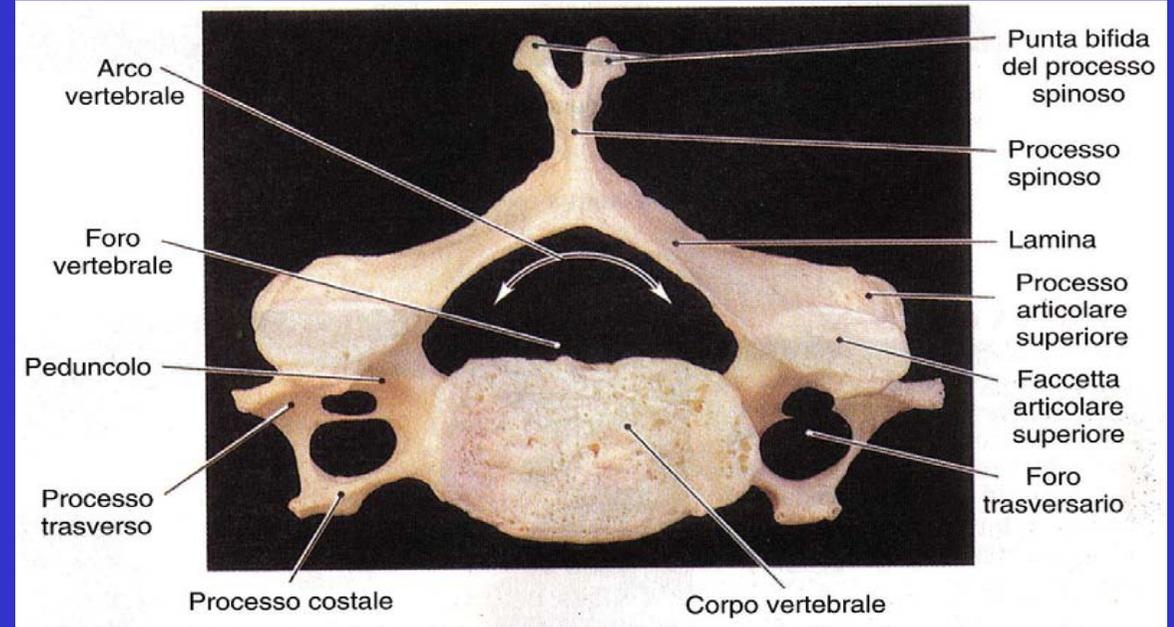

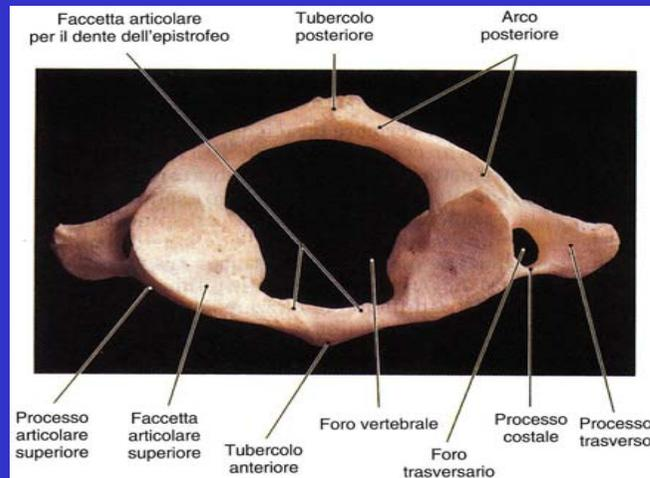

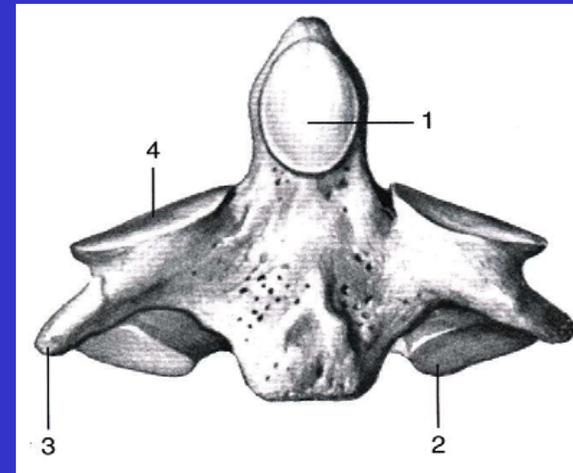

IL TRATTO TORACICO



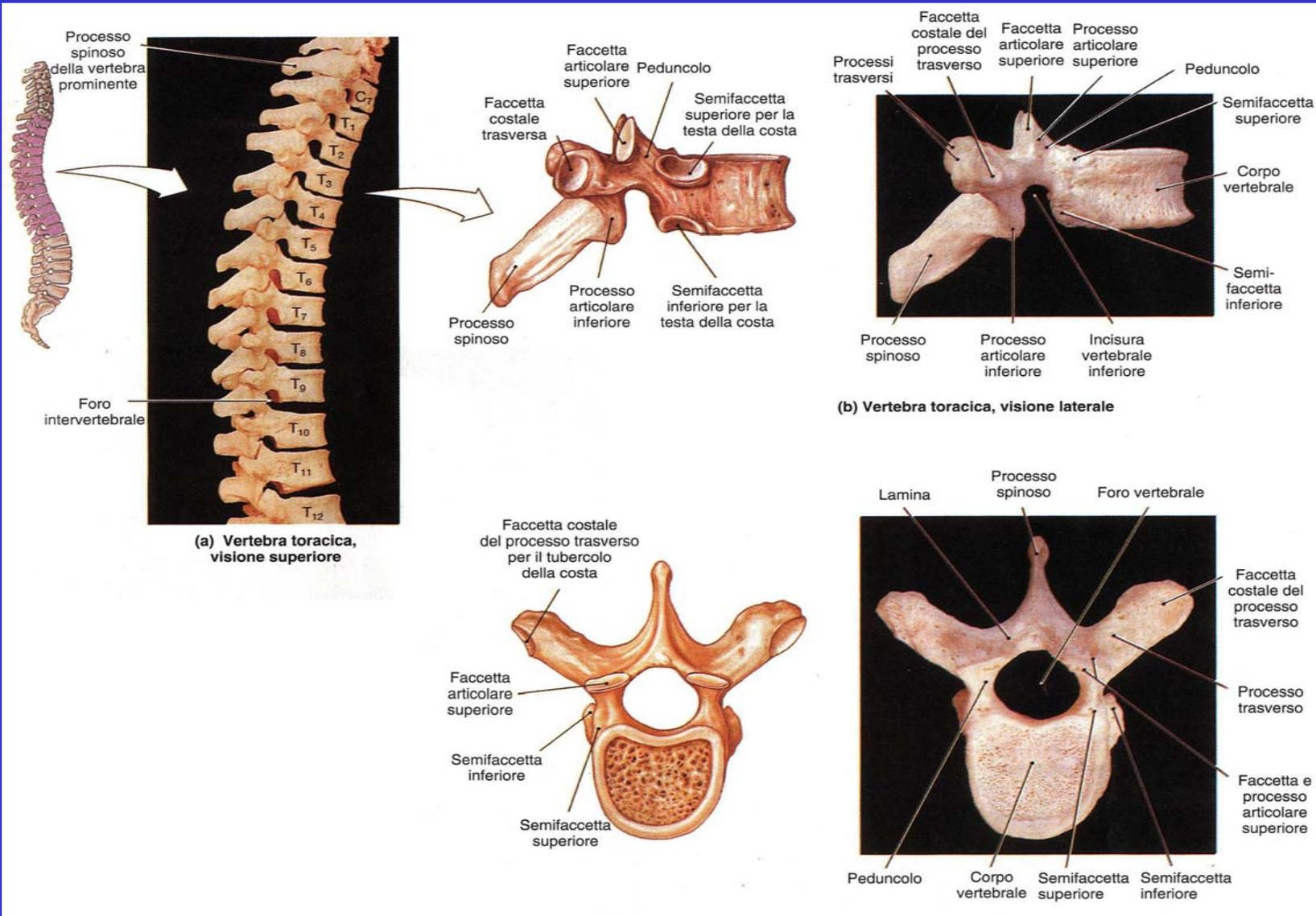

IL TRATTO LOMBARE



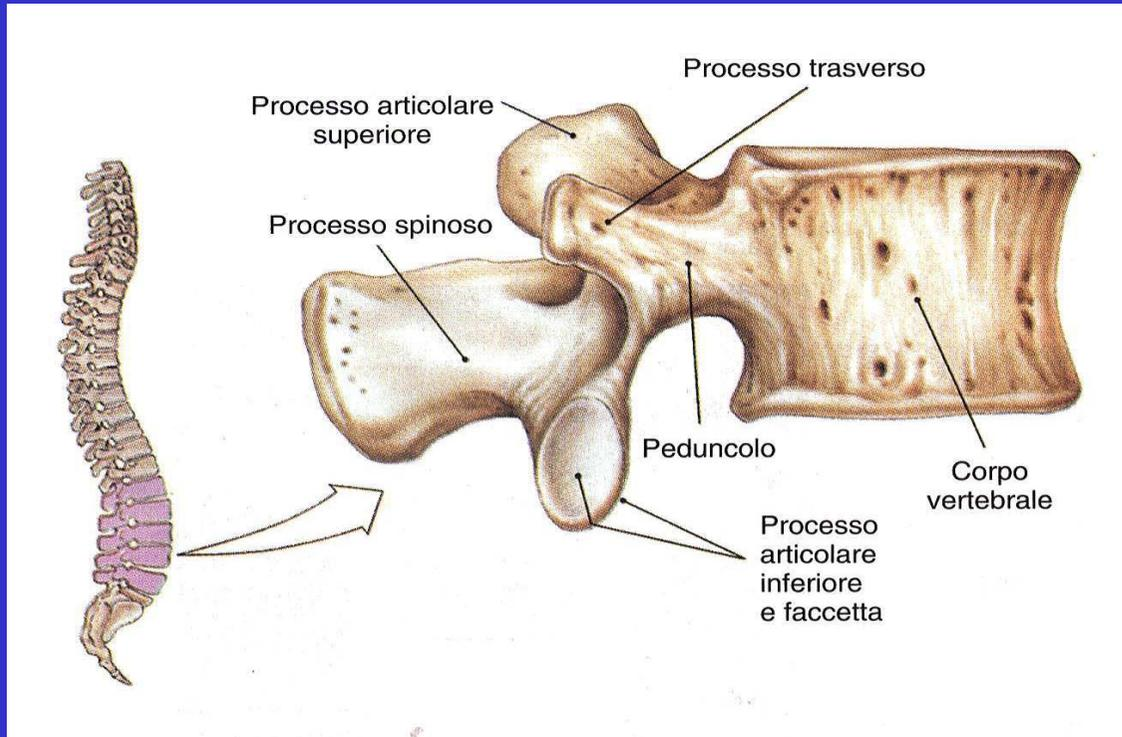

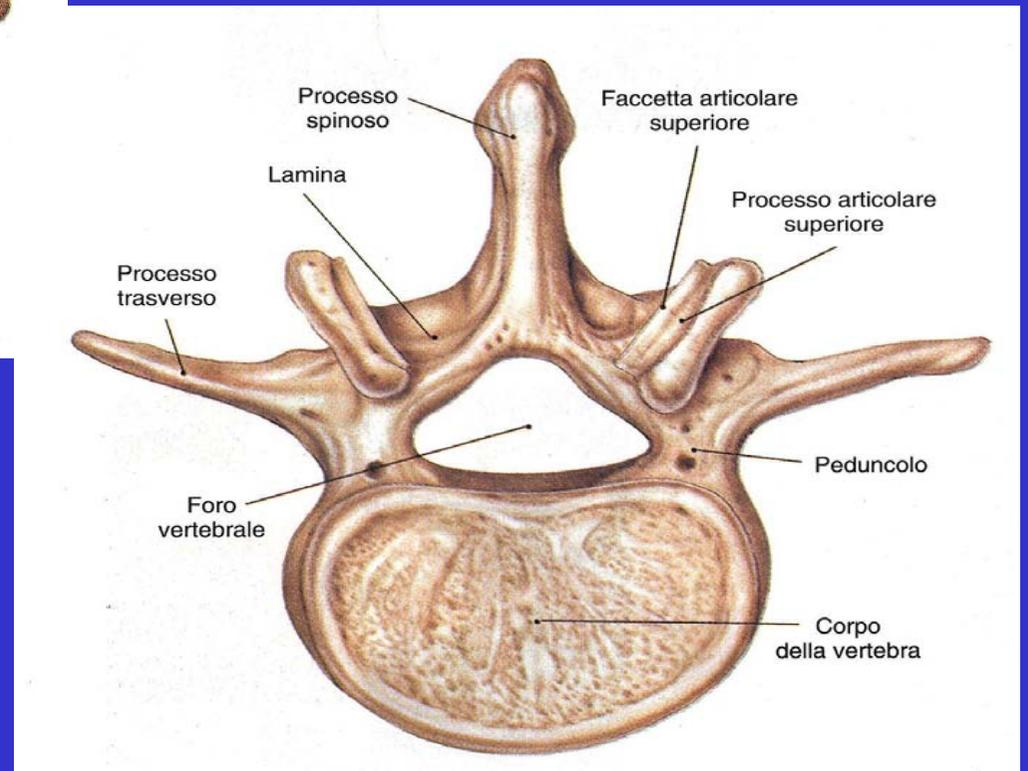

IL COMPLESSO SACRO-COCCIGEO



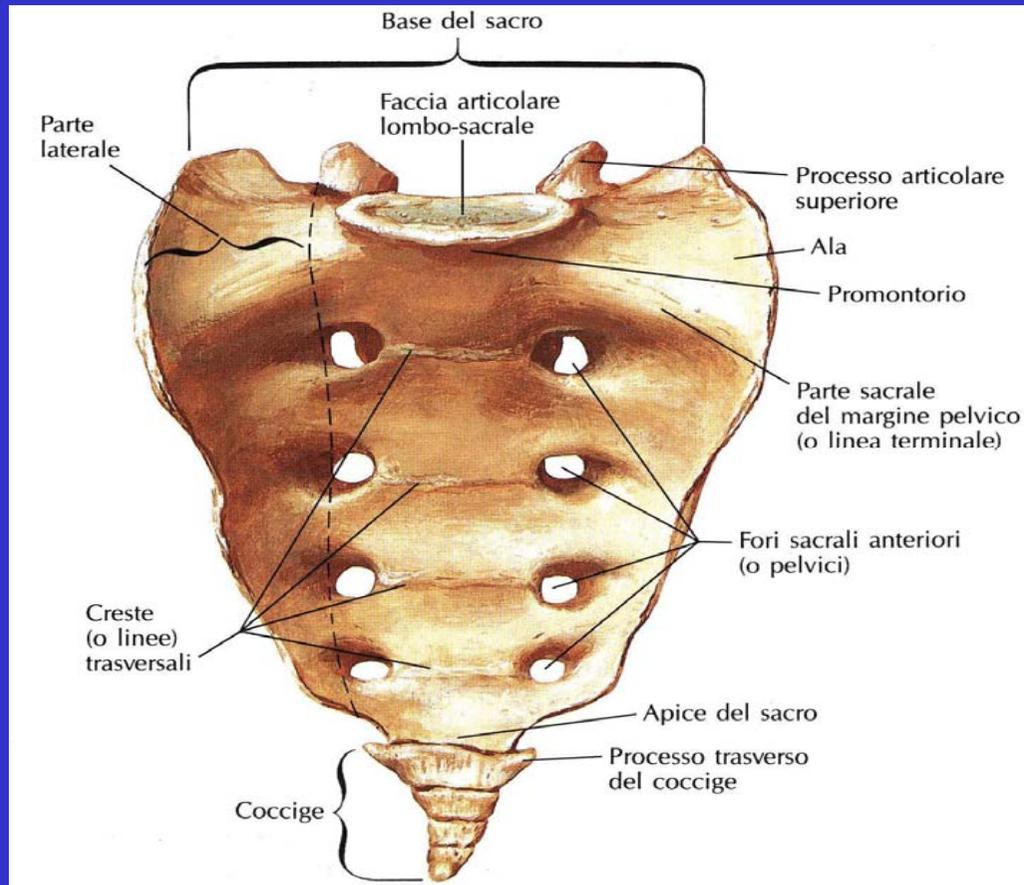

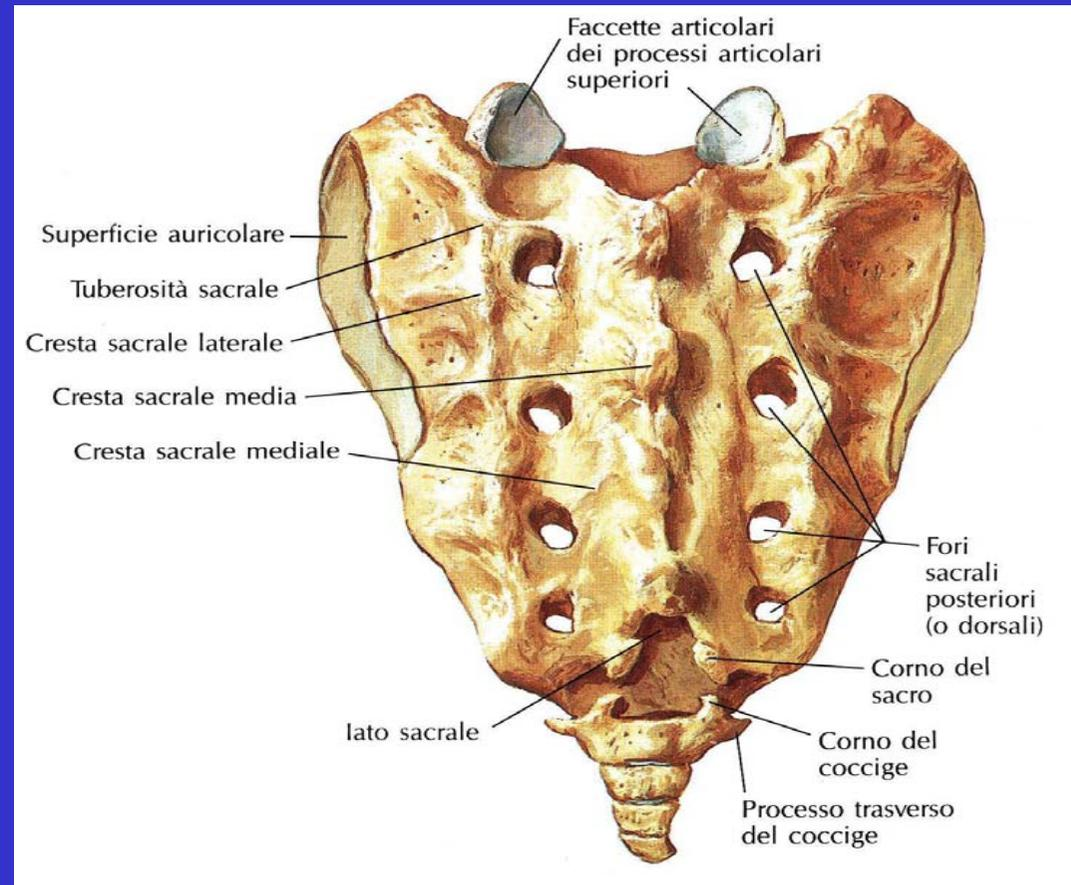

LA GABBIA TORACICA



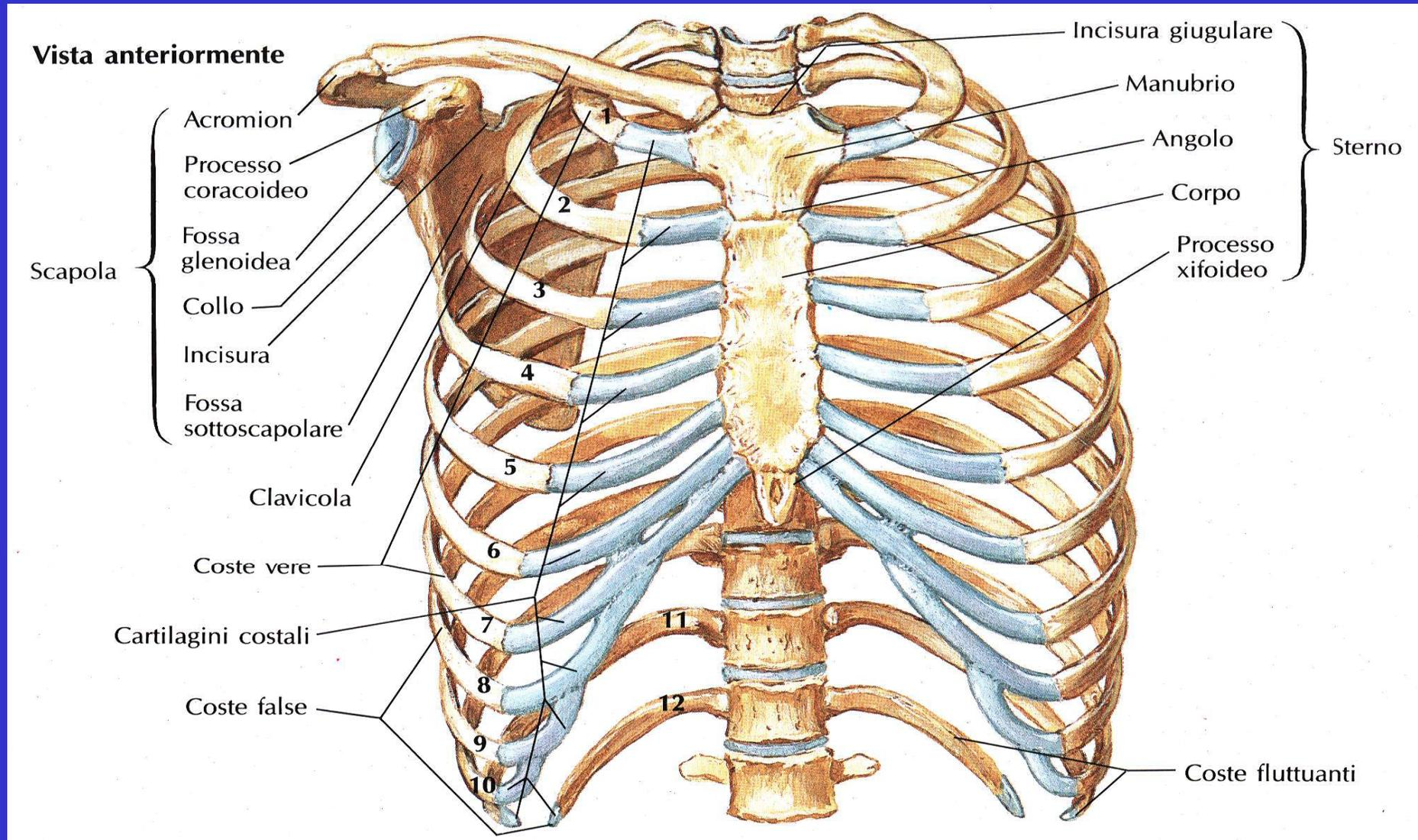

LE COSTE E LO STERNO



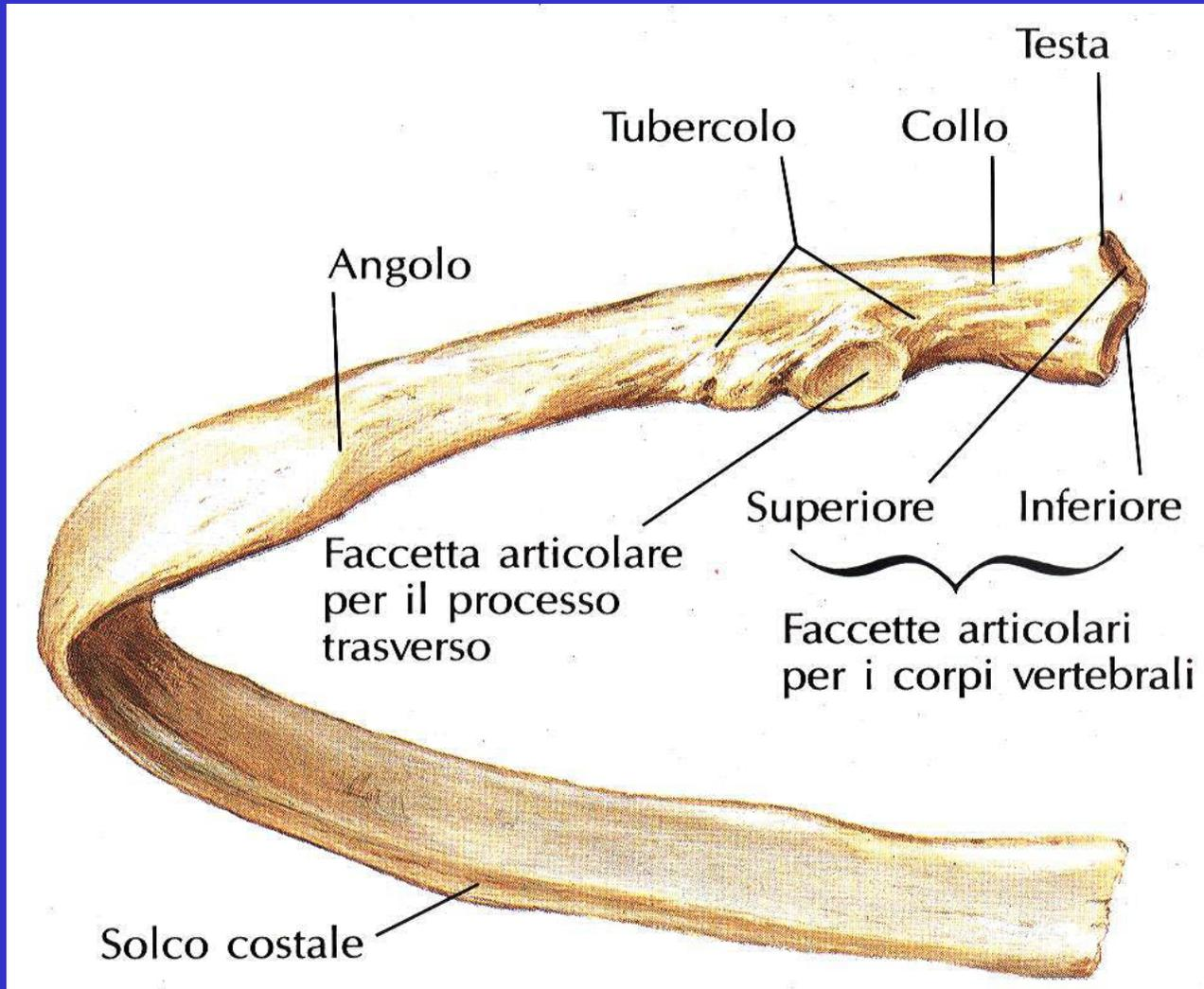

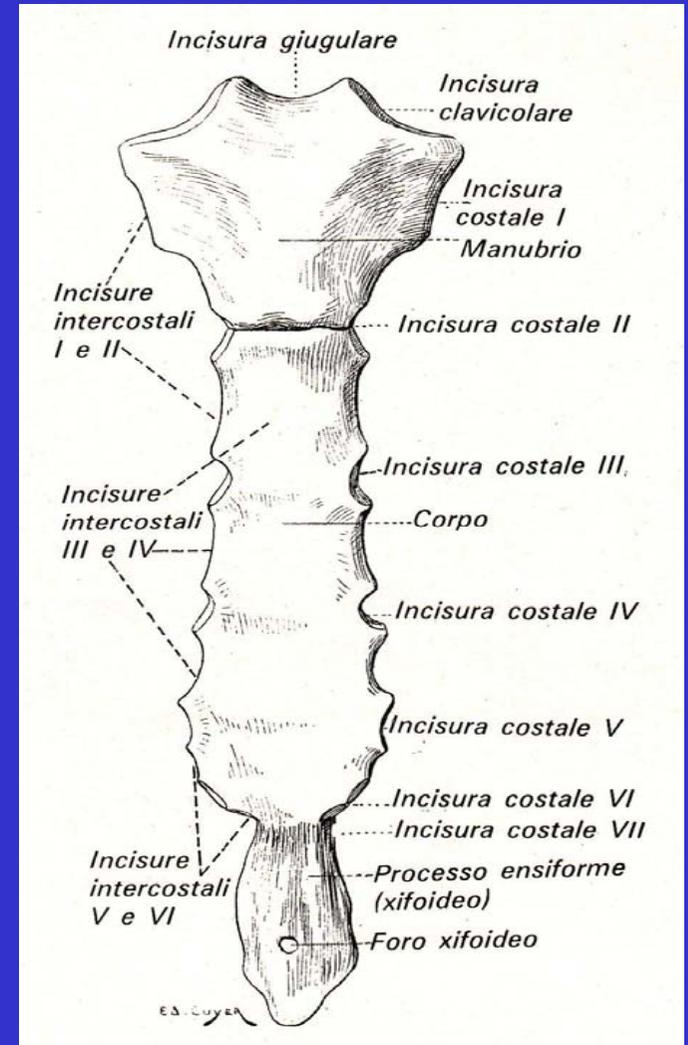

LA PELVI (o bacino)



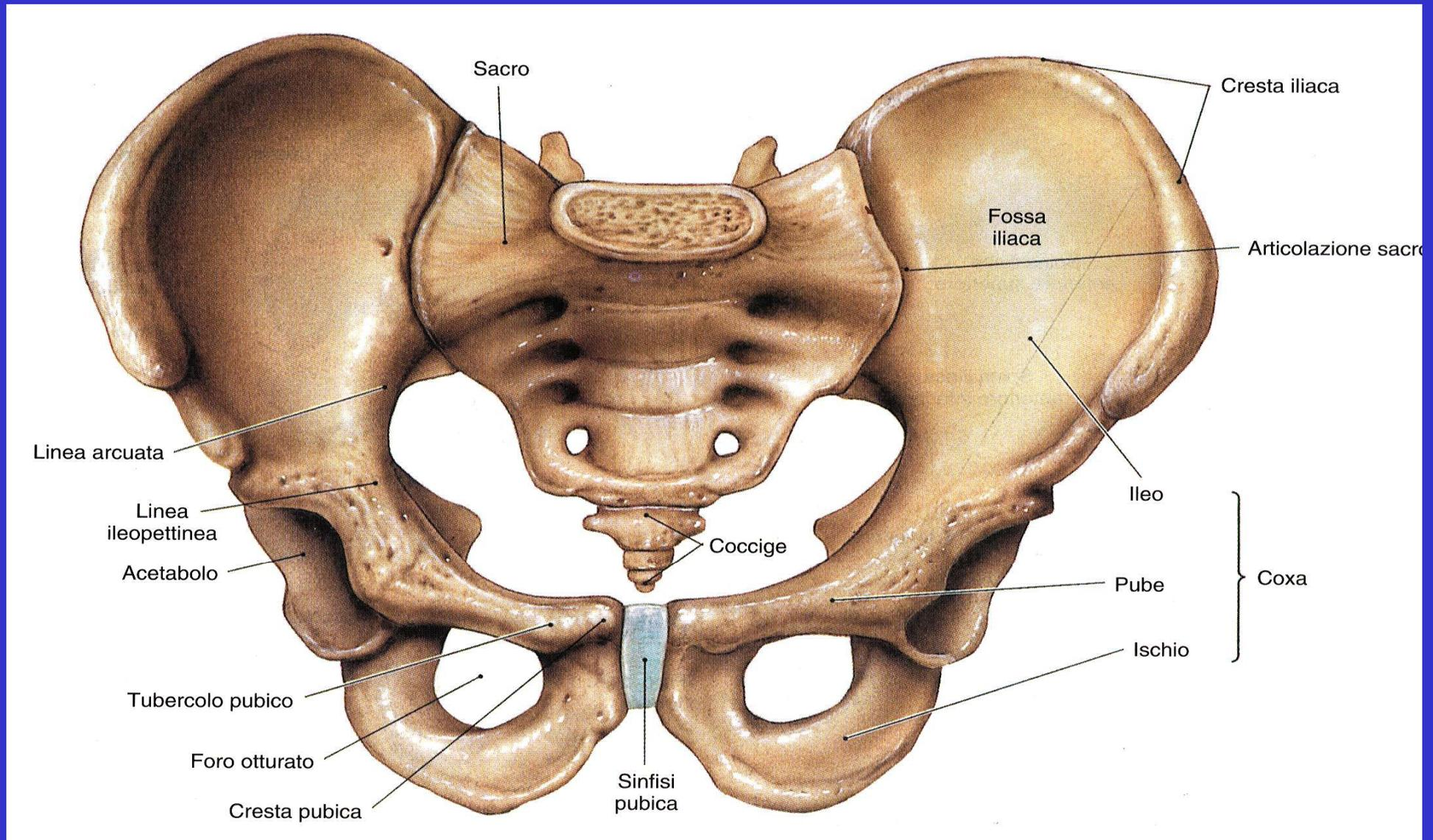

LA PELVI (o bacino)



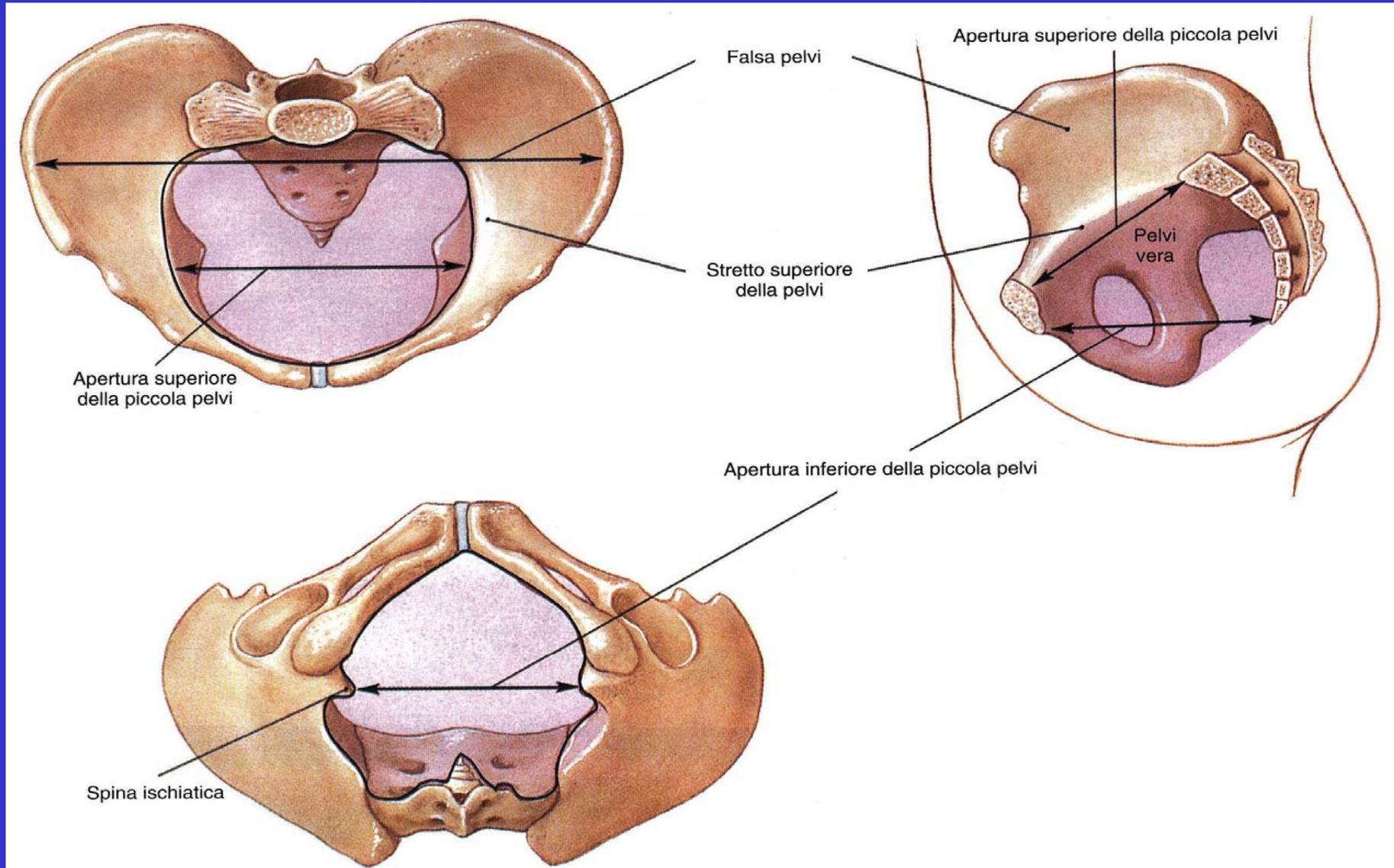

LA PELVI (o bacino)



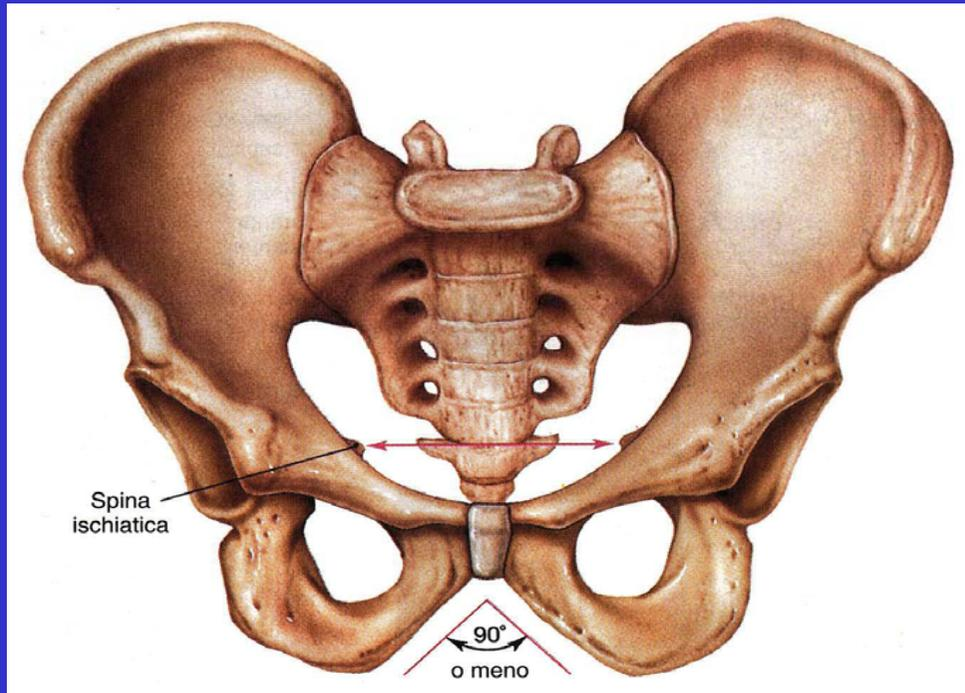

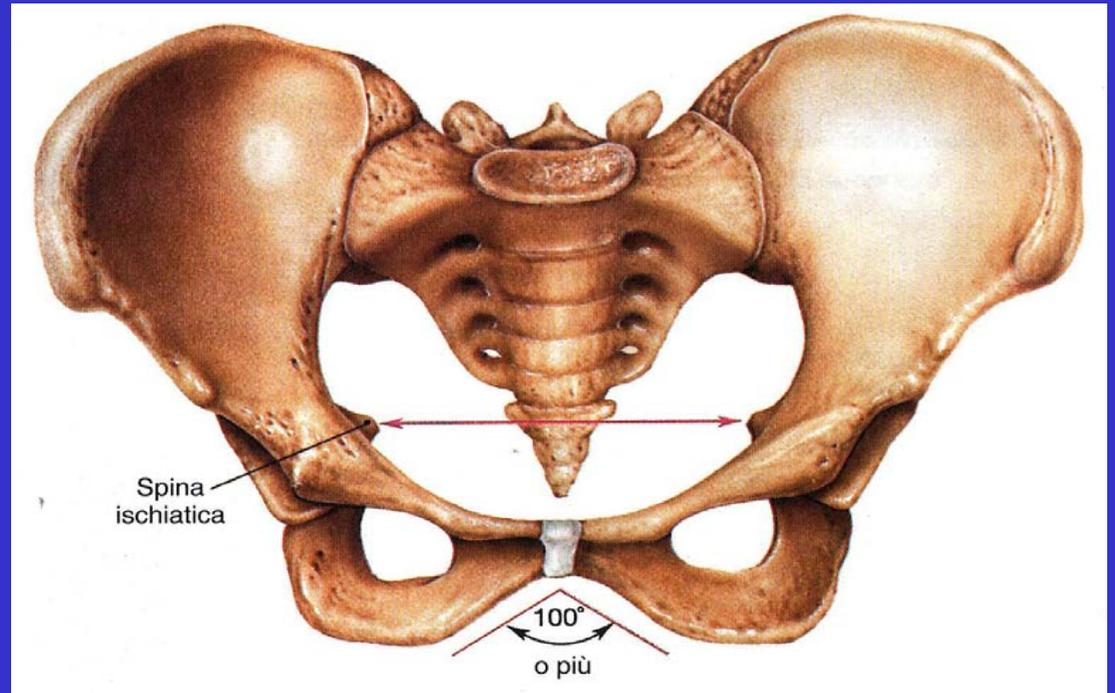

CRANIO

- Neurocranio (8)

frontale (1), parietale (2), temporale (2),
occipitale (1), sfenoide (1), etmoide (1)

- Splancnocranio (14)

mascellare (2), mandibolare (1), zigomatiche (2),
palatino (2), nasale (2), lacrimale (2), vomere (1),
cornetti inferiori

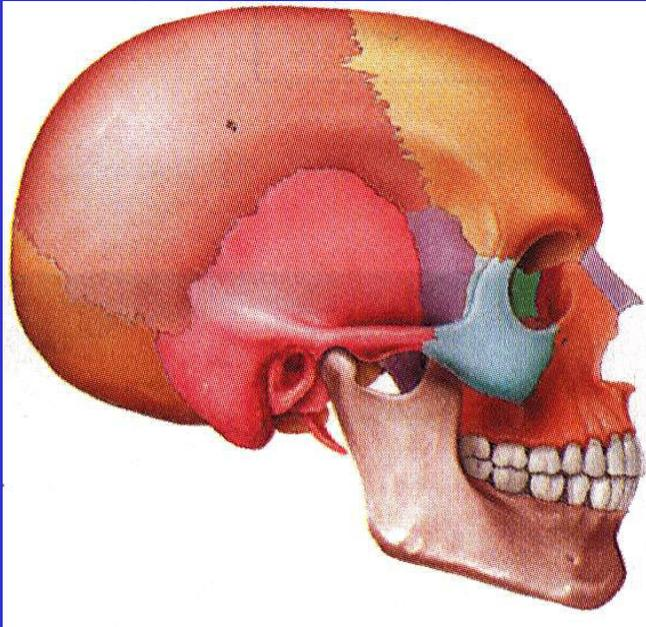

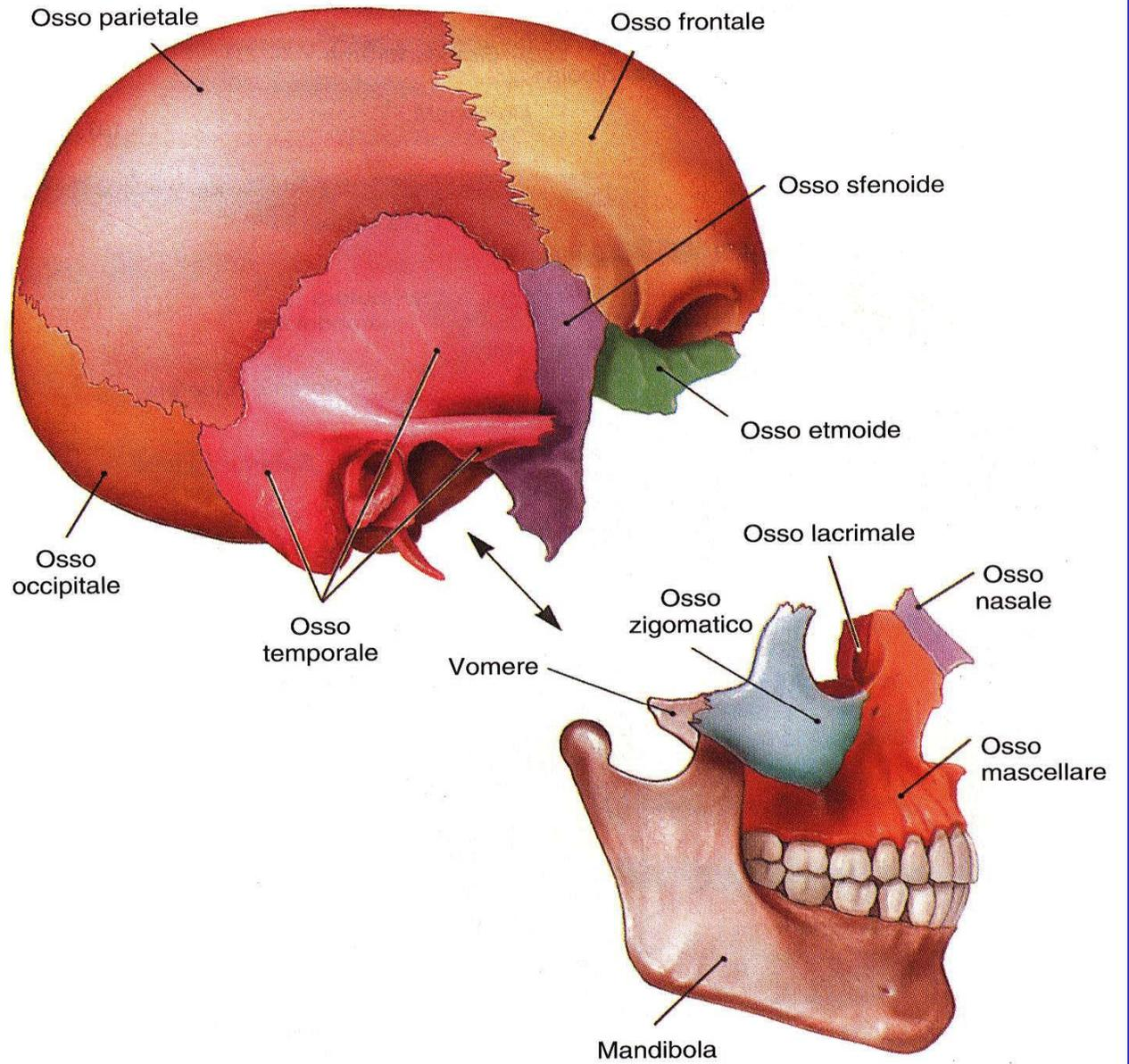

L'OSSO FRONTALE

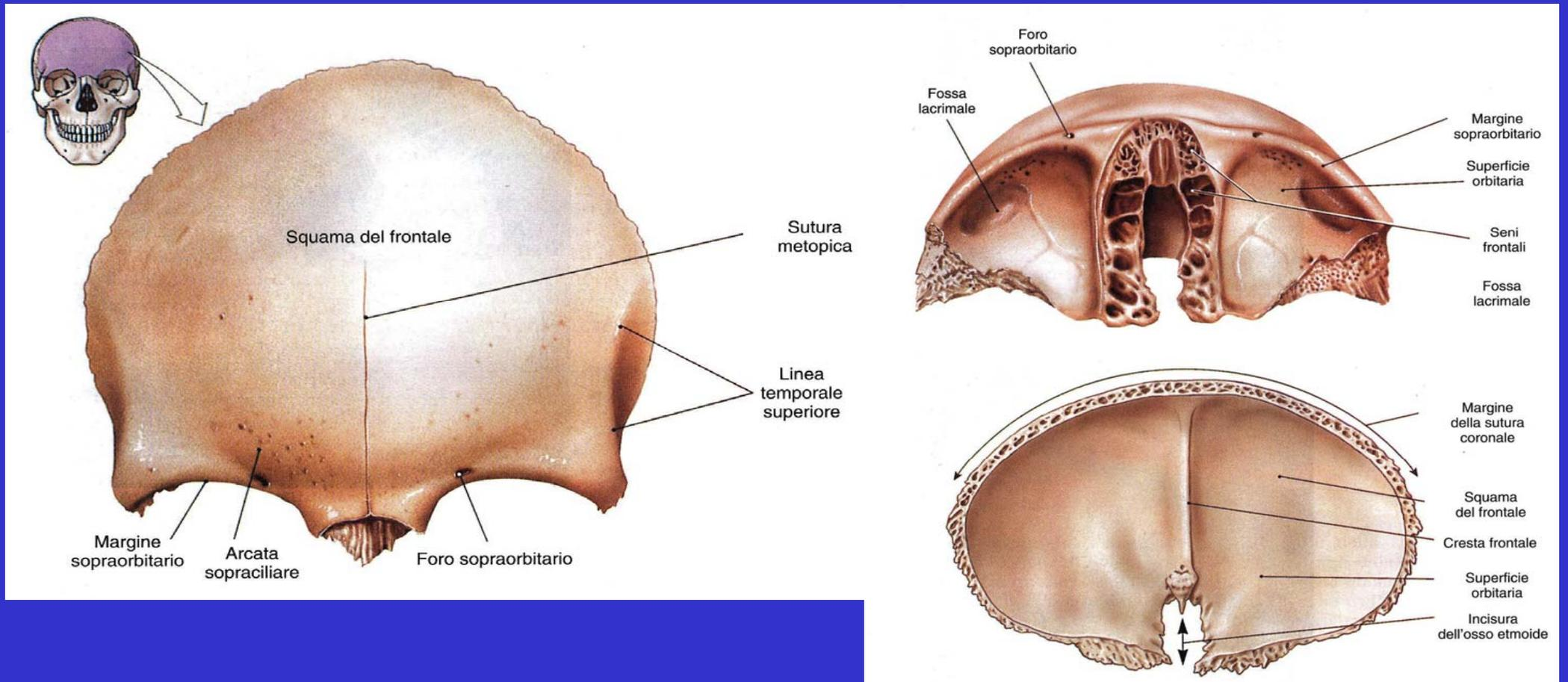

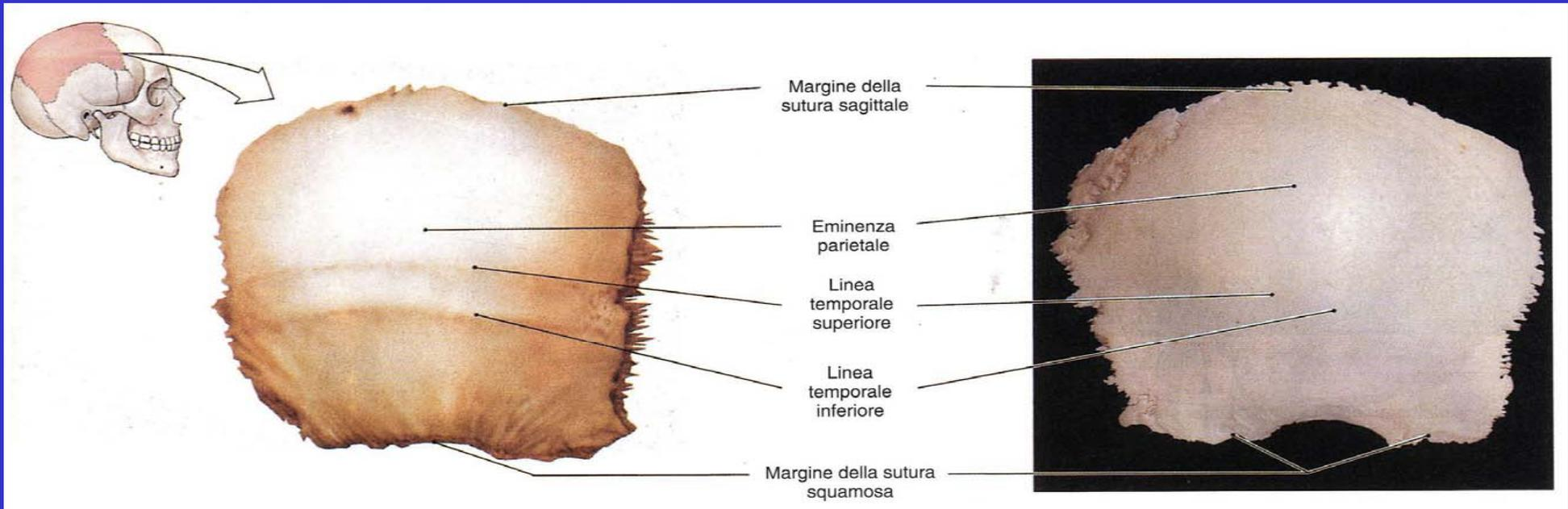

L'OSSO PARIETALE



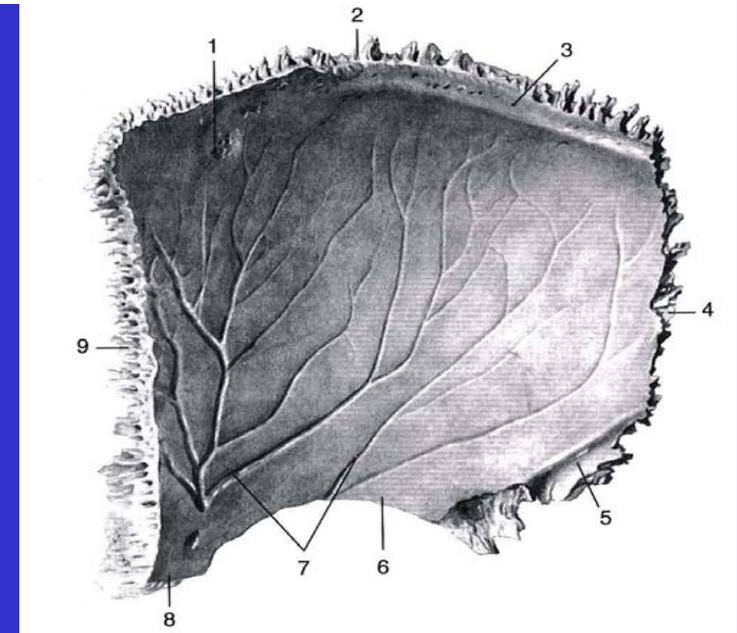

L'OSSO TEMPORALE



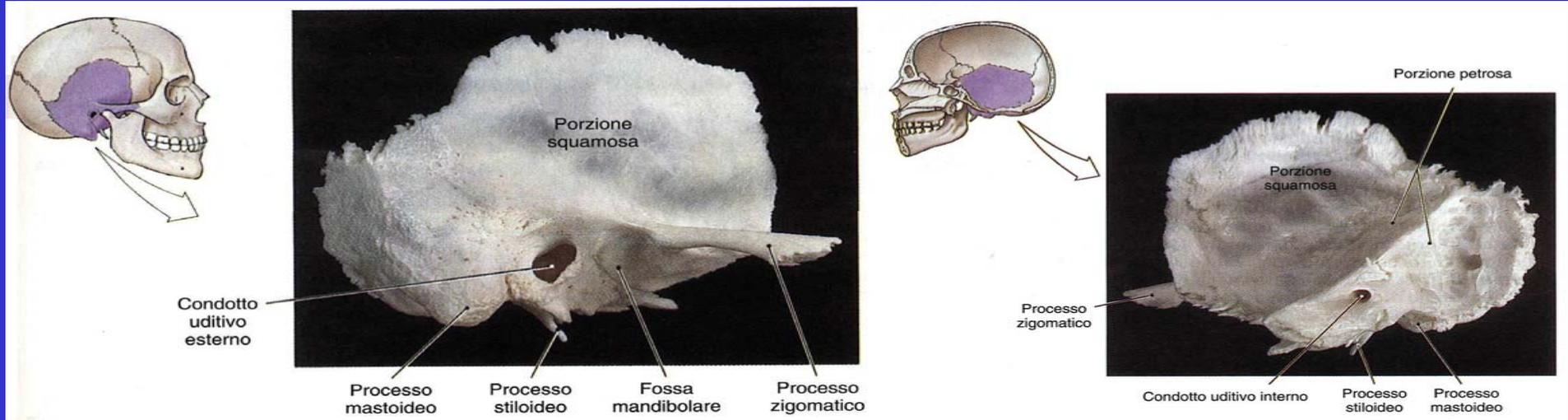

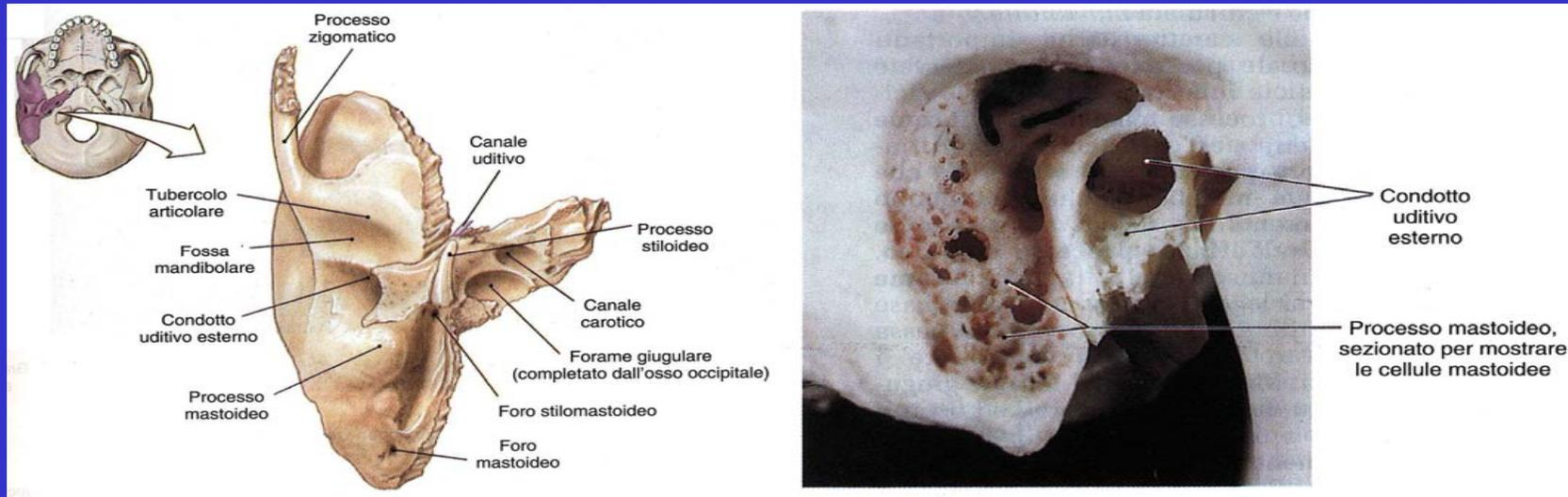

L'OSSO OCCIPITALE



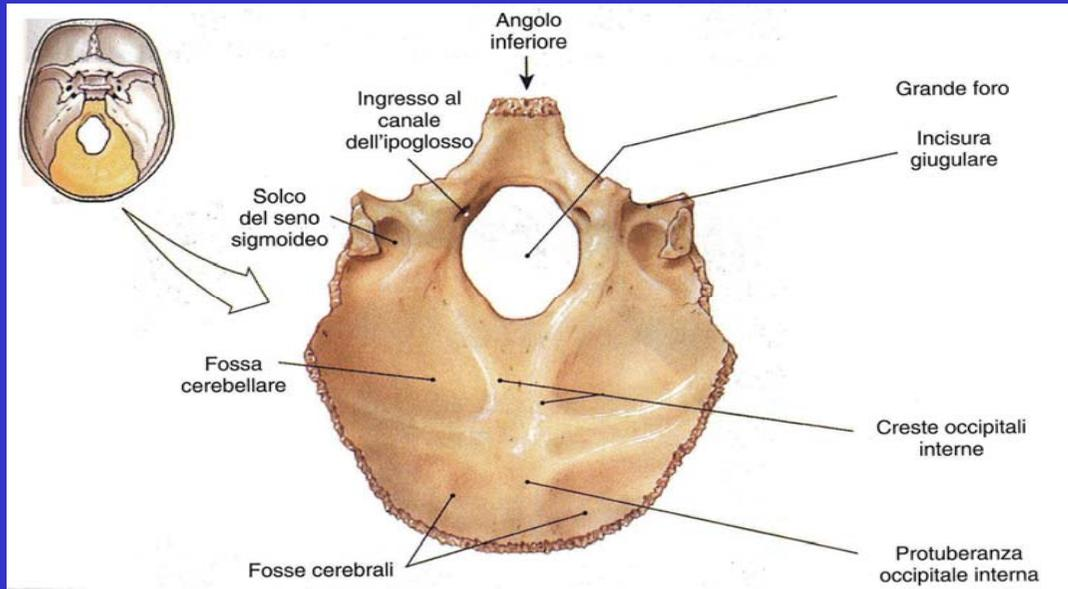

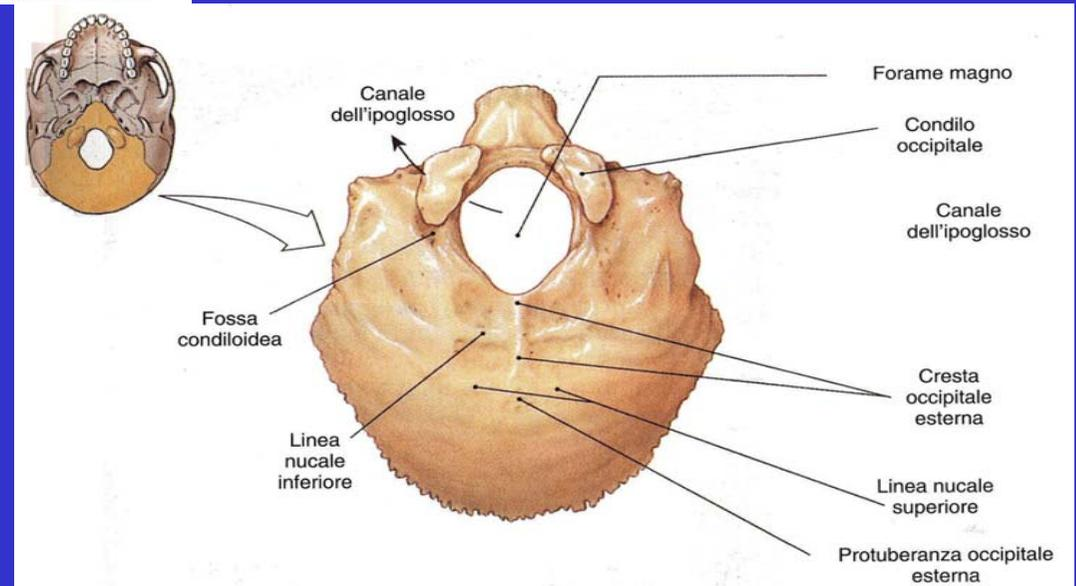

L'OSSO SFENOIDE



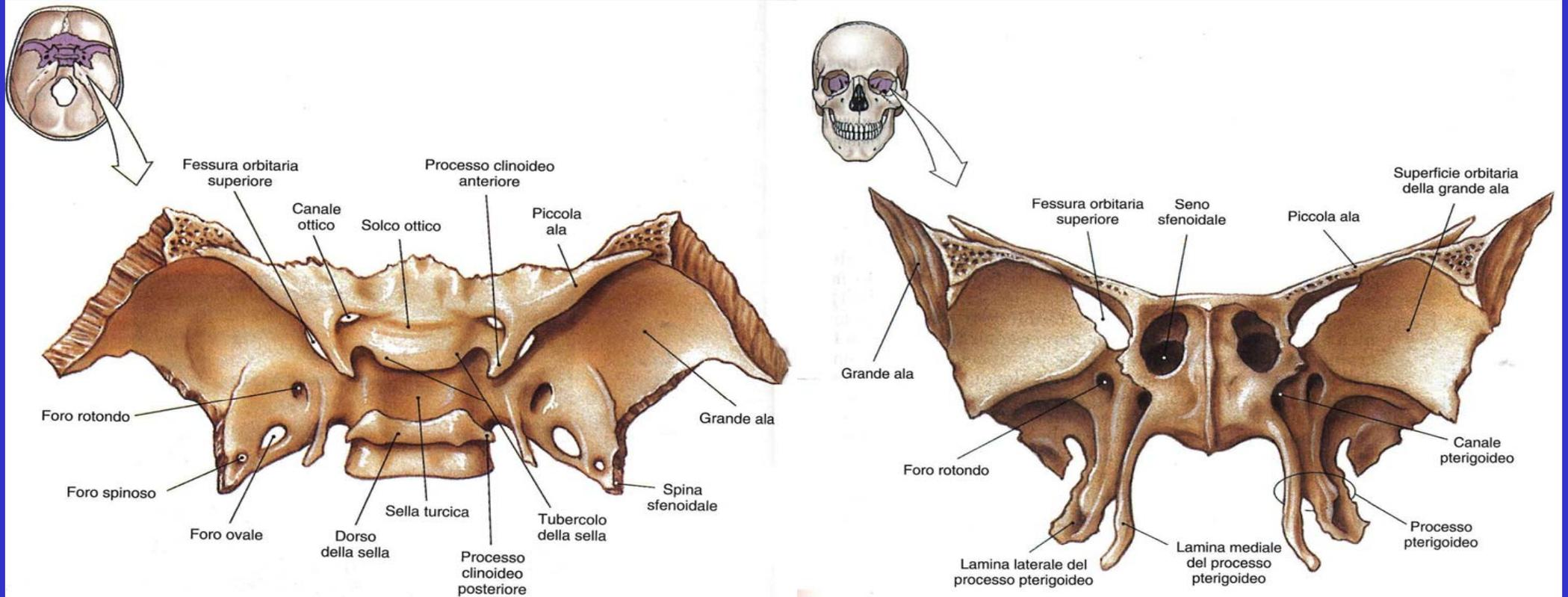

L'OSSO ETMOIOIDE



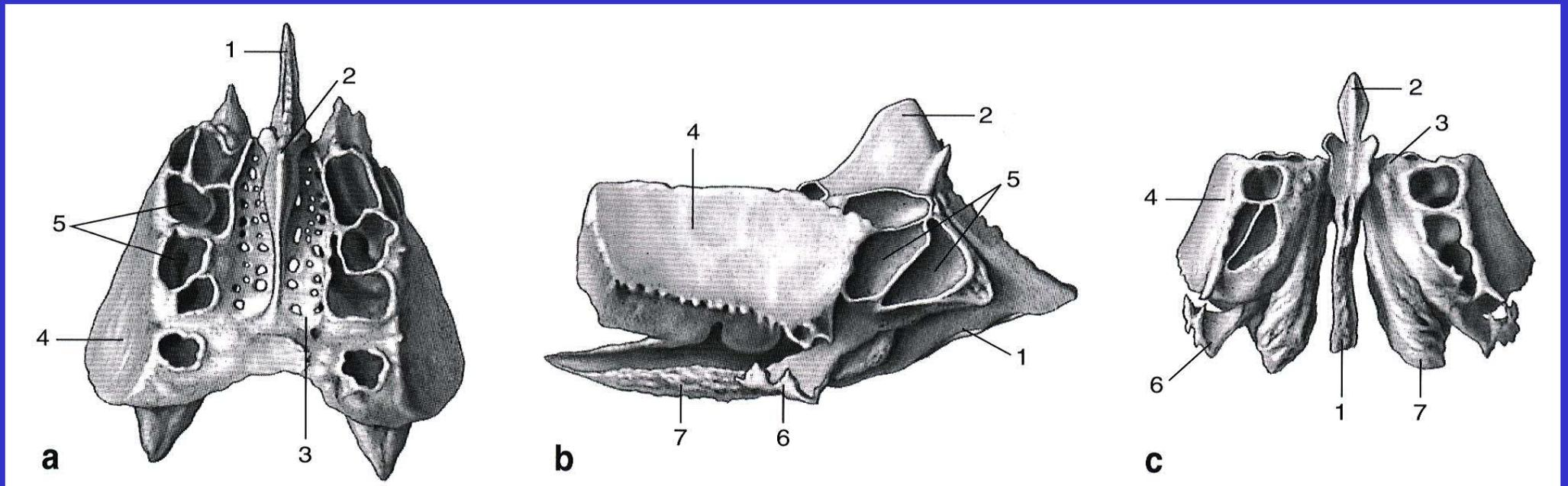

L'OSSO MASCELLARE



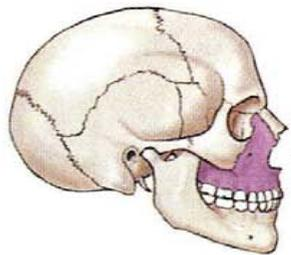

Foro
infraorbitario

Processo
zigomatico

Processo
alveolare



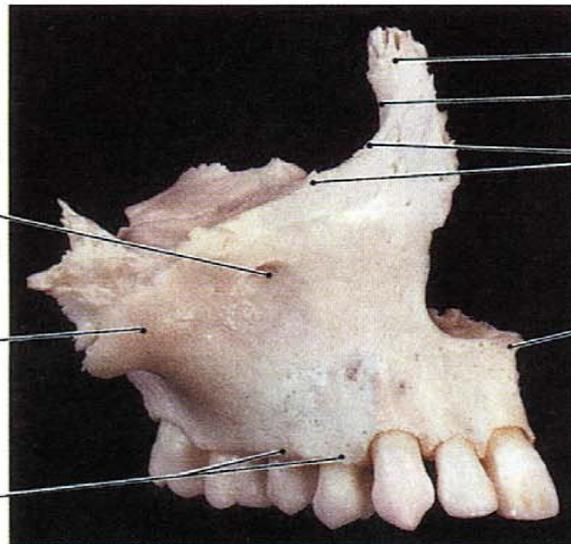

Processo frontale

Solco lacrimale

Orlo orbitale

Seno mascellare

Midollo nasale
anteriore

Canali incisivi

Processo palatino

Processo alveolare



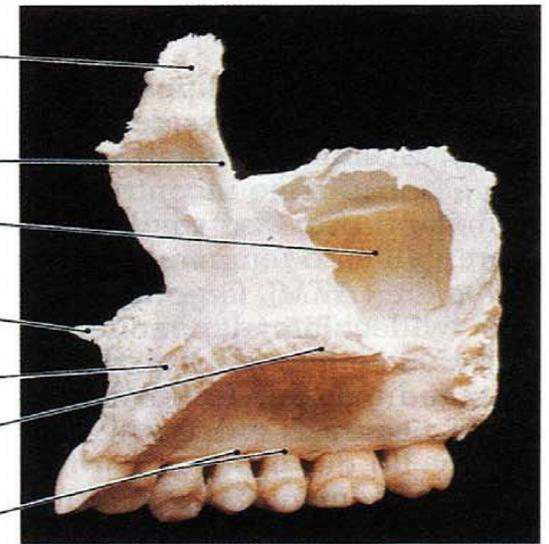

L'OSSO MANDIBOLARE



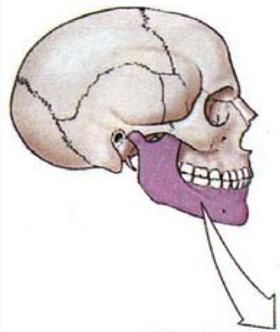

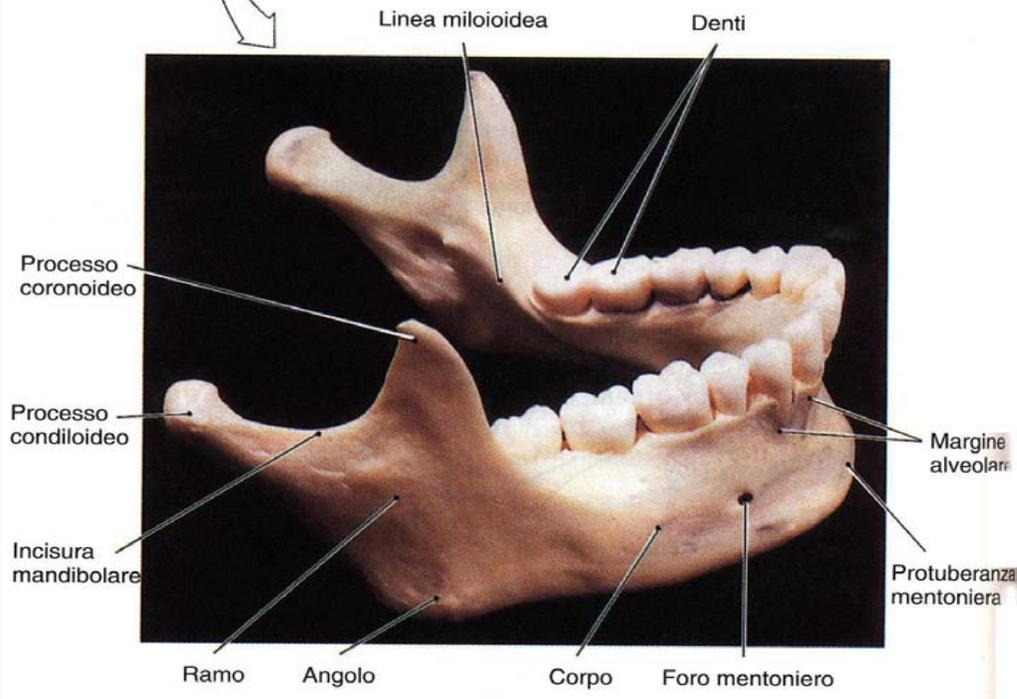

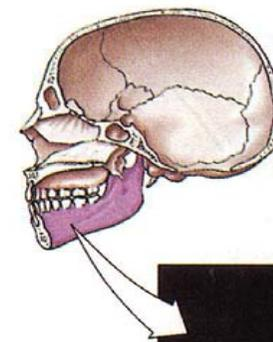

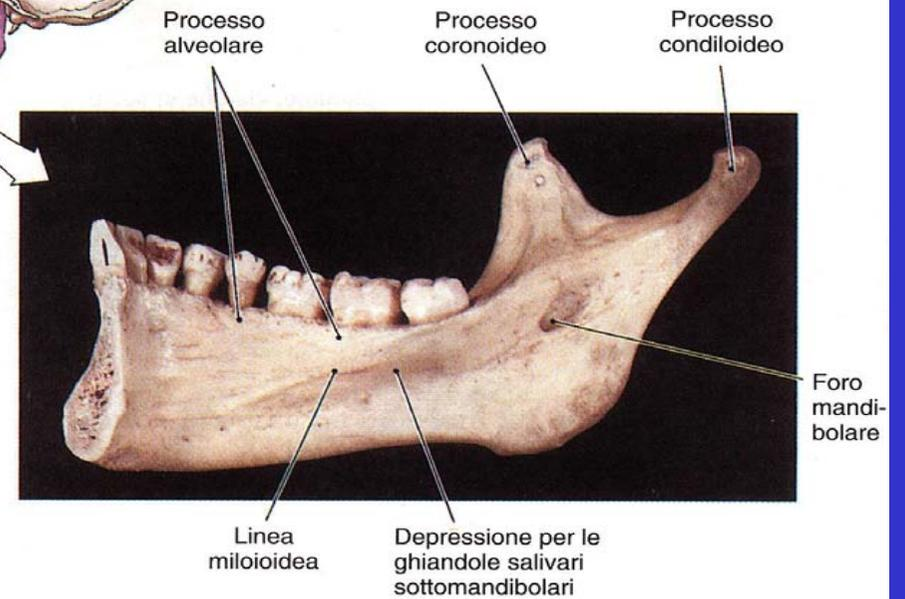

L'OSSO ZIGOMATICO



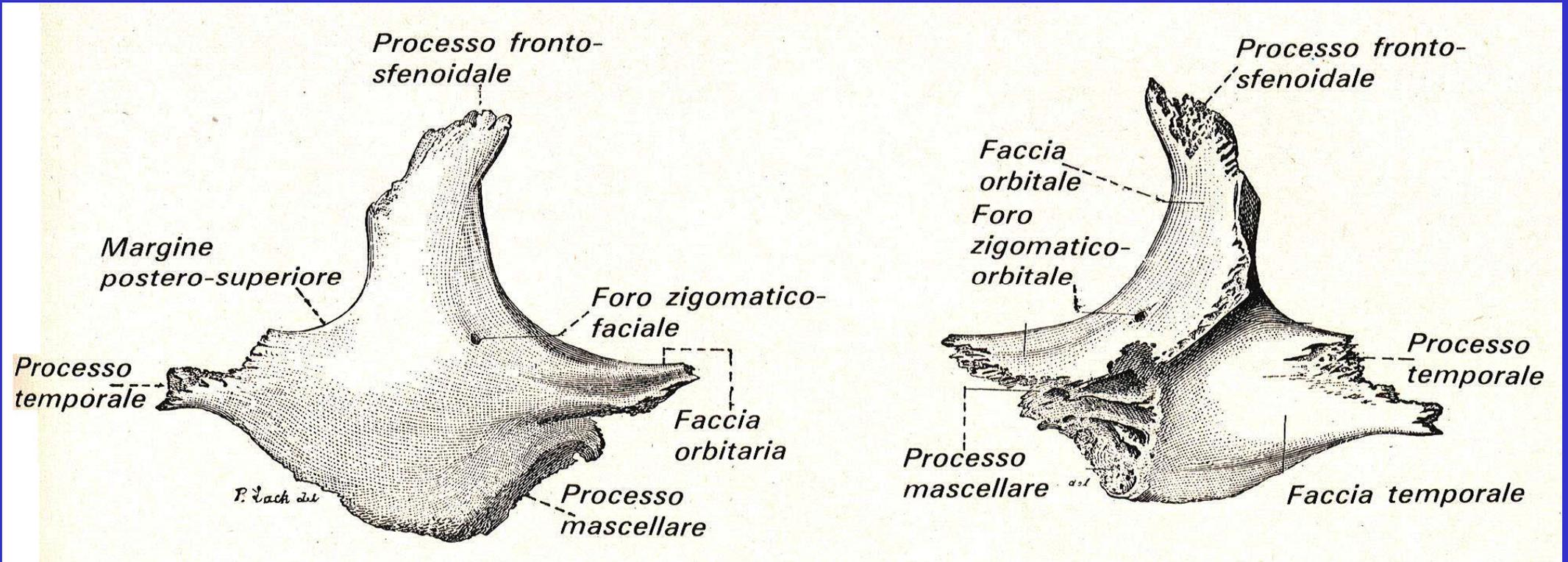

L'OSSO PALATINO



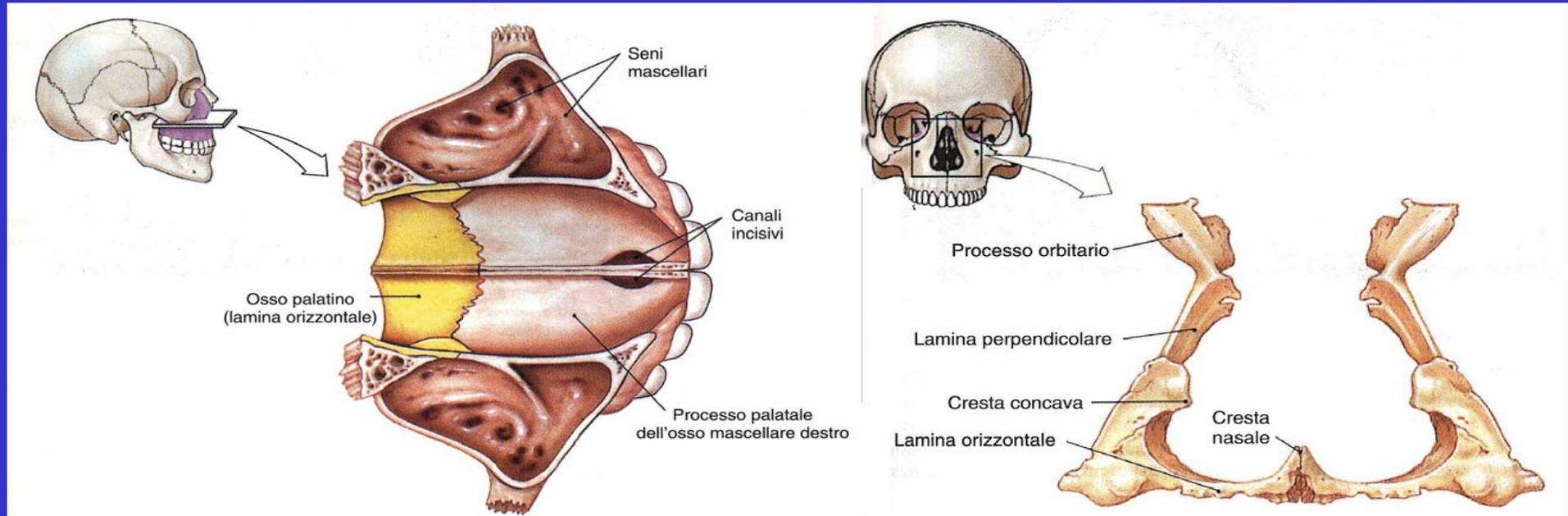

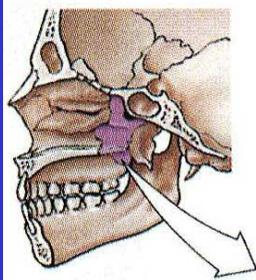

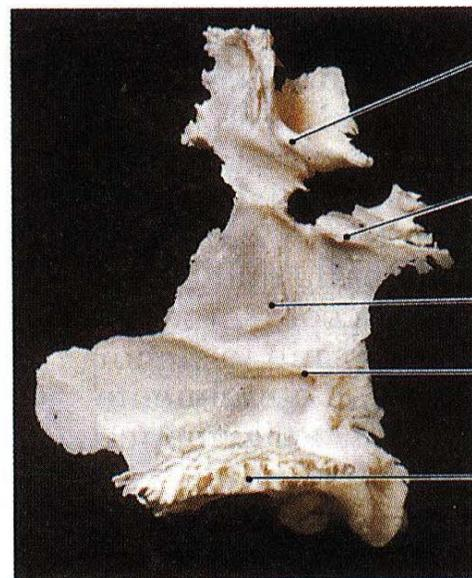

Processo orbitario
Cresta etmoidale
Lamina perpendicolare
Cresta concava
Lamina orizzontale



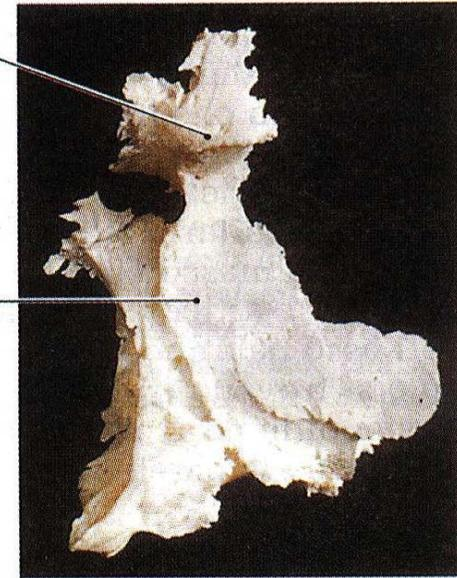

LE FOSSE CRANICHE



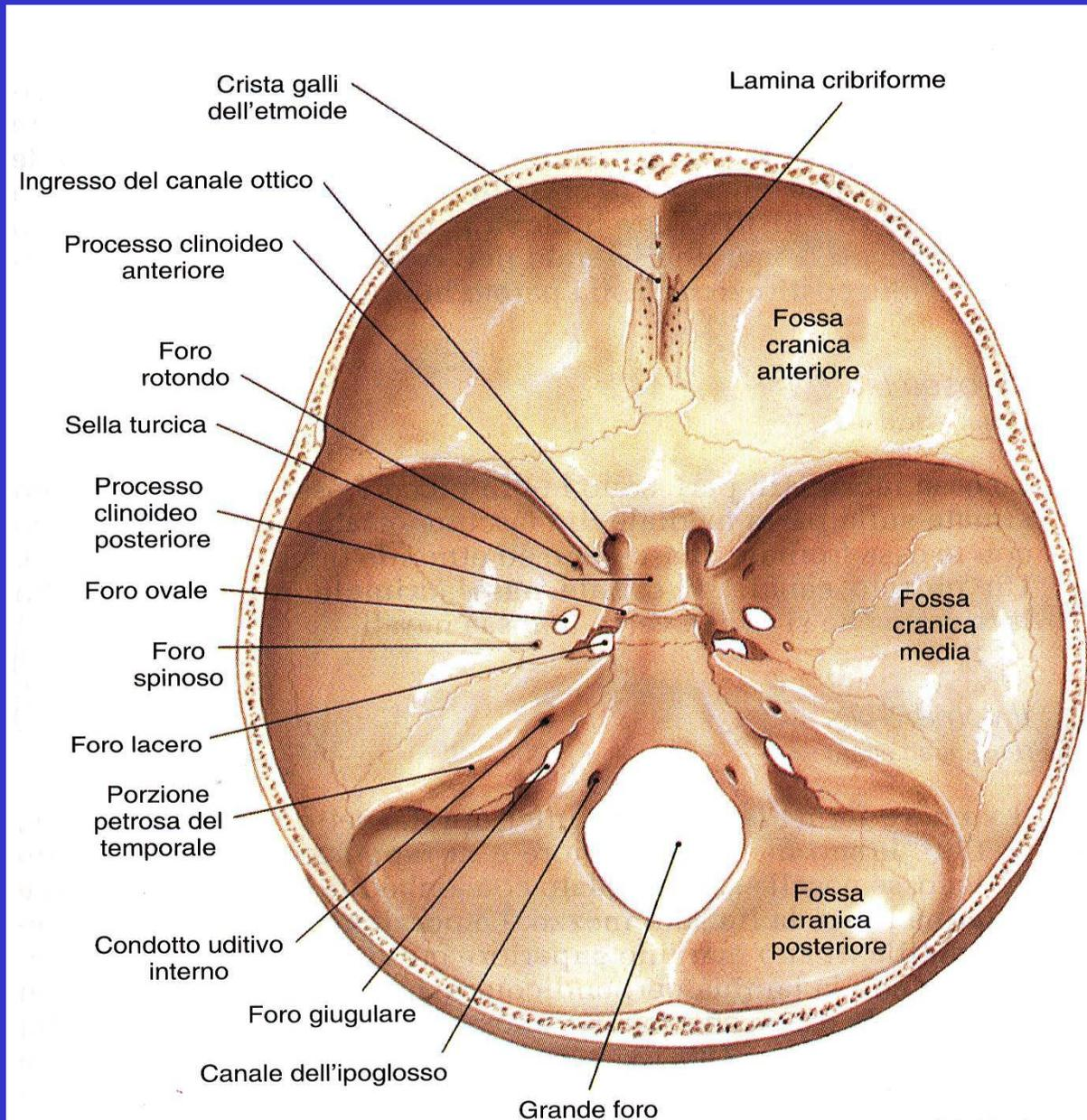

LA CAVITA' ORBITARIA



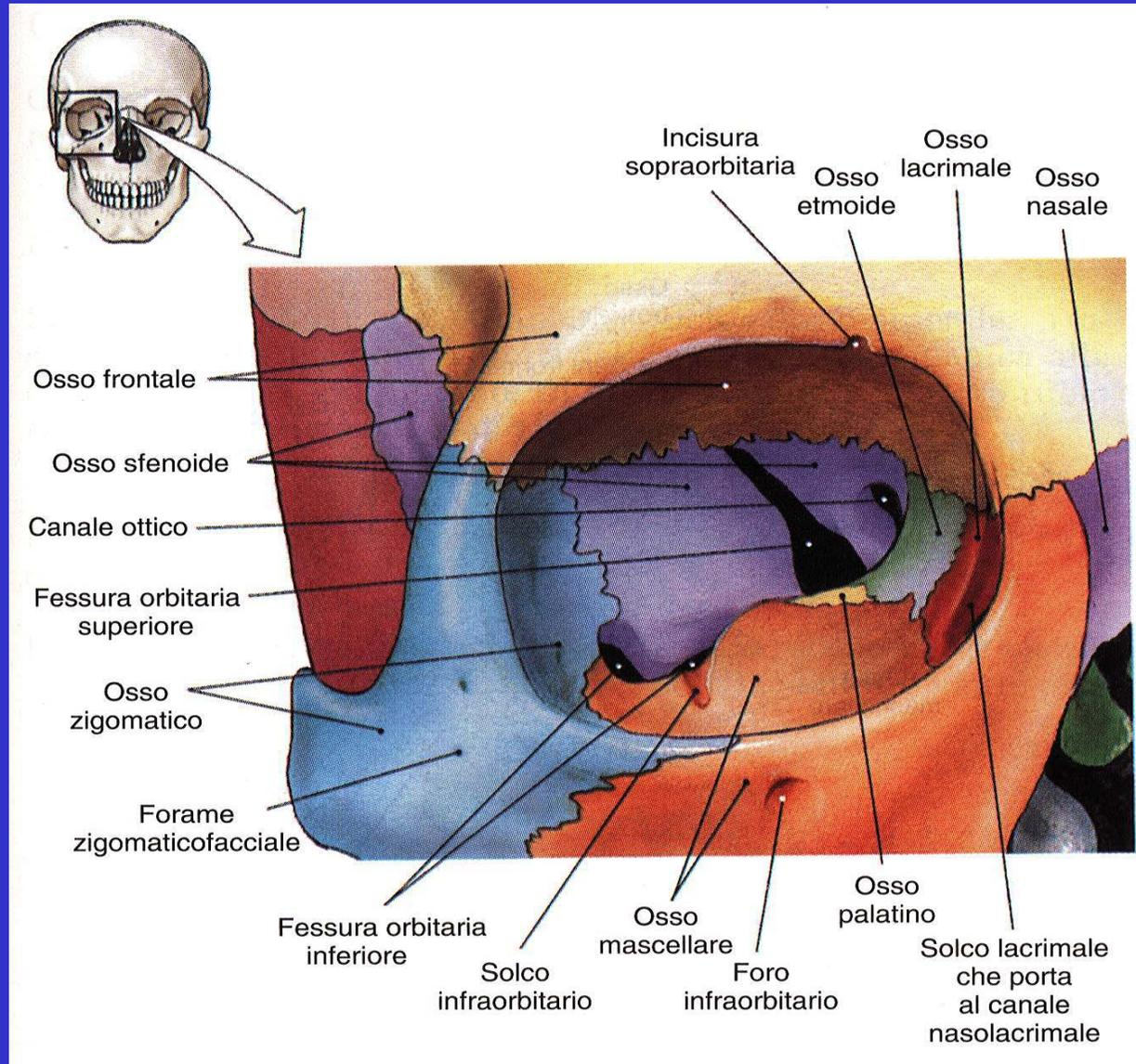

LE CAVITA' NASALI



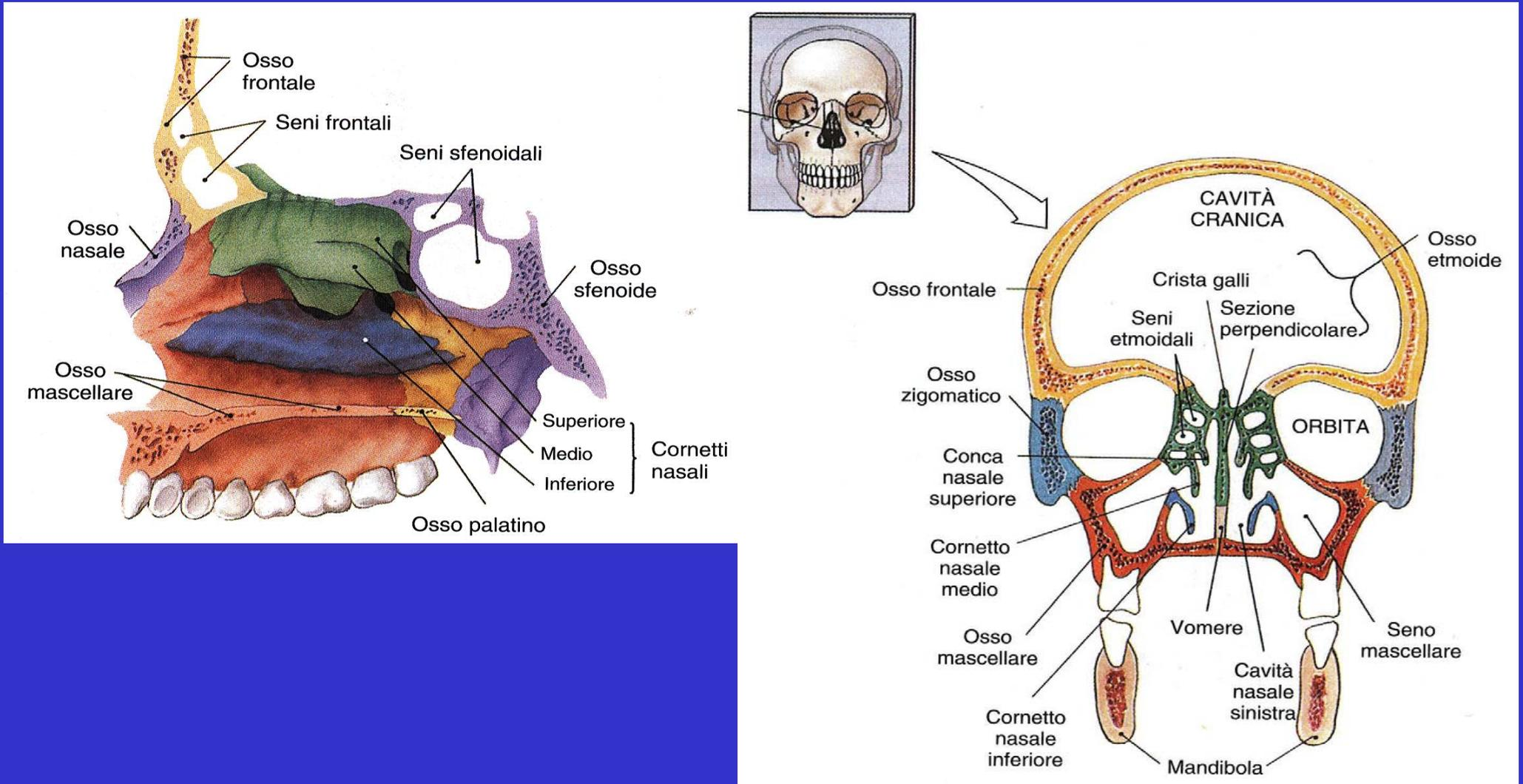

SUTURE E FONTANELLE



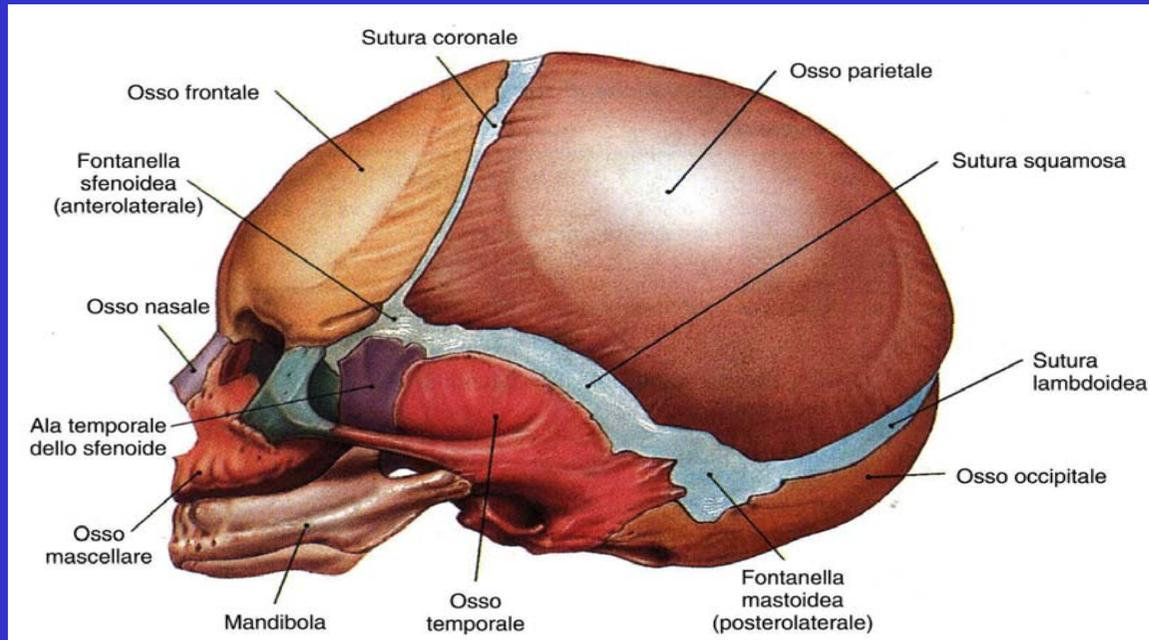

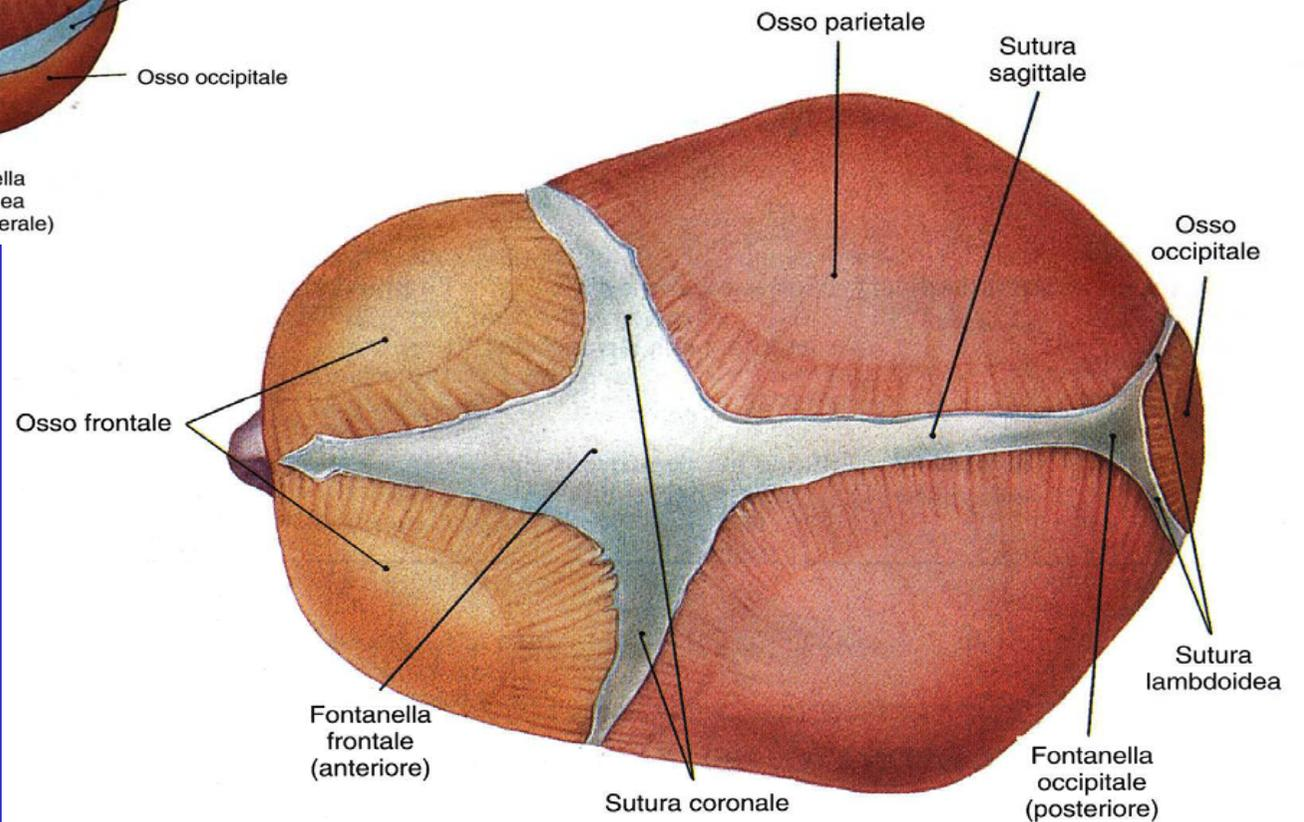

LO SCHELETRO APPENDICOLARE

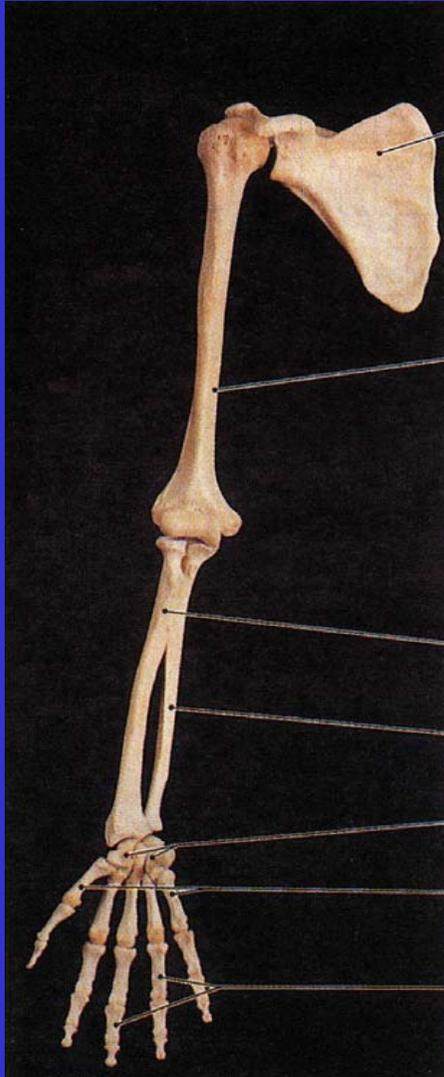

Arto superiore (32 x 2)

- cingolo toracico (2)
- braccio (1)
- avambraccio (2)
- mano (27)

Arto inferiore (31 x 2)

- cingolo pelvico (1)
- coscia (1)
- gamba (3)
- piede (26)



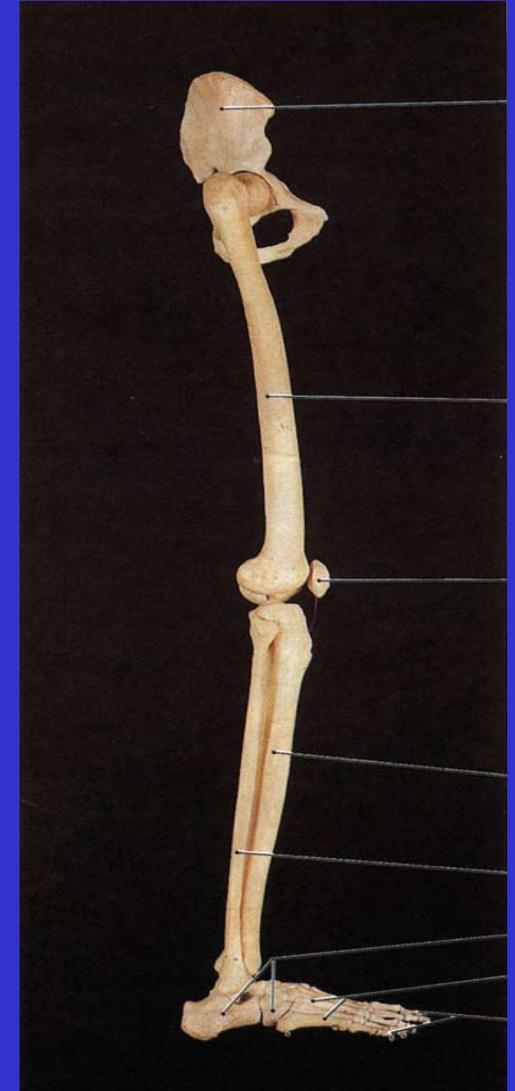

IL CINGOLO TORACICO

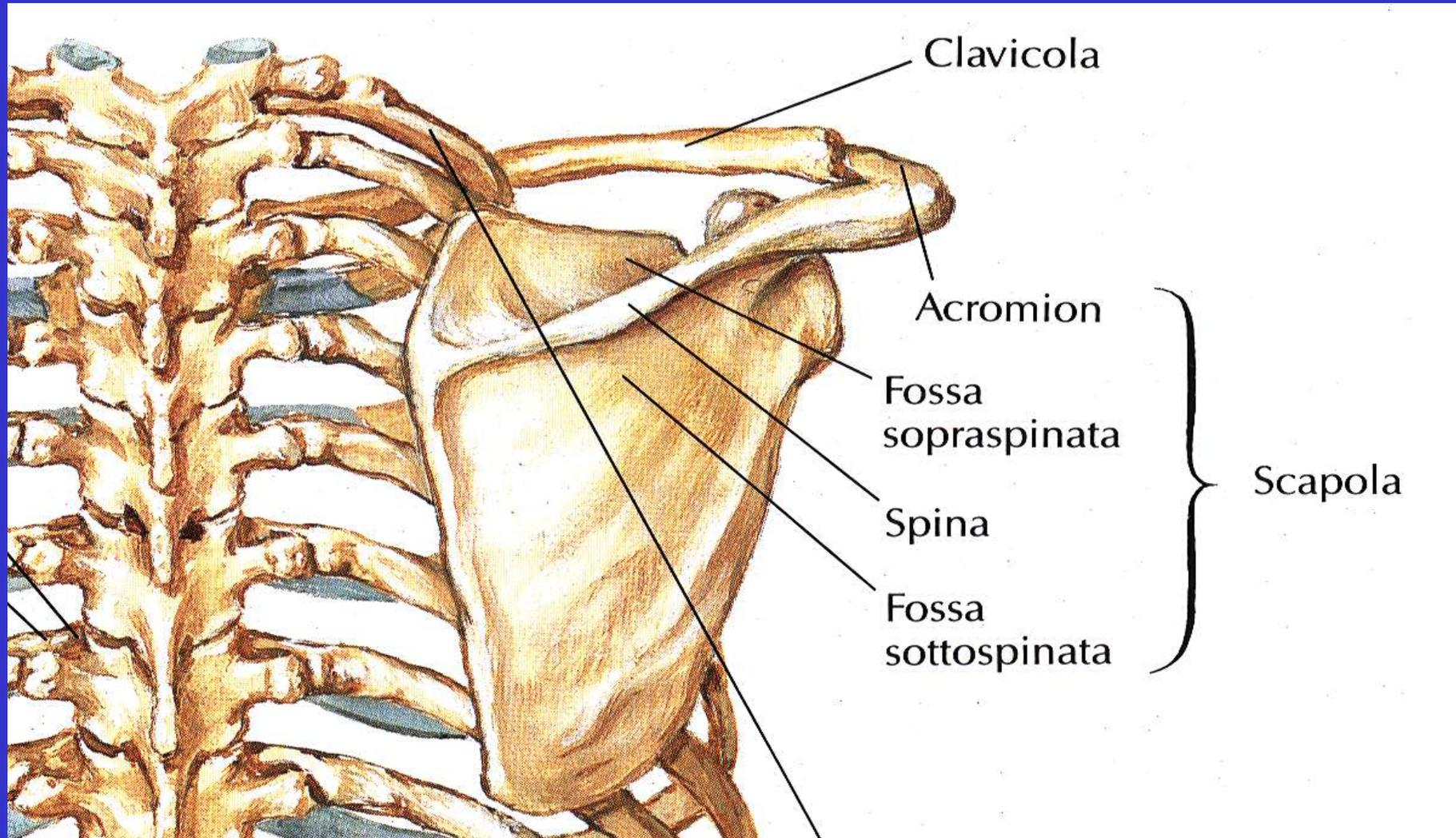

LA CLAVICOLA

Clavicola di destra

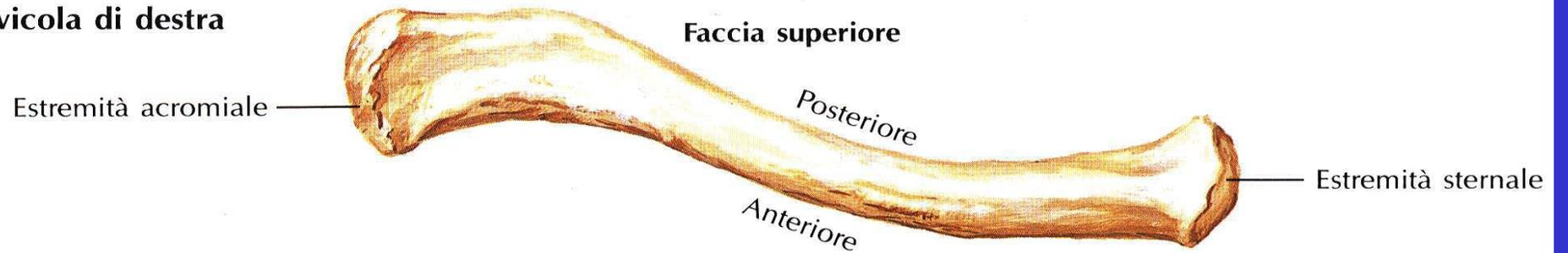

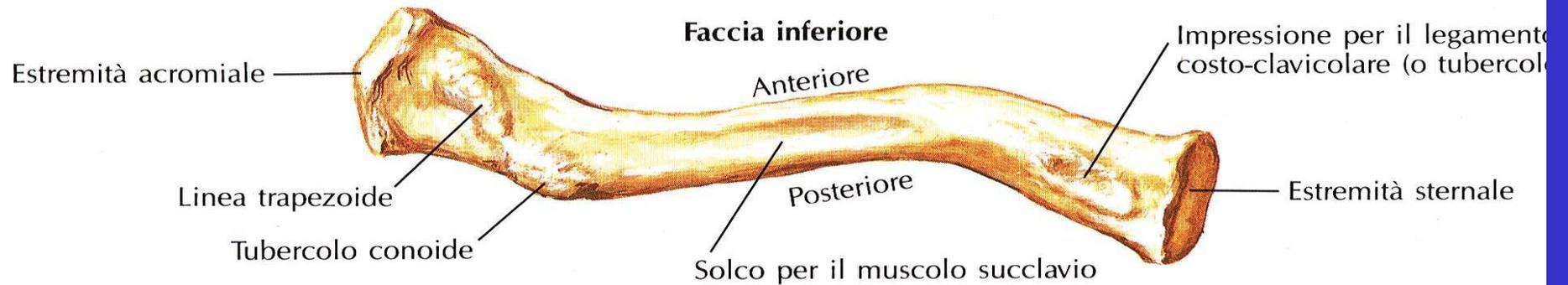

LA SCAPOLA

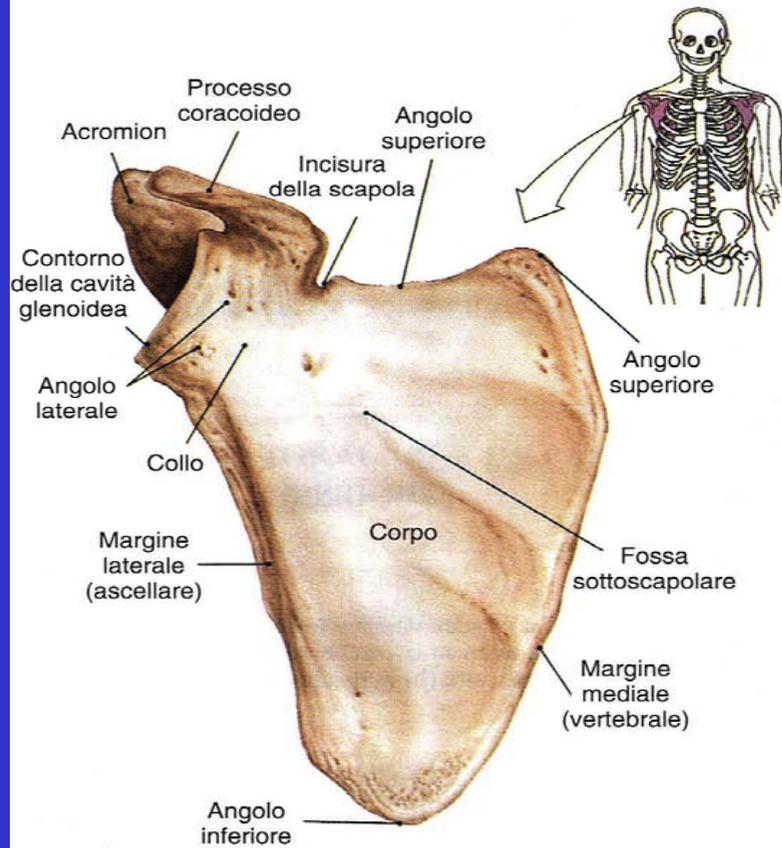

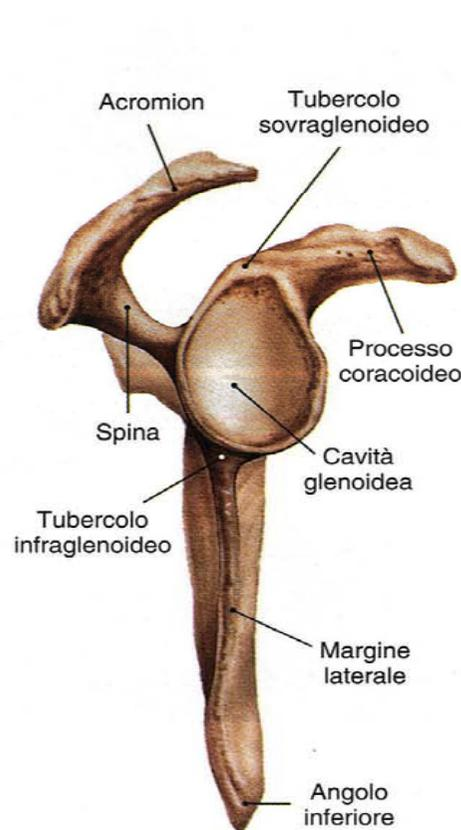

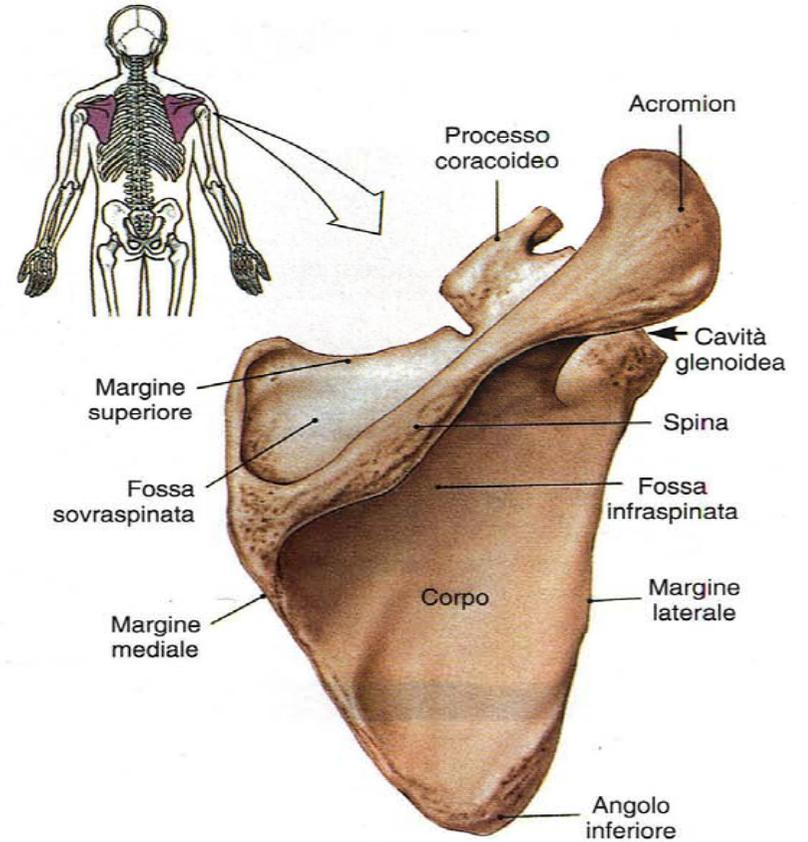

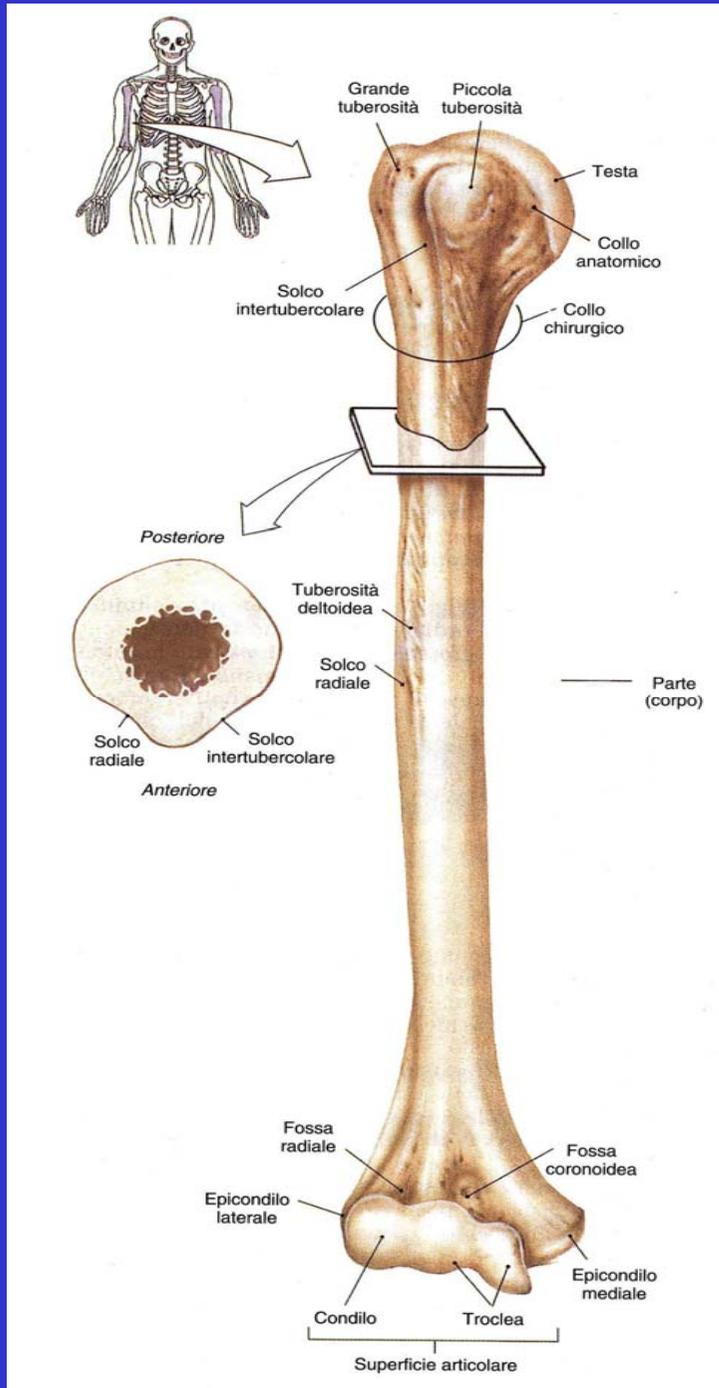

L'OMERO



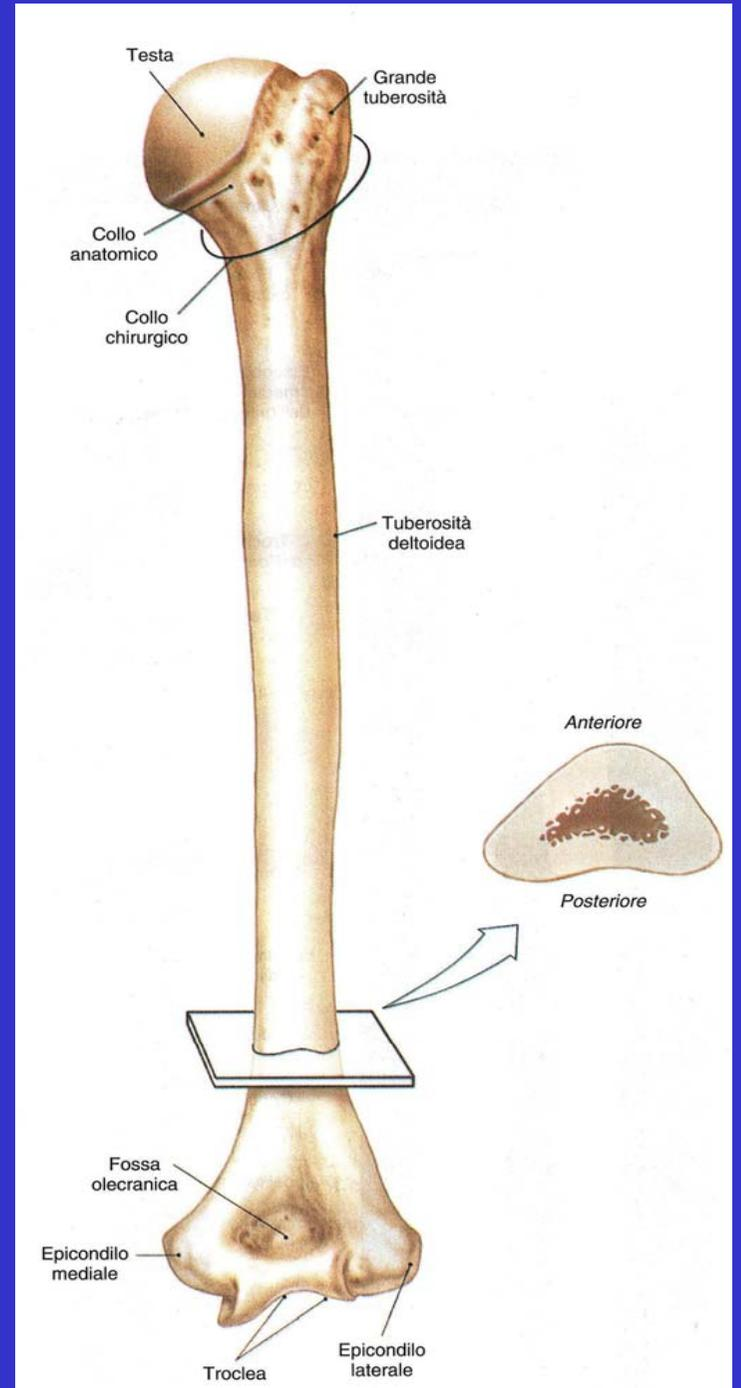

IL RADIO E L'ULNA

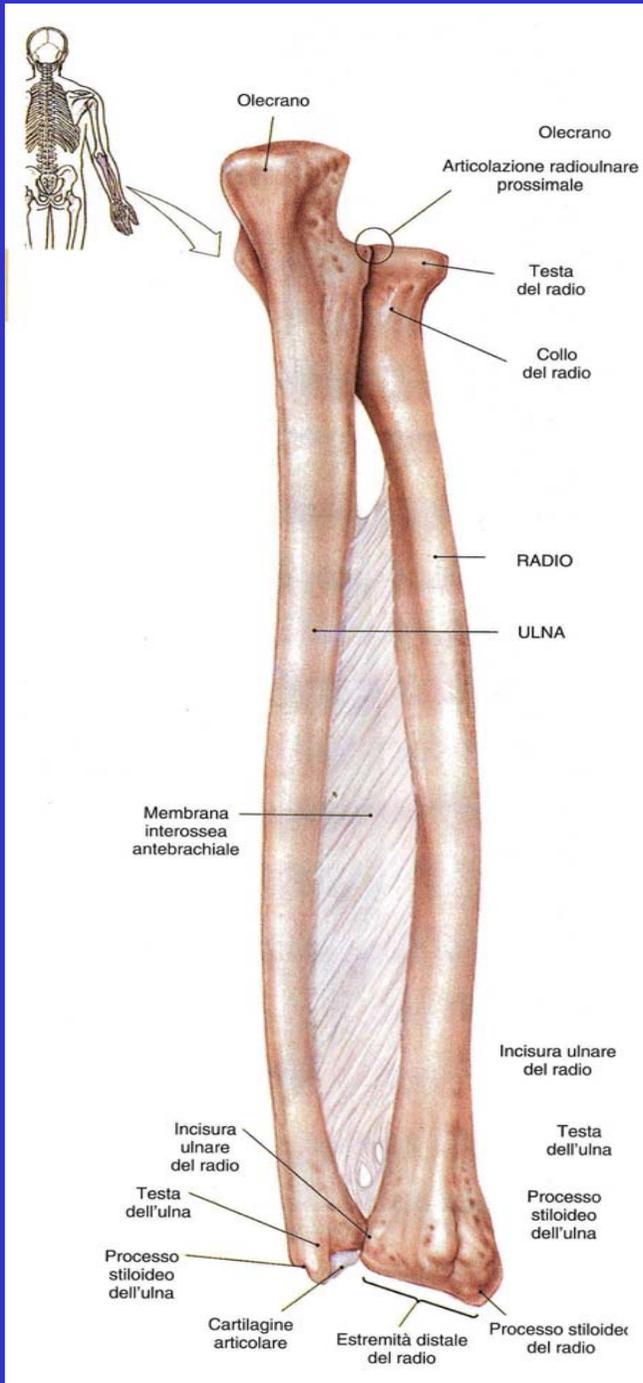

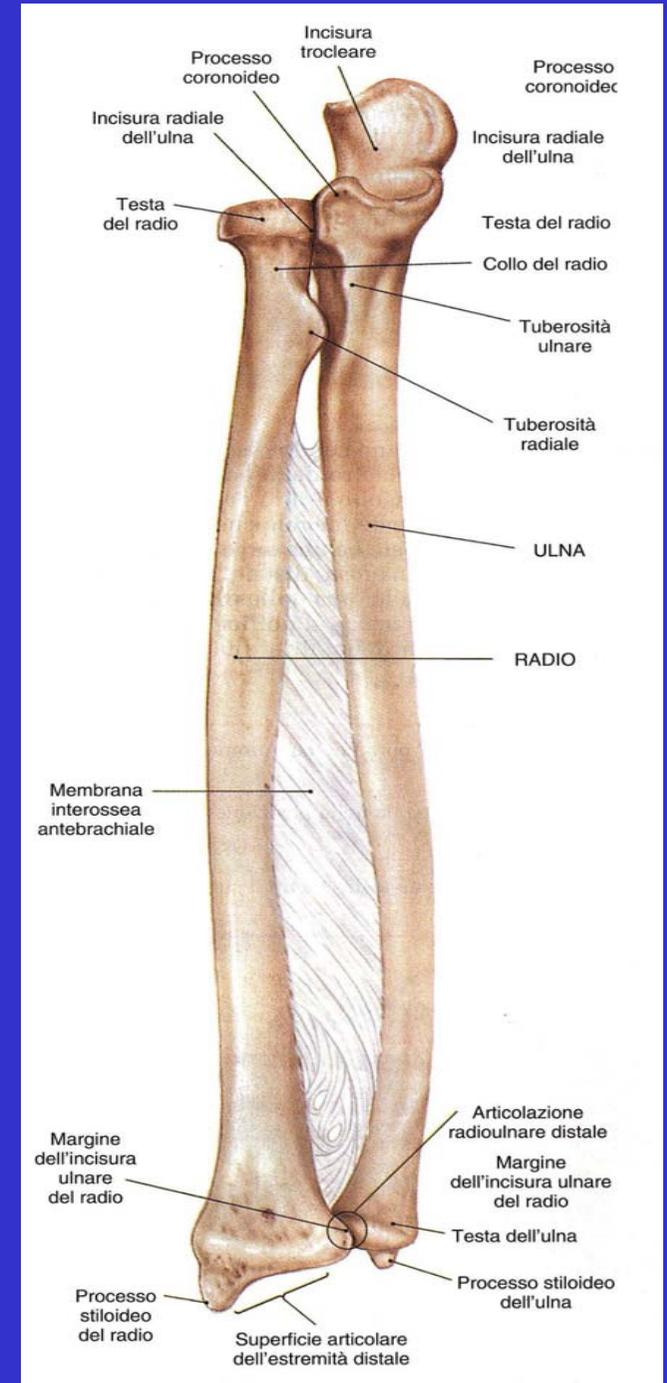

LA MANO

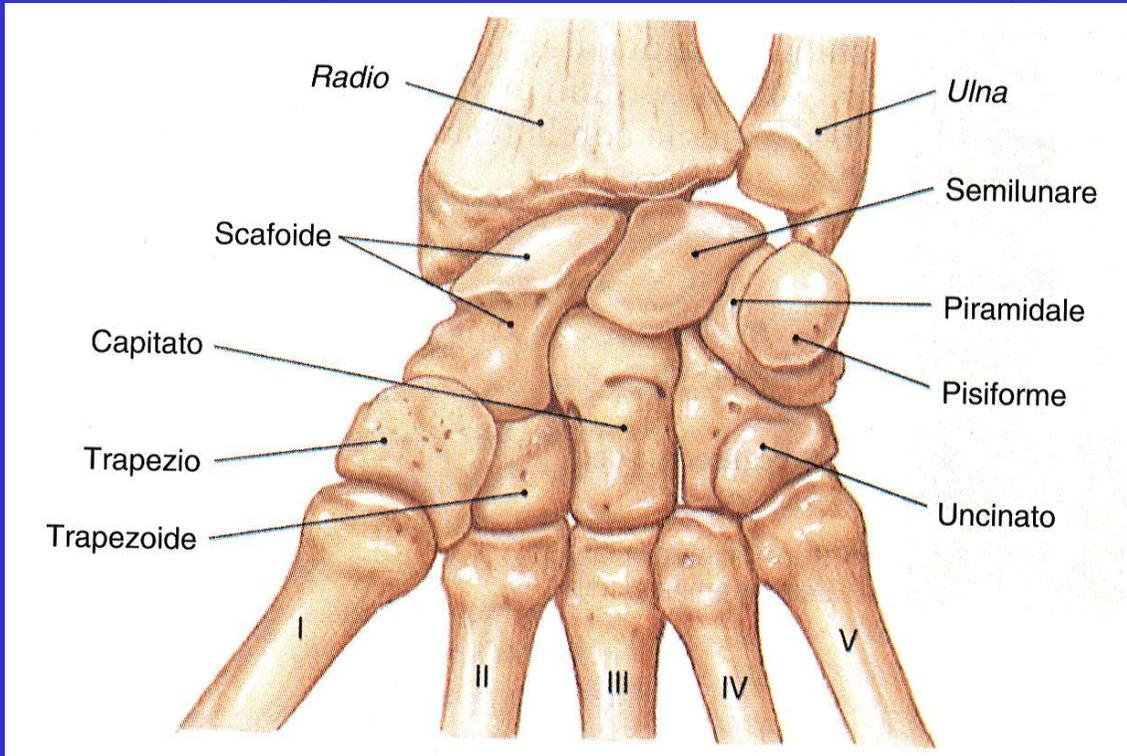

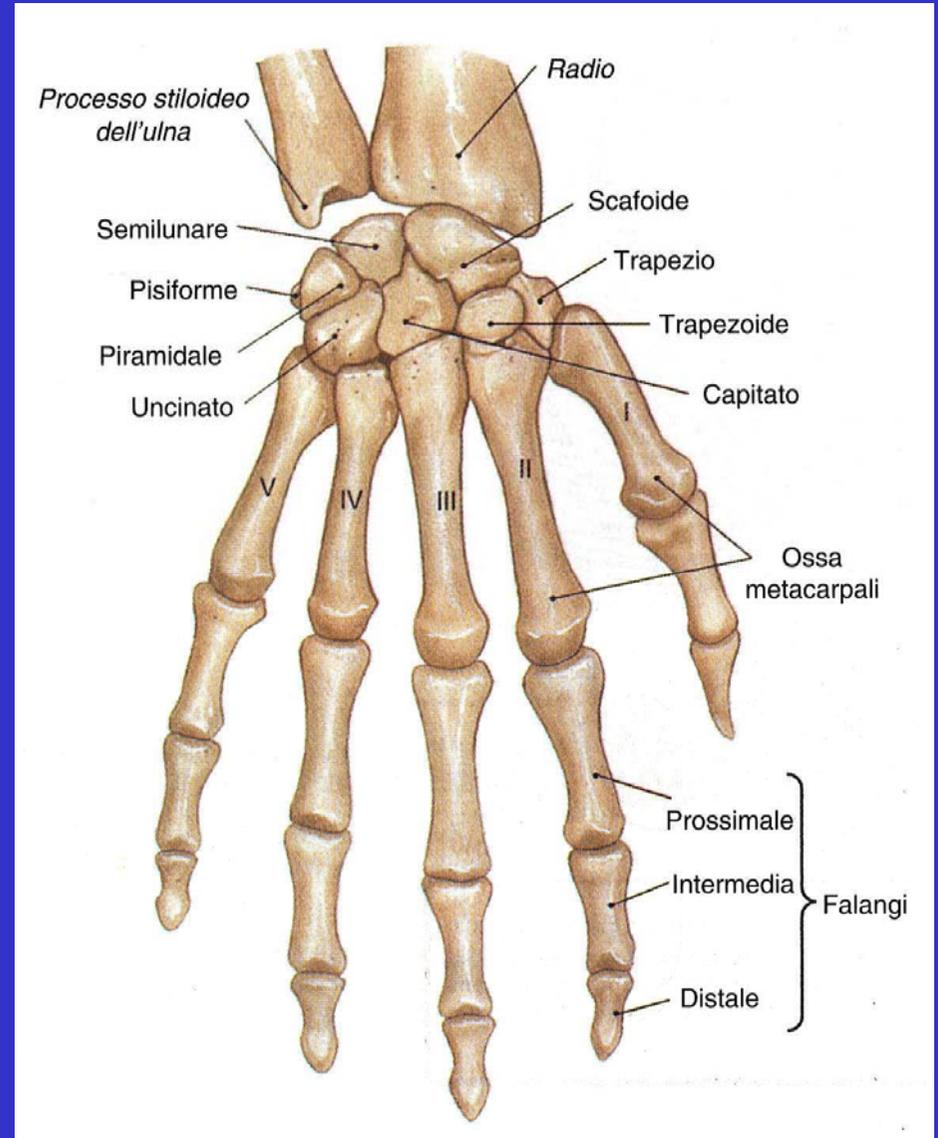

L'ANCA



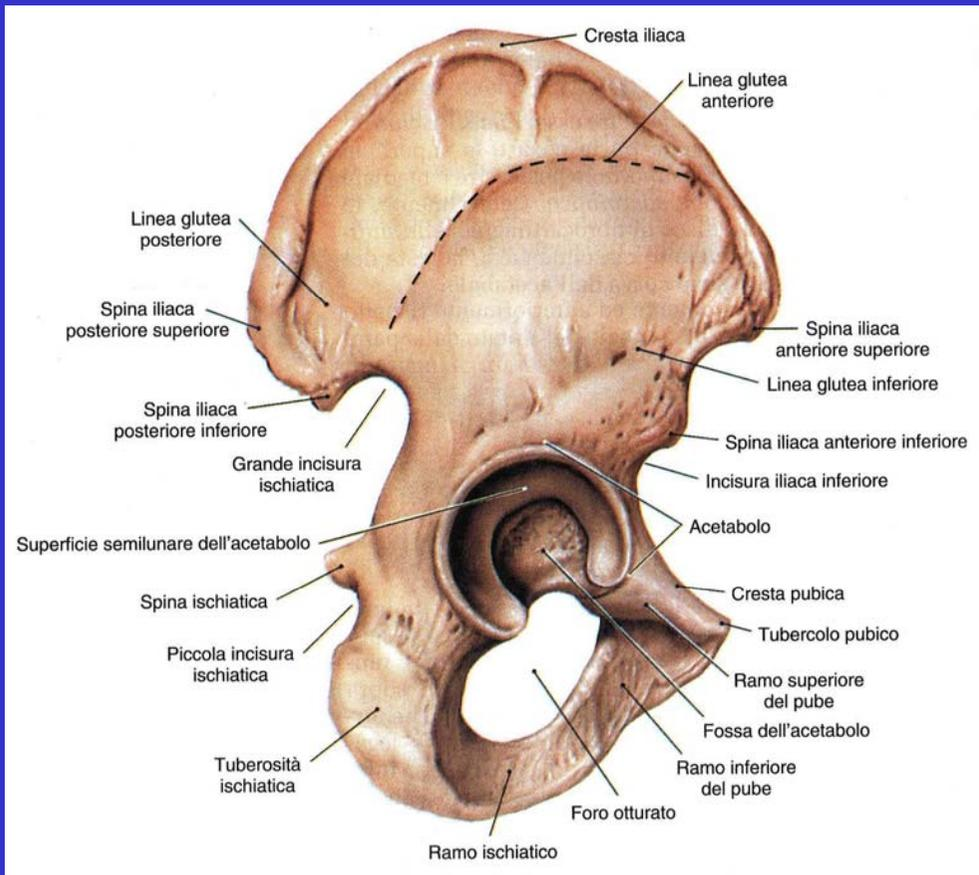

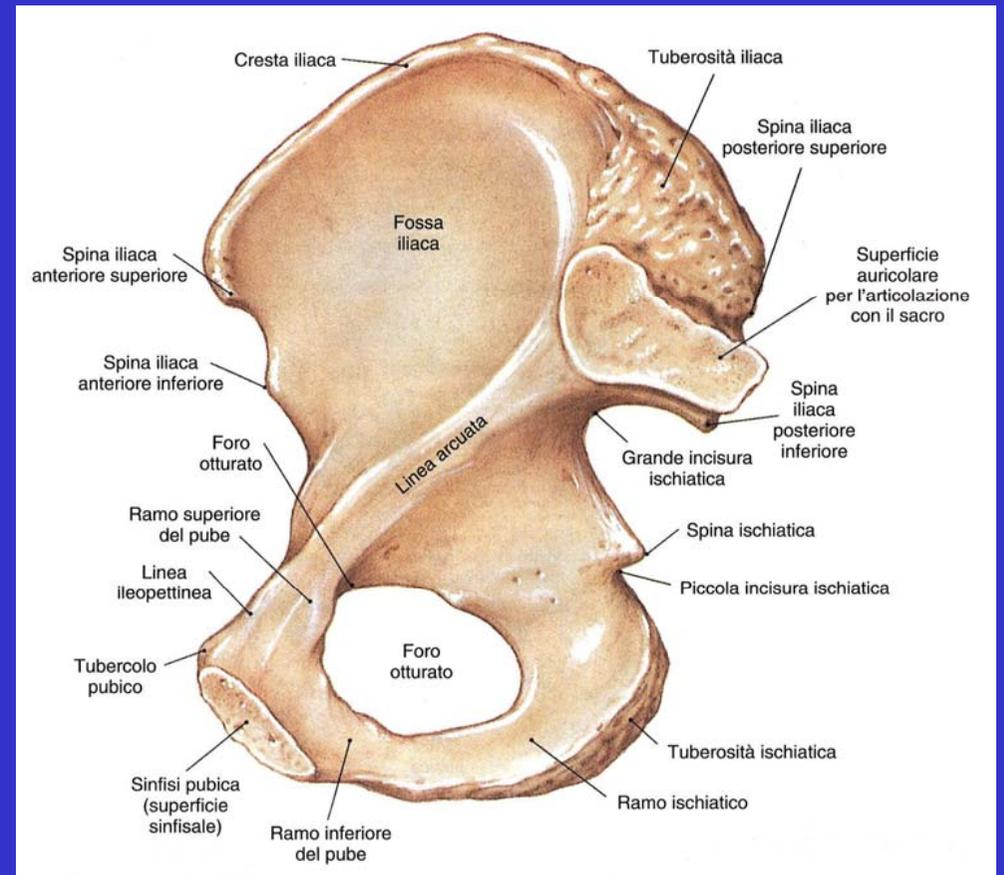

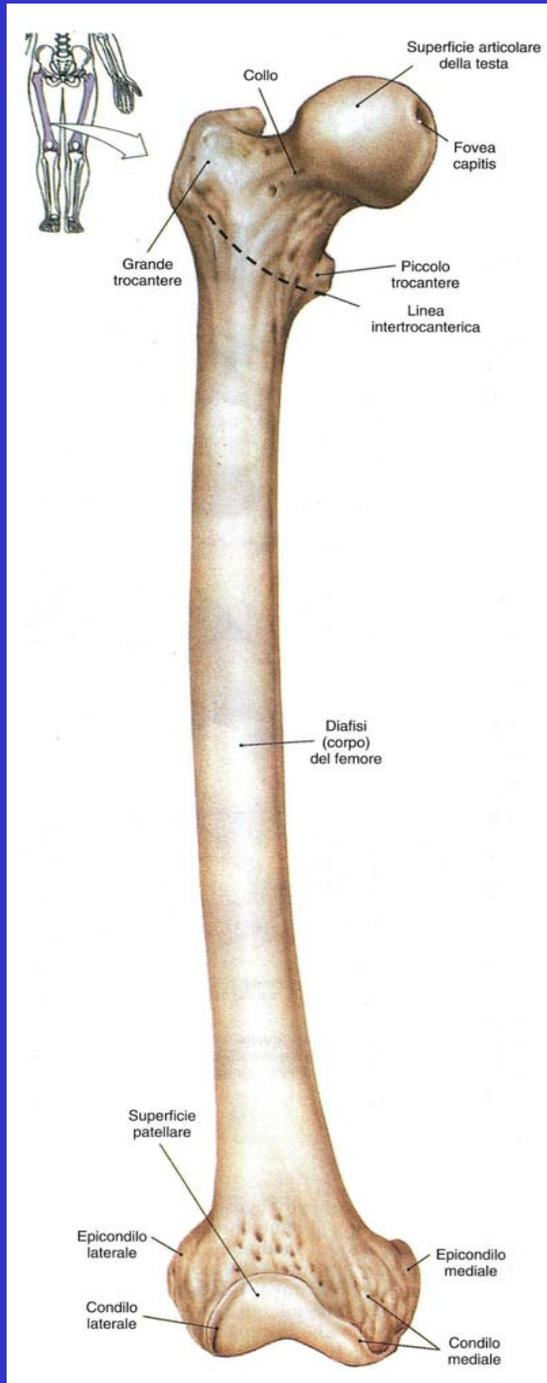

IL FEMORE





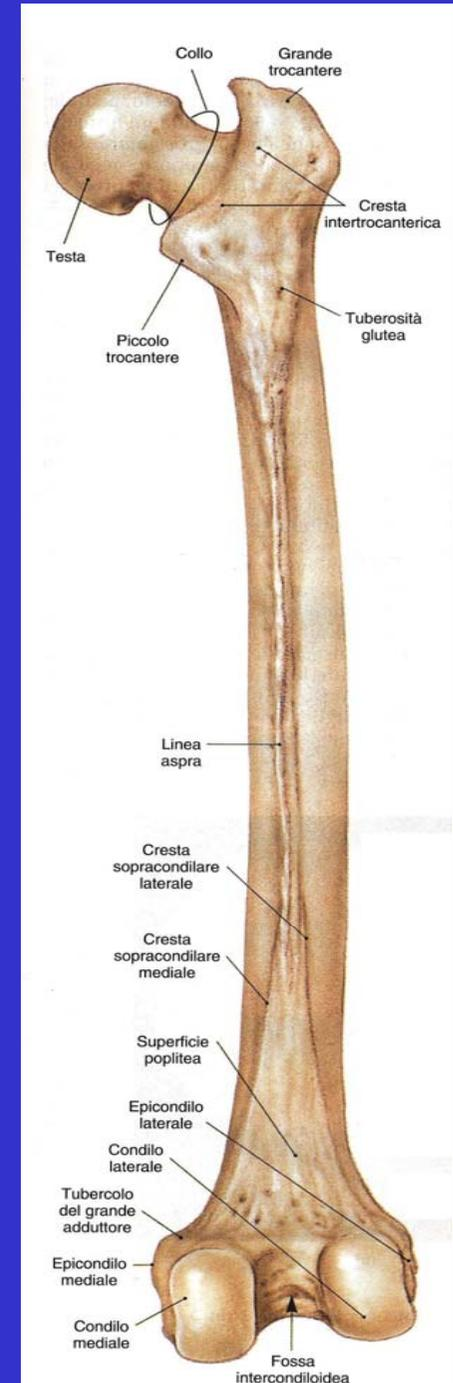

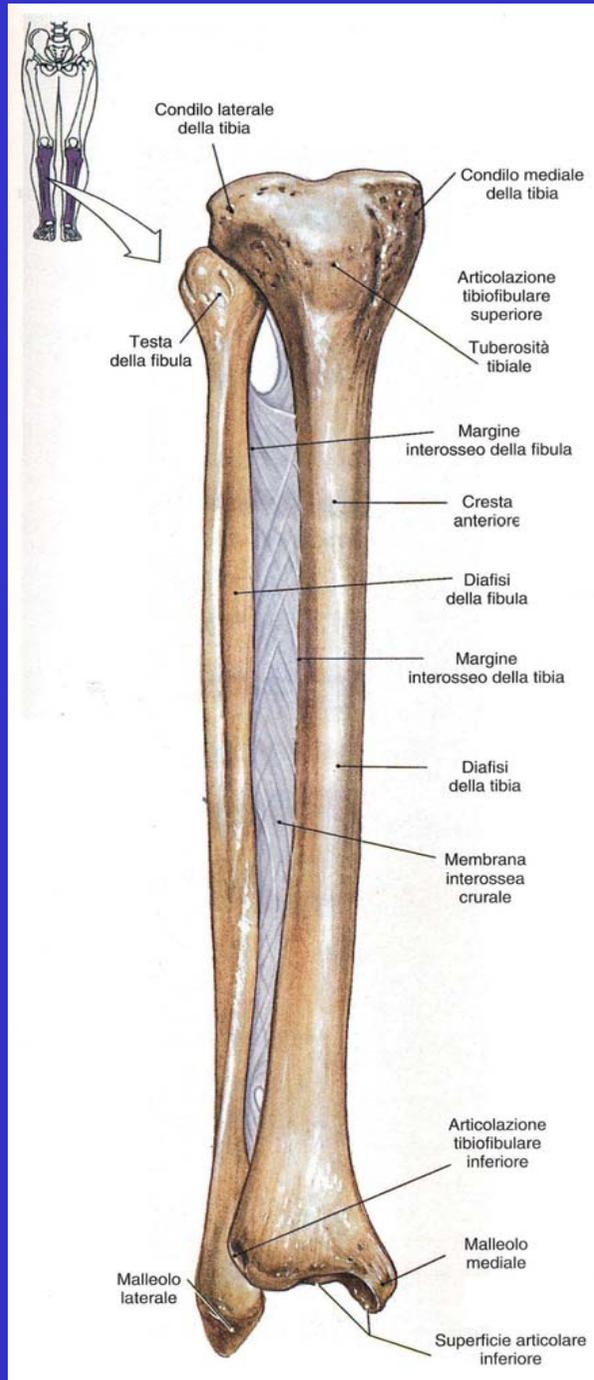

LA TIBIA E LA FIBULA



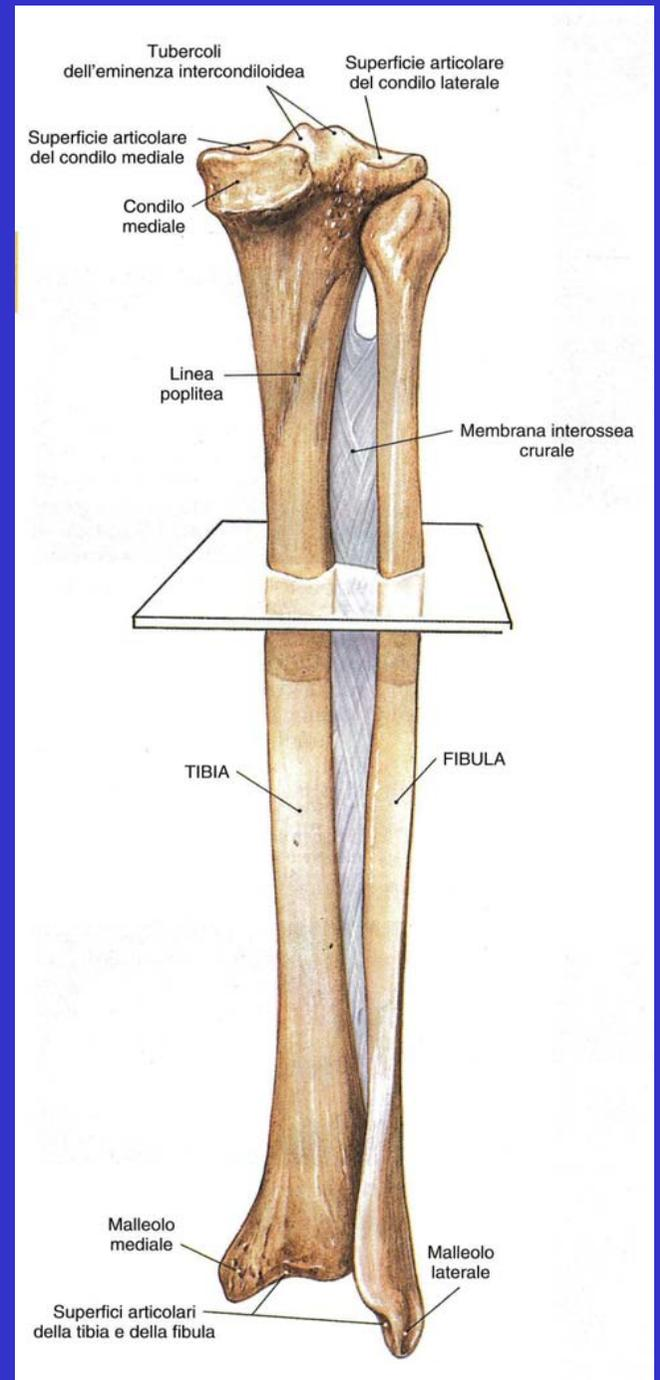

IL PIEDE

