IMMAGINI DI ANATOMIA PATOLOGICA

WWW.FISIOKINESITERAPIA.BIZ

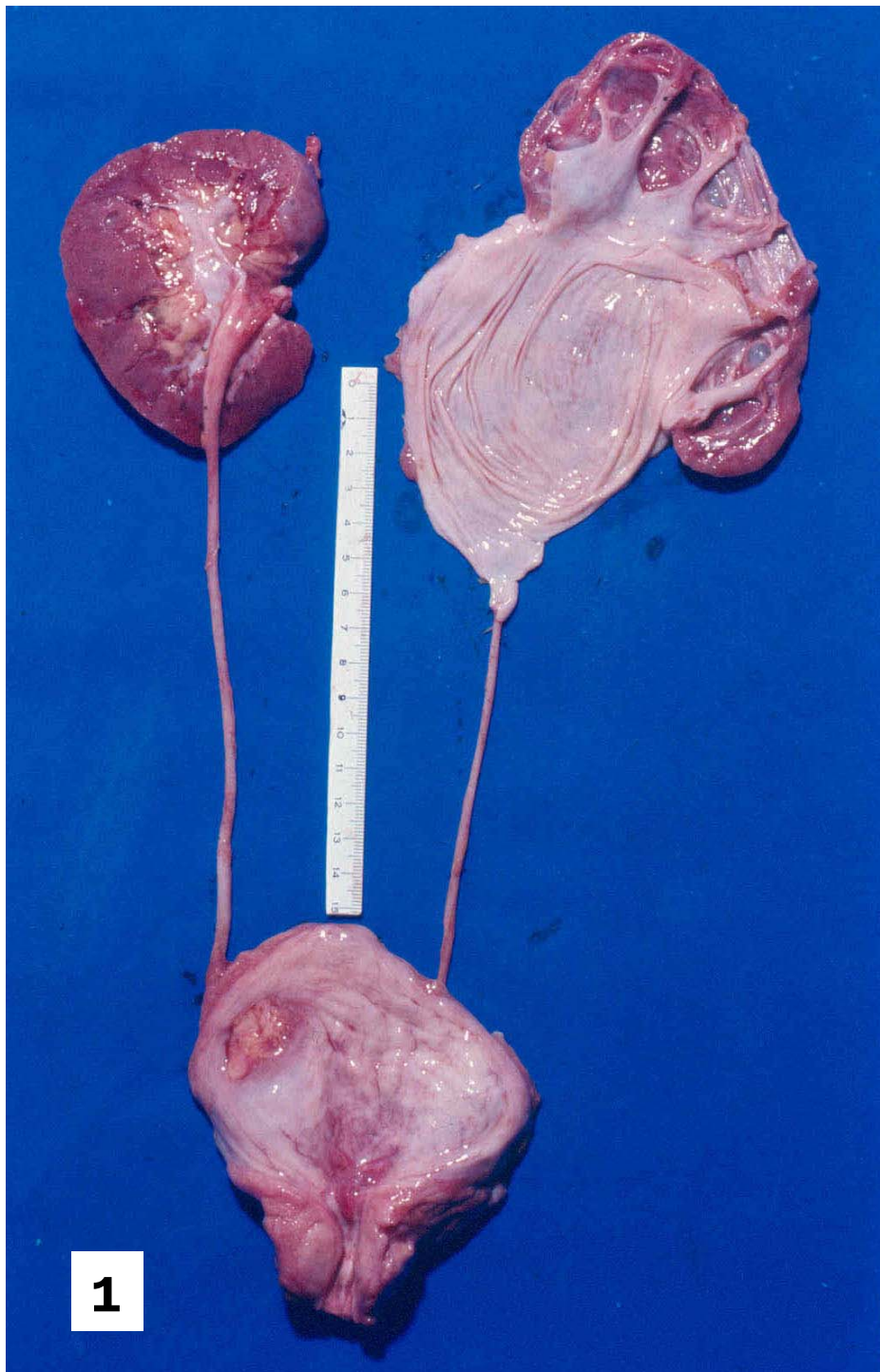

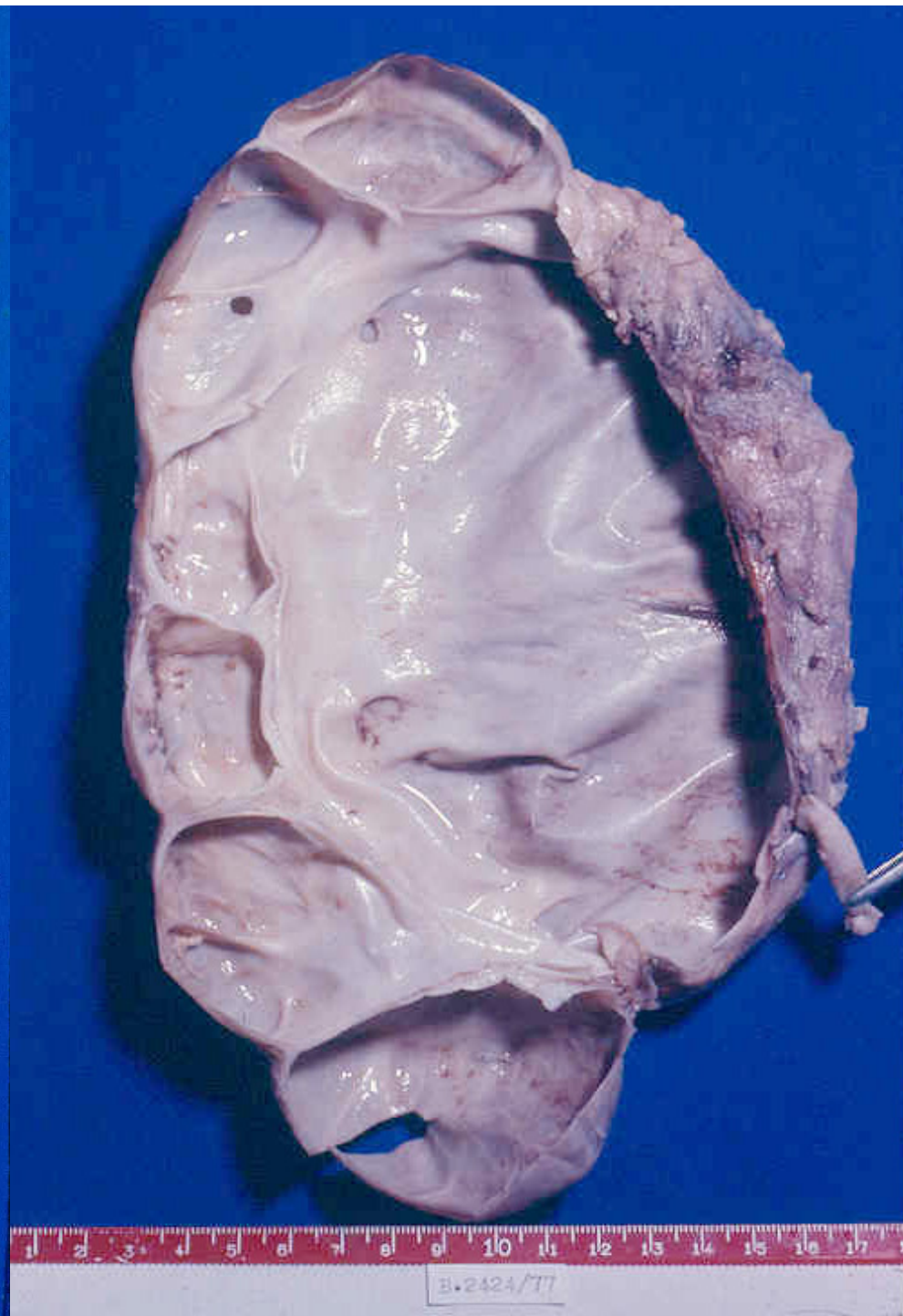

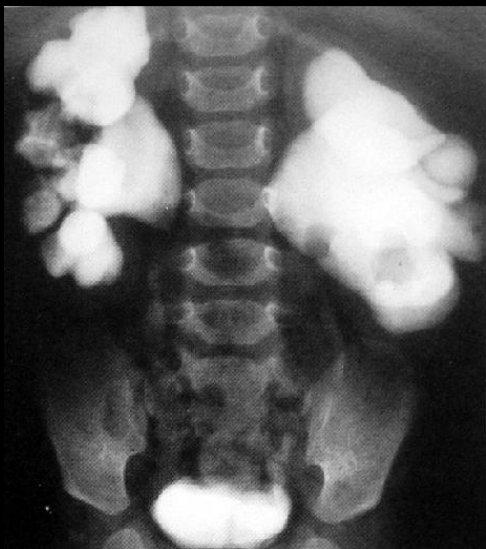

CRANÇA COM HIDRONEFROSE POR
ESTENOSE DA JUNÇÃO PIELO-URETERAL
(JUP) BILATERAL



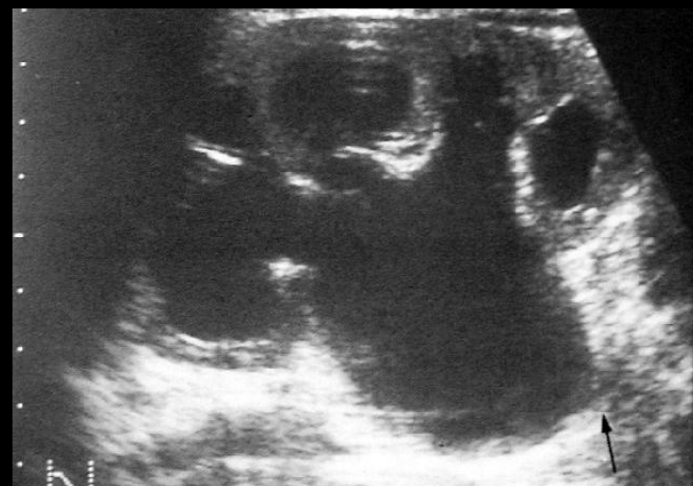

ULTRA-SOM: HIDRONEFROSE POR ESTENOSE DA
JUNÇÃO PIELO-URETERAL (SETA)



3







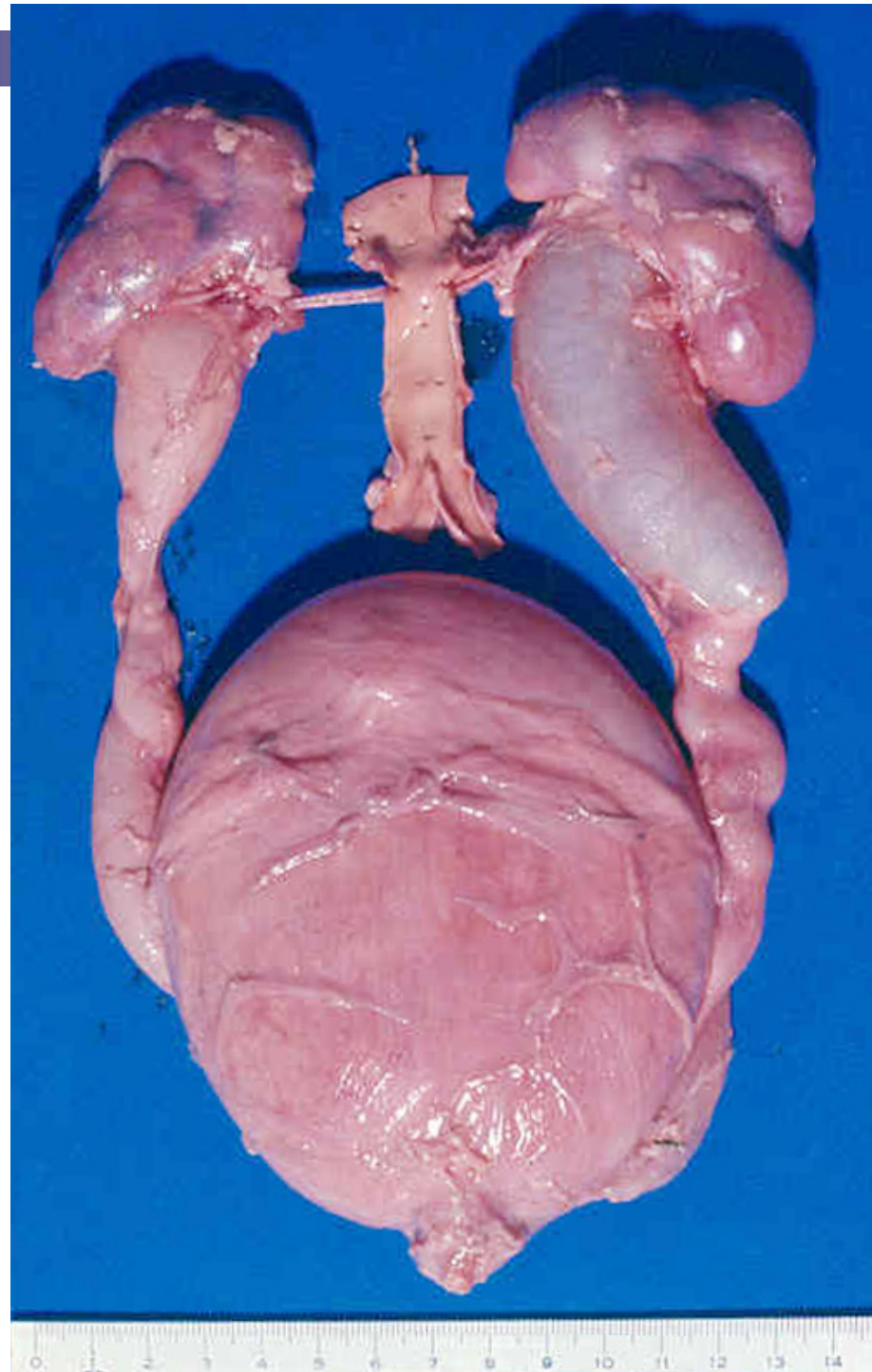

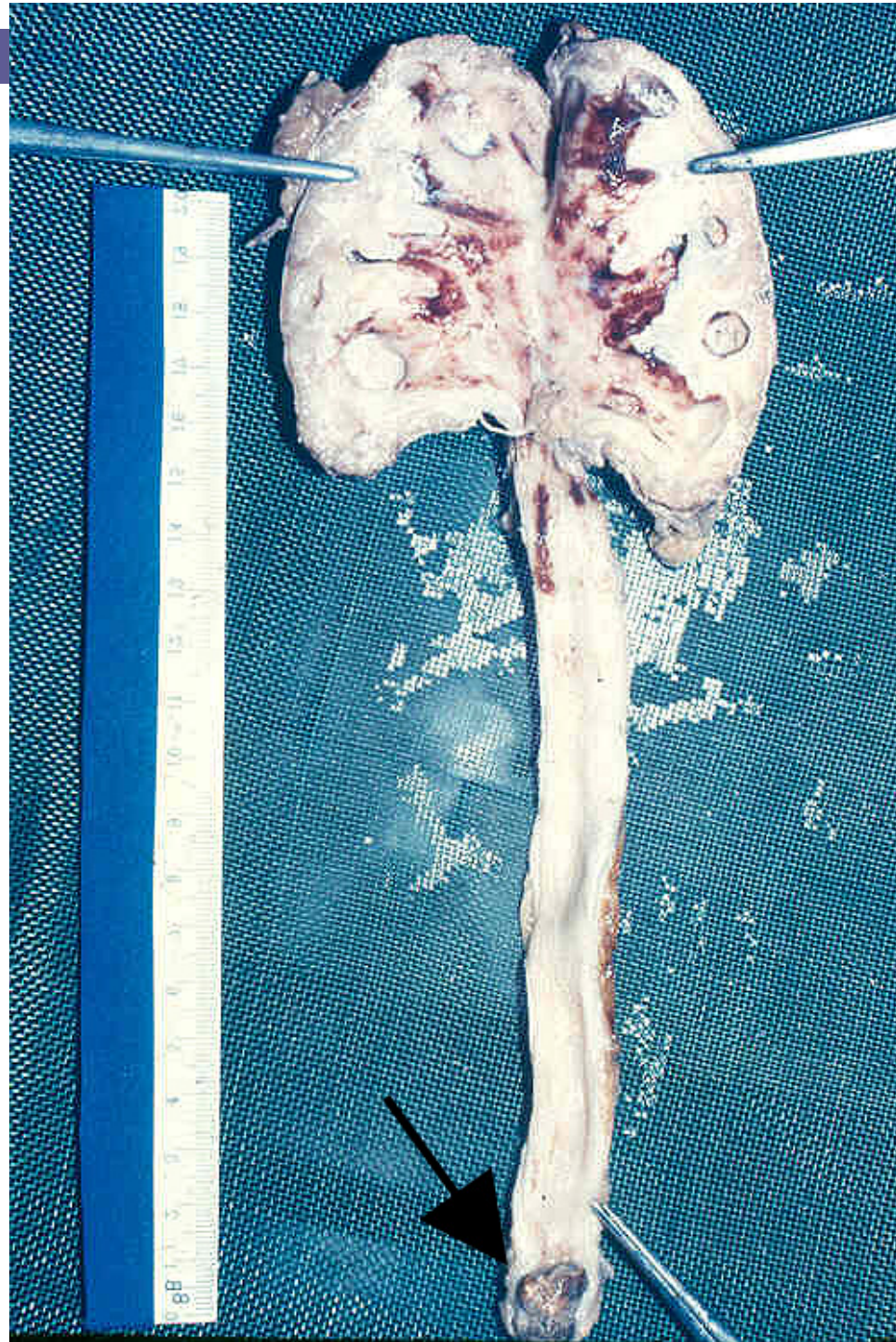

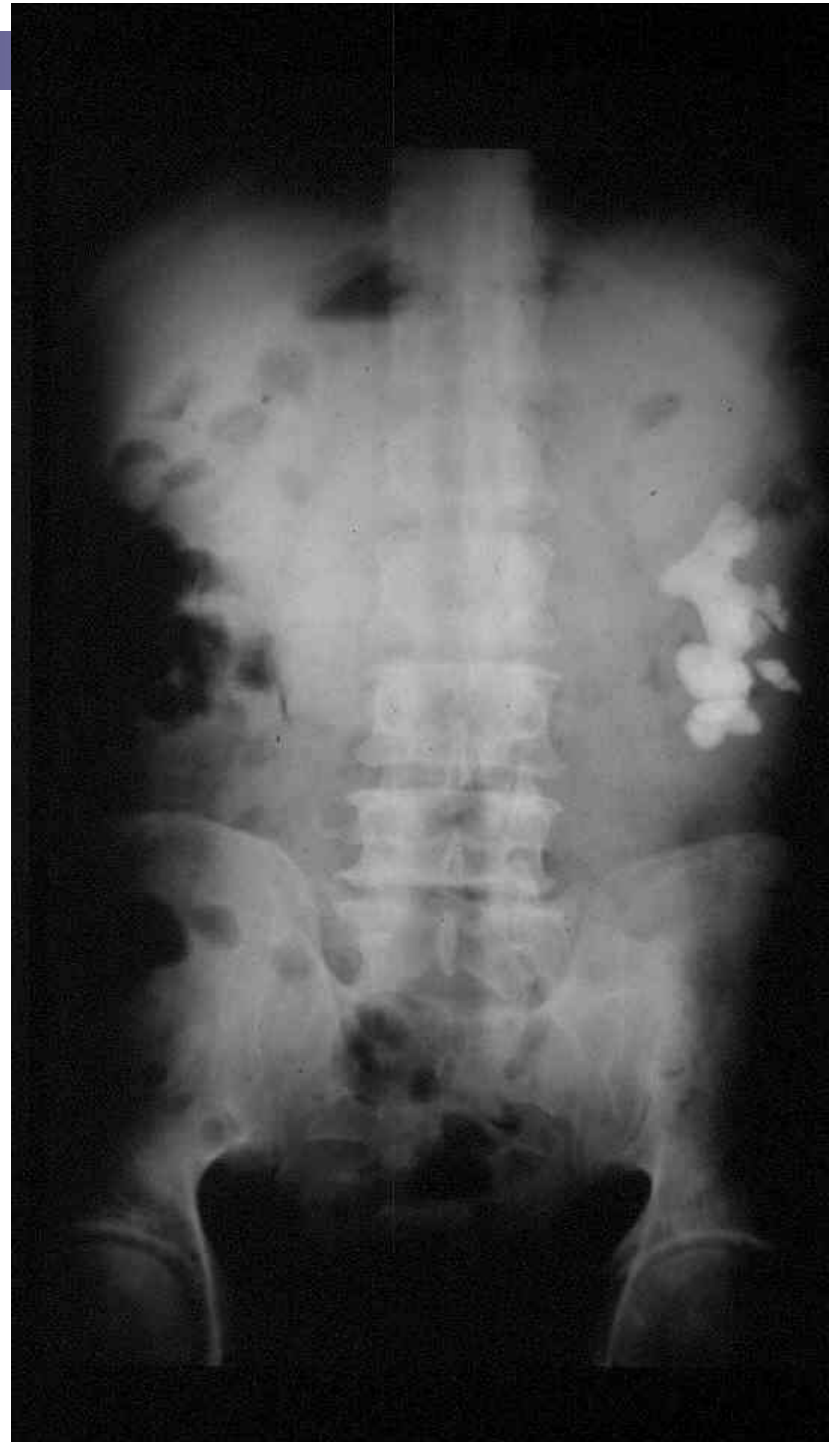

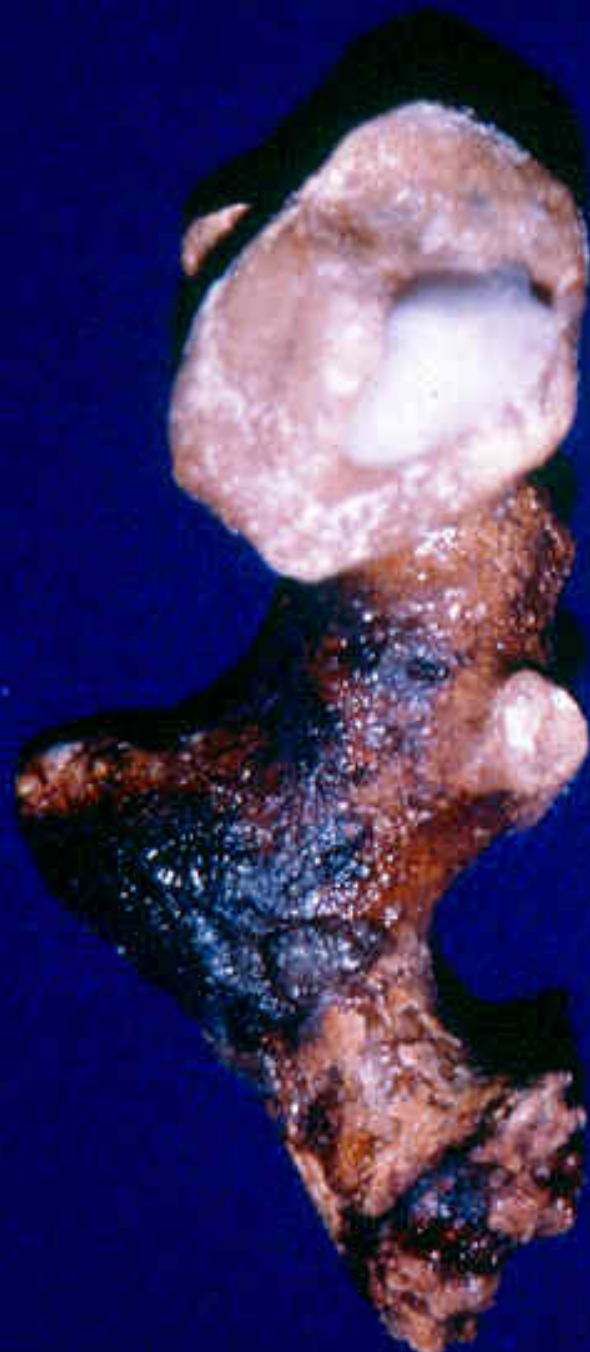

6

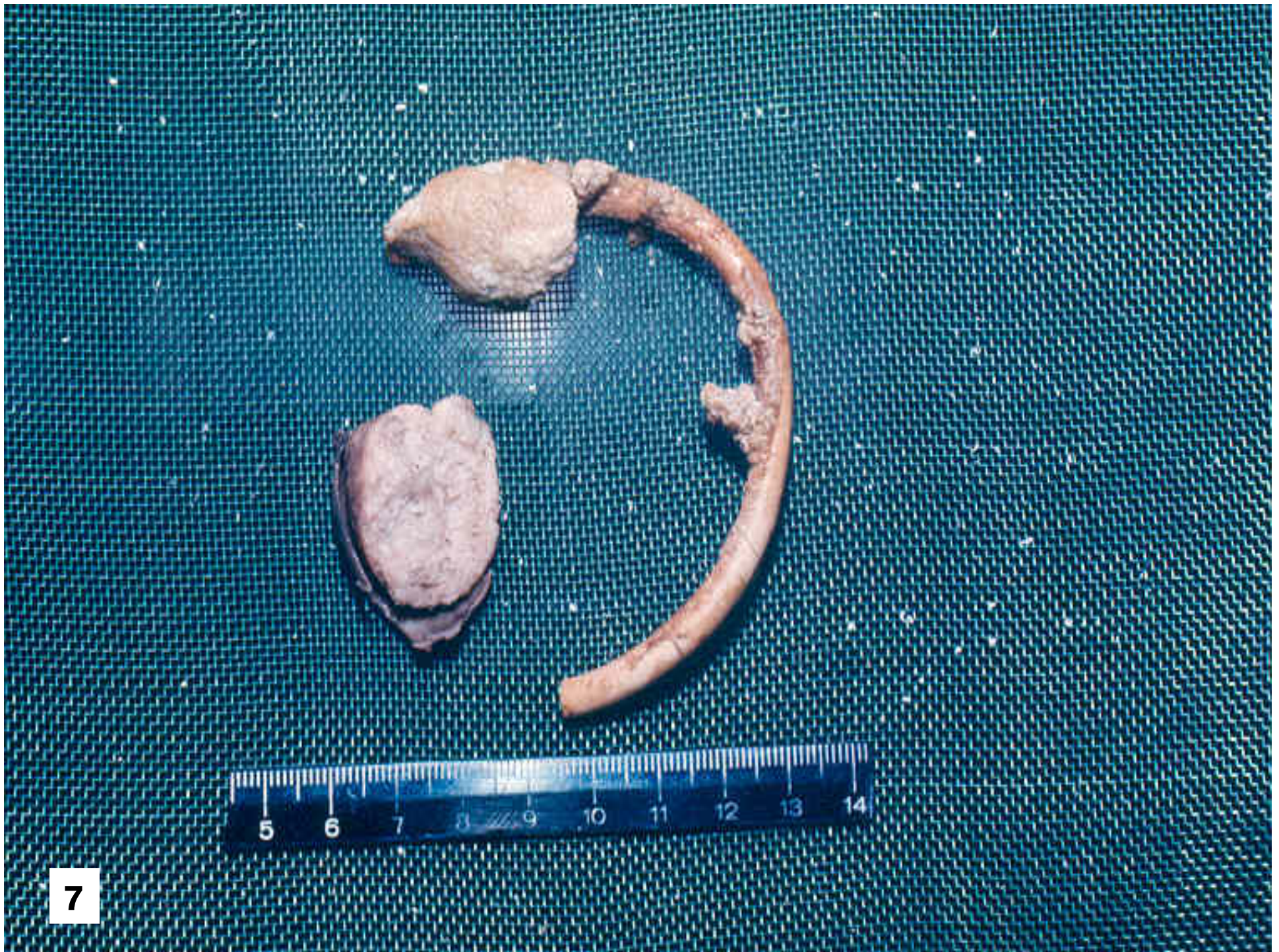

8

A.V.







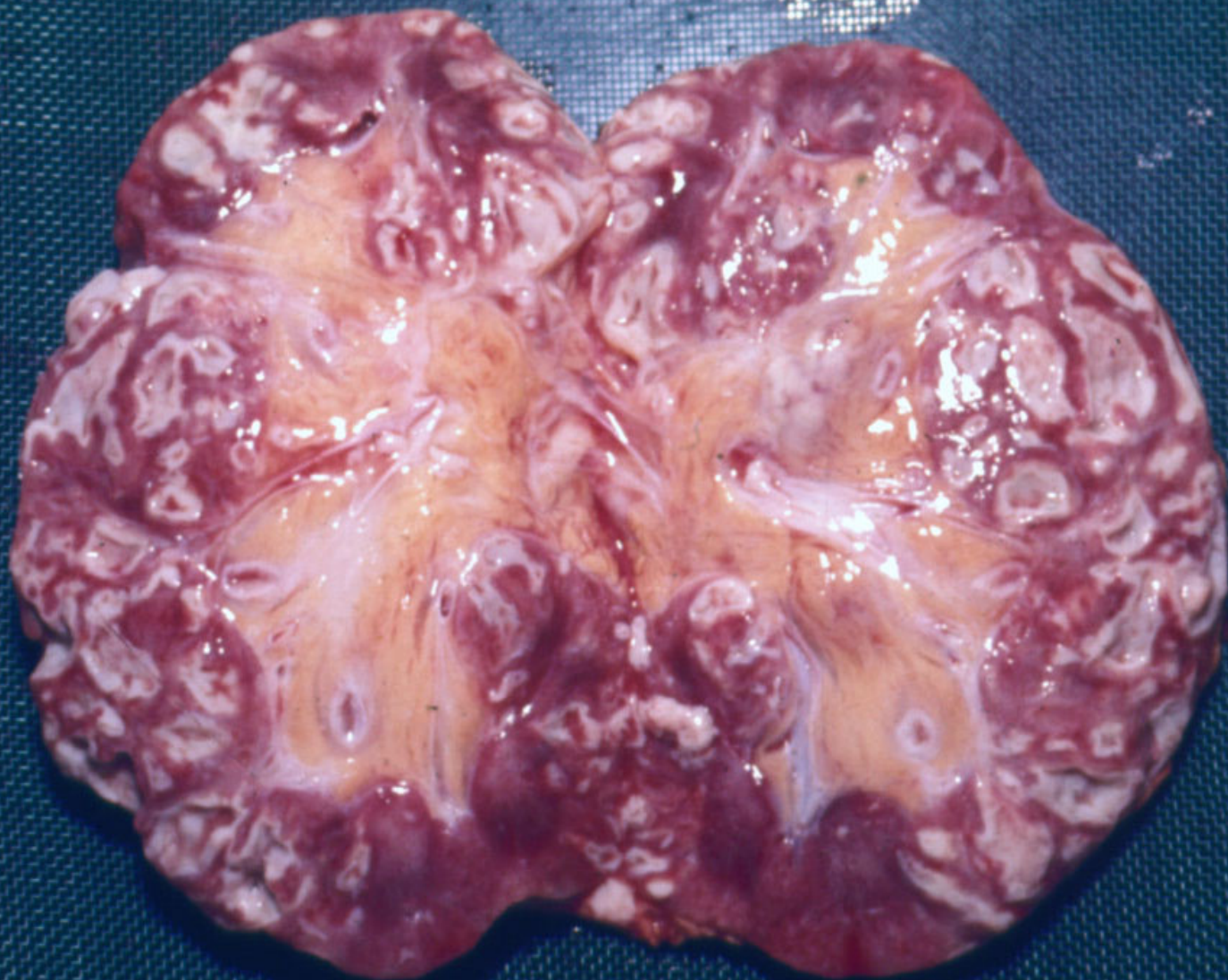

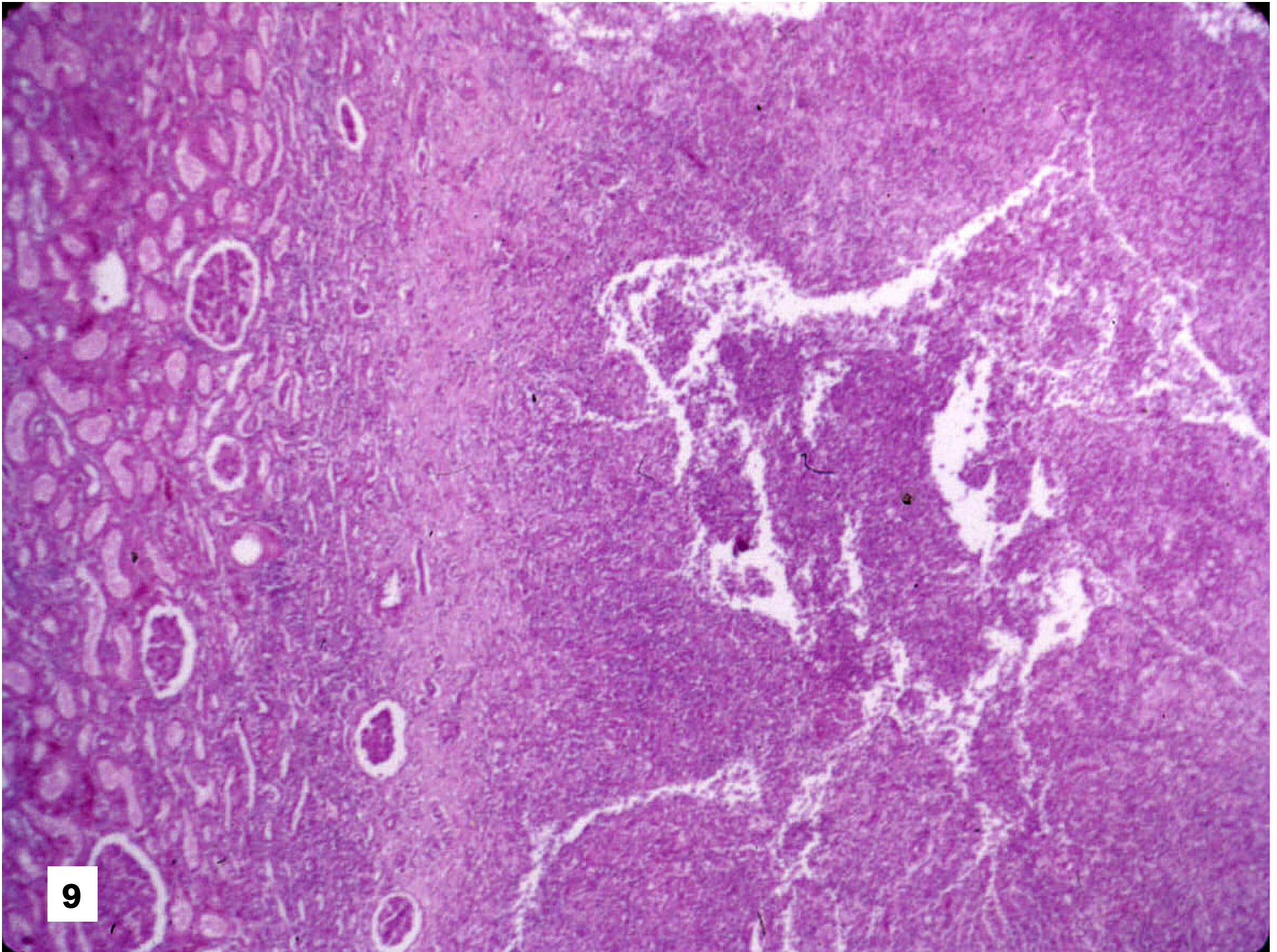

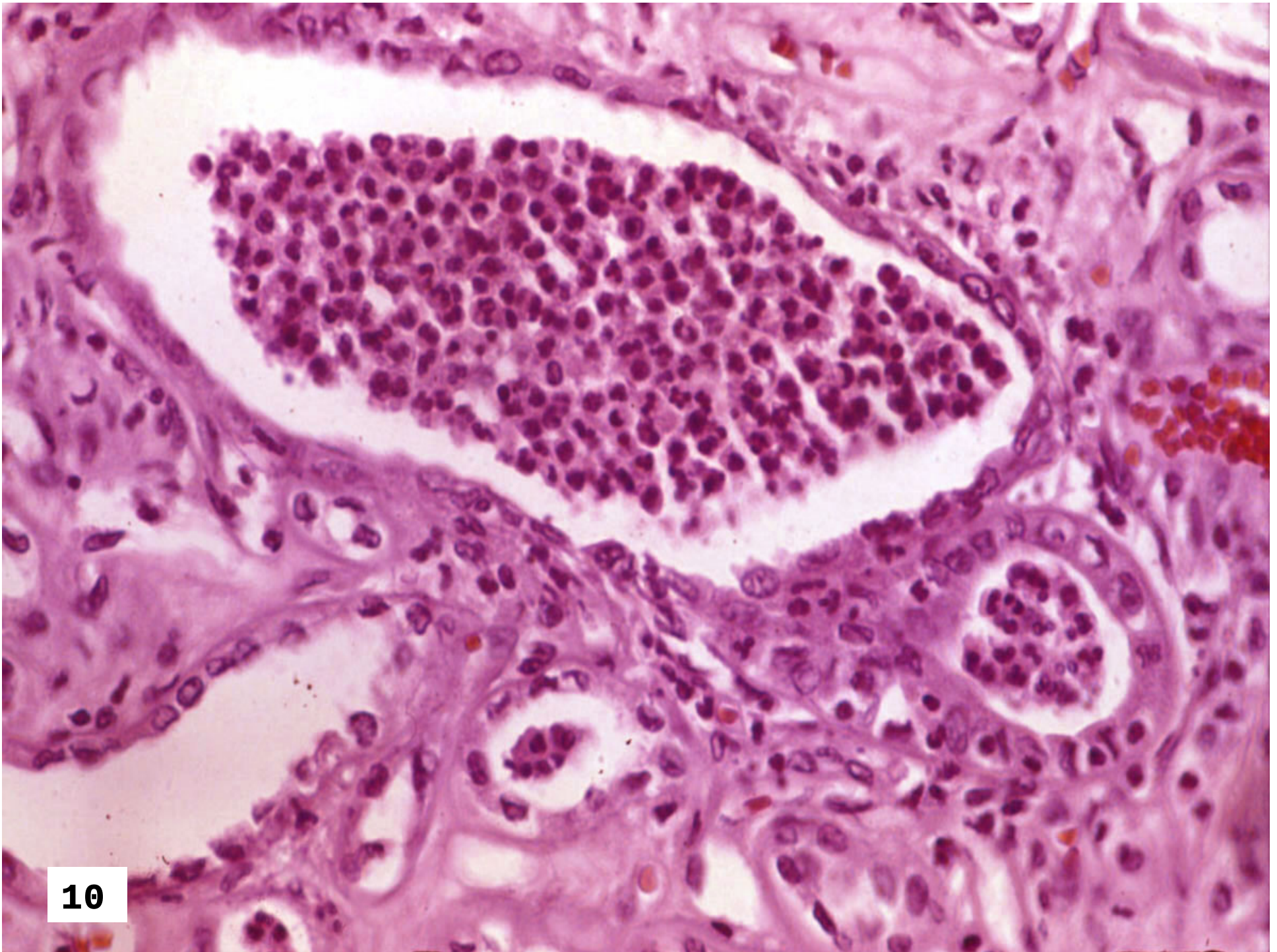

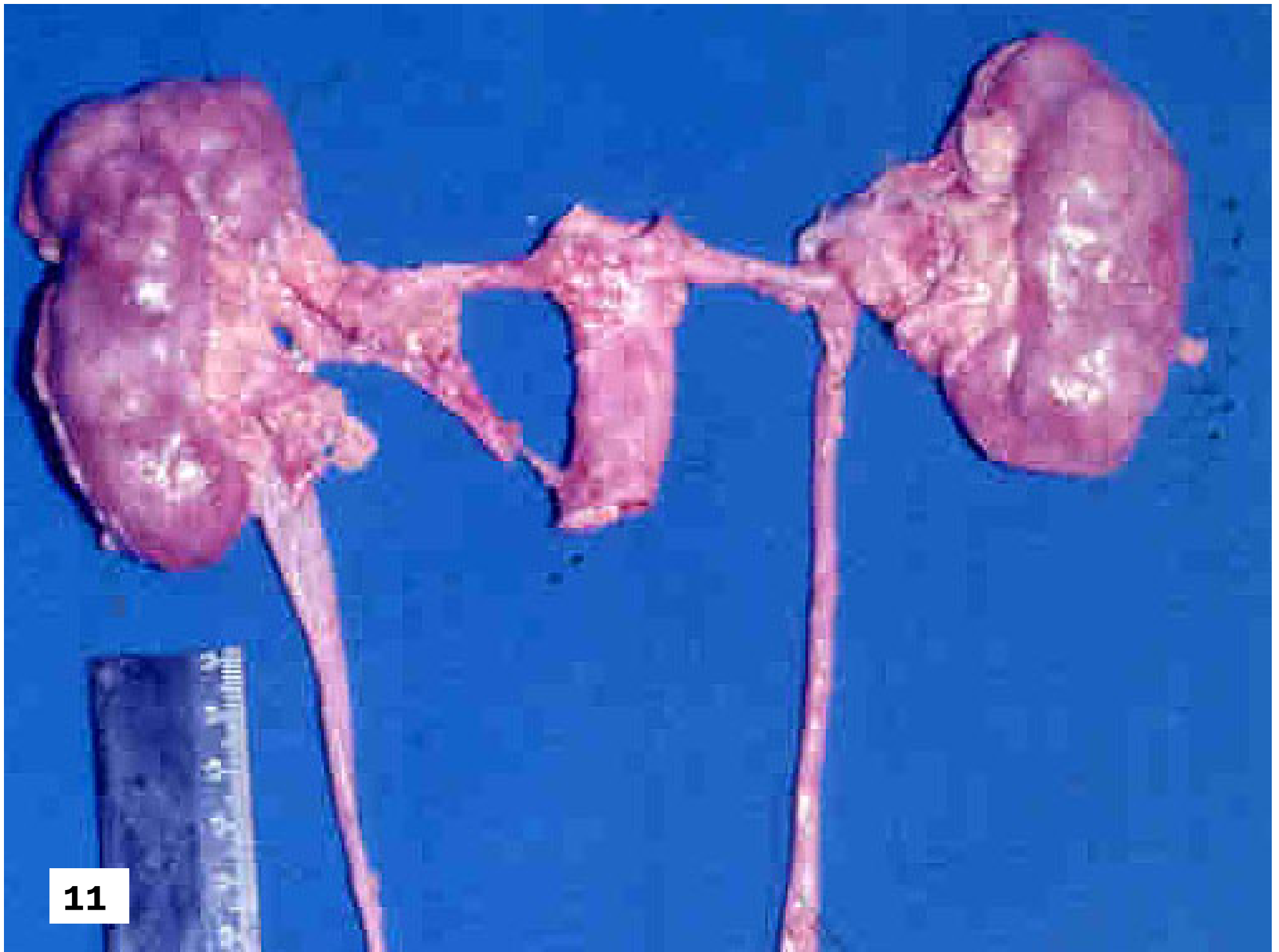

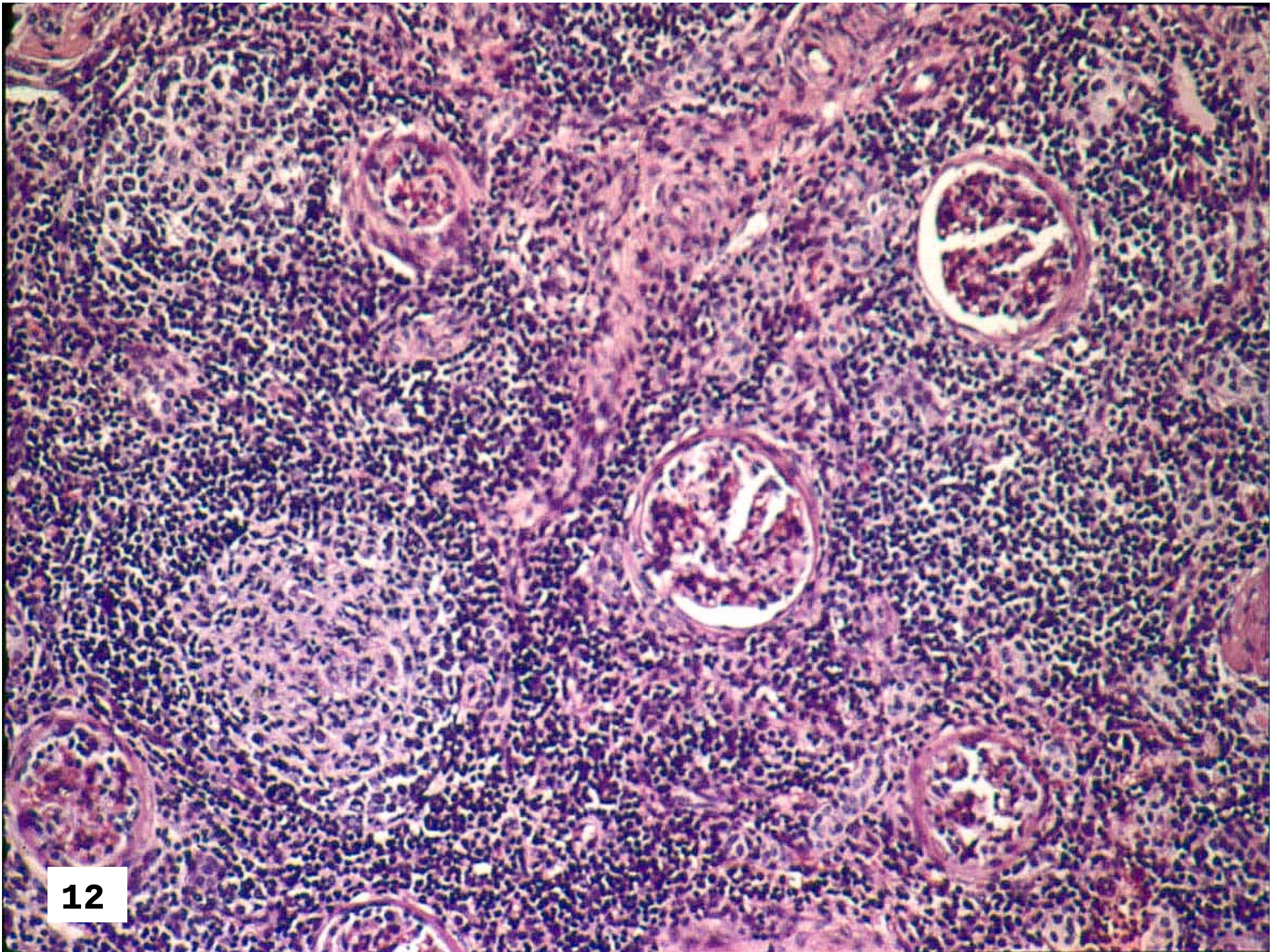

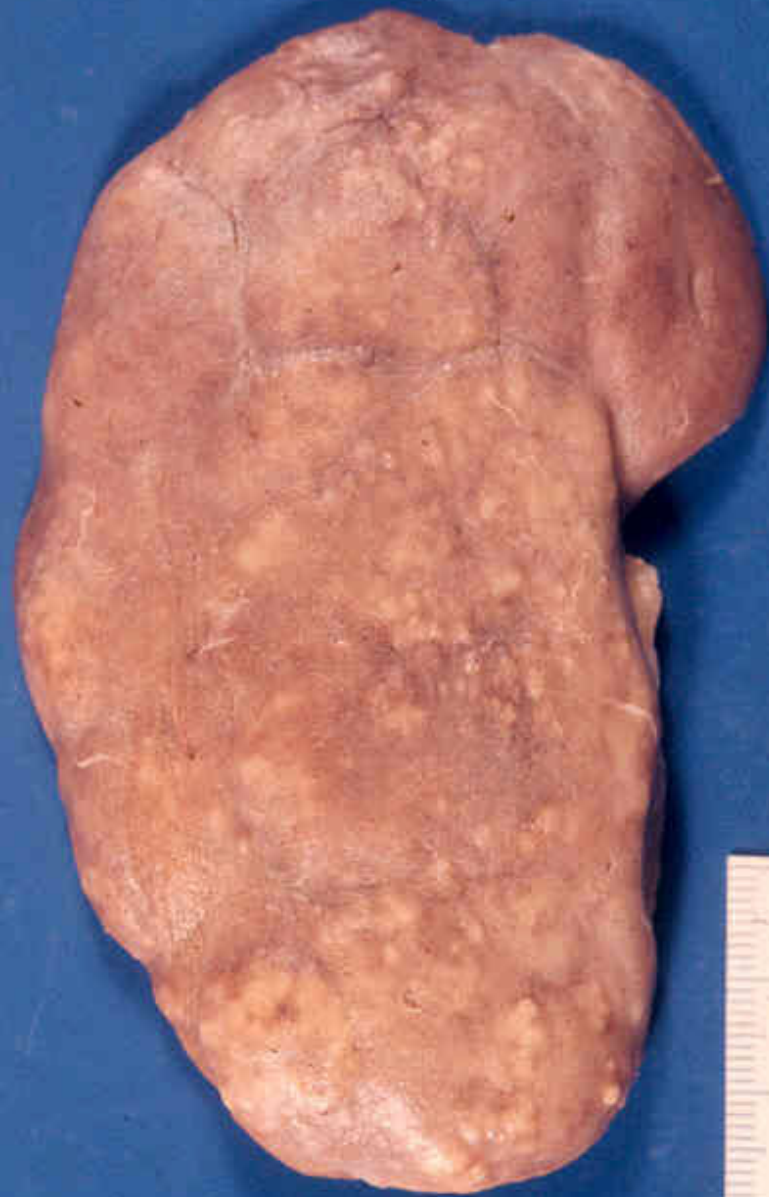

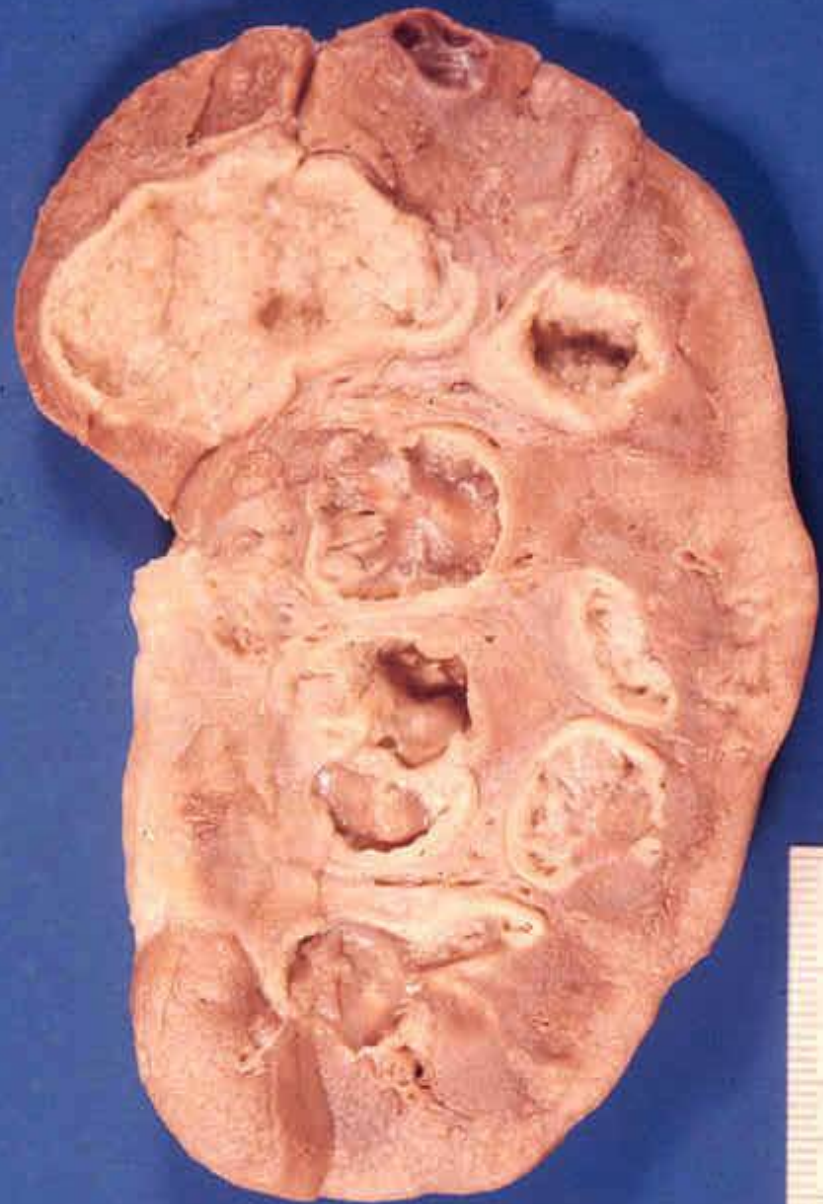

13

WWW.FISIOKINESITERAPIA.BIZ

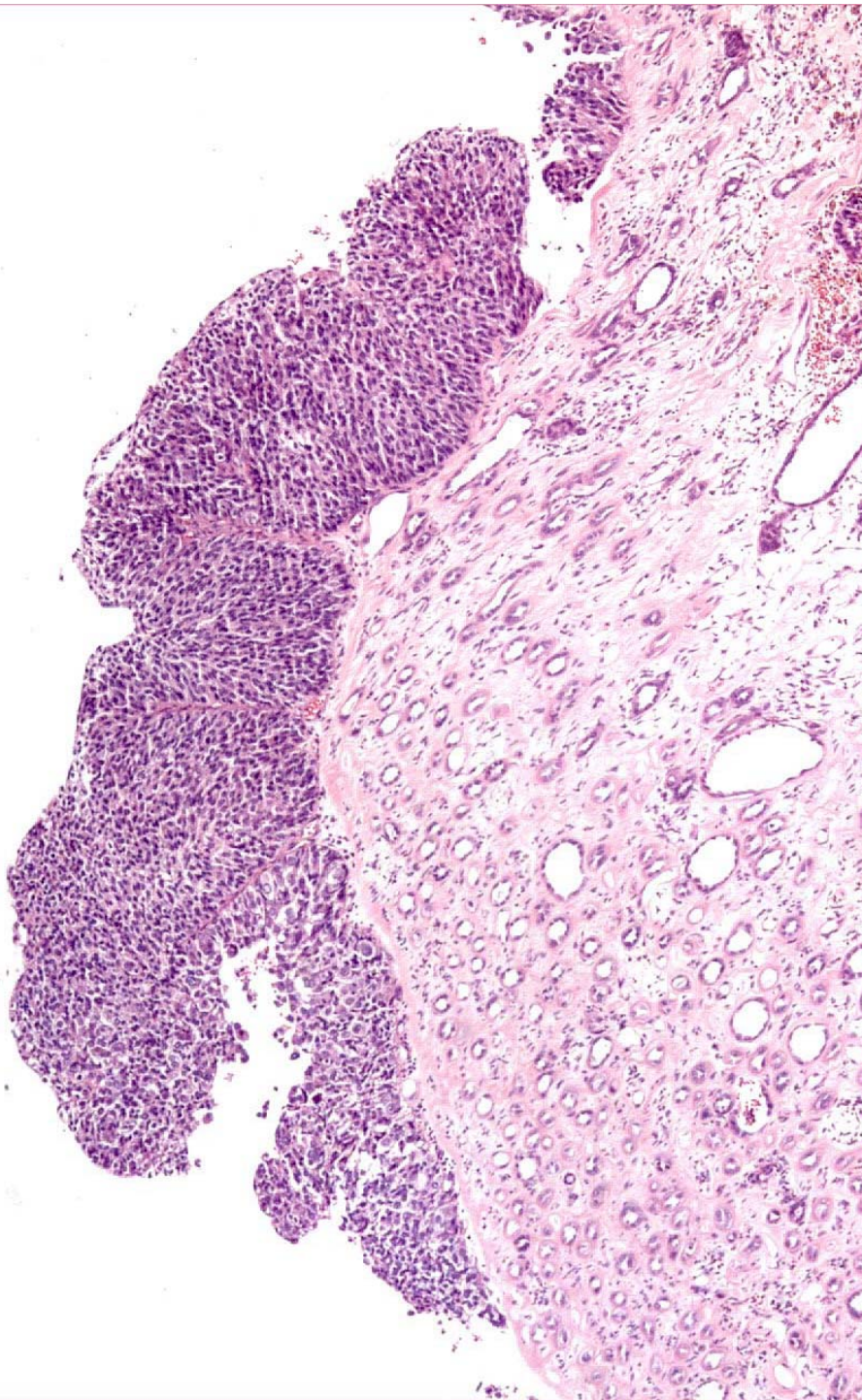

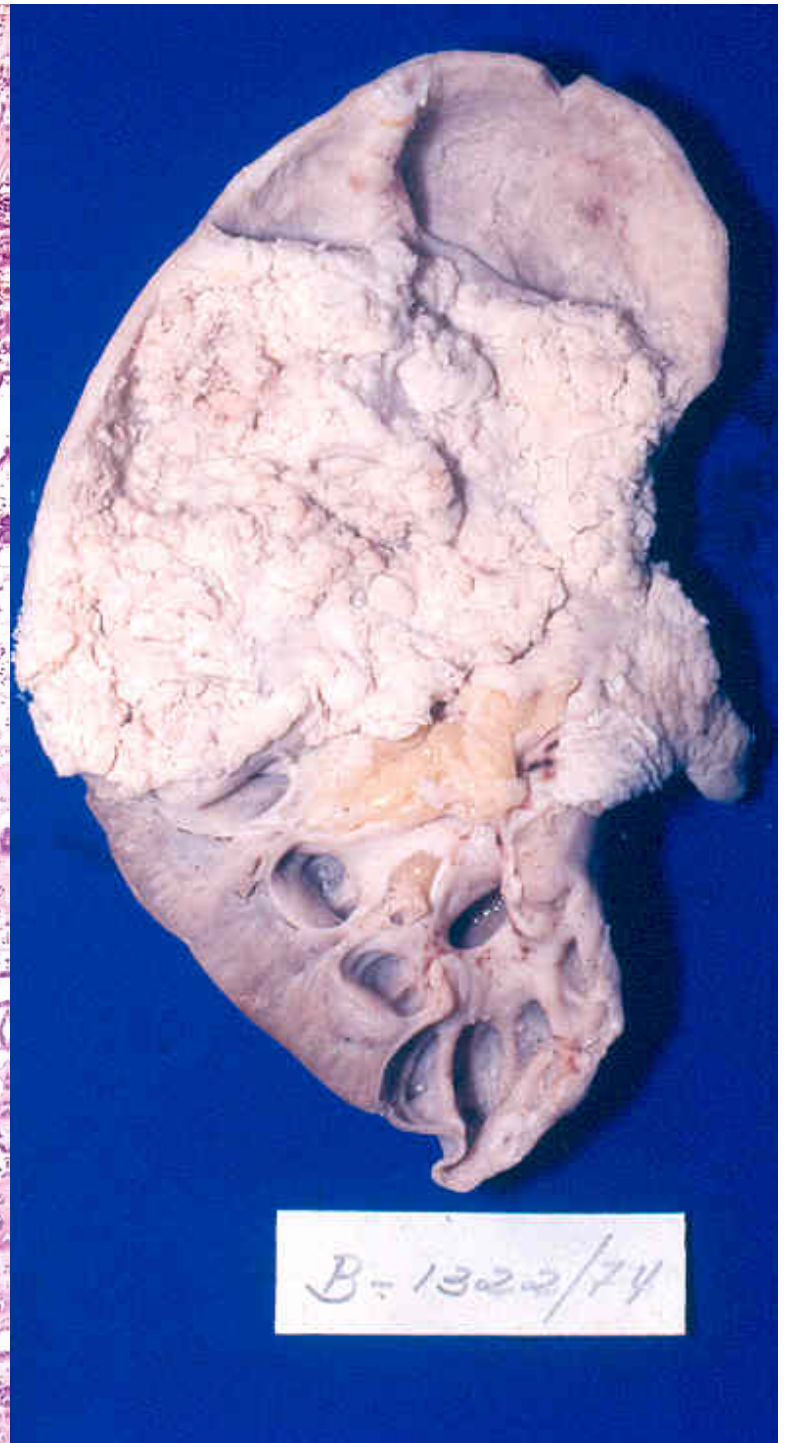

B-1322/74

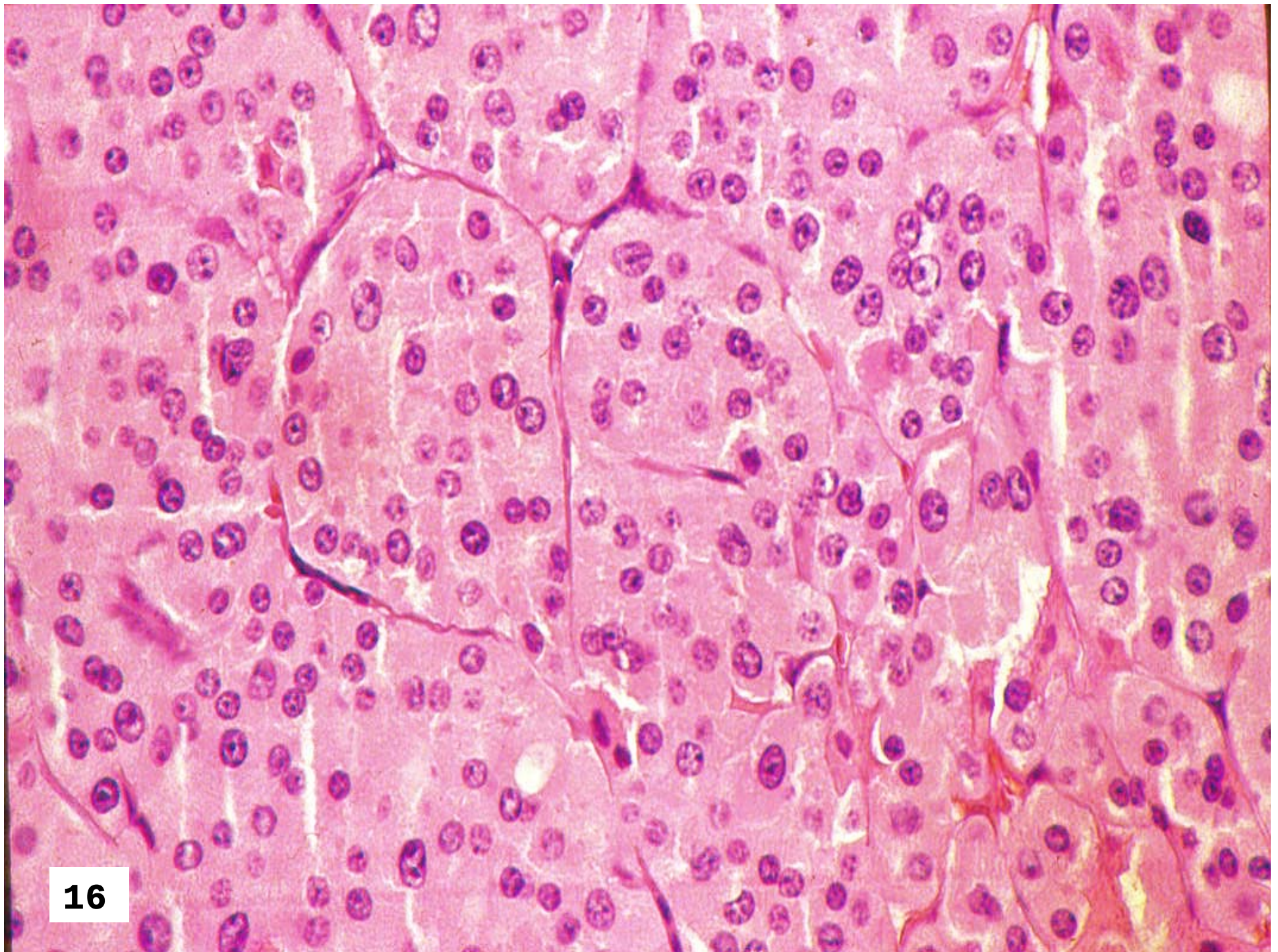

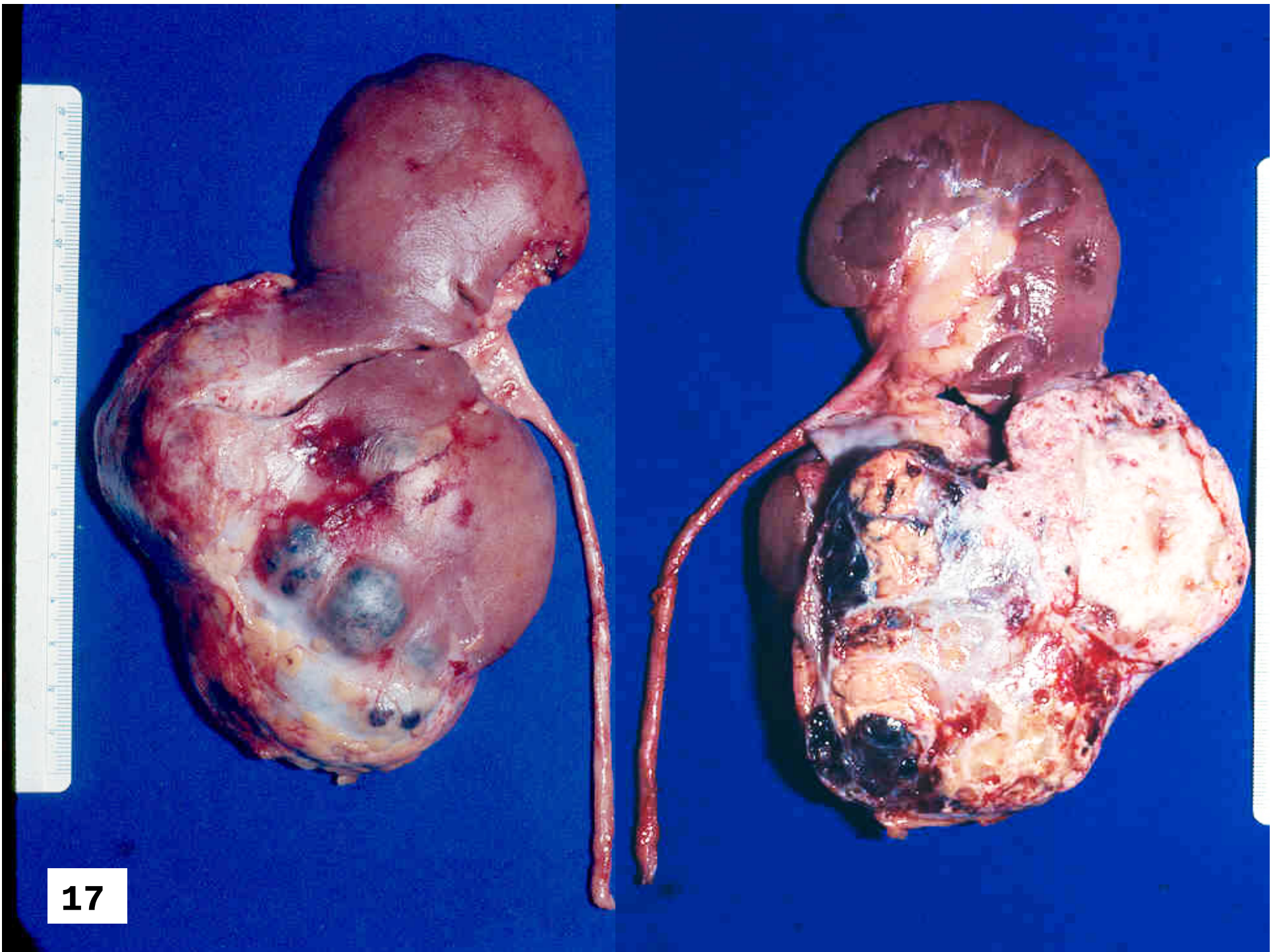

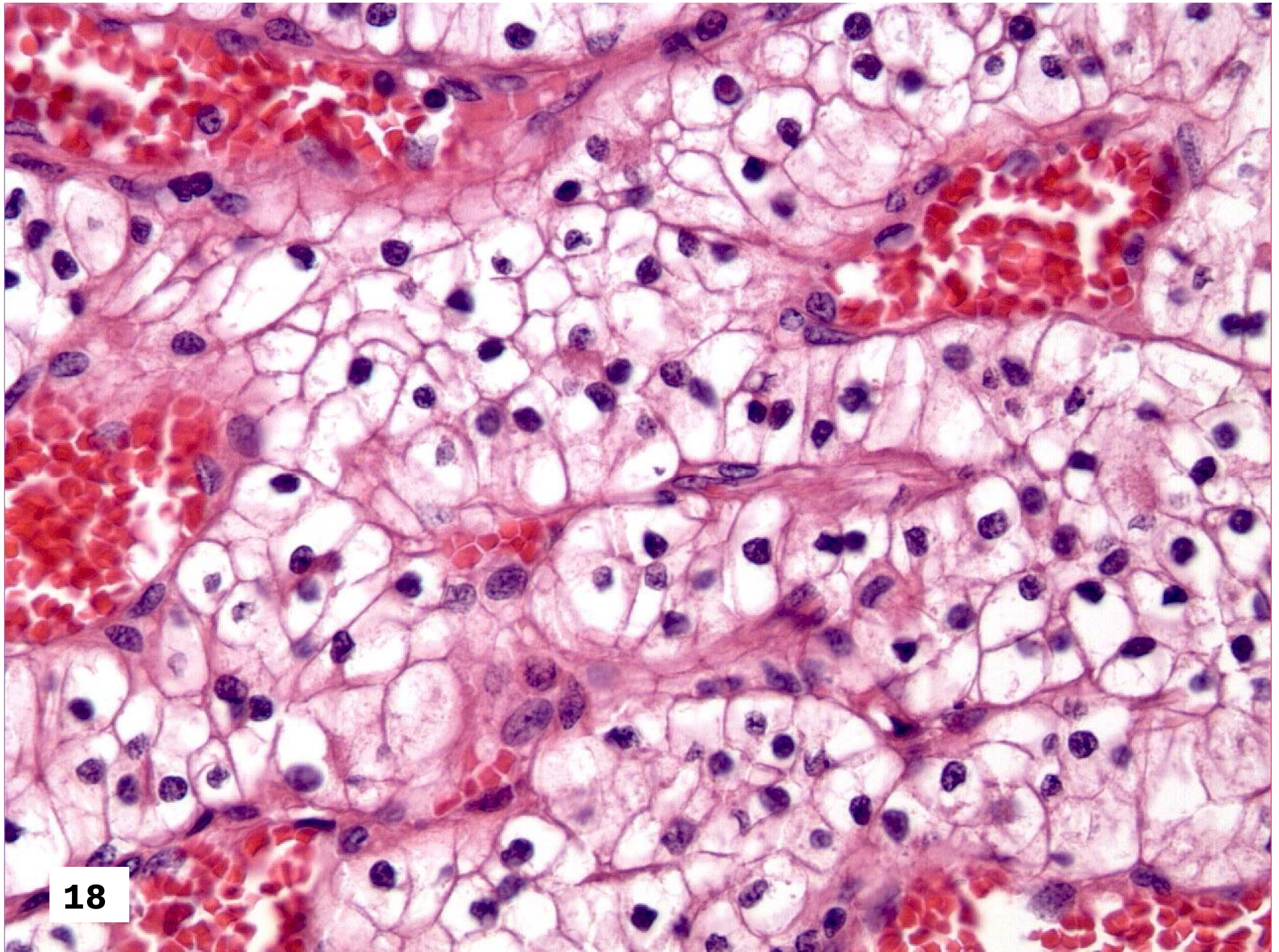

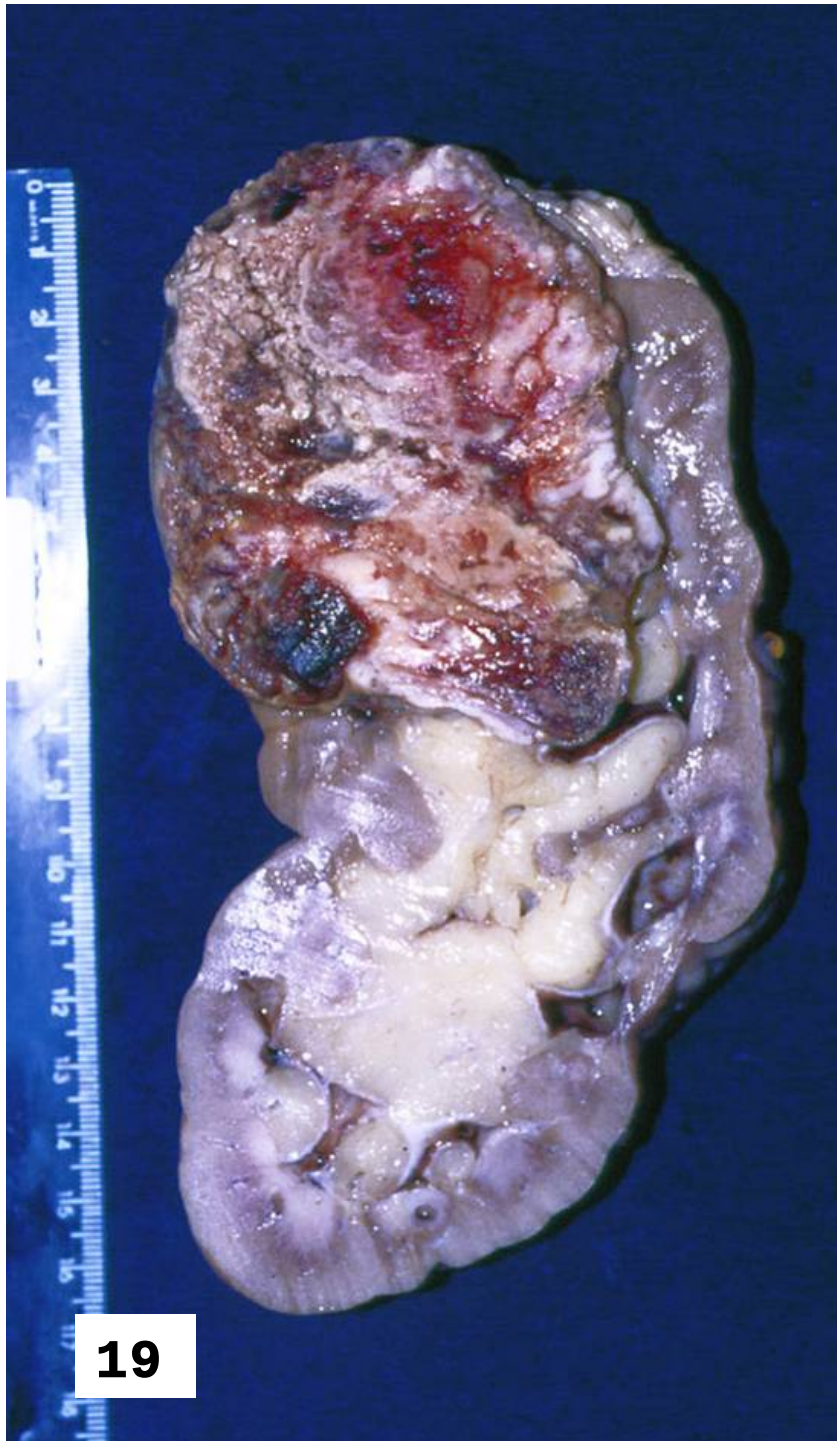

19

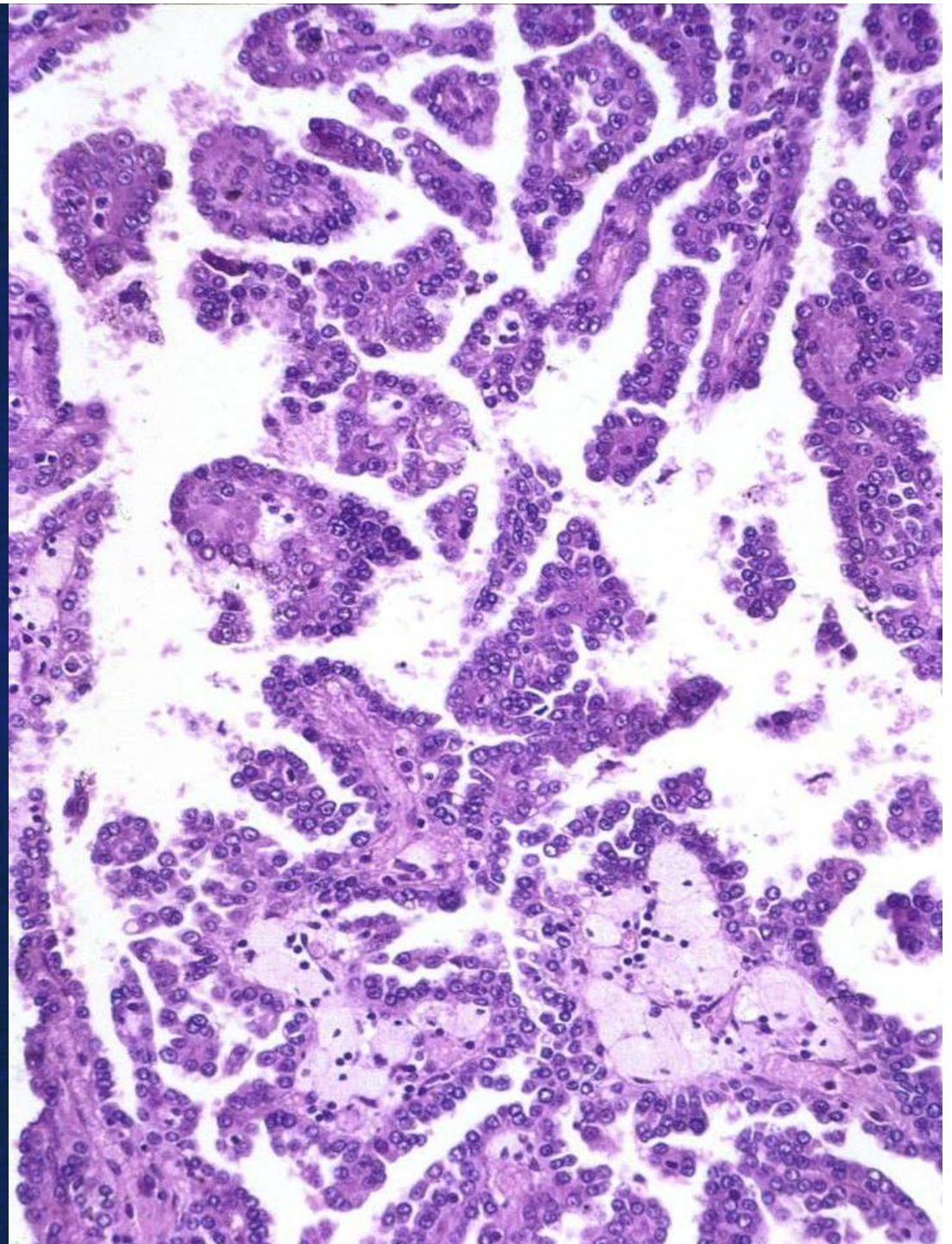

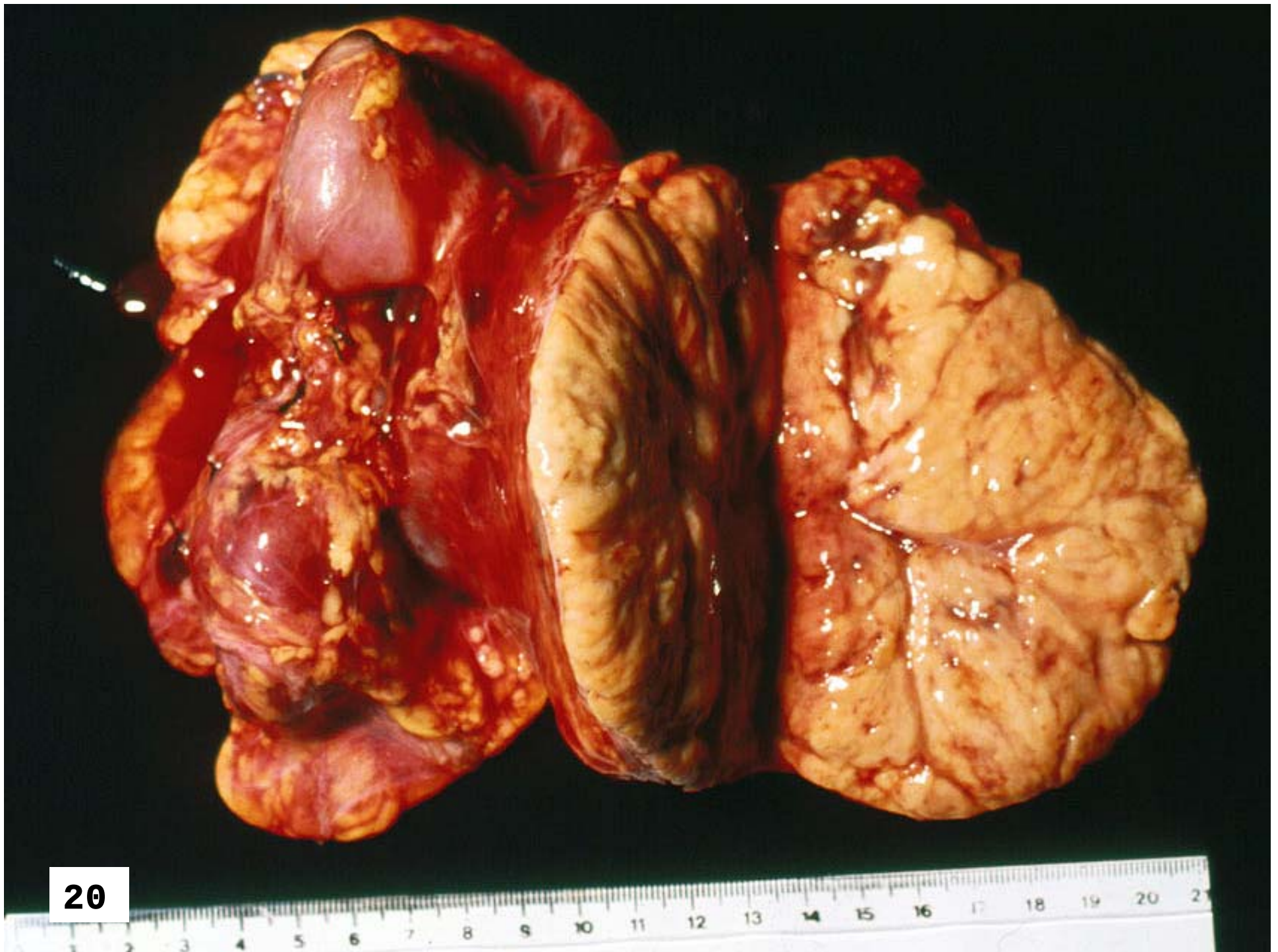

20



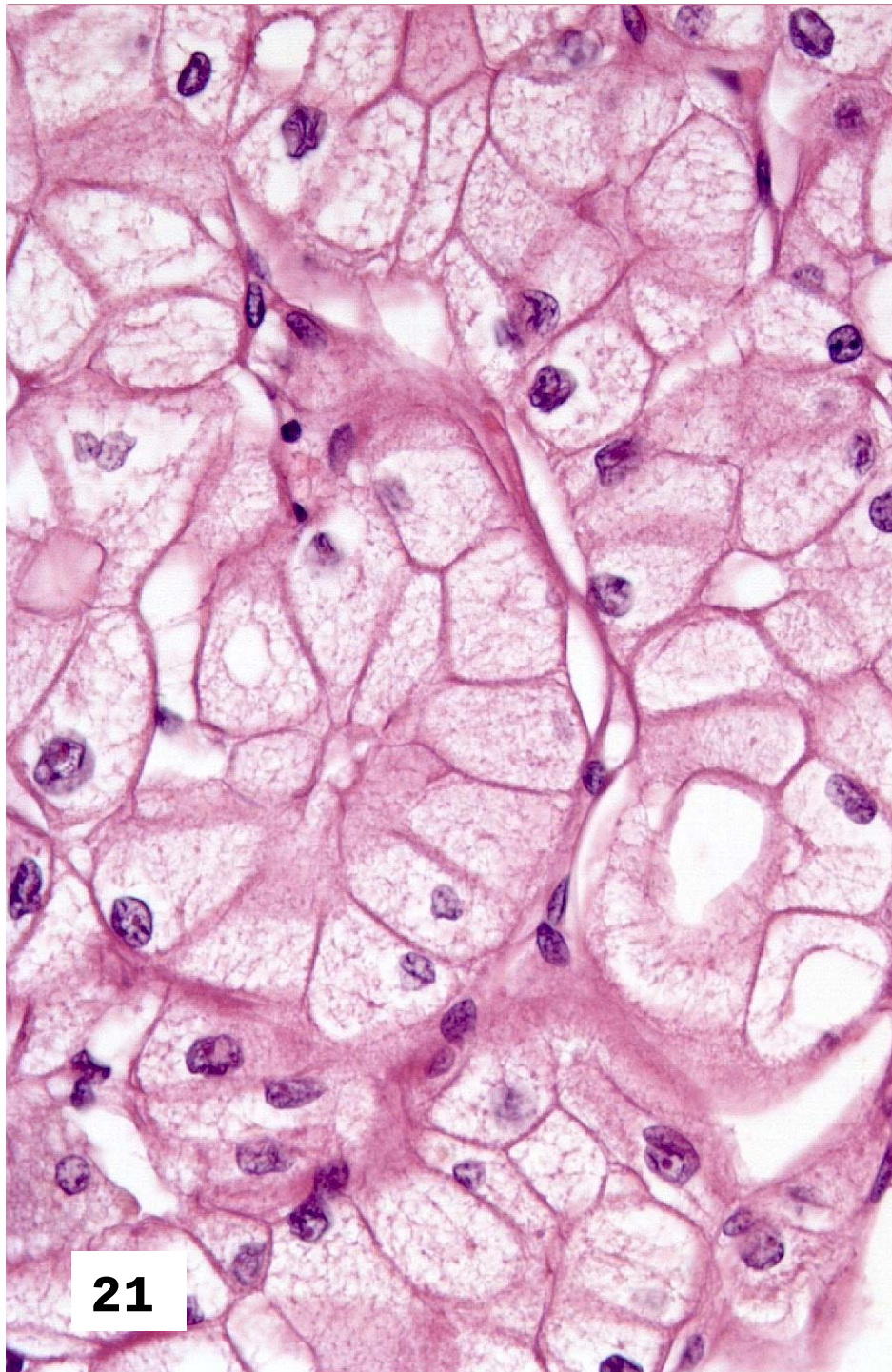

21

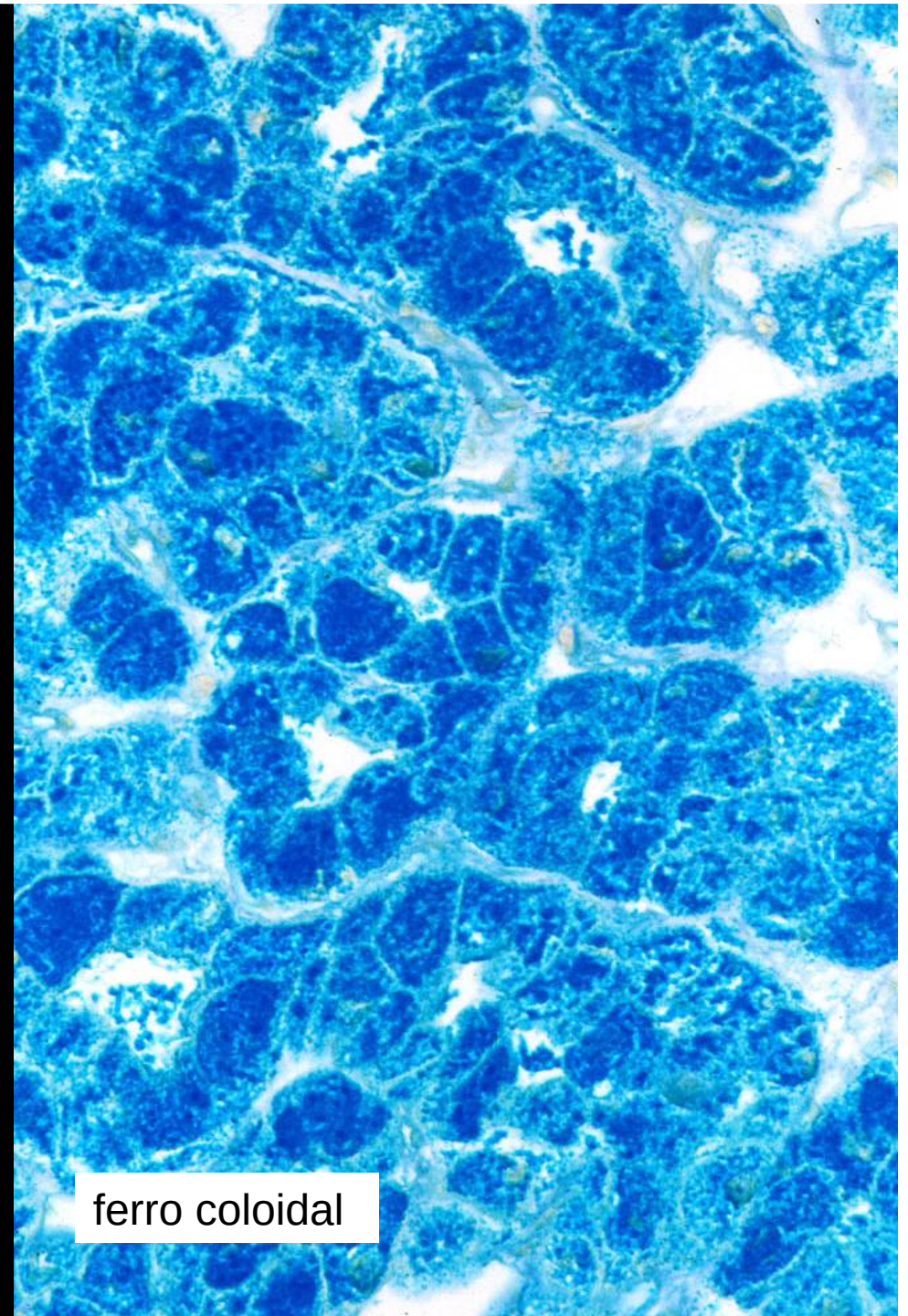

ferro coloidal

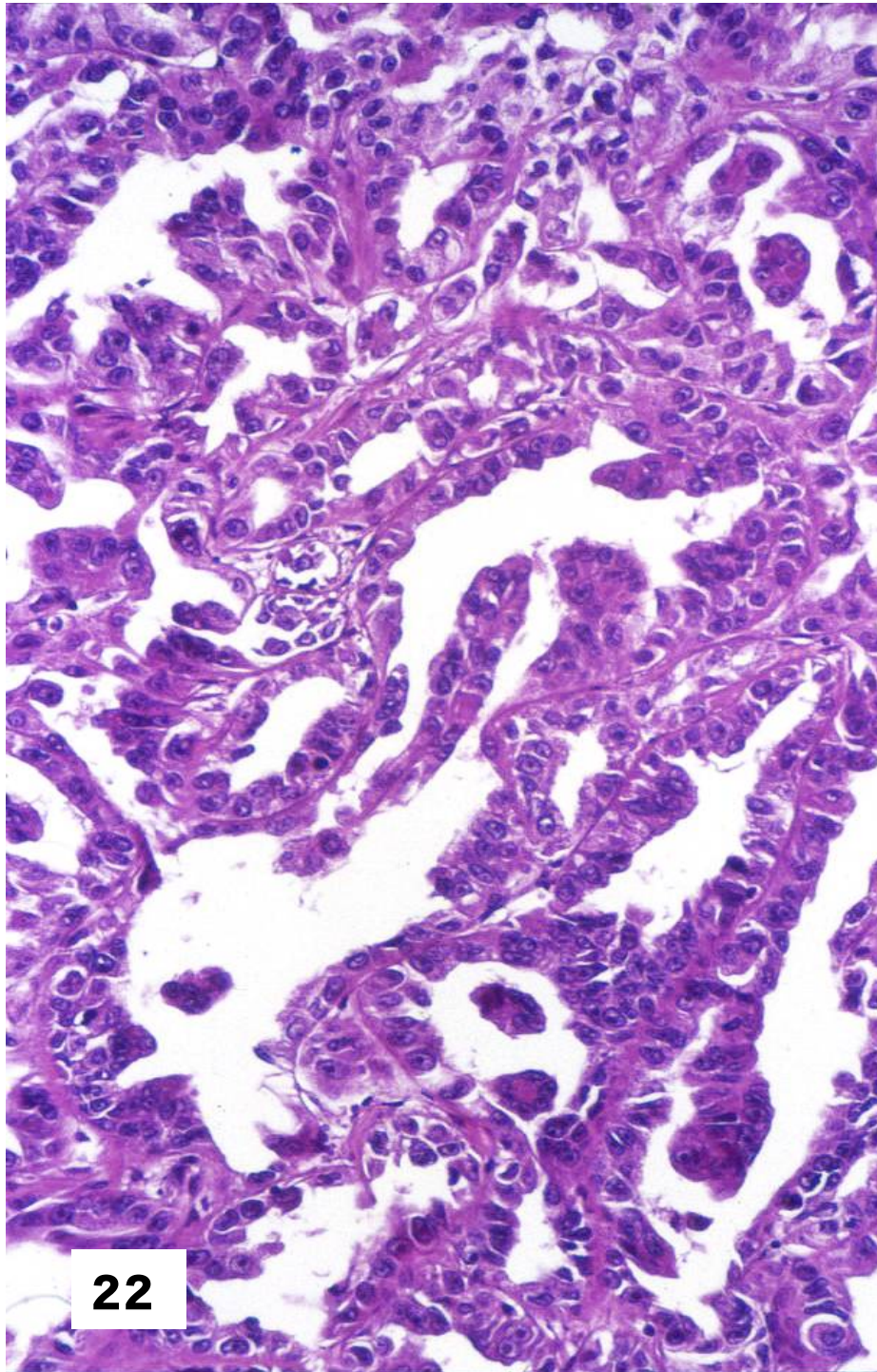

22



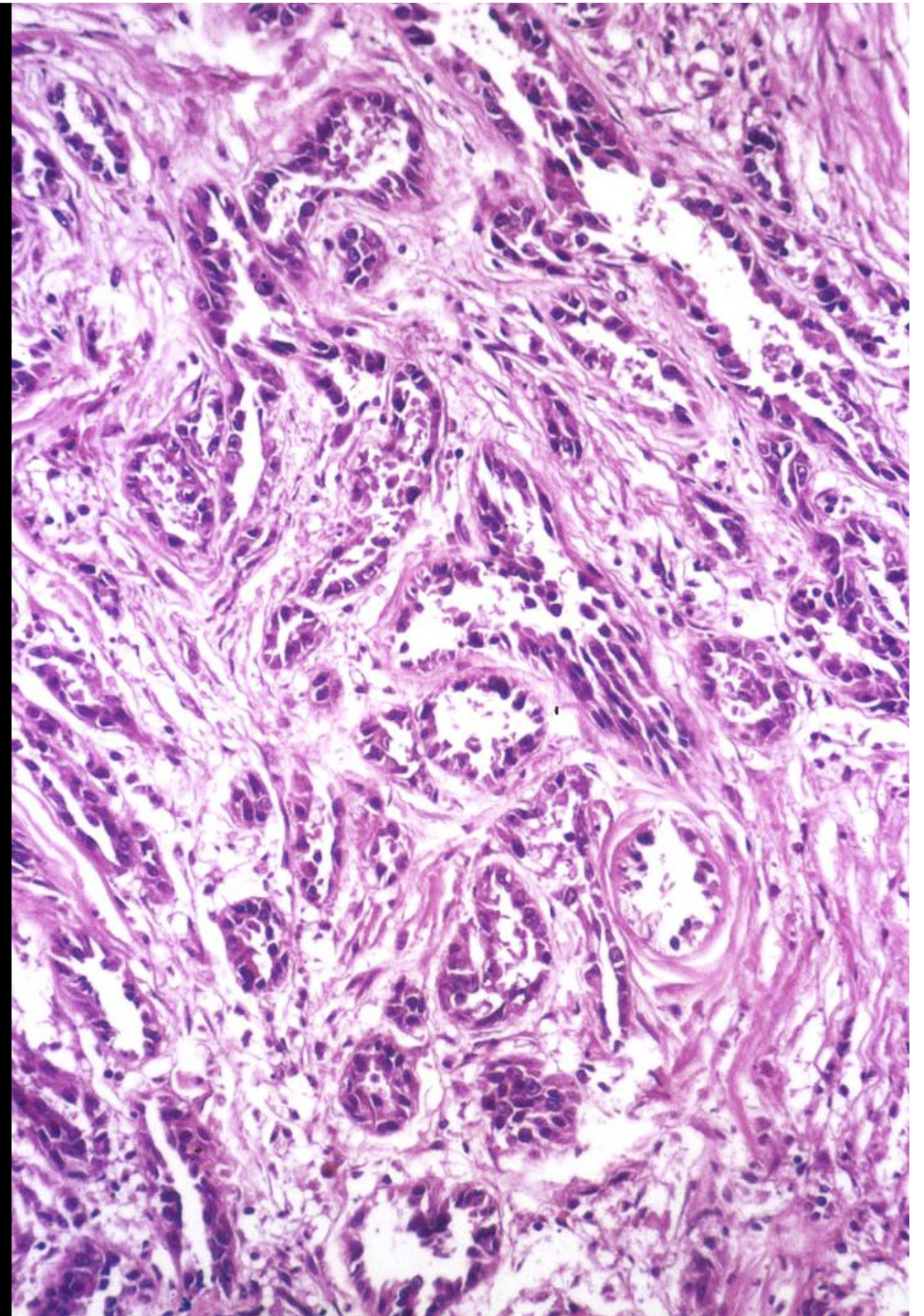

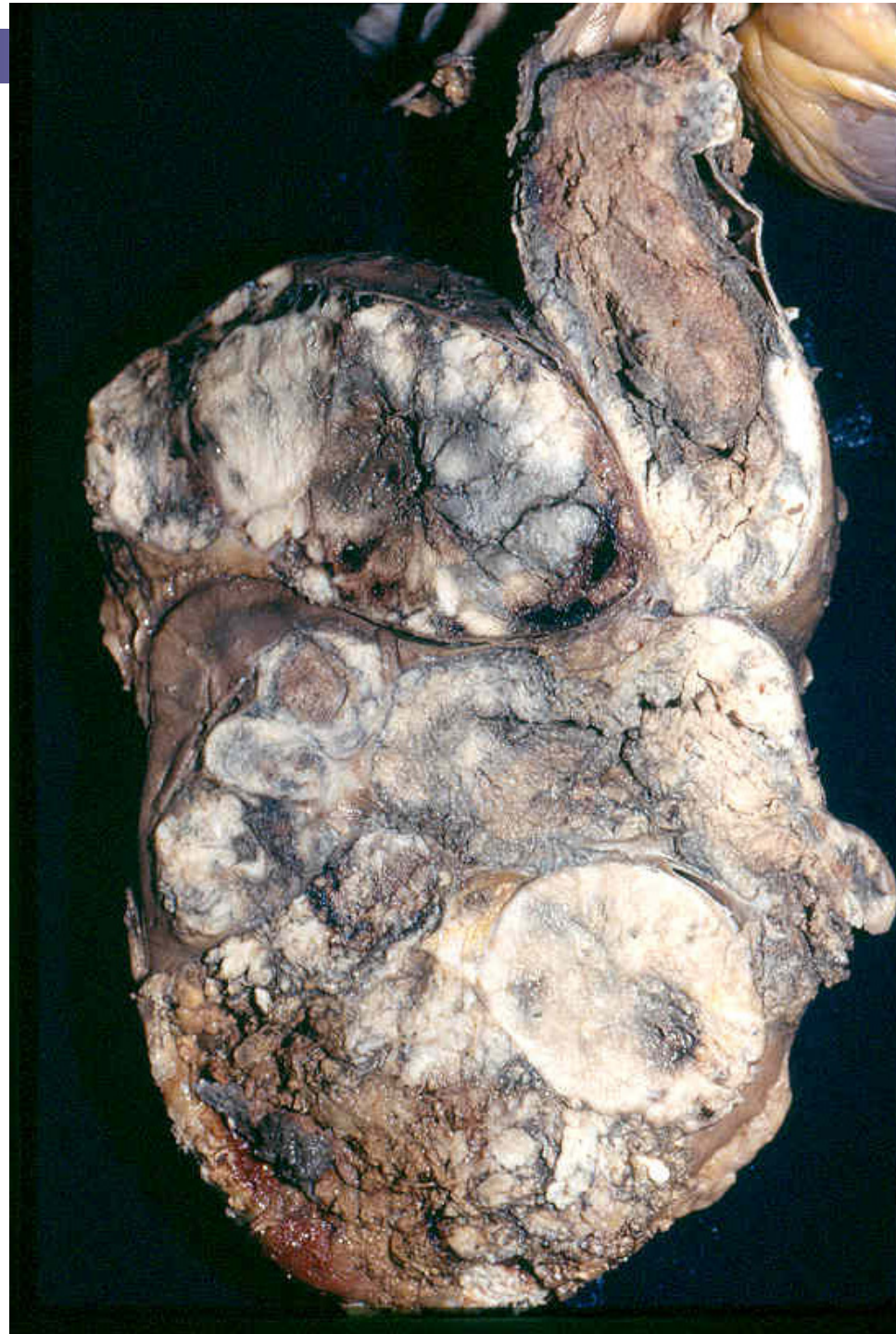

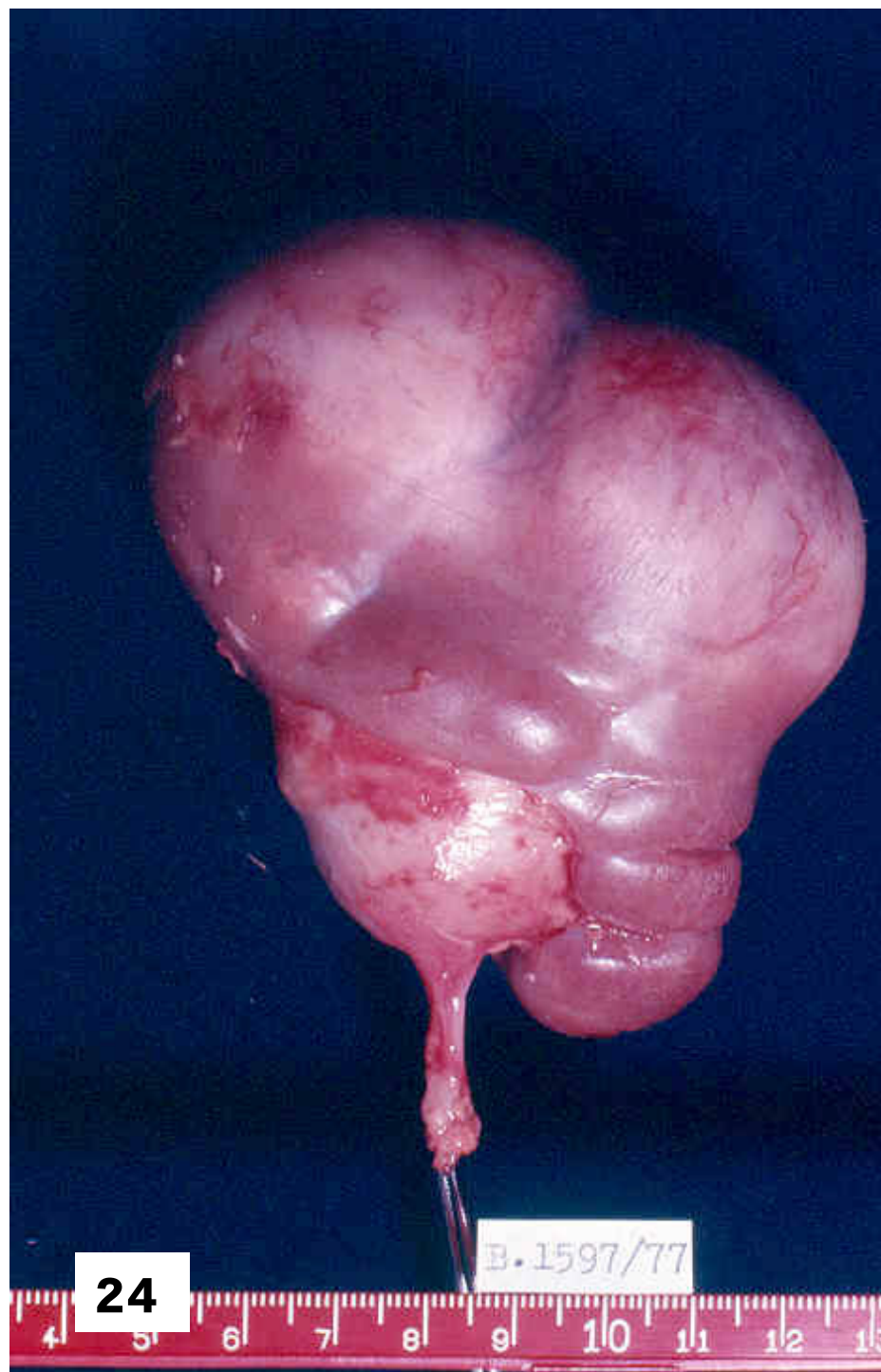

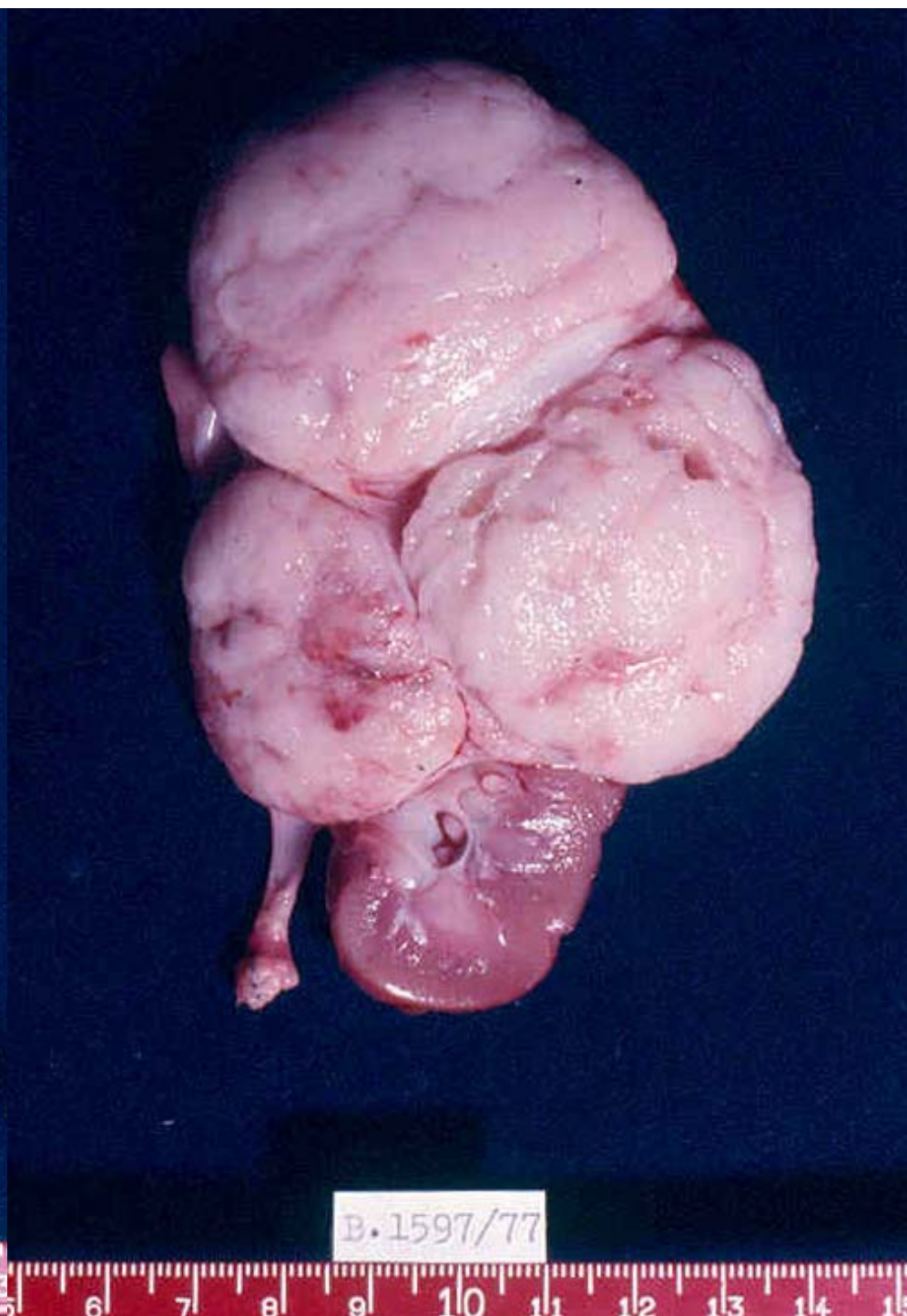

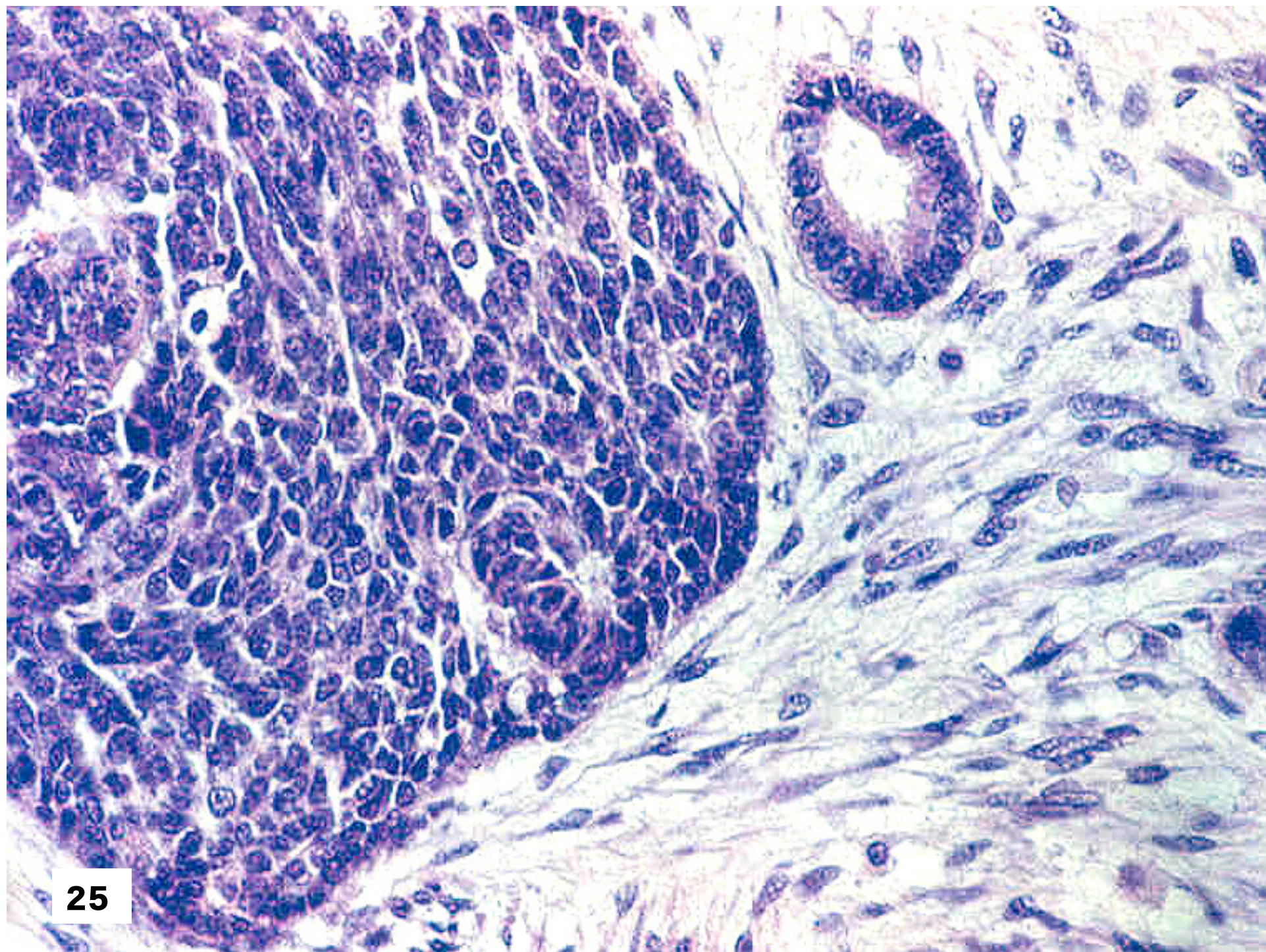

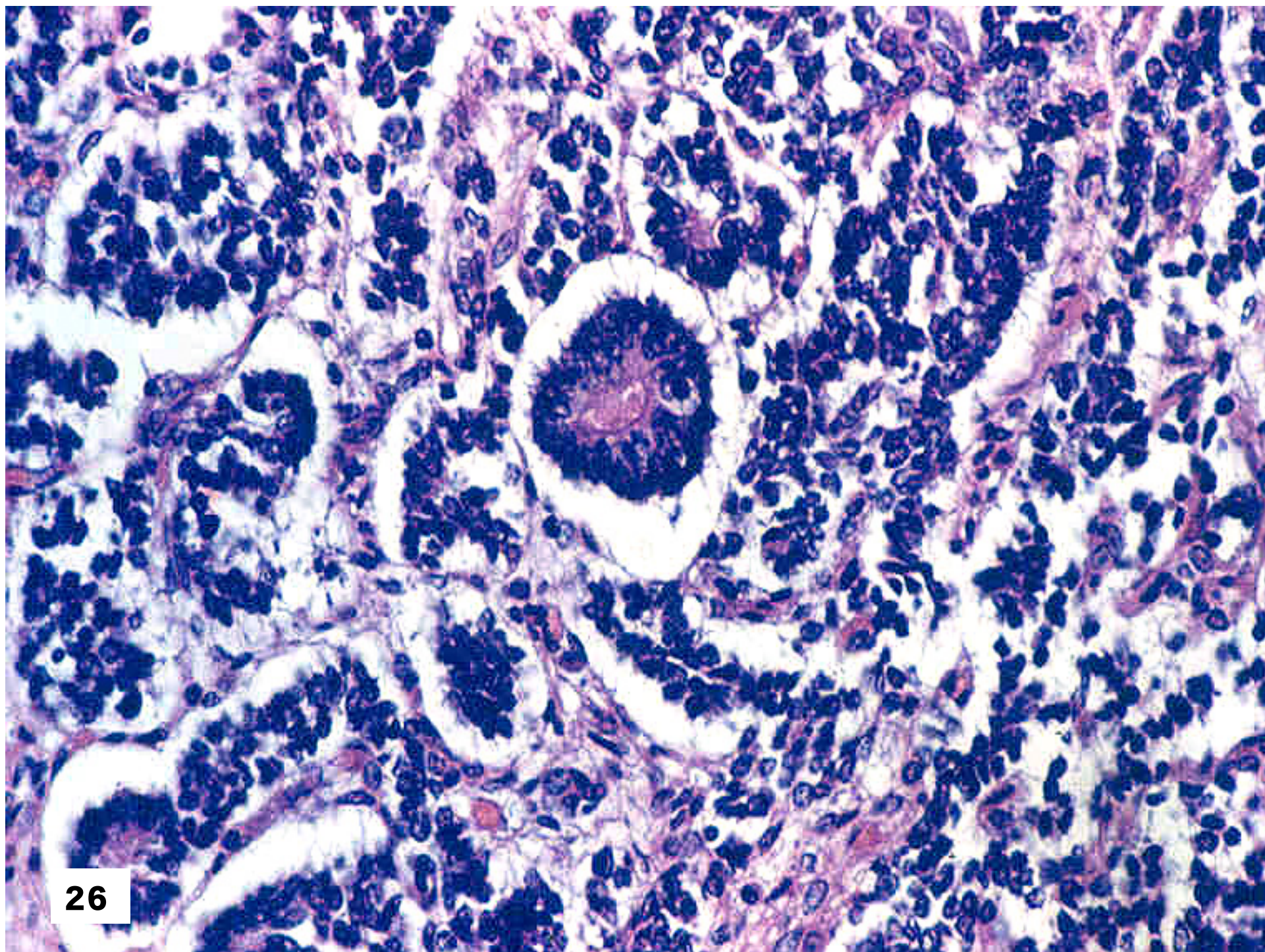

27

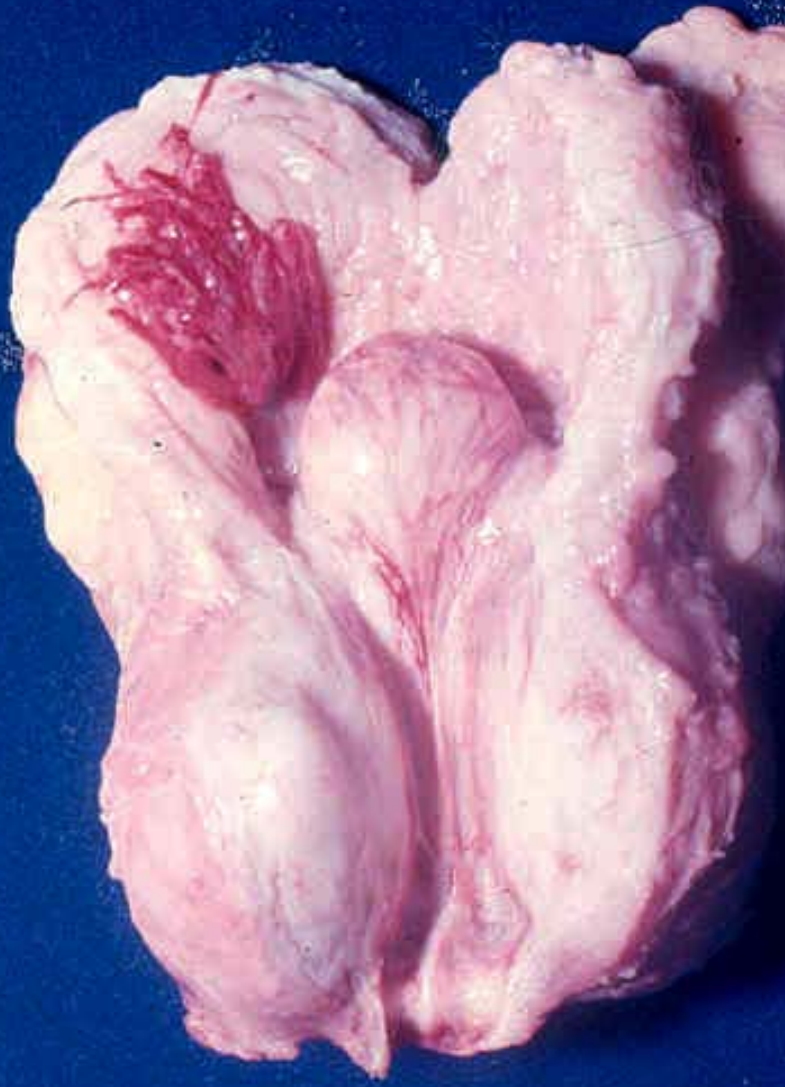

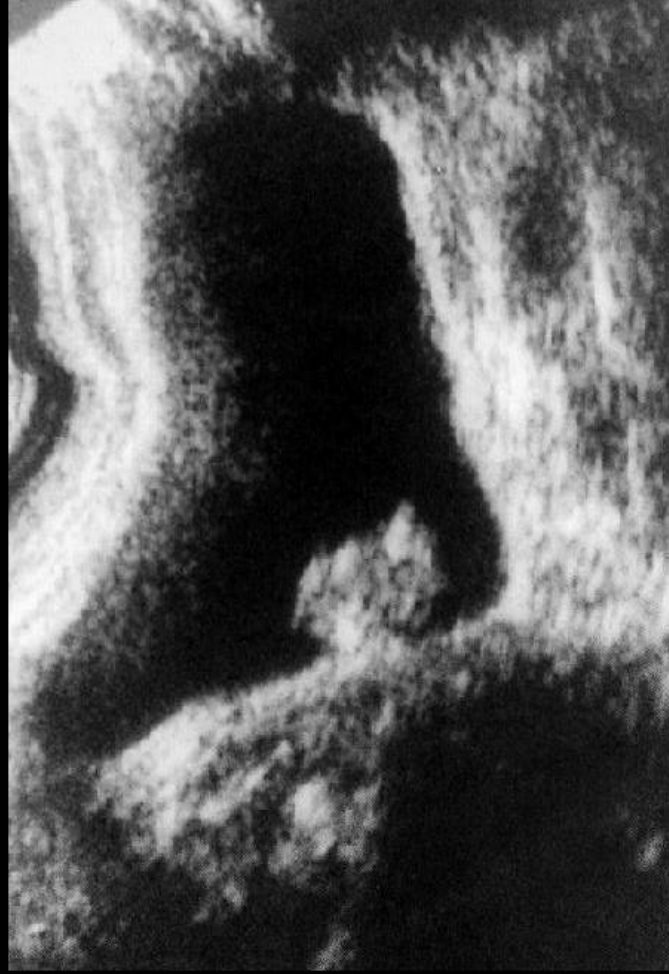

CA urotelial papilifero VESICAL-pTa

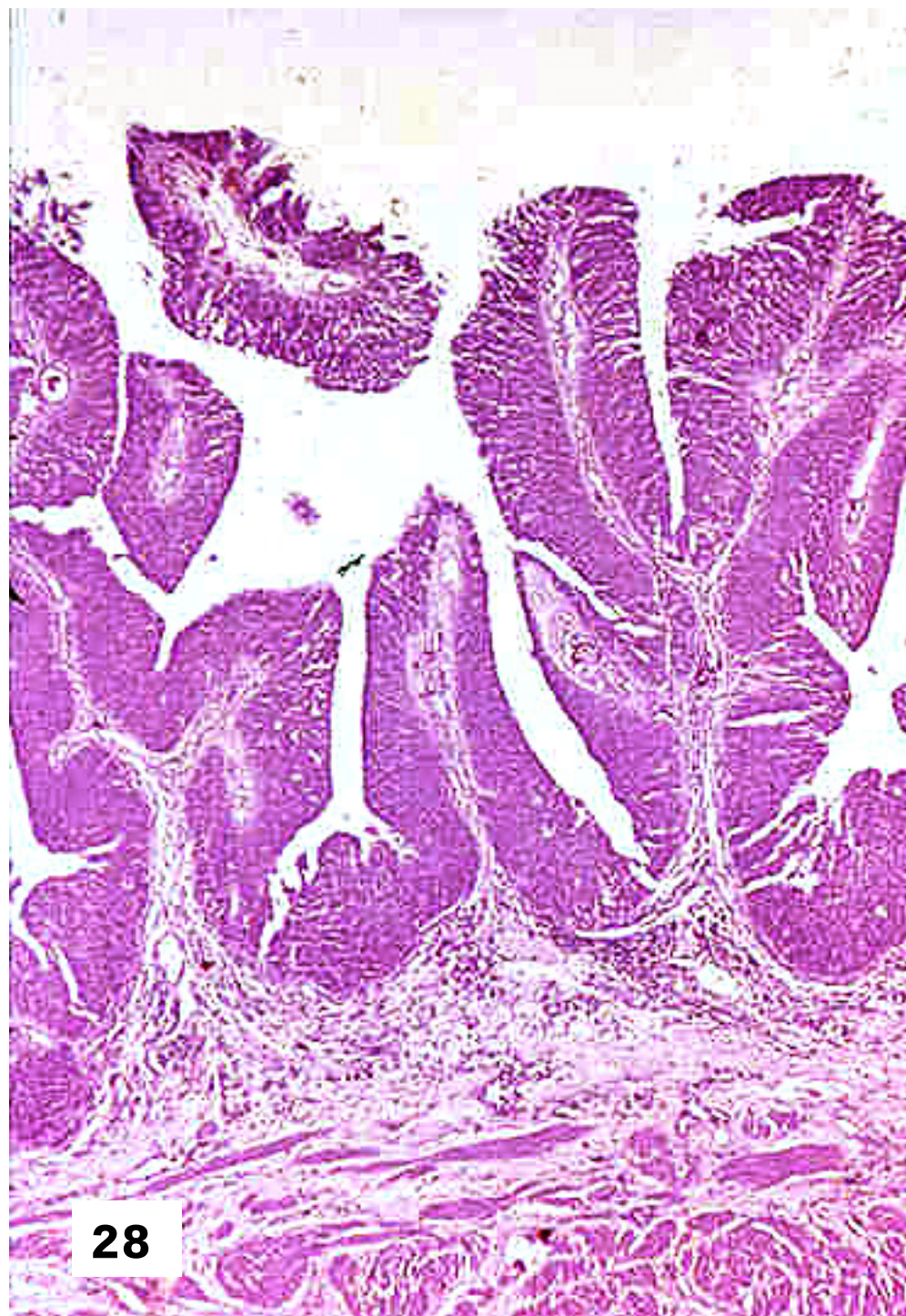

28

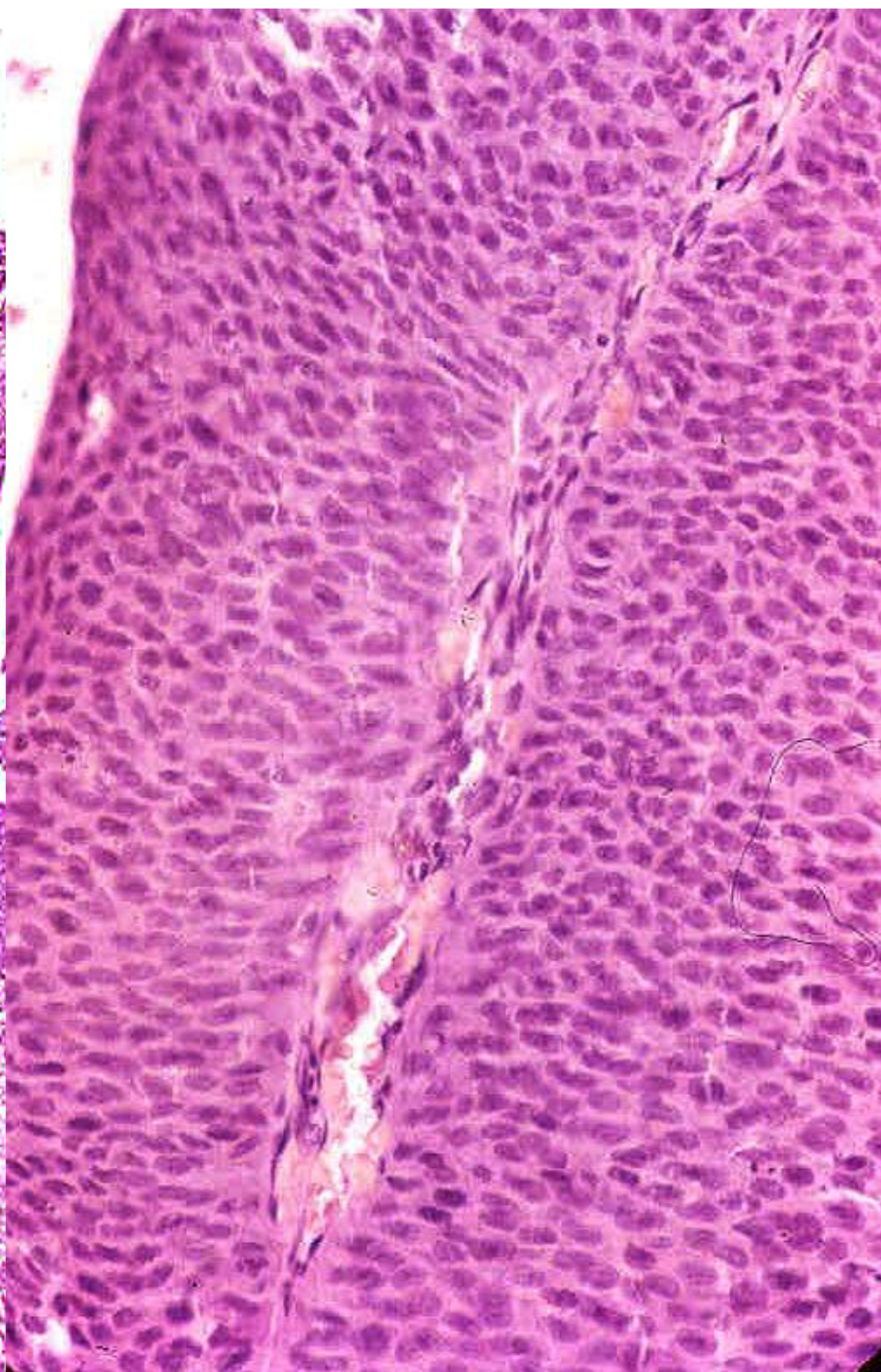

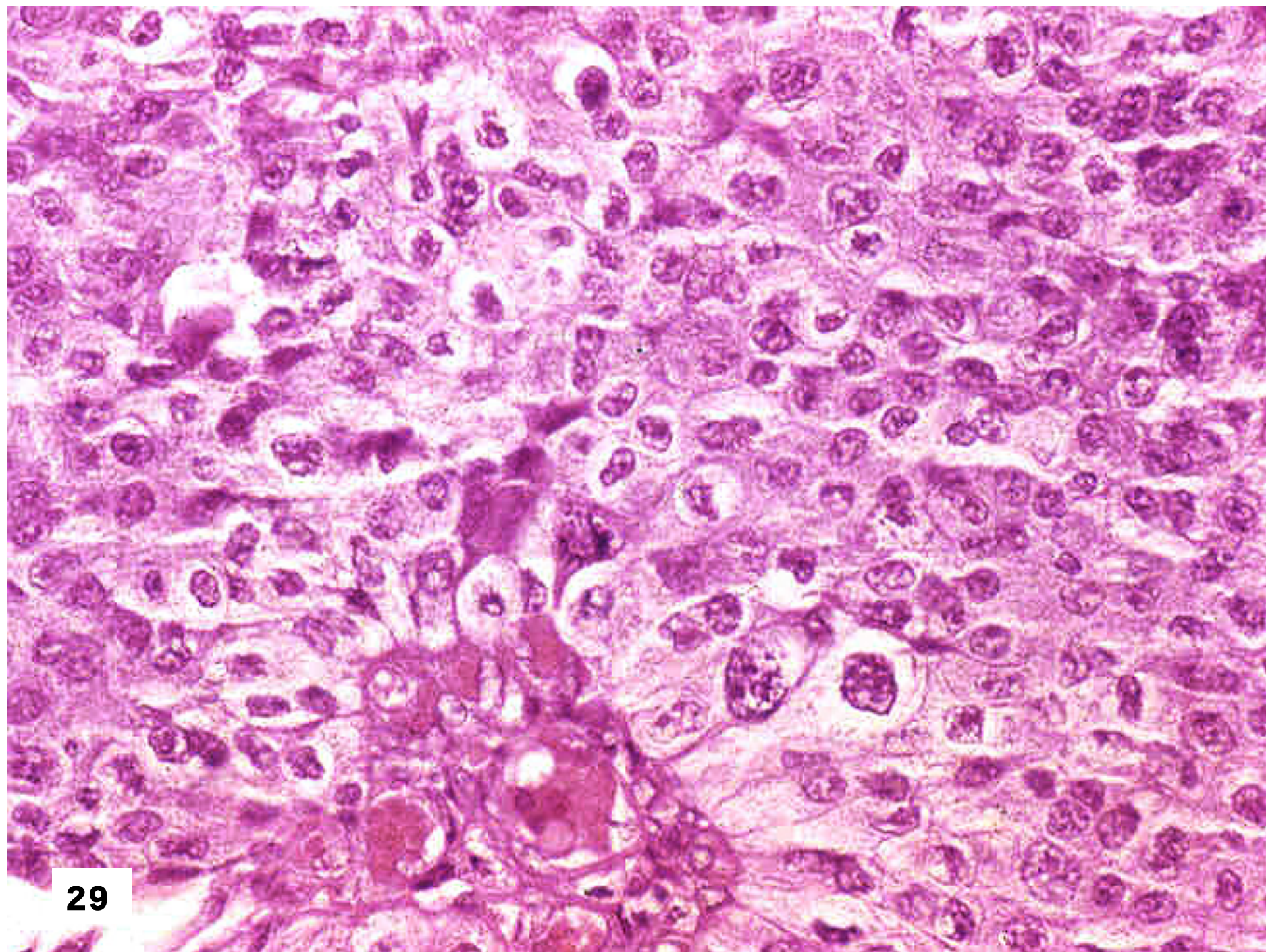



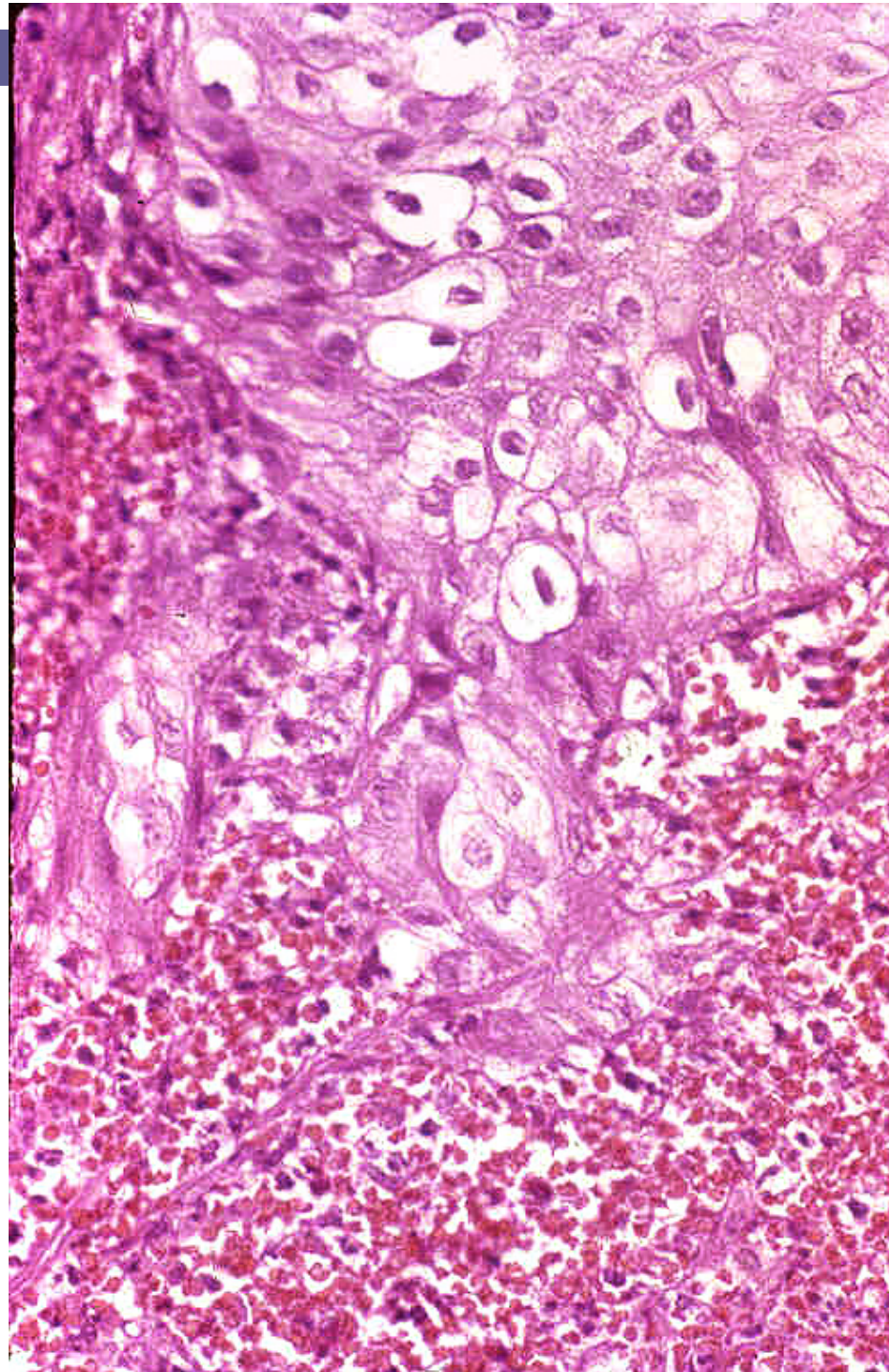

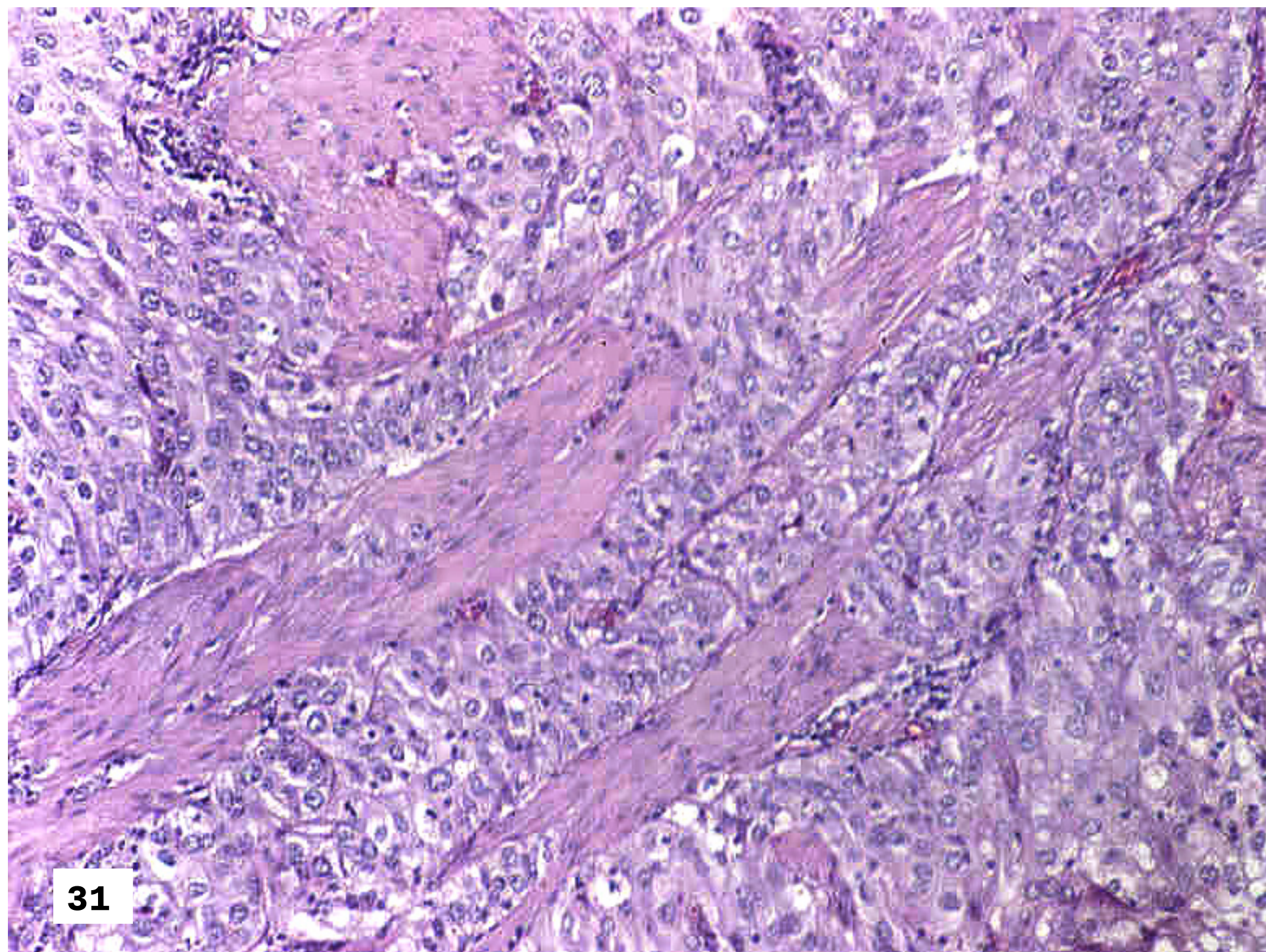

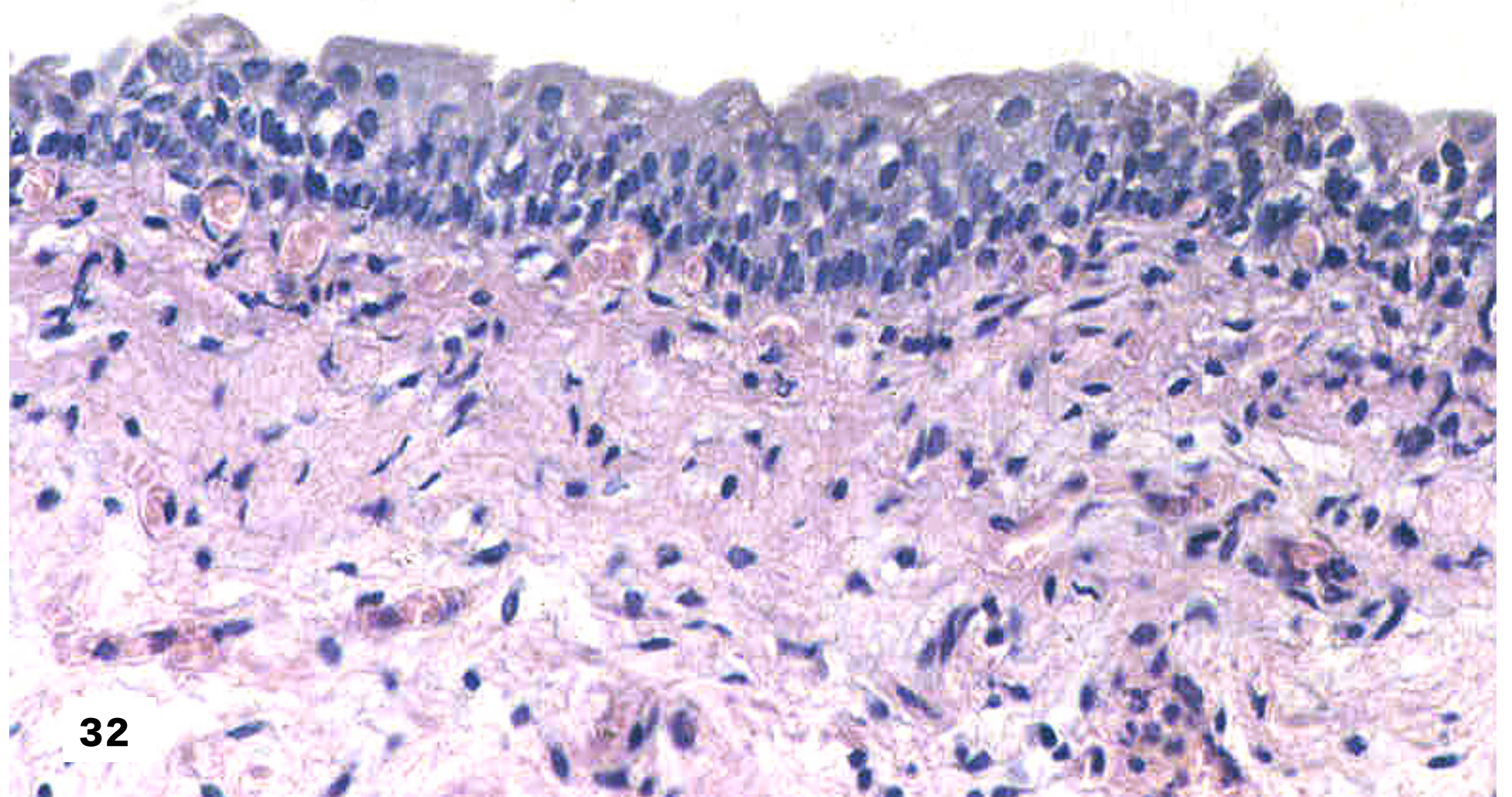

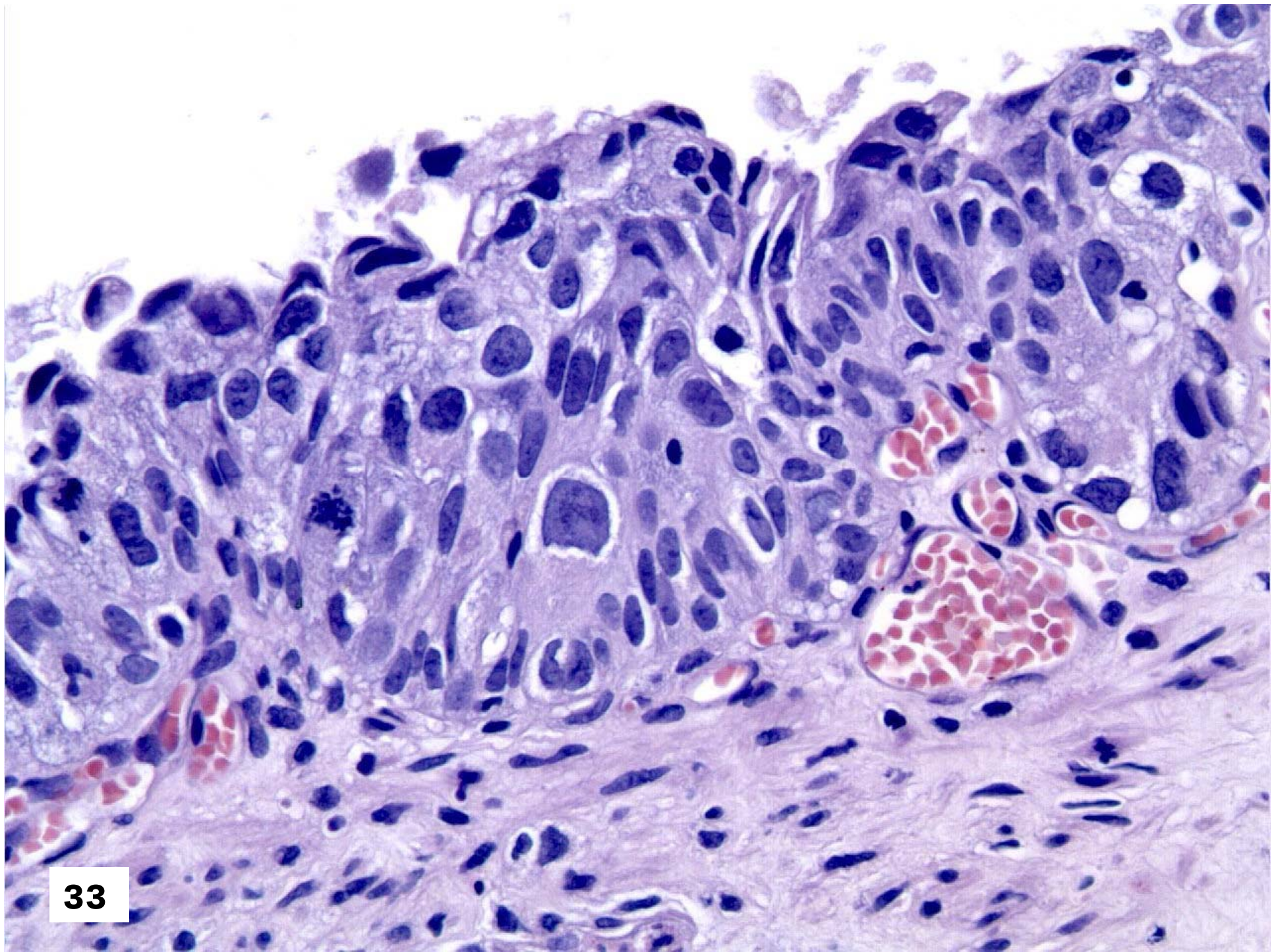

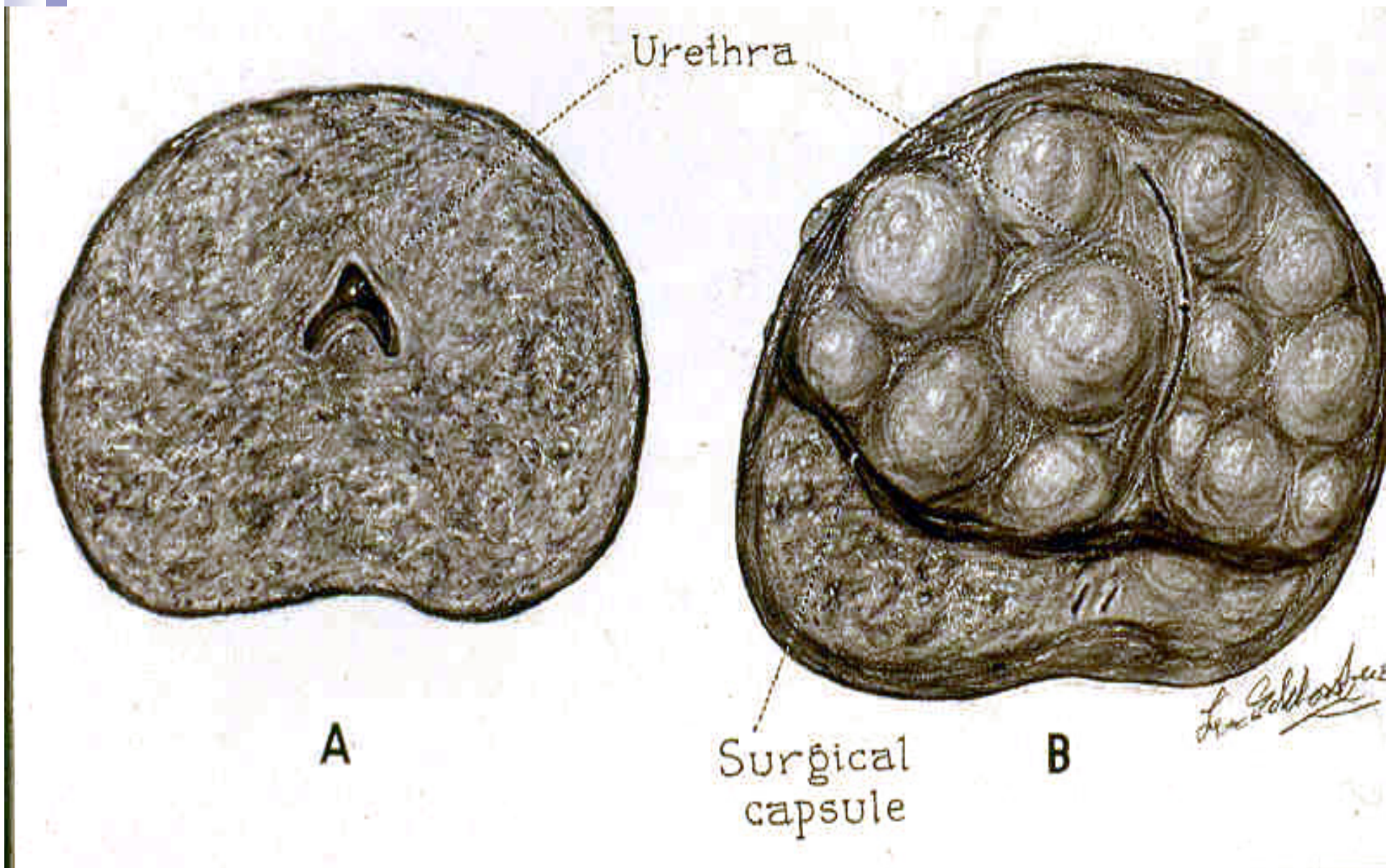

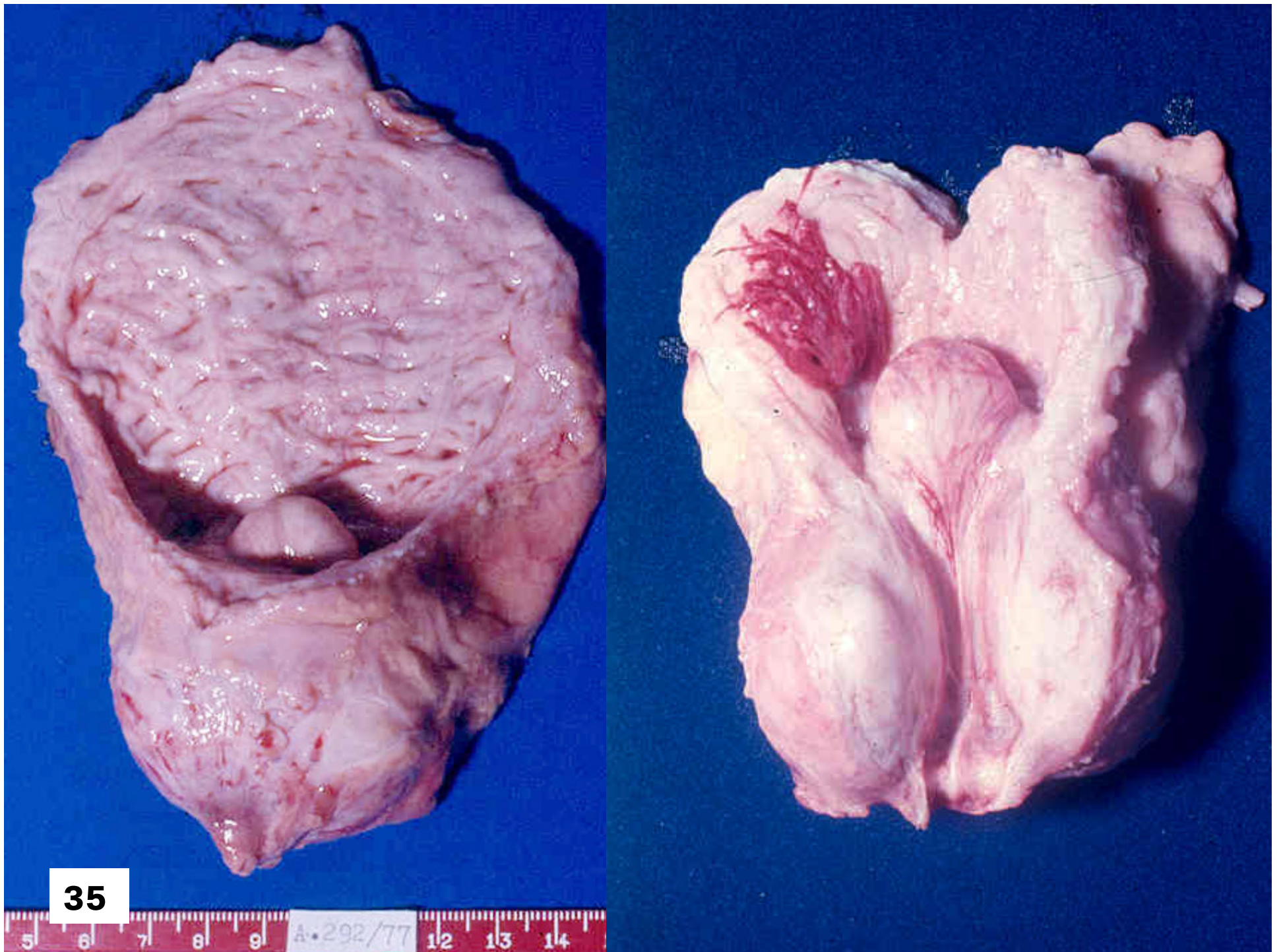

35

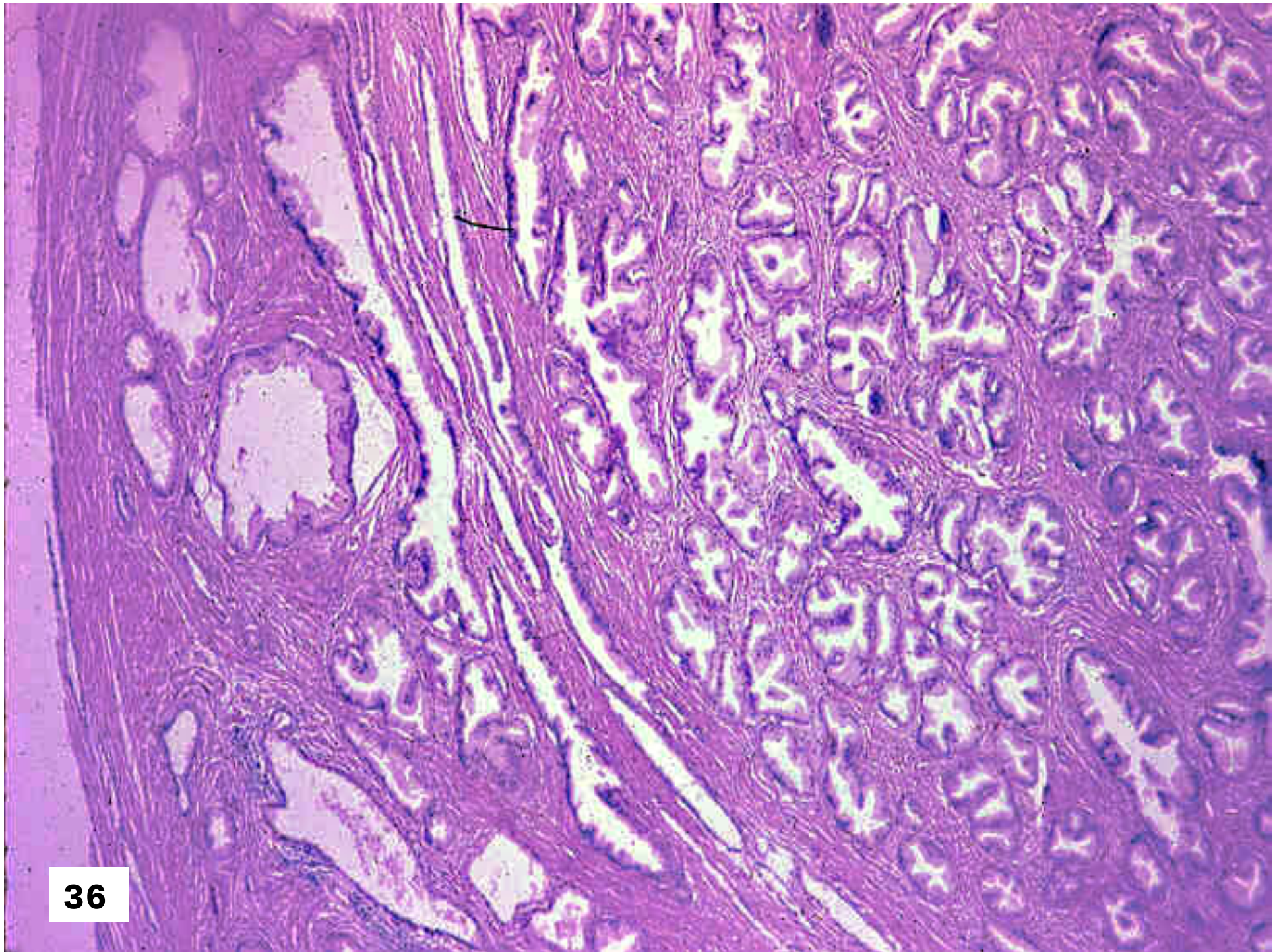

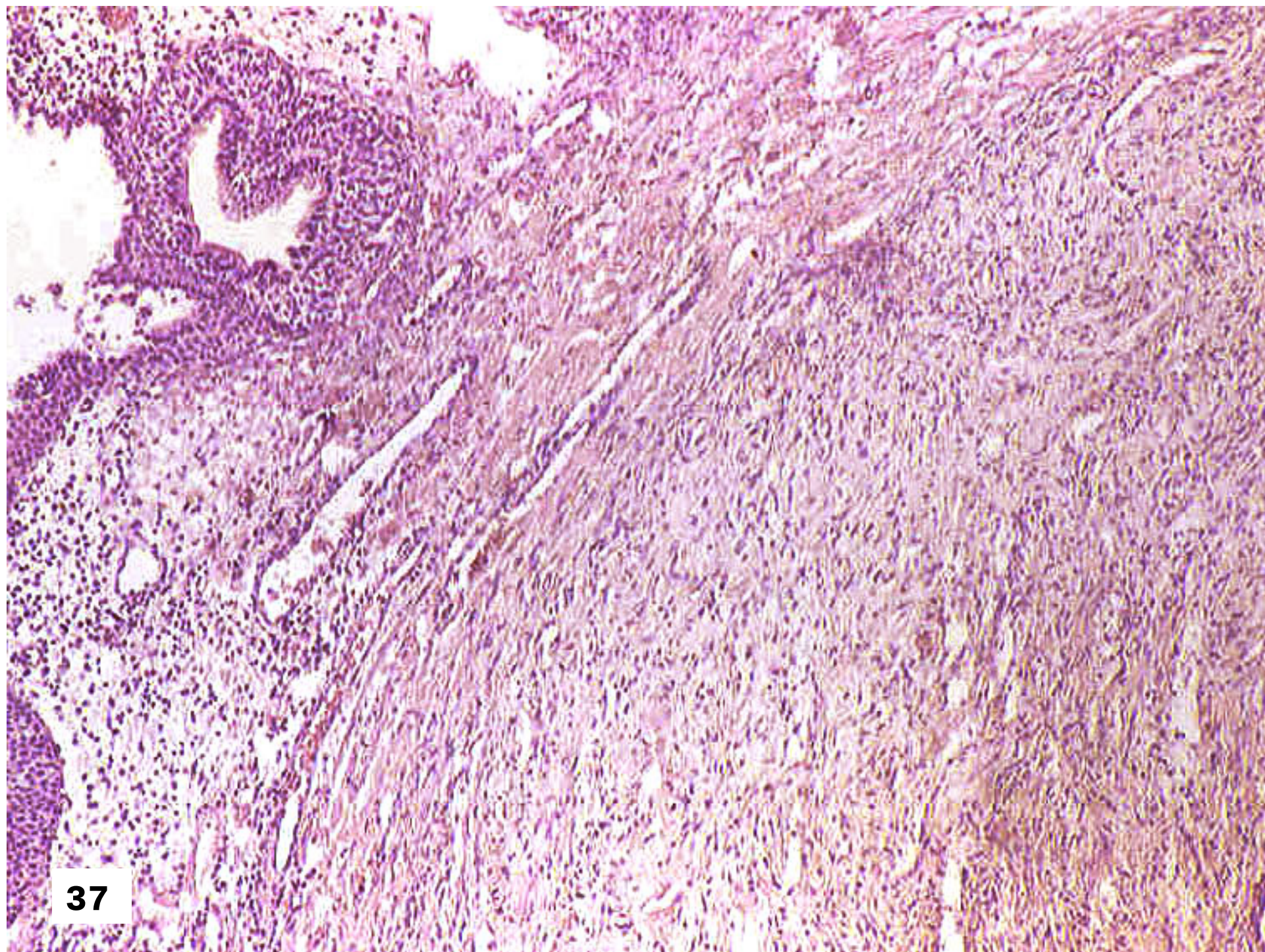

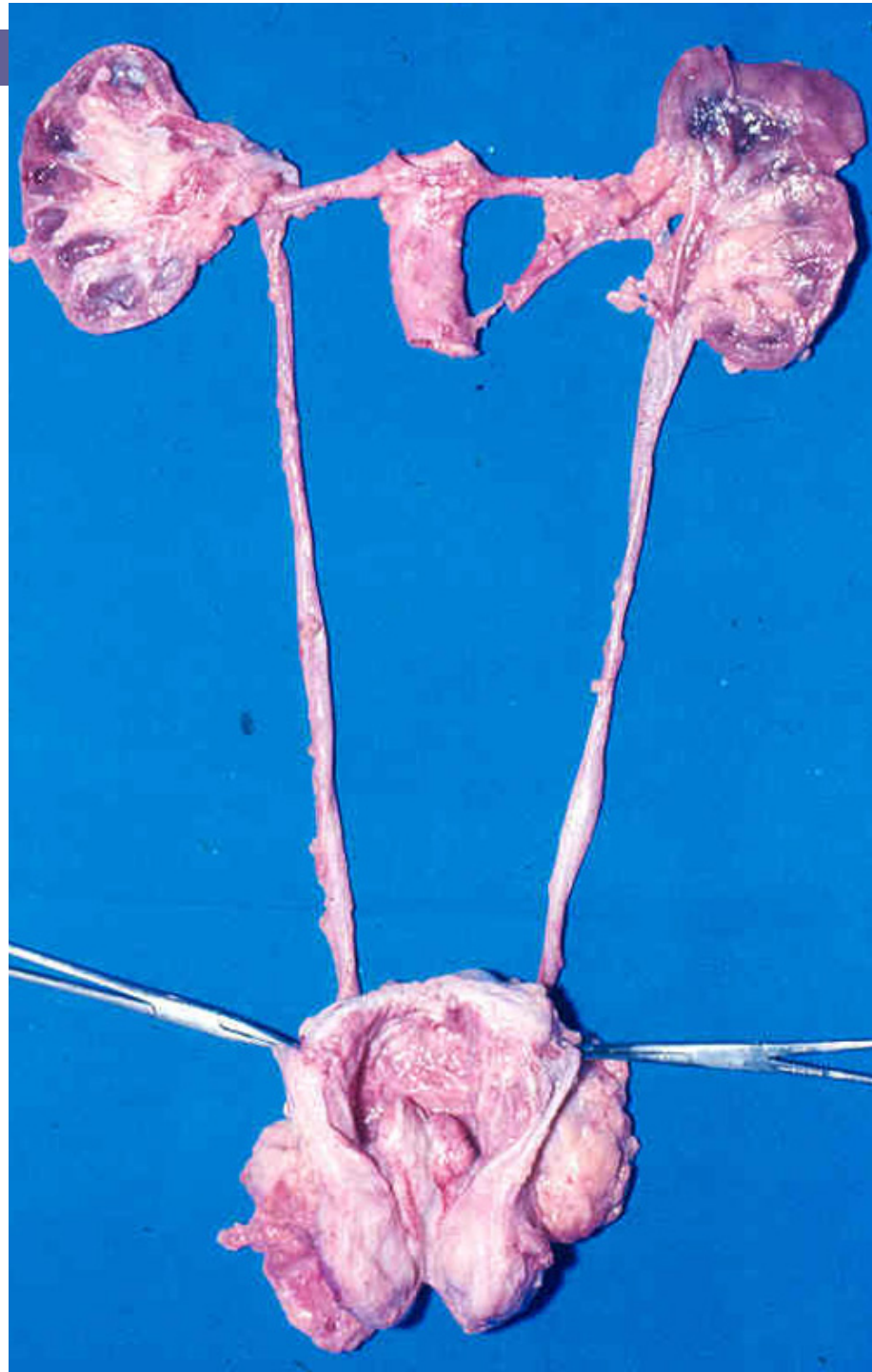

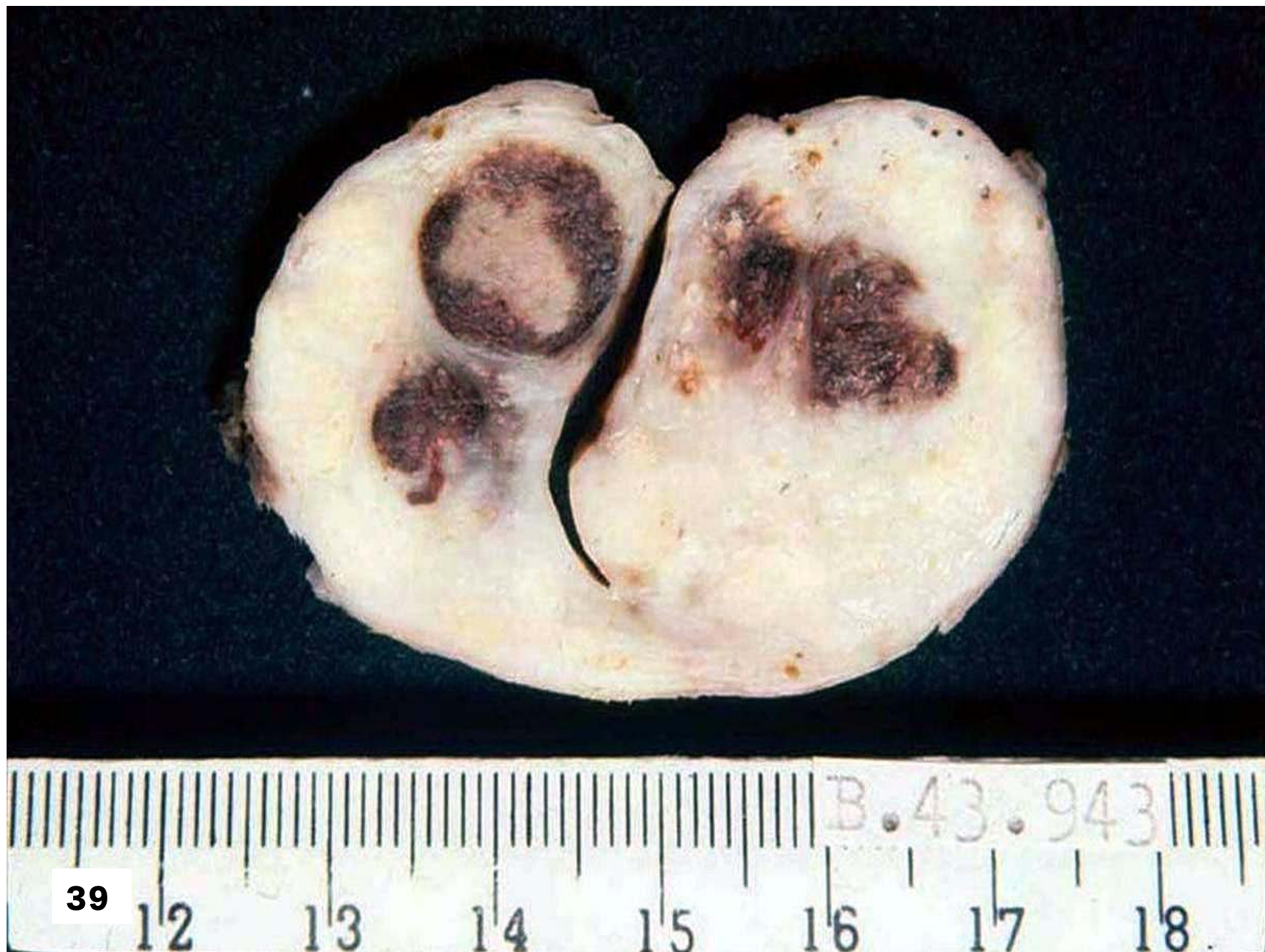

39

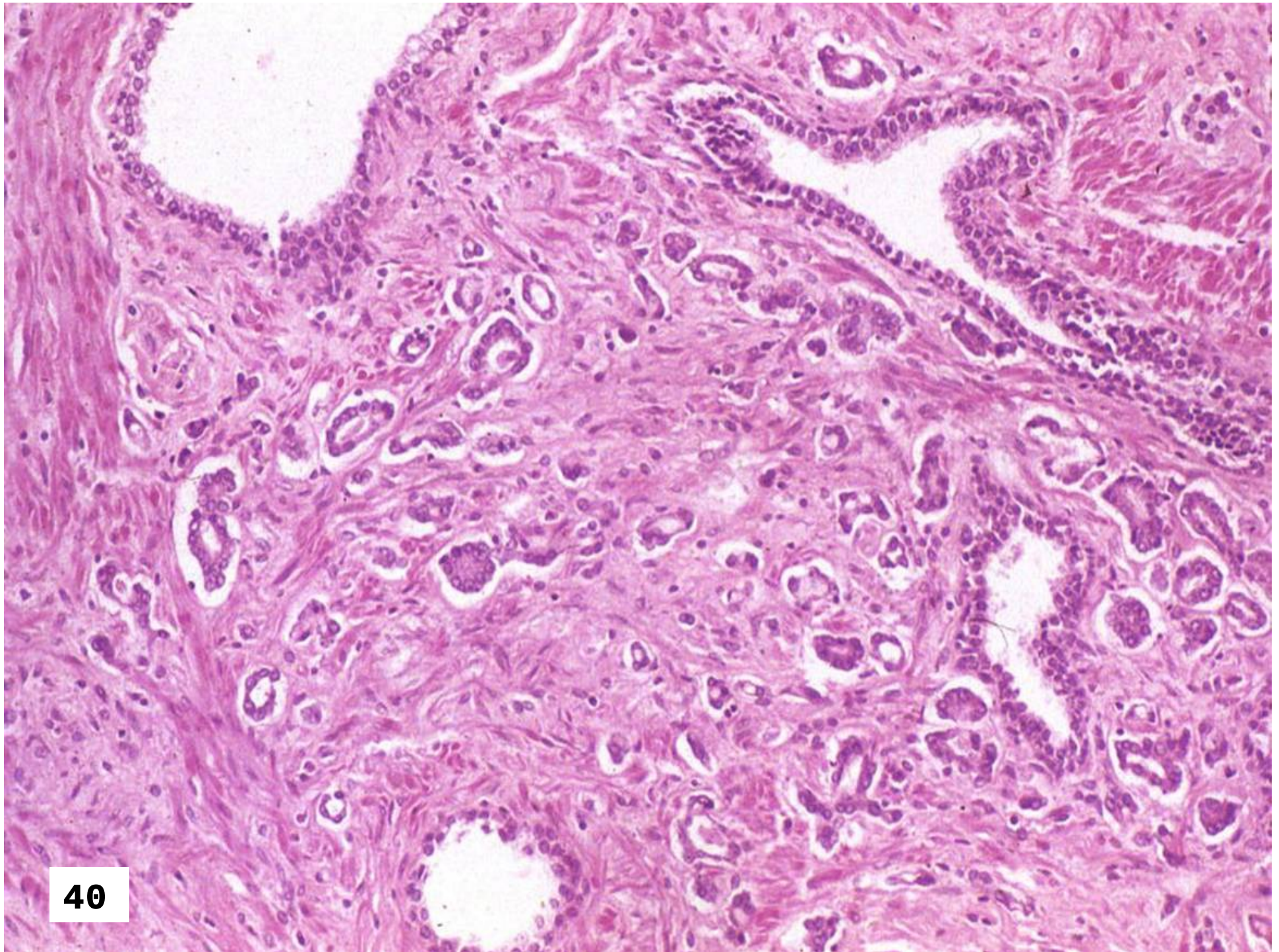

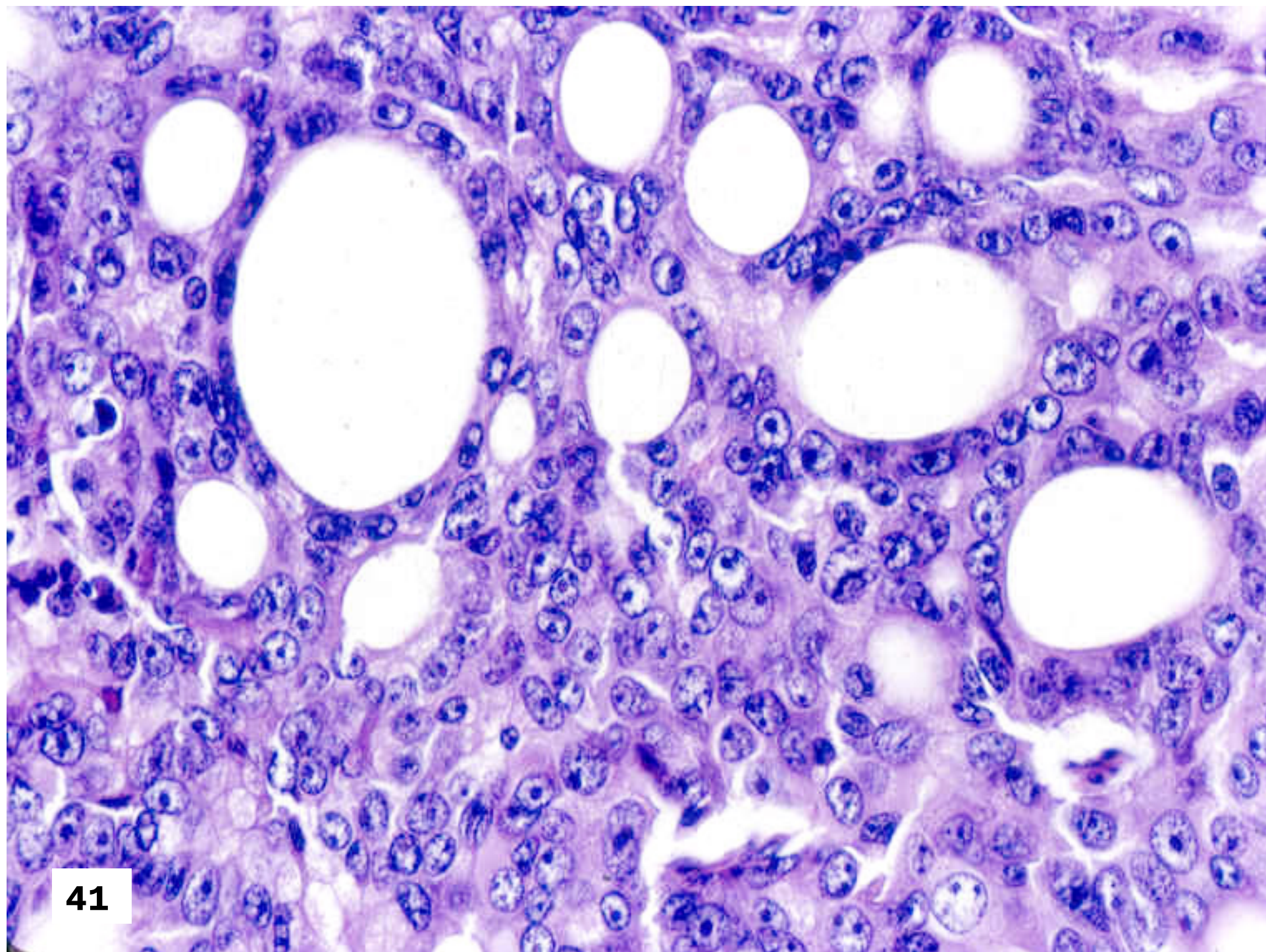

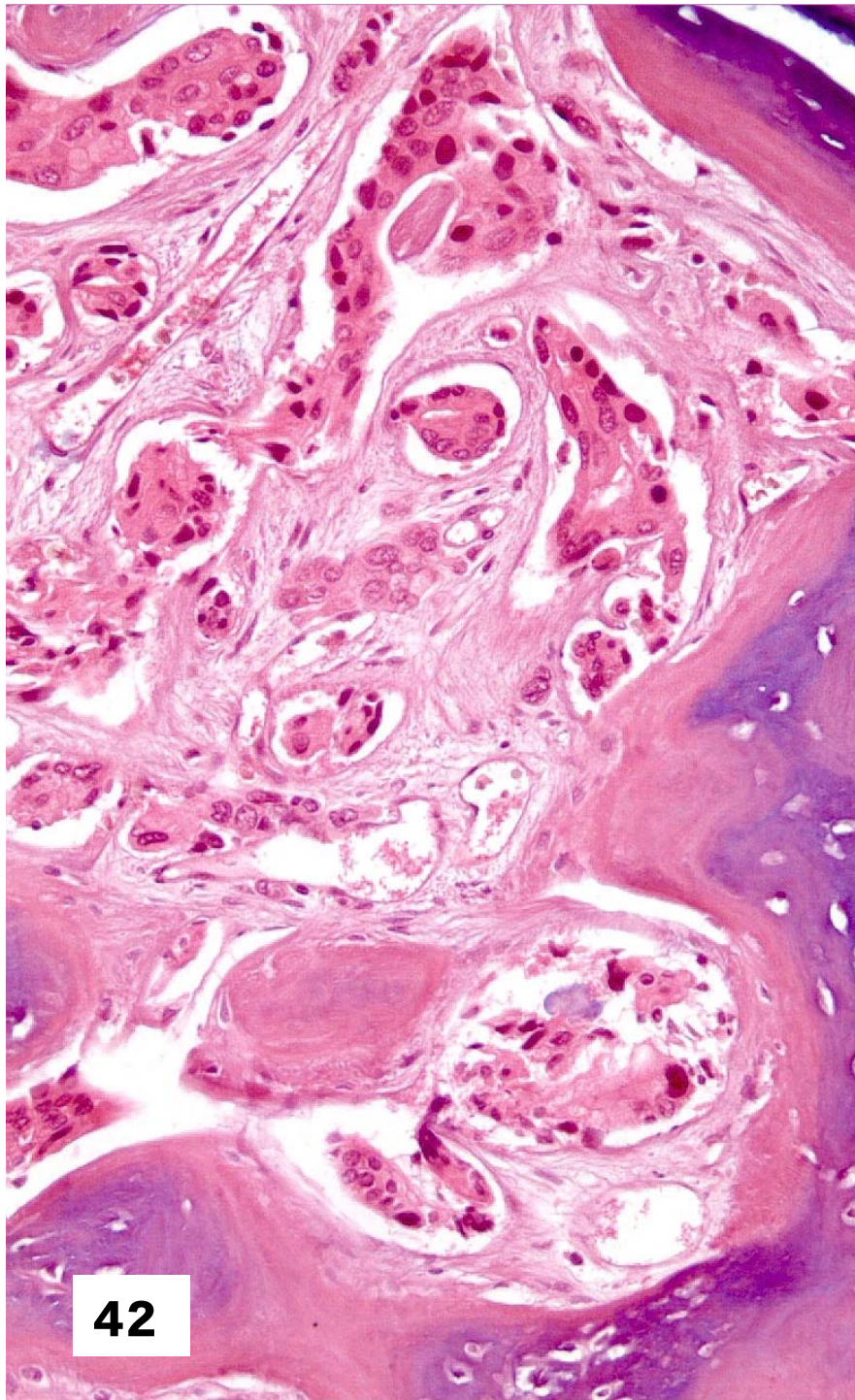

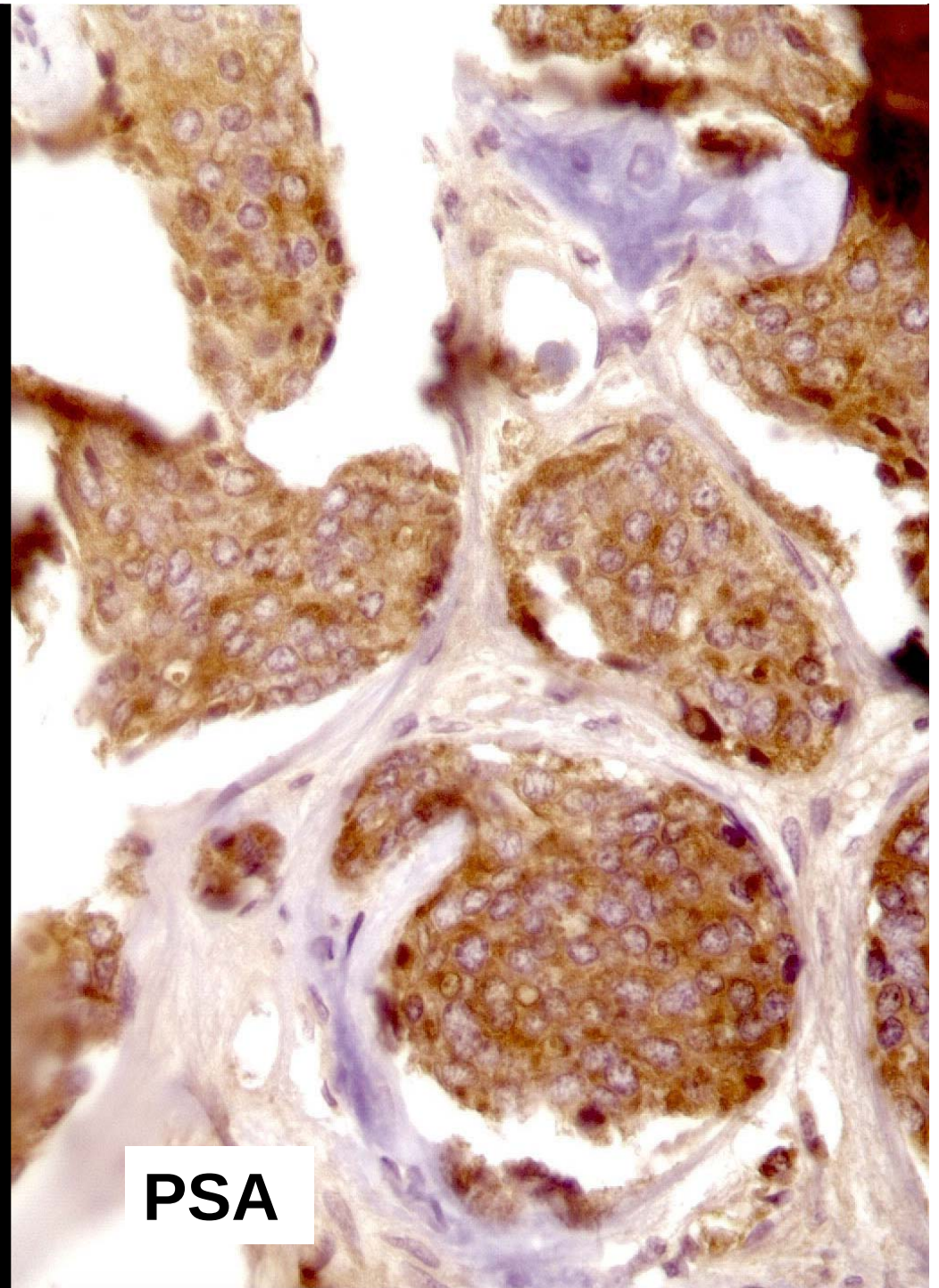

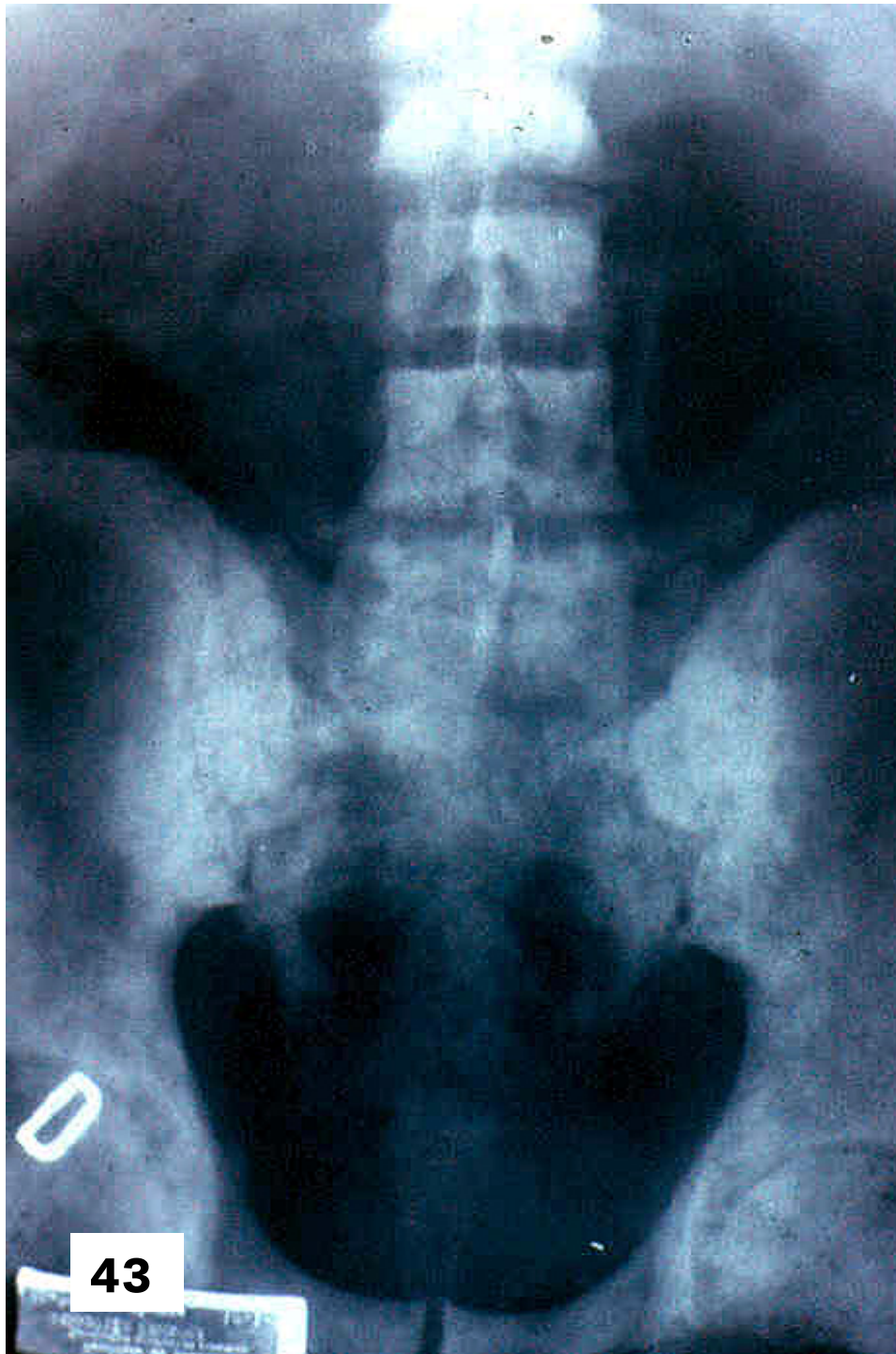

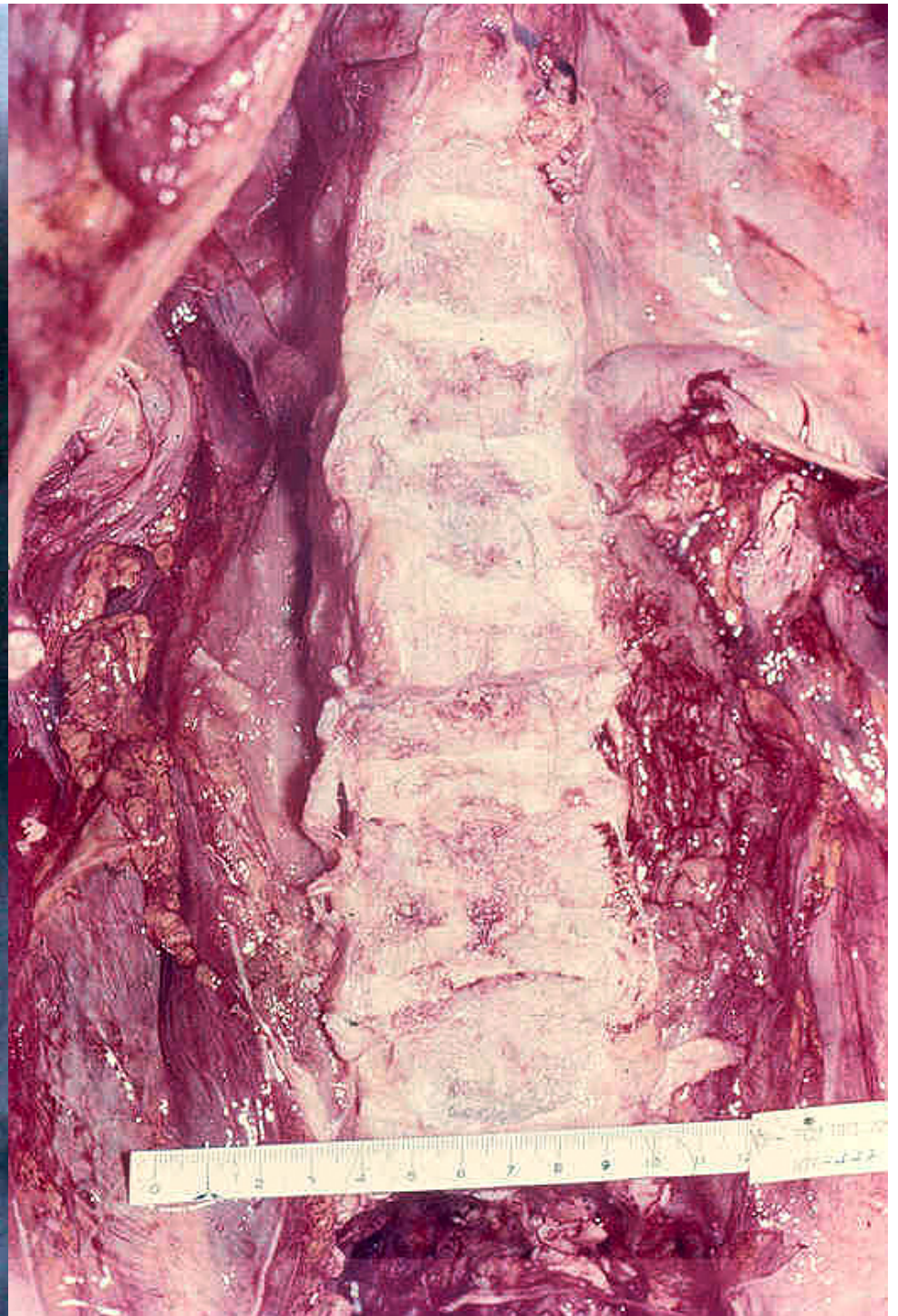

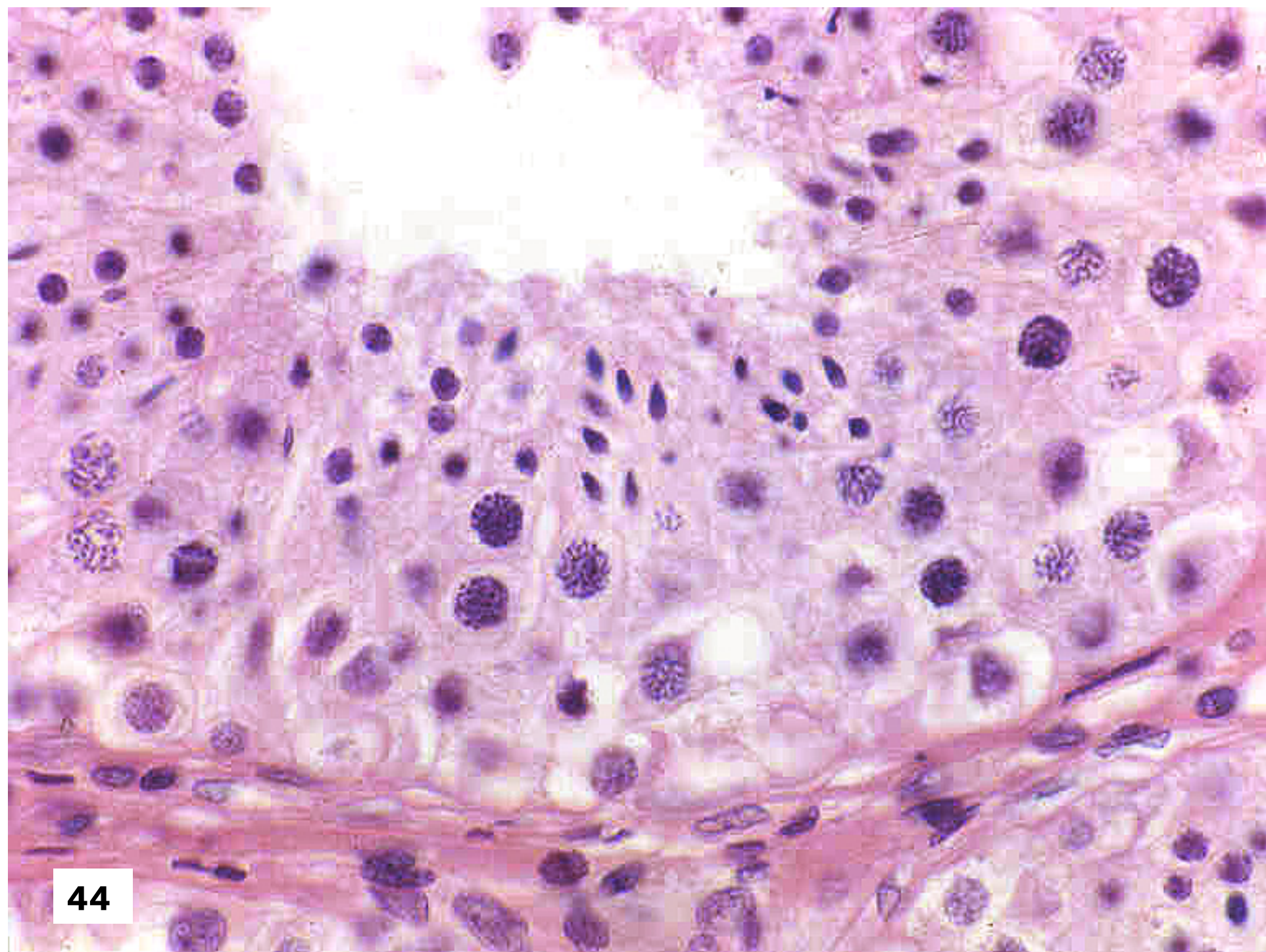

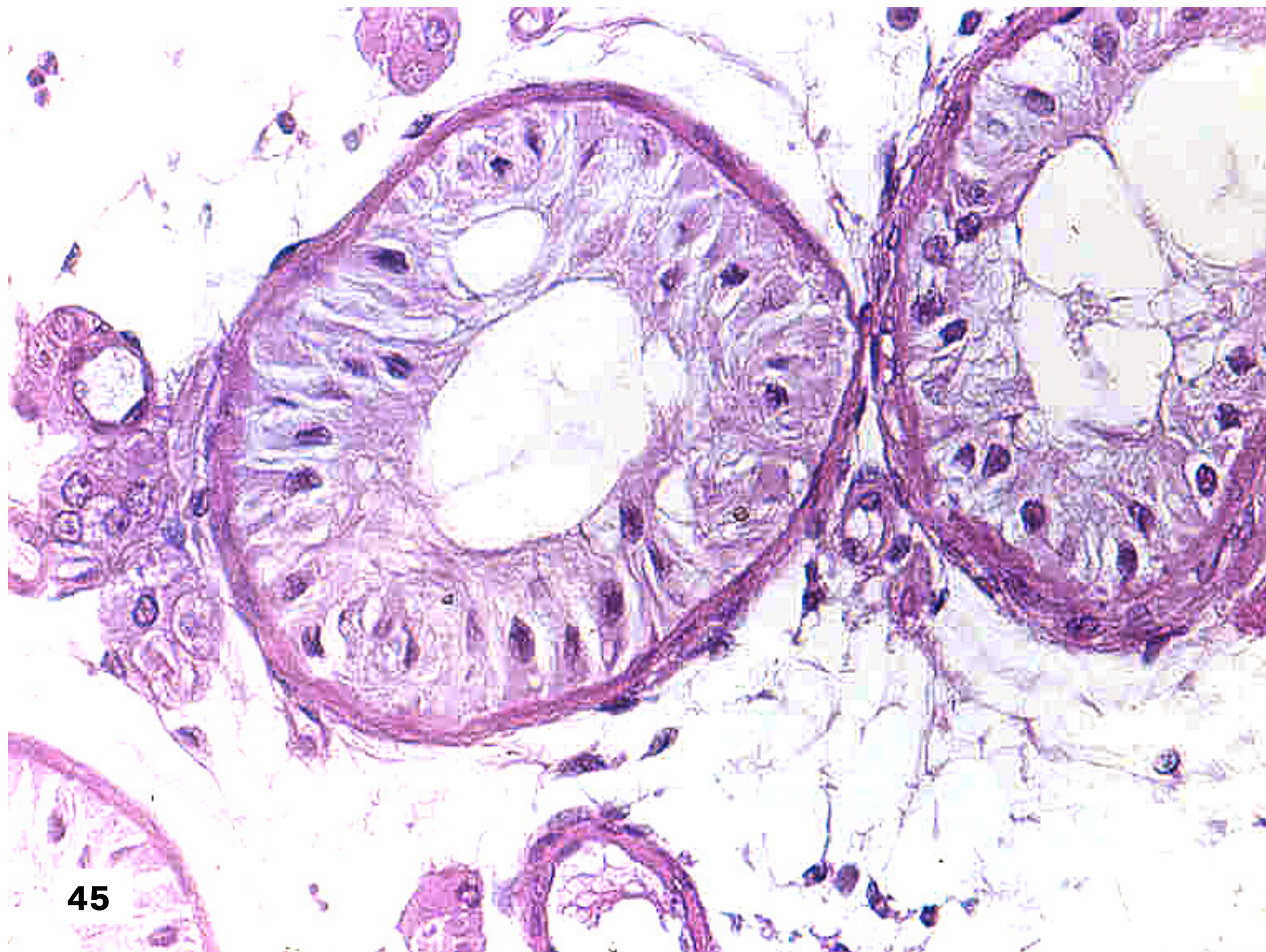

WWW.FISIOKINESITERAPIA.BIZ

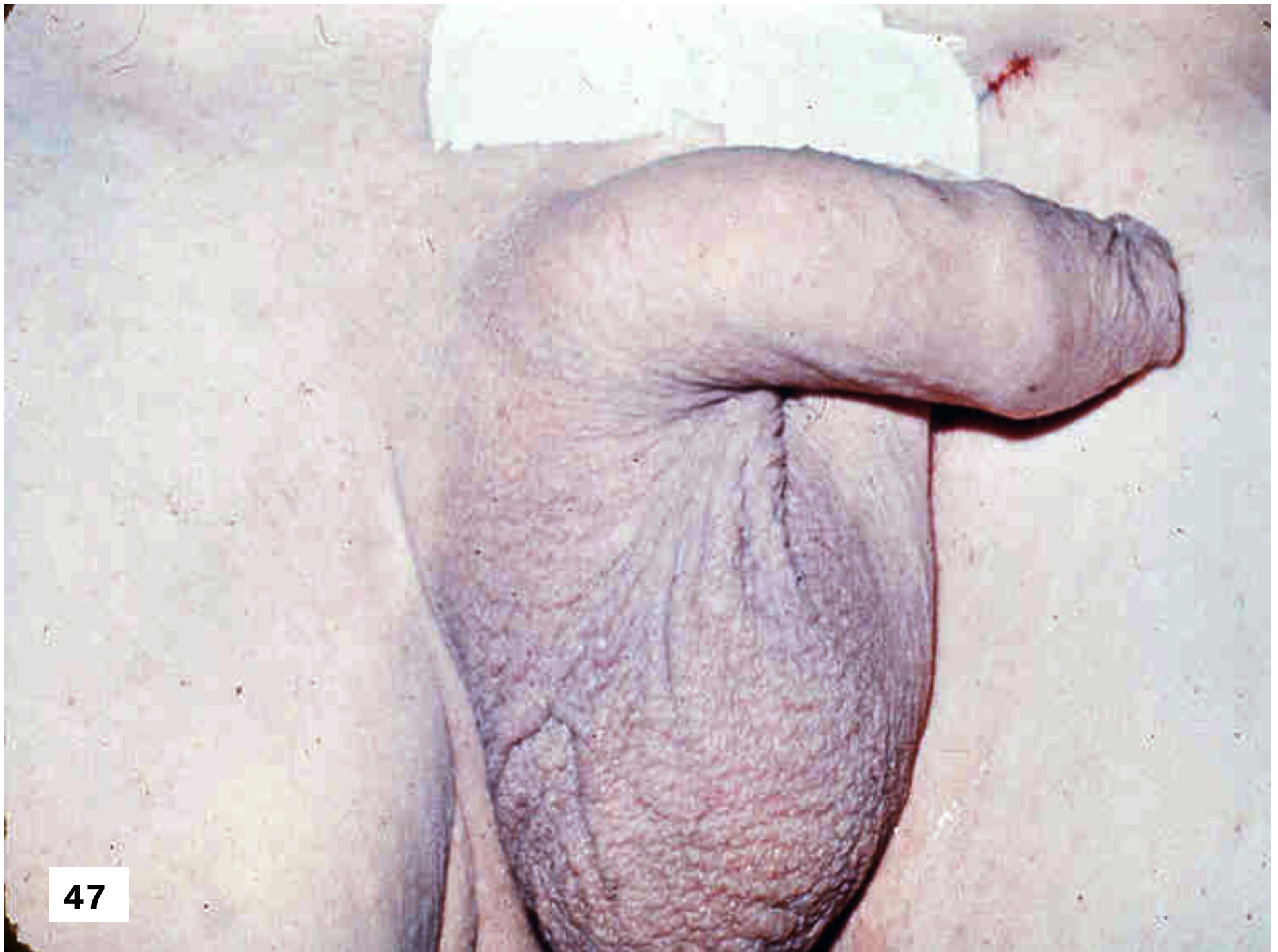

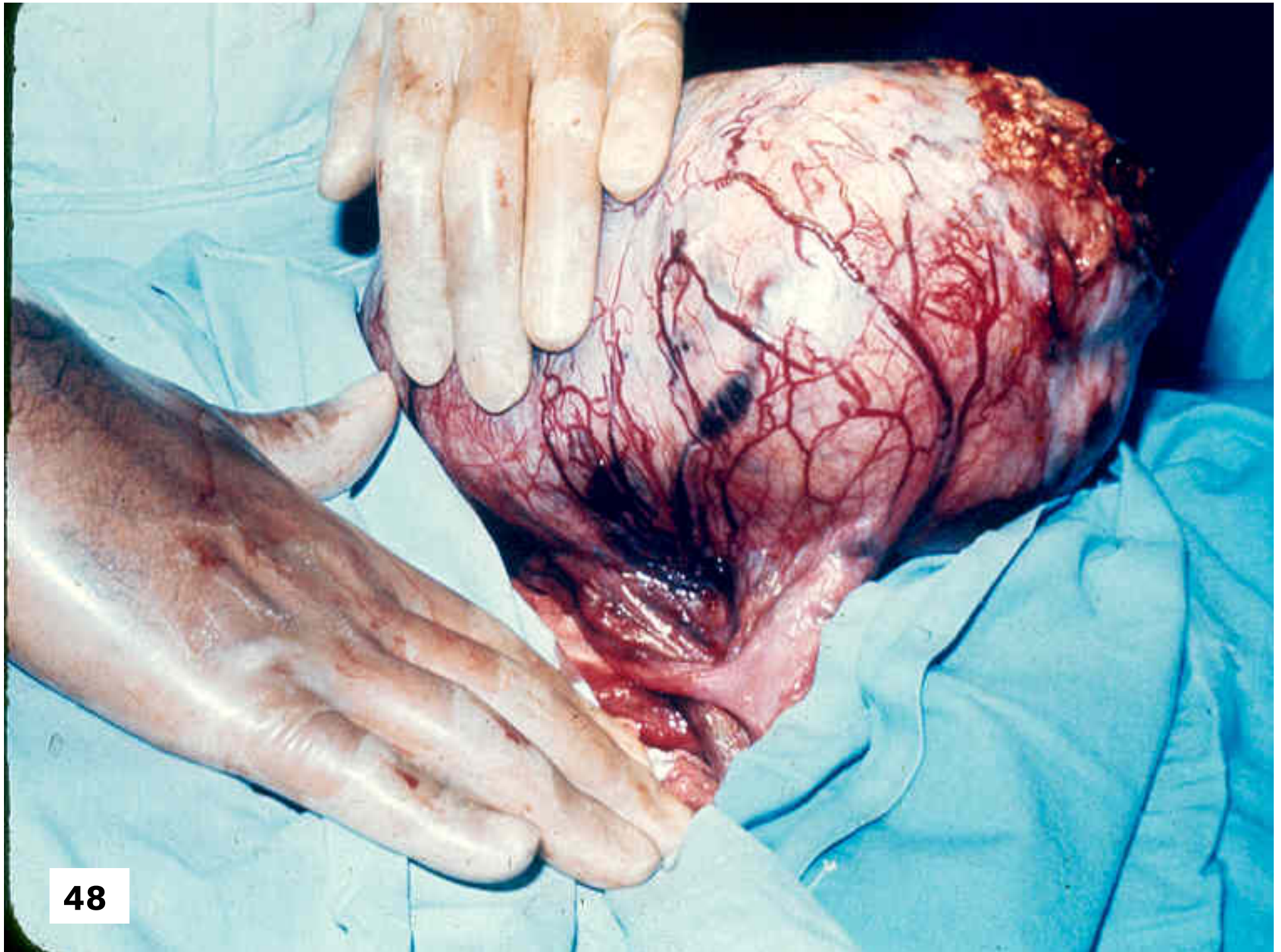

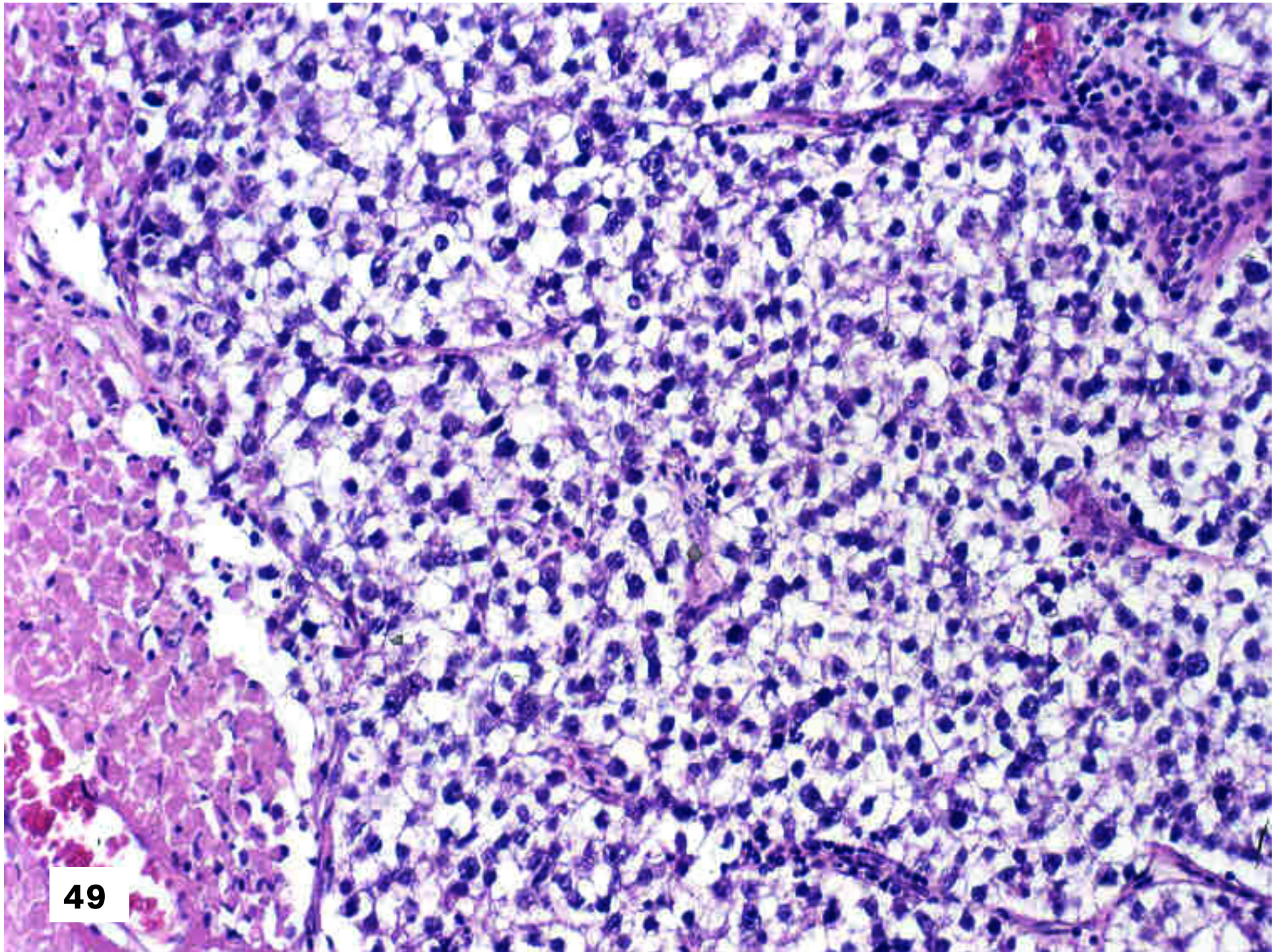

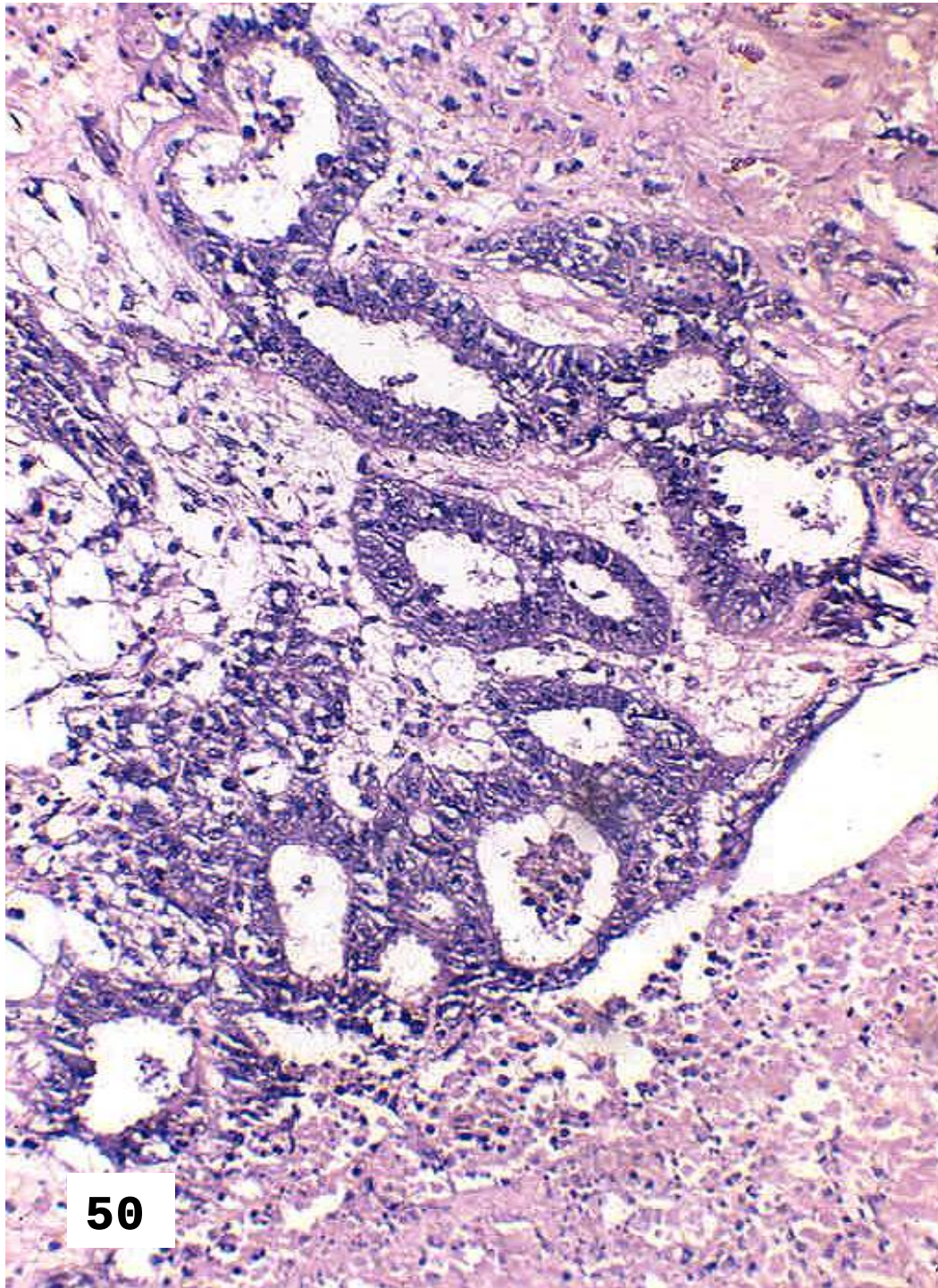

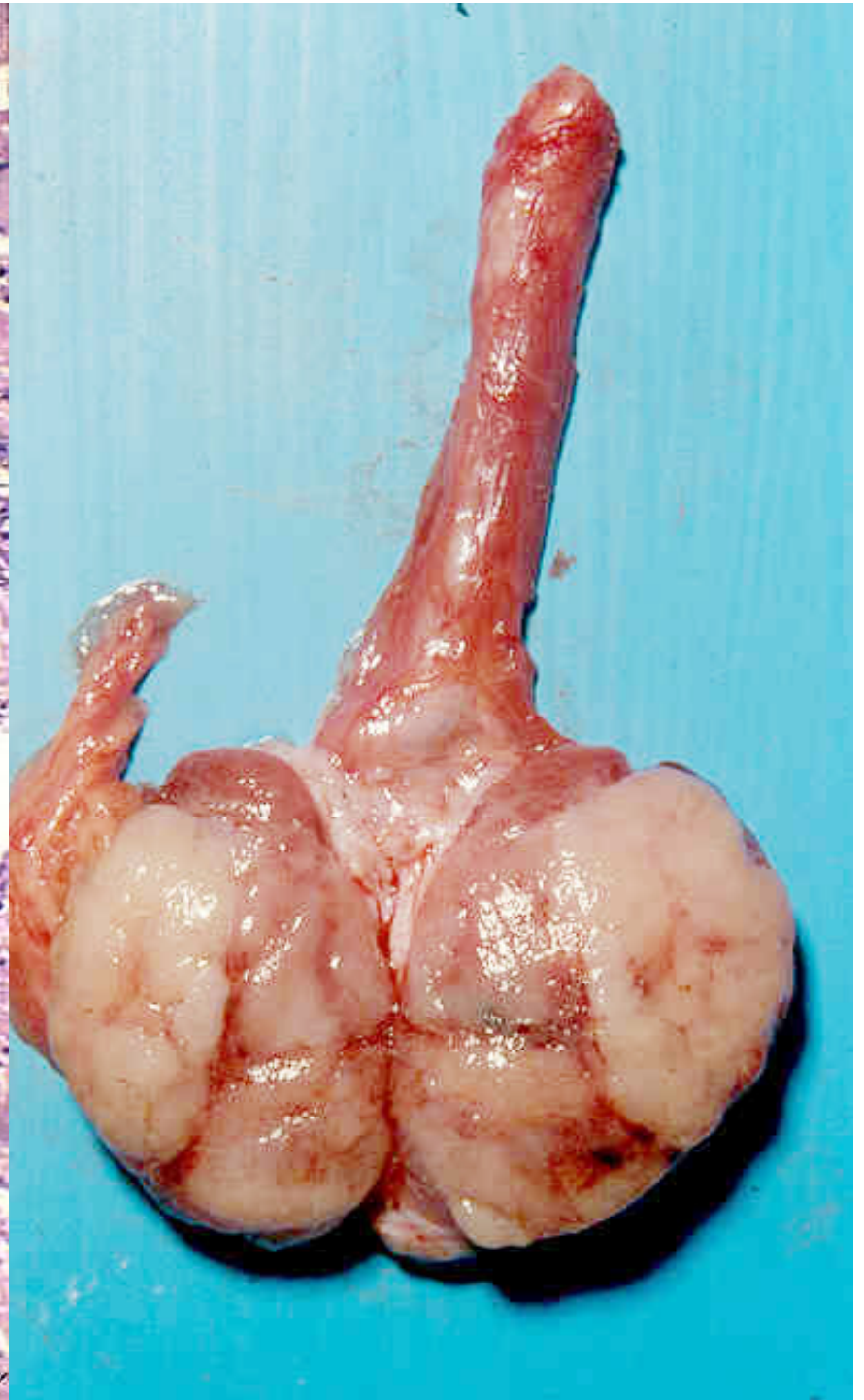

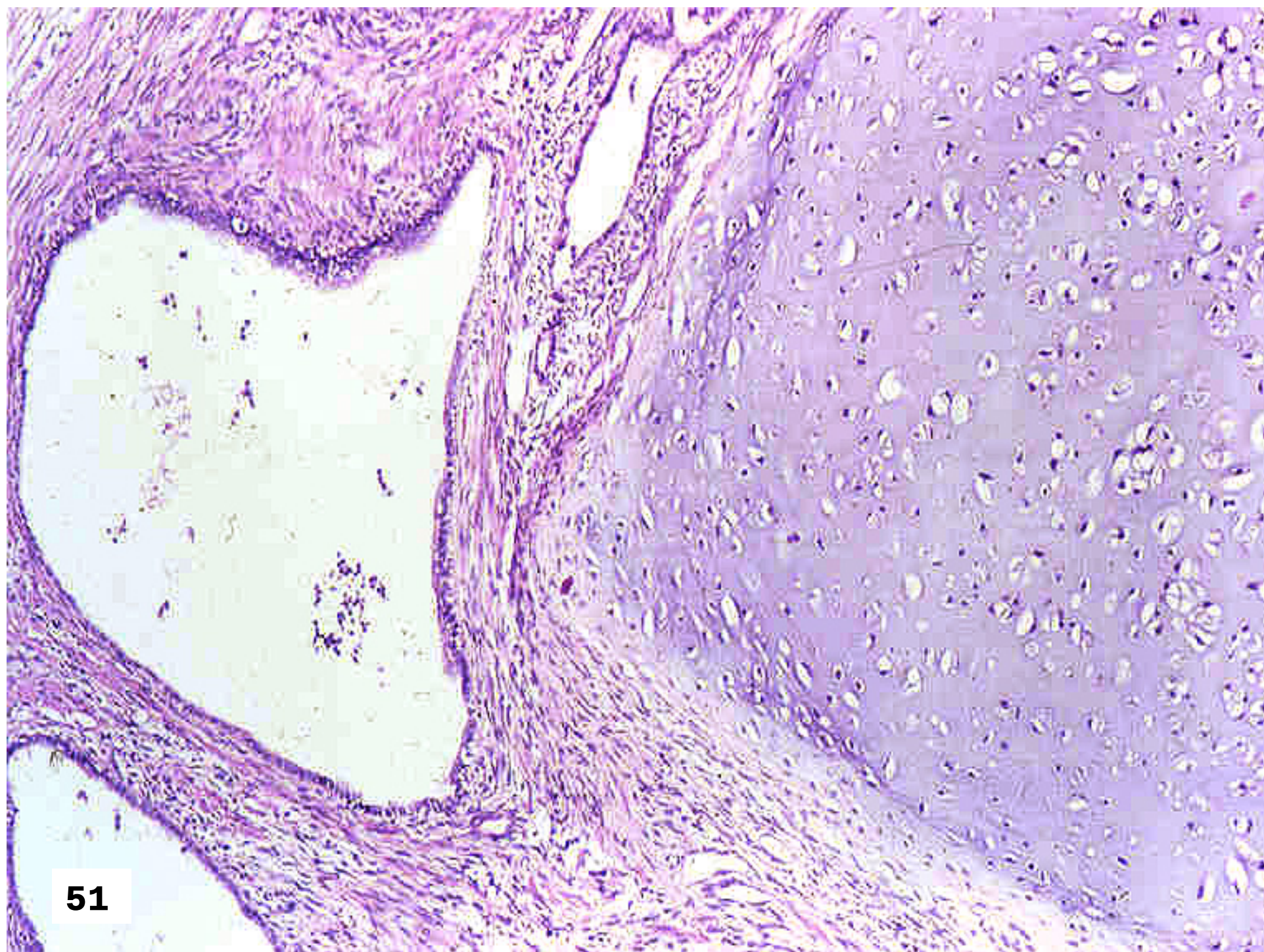

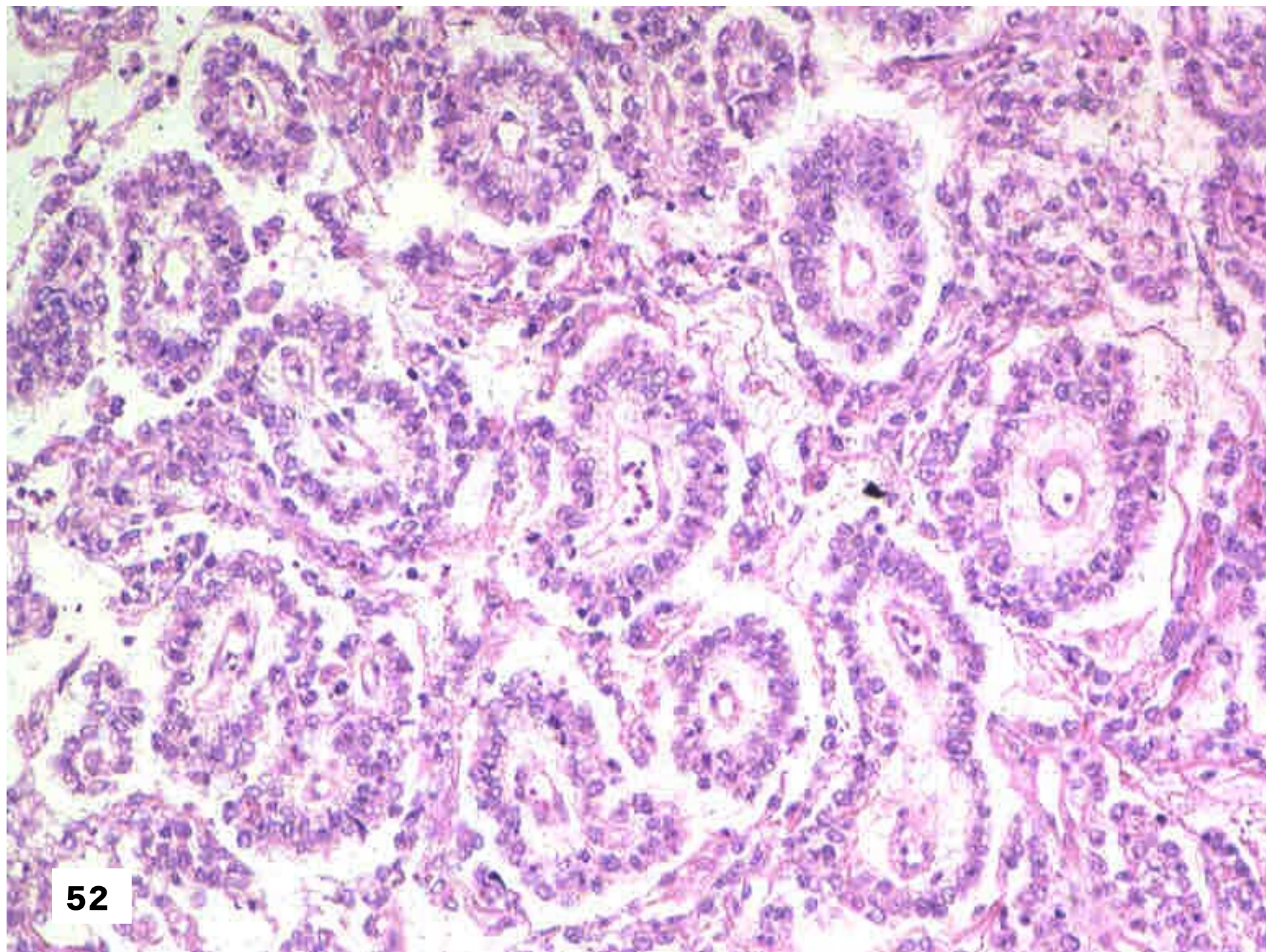

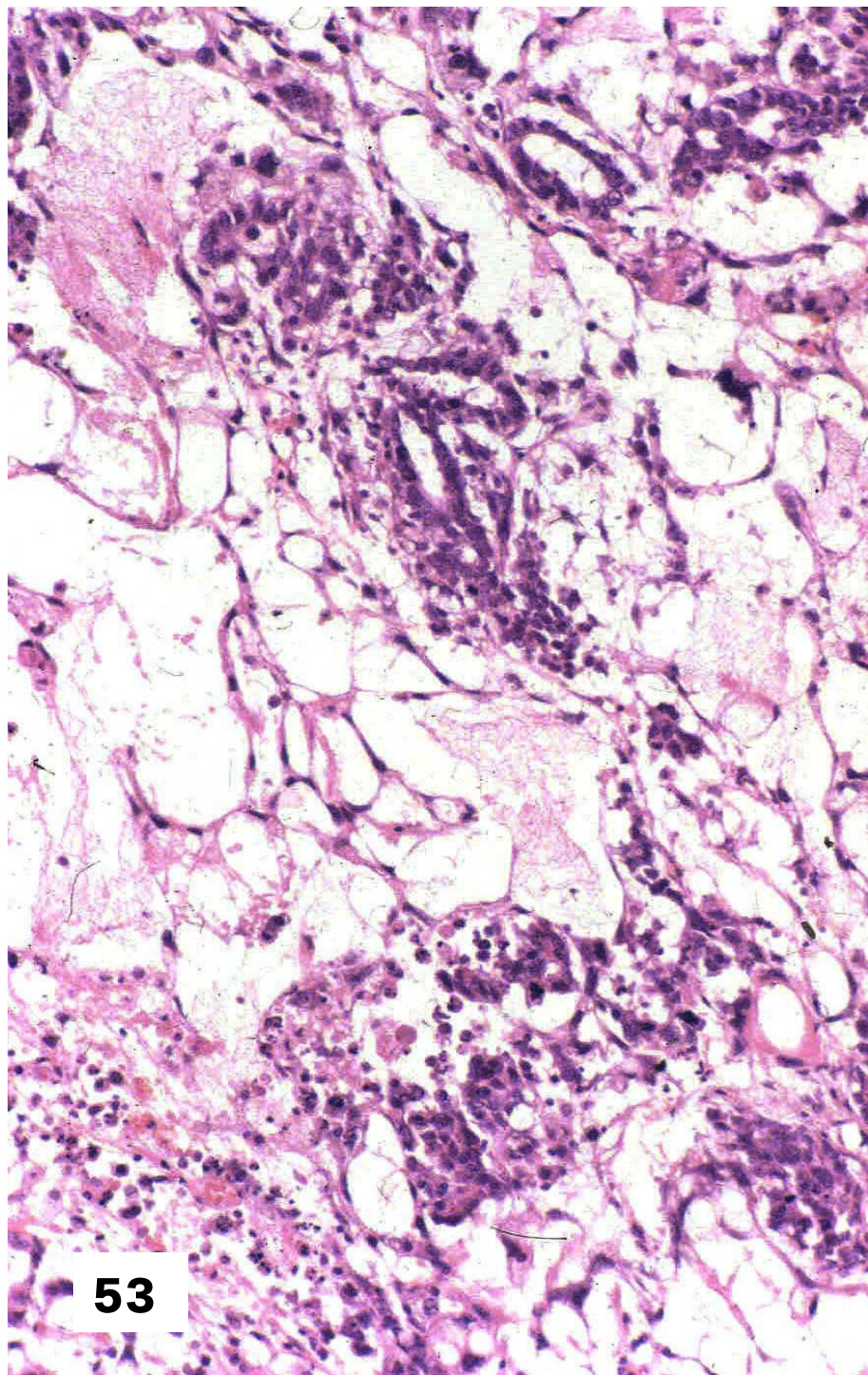

53



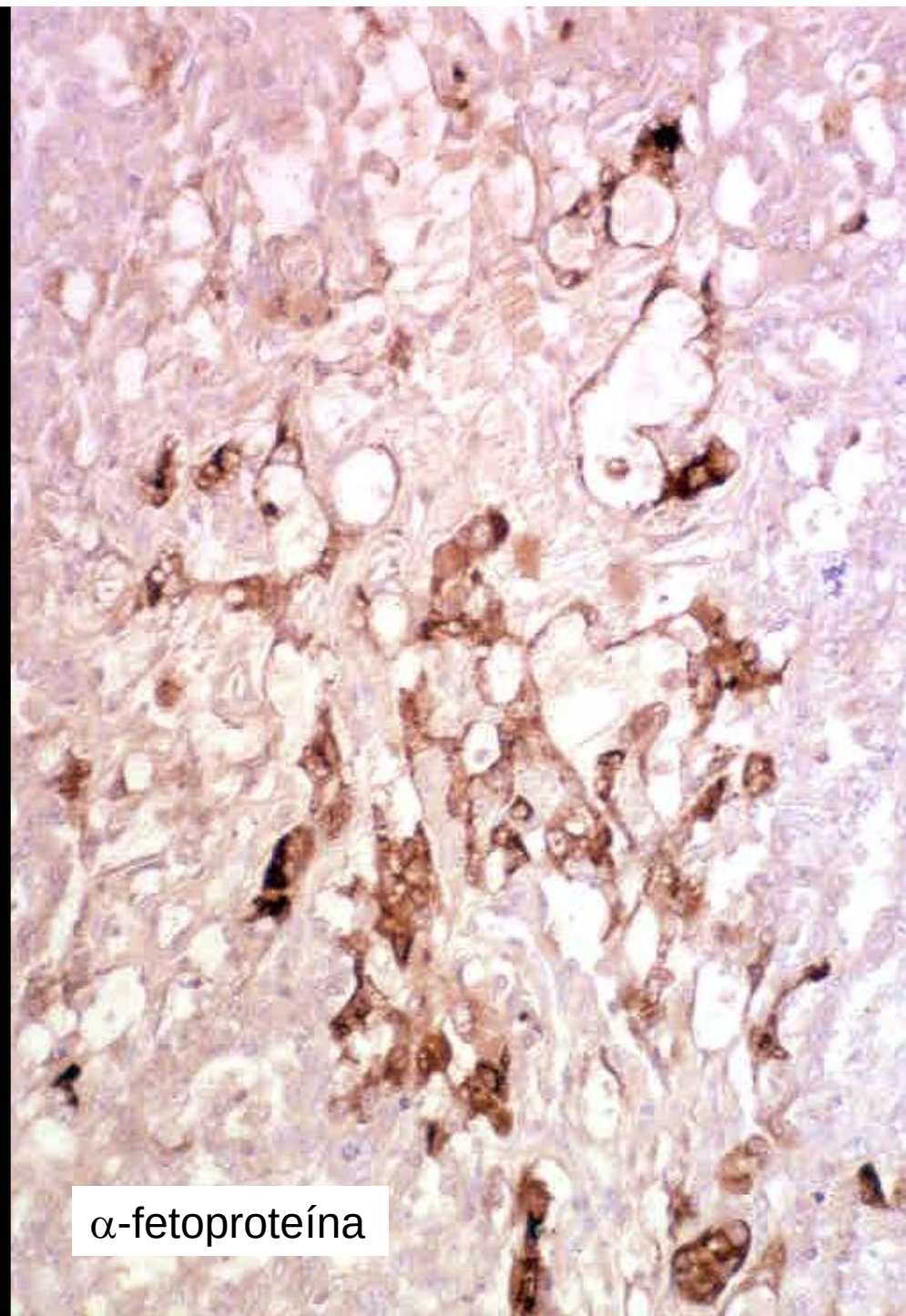

α -fetoproteína

